

Phlebology in 21st century

Stefano Ricci, Editor-in-Chief

Nowadays, it is difficult to have a clear idea of which evolution in our field – Phlebology – will be considered as a *true* advancement or will be disregarded by the selection of experience. However that may be, we have the feeling that a sudden rush of ideas and methods is going on at the beginning of this century.

Phlebology is an old branch of Medicine; its roots are in common with the origin of circulatory physiology, where the venous function represented a mysterious subject solved by Harvey's demonstration (Figure 1).¹ The diffusion of veins pathology is witnessed by the description of ulcer treatment in the ancient Egyptian Ebers papyrus.² Although many (and substantial) contributions during the centuries may be recalled, modern phlebology started at the beginning of 20th century by the introduction of an efficient surgical method of eliminating the incompetent great saphenous vein (GSV)³ after the suggestion of Trendelemburgh,⁴ derived by Rima hypothesis⁵ of GSV high interruption when involved in varices. In these same years, Keller³ and Mayo³ published two alternatives methods of GSV avulsion that resulted less successful in the following years but still demonstrated the particular interest on the subject at that time.3

Babcock's method (stripping of the GSV stem), made popular worldwide by T. Myers of the Mayo Clinic,³ dominated the century and till now it is probably the most employed method around the world. Throughout these nearly 100 years, GSV ablation remained nearly unchanged, with few variations for less aggressive purposes: short stripping,⁶ vein invagination,⁷ isolated junction high ligation.⁸

Sclerotherapy proceeded simultaneously/ alternatively, most of the active solutions being suggested in the first fifty years of the 20th century.⁹

Five milestones occurring in the second half of the century, which will have a great influence in the future, have to be underlined: i) the Muller's ambulatory phlebectomy¹⁰ (with consequent shifting of surgery toward office setting), ii) the diffusion of ultrasound facilities¹¹ (finally starting to understand what happens to veins circulation), iii) the Franceschi's Conservator ambulatory conservative hemodynamic management of varicose veins (CHIVA) theory¹² (consequence of the former, the beginning of conservative treatments), iv) the inven*tion* of foam,¹³ especially when a simple method of production has been found,14 v) the endovascular GSV treatments by radio frequency15 and laser¹⁶ as an alternative to surgery.

These advancements have been the basis of the new century phlebology evolution, but the

true nature of change, as it probably happens in all history changes, has been the challenging of the (phlebological) leading dogma:¹⁷ all treatments must go through the radical interruption of the saphenofemoral junction (SFJ) and its tributaries.

Several factors concurred and are presented below.

First, outcome studies by ultrasound: a consensus document by Perrin and colleagues¹⁸ and a paper by Fischer and colleagues¹⁹ in 2001 showed a very high recurrence rate of groin dissection and high ligation in the mid (long) term.

Second, the vein ablation by radio frequency and laser that have been spread worldwide in the last 10 years to become the preferred alternative to surgery for many operators. These treatments achieve the closure of the GSV stem, leaving the terminal part of the SFJ open, allowing the drainage of one or more tributaries (epigastric, pudendal), with good results in the midterm.²⁰

Third, the diffusion of foam sclerotherapy, achieving similar (although less favorable) results as radiofrequency (RF) and laser with lower costs and simpler settings.²¹ Here, the terminal part of the SFJ usually remains open as well, being washed out by junction tributaries.

Fourth, some Authors reported good outcomes of saphenectomy without junction disconnection.^{22,23}

Fifth, an ultrasound (US) study of the SFJ showed that not all the terminal valves are incompetent in the presence of a GSV reflux.^{24,25} More refined preoperatory US investigation of the junction is mandatory for evaluation of whatever surgical techniques. Currently, no study reports preoperative data on the terminal valve, making the interpretation of surgical results doubtful.

Sixth, CHIVA operators achieved stable results by high ligation of the junction, preserving the junction tributaries and the GSV stem, the blood being redirected through GSV perforators.²⁶

Seventh, isolated phlebectomy of varicosities may reduce the GSV caliber and eliminate reflux.²⁷⁻²⁹

As a consequence, although insufficient groin dissection due to poor surgical skill was considered as the cause of groin (and limb) recurrence for many years and in a plethora of papers, at present time exactly the opposite seems to be true: an excessive dissection may favor neo vascularisation of the groin area.

Challenging the dogmas stimulated new ideas: GSV occlusion by steam as heating mechanism;³⁰ vein endothelial damage by a rotating device before sclero-injection;³¹ GSV occlusion by special glue.³² Furthermore, varicose disease was submitted to outstanding changes. Limbs venous disease stimulated the research of cerebral venous flow as a cause of

Correspondence: Stefano Ricci, E-mail: editor-in-chief@veinsandlymphatics.org

Received for publication: 15 January 2014. Accepted for publication: 15 January 2014.

This work is licensed under a Creative Commons Attribution 3.0 License (by-nc 3.0).

©Copyright S. Ricci, 2014 Licensee PAGEPress, Italy Veins and Lymphatics 2014; 3:2268 doi:10.4081/vl.2014.2268

neurological diseases opening a never ending debate.³³ Moreover, new oral anticoagulation agents are promising a better quality of life to thrombotic patients.³⁴ Radiologists became able to produce three dimensional images³⁵ and venous stenting began to be more diffused.³⁶

We, as the *Veins and Lymphatics* journa's group, are willing to spread these novelties together with all the other scientific media involved. We are minor and back in the list of phlebology issues, but we have the feeling of being in the right place at the right moment, using the best diffusion tool, freely accessible by those who have something to say and those who want something to learn.

For the future we expect the following: a varicose veins cause explanation; an evolution of GSV incompetence treatment patient-oriented and effective from a phamaco-economic point of view, possibly simple and office-based; compression devices that patients are happy to put on; new treatments of lymphatic disorders; an open mentality avoiding dogmas; new technologies possibly less expensive than those going to be replaced.

As always, time and evidence will decide what will be a cornerstone in our practice, what will be forgotten (and probably reinvented at other times), what will be juts helpful somehow. Anyway, what is sure is that *Veins*

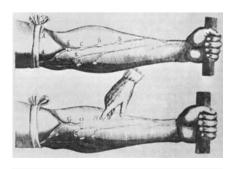

Figure 1. Harvey's demonstration of venous valves.

eins and Lymphatics 2014; volume 3:2268

and Lymphatics will keep open its eyes to witness these events.

References

- Harvey W. Exercitatio anatomica de motu cordis et sanguini in animai bus. Frankfurt: The Warnock Library; 1628. Available from: http://www. rarebookroom.org/Control/hvyexc/index.html
- 2. Bryan PW. The Papyrus Ebers. London: Geoffrey Bles; 1930.
- Rose SS. Historical development of varicose veins surgery. In: Bergan JJ, Goldman MP, eds. Varicose veins and telangectasias. Diagnosis and treatment. St. Louis, MO: Quality Medical Publ.; 1993.
- Trendelenburg F. Uber die Unterbindung der Vena saphena magna bei Unterschenkelvarizen. Beitr Klin Chir 1890;7:195.
- Ricci S. Who discovered saphenous vein incontinence. In: Ricci S, Georgiev M, Goldman MP, eds. Ambulatory phlebectomy. 2nd ed. Boca Raton: Taylor and Francis Group; 2005.
- Negus D. Should the incompetent saphenous vein be stripped to the ankle? Phlebology 1986;1:33-6.
- Van de Stricht J. Saphenéctomie par invagination sur fil. Presse Med 1963;71:1081.
- Large J. Surgical treatment of saphenous varices, with preservation of the main great saphenous trunk. J Vasc Surg 1985;2:886-91.
- Goldman MP, Guex JJ, Weiss RA. Sclerotherapy treatment of varicose and telangiectatic leg veins: introduction. 5th ed. London: Elsevier; 2011.
- 10. Muller R. Traitement des varices par la phlebectomie ambulatoire. Phlébologie 1966;19:277-9.
- Luizy F, Franceschi C, Franco G. A method of venous study by real time ultrasonography associated with directional and continuous doppler ultrasonography. Ann Med Interne 1986;137:484-7.
- Franceschi C. Theorie et pratique de la cure conservatrice et hémodynamique de l'insuffisance veineuse en ambulatoire. Précy-sous-Thil: Editions de L'armacon;

1988.

- Cabrera J, Cabrera Garcia Olmedo JR. Nuevo método de esclerosis en las varices tronculares. Patología Vascular 1995;4:55-73.
- Tessari L. Nouvelle technique d'obtention de la sclero-mousse. Phlébologie 2000;53: 129.
- 15. Chandler JG, Pichot O, Sessa C, et al. Treatment of primary venous insuffi ciency by endovenous saphenous vein obliteration. Vascular Surg 2000;34:201-14.
- Navarro L, Min R, Boné C. Endovenous laser: a new minimally invasive method of treatment of varicose veins. Preliminary observations using an 810 nm diode laser. Dermatol Surg 2001;27:117-22.
- Bergan JJ. Surgical procedures for varicose veins. In: Bergan JJ, Yao JST, eds. Venous disorders. Philadelphia: WB Saunders Company; 1991. pp 201-16.
- Perrin M, Guex JJ, Ruckley CV, et al. Recurrent varices after surgery (REVAS). Cardiovasc Surg 2000;8:233-45.
- Fischer R, Linde N, Duff C, et al. Late recurrent saphenofemoral junction reflux after ligation and stripping of the greater saphenous vein. J Vasc Surg 2001;342:236-40.
- 20. Spreafico G, Piccioli A, Bernardi E, et al. Six-year follow-up of endovenous laser ablation for great saphenous vein incompetence. J Vasc Surg 2013;1:20-5.
- 21. Guex JJ, Isaacs MN. Comparison of surgery and ultrasound guided sclerotherapy for treatment of saphenous varicose veins: must the criteria for assessment be the same? Int Angiol 2000;19:299-302.
- 22. Dortu J. La crossectomie sous fasciale au cours de la phlébectomie ambulatoire du complex saphénien à la cuisse. Phlébologie 1993;46:123-36.
- 23. Pittaluga P, Chastanet S, Guex JJ. Great saphenous vein stripping with preservation of sapheno-femoral confluence: hemodynamic and clinical results. J Vasc Surg 2008;47:1300-4.
- Somjen GM, Donlan J, Hurse J, et al. Venous reflux at the sapheno-femoral junction. Phlebology 1995;10:132-5.
- 25. Cappelli M, Molino Lova R, Ermini S, et al. Hemodynamics of the sapheno-femoral complex: an operational diagnosis of pro-

ximal femoral valve function. Int Angiol 2006;25:356-60.

- 26. Carandina S, Mari C, De Palma M, et al. Varicose vein stripping vs haemodynamic correction (CHIVA): a long term randomized trial. Eur J Vasc Endovasc 2008;35: 230-7.
- Vidal-Michel JP, Bourrel Y, Emsallem J, Bonerandi JJ. Respect chirurgical des crosses saphènes internes modérement incontinentes par "effet siphon" chez les patients variqueux. Phlébologie 1993;46: 143-7.
- Pittaluga P, Chastanet S, Rea B, et al. Varicose vein treatment and restoration of saphenous vein competence: the French asval method. Phlebology 2006;21:45.
- 29. Zamboni P, Cisno C, Marchetti F, et al Reflux elimination without any ablation or disconnection of the saphenous vein. A haemodynamic model for venous surgery. Eur J Vasc Endovasc 2001;21:361-9.
- 30. Milleret R. Great saphenous vein ablation with steam injection: results of a multicentre study. Eur J Vasc Endovasc 2013;45: 391-6.
- Elias S, Raines JK. Mechanochemical tumescentless endovenous ablation: final results of the initial clinical trial. Phlebology 2012;27:67-72.
- 32. Almeida JI, Julian JJ, Mackay E, et al. First human use of cyanoacrylate adhesive for treatment of saphenous vein incompetence. J Vasc Surg 2013;1:174-180.
- Zamboni P, Menegatti E, Occhionorelli S, Salvi F. The controversy on chronic cerebrospinal venous insufficiency. Veins & Lymphatics 2013;2:e14.
- EINSTEIN Investigators, Bauersachs R, Berkowitz SD, et al. Oral rivaroxaban for symptomatic venous thromboembolism. New Engl J Med 2010;363:2499-510.
- 35. Uhl JF, Verdeille S, Martin-Bouyer Y. Three-dimensional spiral CT venography for the pre-operative assessment of varicose patients. Vasa-J Vascular Dis 2003;32: 91-4.
- Neglén P. Endovascular treatment of chronic iliofemoral venous obstruction. A review. Phlebolymphology 2003;43:204-11.

