# End to End Urethroplasty After Urethral Uventa Stent Stricture: The First Case Report

Jalil Hosseini<sup>1</sup>, Ali Tayebi-azar<sup>2,3</sup>, Amir Hossein Rahavian<sup>2</sup>, Saleh Ghiasy<sup>2,4</sup>\*

Nowadays there is not any specific technique for repairing the recurrent urethral stricture with retained urethral stent. We report a 49 year-old man with history of end to end urethroplasty 11 years ago who was referred with urethral stricture. He refused to undergo urethroplasty again, so the stricture was managed by Uventa stent insertion which failed after six months. Finally the patient underwent end to end urethroplasty with complete excision of the obstructed urethra, stent and surrounding periurethral fibrosis. End to end urethroplasty post Uventa stent stricture is an available option with good postoperative outcomes.

Keywords: urethroplasty; strictures; Uventa Stent; spongiofibrosis

# **INTRODUCTION**

In 1988, Milroy et al introduced the urethral stents and their usage in treatment of urethral strictures<sup>(1)</sup>. First of all Urolume stent placement was popular among urologists in the 1990's as a minimally invasive therapy for short bulbar strictures with promising early results in the absence of extensive periurethral fibrosis<sup>(2)</sup>. But long-term follow up revealed a high failure rate<sup>(2)</sup>. After introduction of Urolume stent, so many different urethral stents like Wallstent<sup>(3)</sup>, Self-Expandable, Self-Reinforced Poly-L-Lactic Acid Urethral Stent<sup>(4)</sup> were introduced with controversial results. The most important complications of these stents are restenosis, recurrent genitourinary infections, stone encrustation, pain, and sexual complaints<sup>(5)</sup>. Finally Taewoong medical instrument company in south Korea described Uventa urethral stent in 2016 (**Figure 1**).

Nowadays there is not a definite management for recurrent urethral stricture with retained urethral stent. Different techniques has been described up to the surgery circumstances and surgeons' preference <sup>(6)</sup>.

This report describes the surgical challenges for management of a patient with a history of end to end urethroplasty followed by stent placement that was complicated with stricture and in-growing tissue, which was successfully re-operated.

### CASE PRESENTATION

A 49 year-old man, known case of urethral stricture due to straddle injury during cycling at the age of 15, underwent end to end urethroplasty 11 years ago. This data was gained throughout patient's history and medical reports. One year after operation, anastomotic site stricture was diagnosed, so he underwent direct vision urethrotomy once and cystoscopy-dilatation for six times. Two years ago, regarding to recurrence of stricture, the patient was suggested to undergo urethroplasty again, but he did not accept; so Uventa urethral stent was inserted. Six months after stent insertion, the patient was candidate for stent extraction which failed after two attempts. Trochar cys-



Figure 1. UVENTA<sup>™</sup> Urethral Stent (Taewoong medical instrument company, South Korea)

<sup>3</sup>Nephrology and Kidney transplant Research Center, Urmia University of Medical Sciences, Urmia, Iran

<sup>4</sup>Department of Urology, Shohada-e-Tajrish hospital, Shahid Beheshti University of Medical Sciences, Tehran, Iran.

\*Correspondence: Infertility and Reproductive Health Research Center (IRHRC), Shahid Beheshti Medical Science University, Iran. Telfax +98 2122712234, Mob +98 9128198037. Email;Saleh.ghiasy@sbmu.ac.ir.

Received October 2018 & Accepted May 2019

<sup>&</sup>lt;sup>1</sup>Reconstructive Urology Department, Shohada e Tajrish hospital, Shahid Beheshti Medical Science University, Iran. <sup>2</sup>Infertility and Reproductive Health Research Center (IRHRC), ShahidBeheshti Medical ScienceUniversity, Iran.

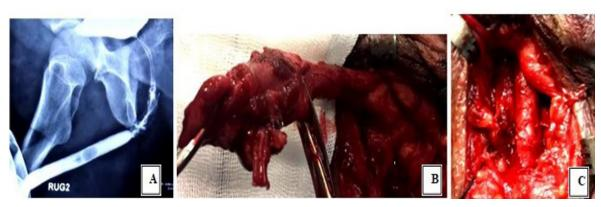

Figure 2. A) urethral stricture at the site of stent in RUG (white arrow), B) stenthyperplasic overgrowth (white arrow), C) End to End urethroplasty.

tostomy was performed. A complete workup including flexible cystoscopy and RUG-VCUG (**Figure 2A**) was done. . Finally he underwent end to end urethroplasty and excision of stent.

Complete excision of the obstructed urethra containing the stent (**Figure 2B**) with the surrounding periurethral fibrosis was done followed by one-stage end to end urethroplasty (**Figure 2C**).

We took a written consent from patient to report his images and information for promotion of knowledge.

### DISCUSSION

In literature, delayed surgery with primary anastomosis is introduced as the best option with high success rate for treatment of post urethroplasty urethral strictures, however the patient did not accept to undergo urethroplasty before stenting.

plasty before stenting. Hussain et al. reported that the prevalence of stent related complications is 55%. The most common complications were re-stenosis and post-void dribbling (32%) and recurrent urinary tract infection (27%); whereas perineal pain and dysuria were other complications. In total, 45% of their patients had more than one complication, and 45% of them required operative intervention. Open stent extraction was required in  $8.3\%^{(2)}$ . Previous case series revealed that 33% of patients whom underwent post stent extraction urethroplasty had acceptable outcomes in the short-term follow-up<sup>(7)</sup>.

Commonly buccal mucosal graft urethroplasty is used for patients with urethral stenosis without obstruction while in our patient, the urethral lumen was blind and because of the length of stricture. We could not perform augmented urethroplasty.

The decision about how to perform stent retrieval is difficult and the management of these patients is different and depends on some factors such as the severity of fibrosis, the length of stricture and the patient concrete topography<sup>(6,8)</sup>. With respect to which is the most optimal technique to extract the retained stent at the time of a definitive reconstruction, en-block urethral excision was better than urethral preservation and removal<sup>(6)</sup>.

### CONCLUSIONS

To our knowledge we report the first end to end urethroplasty post Uventa stent stricture by complete excision of the obstructed urethra containing the stent and surrounding periurethral fibrosis. Commonly buccal mucosal graft urethroplasty is used for patients with urethral stenosis without obstruction while in our patient, the urethral lumen was blind and because of the length of stricture, we could not perform augmented urethroplasty.

Our final decision regarding to patient's consent was end to end Urethroplasty. Our experience confirms that a single stage urethroplasty after stricture recurrence in these patients is an available option with significantly improved postoperative clinical and patient-reported outcomes, as well as acceptable success rates.

#### ACKNOWLEDGEMENTS

We appreciate Reconstructive urology department of Shohada e Tajrish hospital staff and Vahid Shahabi who helped using data collection.

## REFERENCES

- 1. Milroy E, Cooper J, Wallsten H, et al. A new treatment for urethral strictures. The Lancet. 1988;331:1424-7.
- 2. Hussain M, Greenwell TJ, Shah J, Mundy A. Long-term results of a self-expanding wallstent in the treatment of urethral stricture. BJU int. 2004;94:1037-9.
- **3.** Baert L, Verhamme L, Van Poppel H, Vandeursen H, Baert J. Long-term consequences of urethral stents. J Urol. 1993;150:853-5.
- 4. Isotalo T, Tammela TL, Talja M, Valimaa T, Tormala P. A bioabsorbable self-expandable, self-reinforced poly-l-lactic acid urethral stent for recurrent urethral strictures: a preliminary report. J Urol. 1998;160:2033-6.
- 5. Palminteri E, Gacci M, Berdondini E, Poluzzi M, Franco G, Gentile V. Management of urethral stent failure for recurrent anterior urethral strictures. Eur Urol. 2010;57:615-21.
- 6. Angulo JC, Kulkarni S, Pankaj J, et al. Urethroplasty After Urethral Urolume Stent: An International Multicenter Experience. Urology. 2018.
- 7. Fisher MB, Santucci RA. Extraction of UroLume endoprosthesis with one-stage urethral reconstruction using buccal mucosa.

Urology. 2006;67:423. e9-. e10.

8. Gobbi D, Leon FF, Gnech M, et al. Management of Congenital Urethral Strictures In Infants. Case Series. Urol J. 2019.