Bilateral Primary Renal Lymphoma Presented as Homogenous Renal Enlargement And Acute Interstitial Nephritis

Lei Wei, Hanmin Wang, Di Wang, Feng Ma, Li Li, Shiren Sun*

Primary renal lymphoma(PRL) is an extremely rare form of extranodal lymphoma andexhibitsas single (10-20%), multifocal nodules (60%), renal invasion from contiguous retroperitoneal disease (25-30%), diffuse infiltration (20%) or perirenal involvement (10%)[1]. Here we report a case of bilateral primary renal lymphoma in a 13 year-old boy who presented with homogenous nephromegaly and acute interstitial nephritis(AIN). The renal biopsy revealed primary renal T lymphoblastic lymphoma. Hyper-CVAD regimen was initiated and the renal function had been recovered after the first round of chemotherapy. To our knowledge, there have only been three reports of primary renal T lymphoblastic lymphoma including ours so far. All the three patients were young and showed as AIN and bilateral renal enlargement. We also reviewed 16 cases of PRL presenting with AIN and enlarged kidneys that have been reported since 1997. Although PRL is quite rare, it must be taken into account when making a differential diagnosis of AIN. Renal biopsy is the gold standard and intensive chemotherapy can preserve the renal function.

Keywords: lymphoma; renal mass; interstitial nephritis

INTRODUCTION

Primary renal lymphoma (PRL) is an extremely rare form of extranodal lymphoma and exhibits as single (10-20%), multifocal nodules (60%), renal invasion from contiguous retroperitoneal disease (25-30%), diffuse infiltration (20%) or perirenal involvement (10%)⁽¹⁾. Here we report a case of bilateral primary renal lymphoma in a 13 year-old boy who presented with homogenous nephromegaly and acute interstitial nephritis(AIN). The renal biopsy revealed primary renal T lymphoblastic lymphoma. Hyper-CVAD regimen was initiated and the renal function had been recovered after the first round of chemotherapy. To our knowledge, there have only been three reports of primary renal T lymphoblastic lymphoma including ours so far. All the three patients were young and showed as AIN and bilateral renal enlargement. We also reviewed 16 cases of PRL presenting with AIN and en-

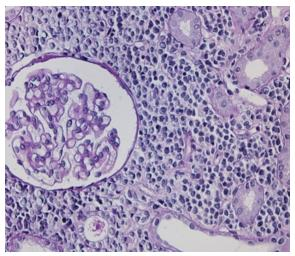

Figure 1. Histopathological examination of core biopsy specimen showing diffuse infiltration of interstitium by monomorphous atypical lymphocytes(H&E, x200 magnification)

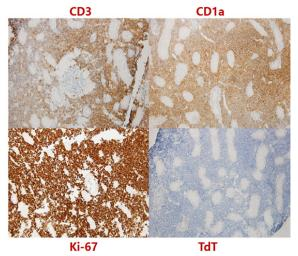

Figure 2. Immunohistological stainings showed that the neoplastic cells were positive for CD3+, CD1a+ and Ki-67 and negative for Tdt. (x200 magnification).

Department of Nephrology, Xijing Hospital, Xi'an, Shaanxi 7100032, China.

*Correspondence: Department of Nephrology, Xijng Hospital, No.127, Changle Road, Xi'an, Shaanxi7100032,

P. R. China. E-mail: sunshiren@medmail.com.cn.

Received May 2018 & Accepted December 2018

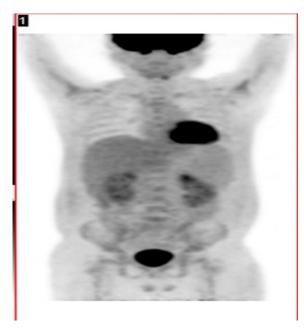

Figure 3. PET demonstrated enlarged kidneys with abnormal intense cortical FDG accumulation and intense patchy uptake in the bone marrow of multiple bones in axial and appendicular skeleton.

larged kidneys that have been reported since 1997. Although PRL is quite rare, it must be taken into account when making a differential diagnosis of AIN. Renal biopsy is the gold standard and intensive chemotherapy can preserve the renal function.

CASE REPORT

A 13-year old boy without any medical history was admitted to our department for fatigue, anorexia, arthralgia and weight loss. Careful physical examination revealed an low-grade fever (38.2° C) and boggy swelling of his joints. There was no peripheral lymphadenopathy or hepatosplenomegaly. The routine blood tests showed elevated serum creatinine of 3.31mg/dL, uric acid of 42.62mg/dL and lactate dehydrogenase of 367U/L. He had hemoglobin of 103g/L, platelet count 185×10⁹/L, white blood cell count 10.01×10⁹/L with a differential of 70.4% neutrophils. Twenty-four hour urinary protein was 385mg/dL. Urine analysis revealed the trace protein and no red blood corpuscle. The peripheral blood smear showed no abnormal findings. Abdominal ultrasonography revealed bilateral renal symmetrical enlargement with lengths of 14cm and medulla spongy appearance. The renal biopsy was performed and showed a diffuse interstitial infiltration with lymphomatous cells compressing tubules and surrounding preserved glomeruli. Additional staining confirmed T-lymphoblastic lymphoma with CD3+ and CD1a+. Ki-67 stained more than 90% of the cells indicating a high-growth fraction (Figure 1). FDG PET-CT showed a diffusely intense FDG uptake in both kidneys with a standard uptake value of 4.84 and intense patchy uptake in the bone marrow of multiple bones in axial and appendicular skeleton

Table 1. Literature review of the 16 cases of bilateral primary renal lymphoma presenting with acute interstitial nephritis since 1997.

Age/se	x Clinical manifestations	Scr (mg/dL)	UA (mg/dL)	Pro (mg/d)	LDH (U/L)	RenalSize(cm)	Histology	Treatment	Renal function	Follow-up	Ref.
57/M	dyspnoea, anemia	-	-	-	-	-	DLBCL	R-CHOP	↑	-	9
27/F	nausea, vomiting, fever	5.18	9.23	-	644	-	DLBCL	R-CHOP	-	-	10
14/M	headache, flank pain, emesis, weight loss	5.4	17.2	-	622	28/26	DLBCL	CCG-5942	\uparrow	alive at 2 weeks	11
68/F	flank pain, dysuria	2.4	-	472	1820	14/14.5	DLBCL	-	1	died at 10 days	12
5/M	hypertension	2.0	10.3	-	6354	16.6/17.4	T-LBL	CCG-1961	-	died at 2 months	7
21/F	fever, weight loss, abdominal pain	14.60	-	-	1124	13.6/13.7	DLBCL	VACOP-B	-	-	13
47/M	fever, weakness	1.79	-	390		16.7/14.6	DLBCL	СНОР	\uparrow	alive at 1 year	14
28/M	asymptomatic	9.11	-	-	408	-	DLBCL	R-CHOP	\uparrow	alive at 3 months	15
70/M	confusion	9.42	_	_	-	-	B-LBL	-	-	-	16
23/M	chest pain, weight loss	-	-	230	-	15/15	T-LBL	VDCLP	\uparrow	alive at 2 year	8
62/M	lumbar pain, oliguria, renal failure	8.0	-	1220	919	-	DLBCL	-	-	-	17
17/M	weight loss, joint pain, flank pain, fever	5.3	9.2	-	696	20.7/19.8	NHL of B cells	COP+ COPADM	\uparrow	-	18
52/M	ankleswelling, weight gain,	4.11	-	400	-	15/15	T cell lymphoma	VAPEC-B	\uparrow	-	19
22/M	fever, weight loss	3.8	-	-	528	15/15	B-LBL	COPADEM	\uparrow	died at 1 year	20
11/F	anorexia, vomitting, weight loss, flank pain	5.79	10.1	-	-	17/17	Birkitt's lymphoma	COP+ COPADM	\uparrow	died	21
6/F	abdominal pain, fever	2.8	-	-	-	-	Peripheral T	-	-	-	22

Abbreviations: -, not provided; N, normal; \(\pi\), improved; \(\pi\), worsened; Scr, serum creatinine; UA, uric acid; Pro, proteinuria; LDH, lactate dehydrogenase; DLBCL, diffuse large B cell lymphoma; B-LBL, B lymphoblastic lymphoma; T-LBL, T lymphoblastic lymphoma; NHL, Non-Hodgkin's Lymphoma; R-CHOP, cyclophosphamide, doxorubicin, vincristine, prednisone and rituximab; VDCLP, vincristin, prednisolone, daunorubicin, cyclophosphamide, L-Asparaginase, prednisolone; COP, cyclophosphamide, vincristine, prednisolone; COPADM, cyclophosphamide, vincristine, prednisolone, adriamycin, methotrexate; Ref., reference.

(Figure 2). Bone marrow biopsy evaluation identified 16% lymphoblasts. Flow cytometry of the bone marrow identified a large population of cells expressing CD1a and Tdt. Cerebrospinal fluid specimen analysis was interpreted as unremarkable. Combining the clinical and pathological findings, the patient was diagnosed with primary renal T cell lymphoblastic lymphoma. Intensive systemic chemotherapy with hyperfractionated cyclophosphamide, vincristine, therarubicin and dexamethasone (hyper-CVAD) and intrathecal chemotherapy were determined as appropriate treatment. Three weeks after the chemotherapy, a repeated ultrasonography showed the lengths of both kidney decreased to 11cm. His serum creatinine was 1.23mg/dL and uric acid was 6.65mg/dL. The patient's renal function and uric acid kept normal until the last visit. Unfortunately, he died of pulmonary infection after allogeneic bone marrow transplantation at 17 months after diagnosis.

DISCUSSION

Acute interstitial nephritis has a large variety of etiologies including drugs, infections, autoimmune disorders and hematological diseases. Although extremely rare, acute interstitial nephritis can be a primary clinical manifestation of renal lymphoma. Drug-induced or allergic interstitial nephritis and other systemic diseases (IgG4 related disease, Sjogren syndrome etc.) should be considered in the differential diagnosis with PRL presenting with massive lymphomatous infiltration. Criteria to diagnose PRL can be concluded by the following four features: renal enlargement, lymphomatous infiltration, no nodal or extra-nodal involvement, and improved renal function after chemotherapy^(2,3). PLR is quite rare as no more than 70 cases have been reported so far⁽⁴⁾. Due to a relatively aggressive behavior and delayed diagnosis, most of the patients had a poor prognosis⁽⁵⁾. Therefore, the early diagnosis and rapid intensive treatment are essential to preserve the renal function. Majority of patients with T-LBL present with stage IV disease (80%), B symptoms (50%) and elevated serum lactate dehydrogenase (LDH) levels⁽⁶⁾. There have been only two cases of primary renal T lymphoblastic lymphoma(7,8), both with young age and enlarged kidneys, which were similar with ours. Our patient had severe hyperuricemia without hyperkalemia, hyperphosphatemia or hypocalcemia, are probably due to the high metabolite state of tumor cells, other than the tumor lysis syndrome. FDG PET-CT is unspecific tool for the diagnosis of lymphoma due to that physiologic FDG excretion in the kidneys makes the interpretation of the tracer uptake in this organ difficult. However, it shows superiority on the diagnosis of primary renal lymphoma by excluding the nodal or extra-nodal lymphoma and staging of the disease.

The present study reviewed 16 cases of bilateral primary renal lymphoma presenting with acute interstitial nephritis since 1997⁽⁷⁻²²⁾(**Table 1**). There were more male patients than female patients, with a gender ratio of 11:5. These patients aged from 5 to 70 years old, of which 10 were young patients (age < 28 years). Weight loss (7/16), fever (7/16) and flank or abdominal pain (5/16) are most common symptoms. The average renal size was 15.6cm. Most of the patients had increased LDH level. Three patients had co-infection with HCV, HBV or HIV infections. Preponderance of the cases (11/16) are B-cell lineage, and diffuse large B cell lymphoma are the most common histological type (8/16). After chemotherapy, most patients had improved renal functions. However, their prognoses were not clear with limited information.

It was postulated that the pre-existing inflammation recruits lymphoid cells into the renal parenchyma(23). However, the exact mechanisms underlying the different patterns of malignant cells infiltrating the kidney (diffuse or focal, bilateral or unilateral) remain unknown. Bilateral primary renal lymphoma presented as acute interstitial nephritis and symmetrical nephromegaly is believed to be a unique entity with specific manifestations of acute kidney injury and elevated LDH and uric acid level. In this setting renal biopsy and FDG PET-CT are useful modalities greatly contributing to the early diagnosis of PRL.

REFERENCES

- Sheth S, Ali S, Fishman E. Imaging of renal lymphoma: Patterns of disease with Pathologic correlation. Radiographics.2006;26:1151-68.
- Malbrain ML, Lambrecht GL, Daelemans R, Lins RL, Hermans P, Zachée P.Acute renal failure due to bilateral lymphomatous infiltrates. Primary extranodal non Hodgkin's lymphoma (p-EN-NHL) of the kidneys: does it really exist? Clin Nephrol. 1994;42:163-9.
- Stallone G, Infante B, Manno C, Campobasso N, Pannarale G, Schena FP. Primary renal lymphoma does exist: case report and review of the literature. J Nephrol. 2000;13:367-72.
- Chen X, Hu D, Fang L, et al. Primary renal lymphoma: A case report and literature review. Oncol Lett. 2016;12:4001-8.
- Kose F, Sakalli H, Mertsoylu H, et al. Primary renal lymphoma: report of four cases. Onkologie. 2009;32:200-2.
- Cortelazzo S, Ferreri A, Hoelzer D, Ponzoni M. Lymphoblastic lymphoma. Crit Rev Oncol Hematol. 2017;113:304-17.
- Becker AM, Bowers DC, Margraf LR, Emmons J, Baum M. Primary renal lymphoma presenting with hypertension. Pediatr Blood Cancer. 2007;48:711-3.
- Kwakernaak AJ, Hazenberg MD, Roelofs JJ, van Noesel CJ, van Oers MH, van Tellingen A.Precursor T-lymphoblastic lymphoma presenting as primary renal lymphoma with acute renal failure.NDT Plus. 2011;4:289-91.
- James TC, Shaikh H, Escuadro L, Villano JL.Bilateral primary renal lymphoma.Br J Haematol. 2008;143:1.
- Hu R, Zhang R, Miao M, Zhu K, Yang W, Liu Z. Central nervous system involvement of primary renal lymphoma with diffuse large B-cell type lymphoma.Am J Case Rep. 2013;14:292-4.
- 11. Levendoglu-Tugal O, Kroop S, Rozenblit GN, Weiss R. Primary renal lymphoma and hypercalcemia in a child.Leuk Lymphoma. 2002;43:1141-6.
- 12. Kaya A, Kanbay M, Bayrak O, et al.

- Primary renal lymphoma associated with hepatitis C virus infection. Leuk Lymphoma. 2006;47:1976-8.
- 13. Omer HA, Hussein MR.Primary renal lymphoma.Nephrology (Carlton). 2007;12:314-5.
- **14.** Li SJ, Chen HP, Chen YH, Zhang LH, Tu YM, Liu ZH. Renal involvement in non-Hodgkin lymphoma: proven by renal biopsy.PLoS One. 2014;9:e95190.
- **15.** Hughes DJ, Fitzgerald N, Sran H, et al. Acute kidney injury as a presentation of primary renal diffuse large B-celllymphoma in HIV. Int J STD AIDS. 2014;25:380-2.
- 16. de Menezes Neves PD, Machado JR, Dos Reis MA, de Paiva Marques V. Primary renal lymphoma: an uncommon diagnosis for acute kidneyfailure. Clin Kidney J. 2012;5:476-7.
- 17. Guilpain P, Delarue R, Matignon M, Noël LH, Knebelmann B, Fakhouri F. Primary Bilateral Diffuse Renal Lymphoma. Am J Hematol. 2006;81:804-5.
- **18.** Ozaltin F, Yalçin B, Orhan D, et al. An unusual cause of acute renal failure: renal lymphoma. Pediatr Nephrol. 2004;19:912-4.
- 19. O'Riordan E, Reeve R, Houghton JB, O'Donoghue DJ, Waldek S. Primary bilateral T-cell renal lymphoma presenting with sudden loss of renal function. Nephrol Dial Transplant. 2001;16:1487-9.
- Stallone G, Infante B, Manno C, Campobasso N, Pannarale G, Schena FP.Primary renal lymphoma does exist: case report and review of the literature. J Nephrol. 2000;13:367-72.
- **21.** Sieniawska M, Bialasik D, Jedrzejowski A, Sopylo B, Maldyk J.Bilateral primary renal Burkitt lymphoma in a child presenting with acute renal failure.Nephrol Dial Transplant. 1997;12:1490-2.
- 22. Neuhauser TS, Lancaster K, Haws R, et al.Rapidly progressive T cell lymphoma presenting as acute renal failure: case report and review of the literature.Pediatr Pathol Lab Med. 1997;17:449-60.
- 23. Heggermont WA, Verhoef G, Evenepoel P, et al.Clinical case report: a rare cause of acute kidney failure tissue is the issue. Acta Clin Belg. 2017;72:201-204.