# Laparoscopic Pyelolithotomy for Management of Complete Staghorn Stone of An Ectopic Pelvic Kidney

Mohammad Hossein Soltani<sup>1\*</sup>, Sepehr Hamedanchi<sup>1,2</sup>, Behnam Shakiba<sup>1</sup>, Hassan Hoshyar<sup>1</sup>

Keywords: ectopic; laparoscopy; pyelolithotomy; renal stone; staghorn.

A 40-year-old man was referred to our urology clinic due to vague abdominal pain and hematuria. Computed tomography (CT) without contrast material visualized an ectopic kidney in the left iliac fossa with a complete staghorn stone. Under general anesthesia, operation was done in supine position with a gentle lateral elevation on the right side. The surgeon stands on the right side of the patient. First, a 12 mm port was inserted at the umbilicus using the Hasson technique. After creation of pneumoperitoneum, operation was done by three 5 mm trocars were arranges as paraumbilical, the point between umbilicus and inguinal canal at left and right side.

A vertical pyelotomy incision was made over the anterior pelvic wall and then extended to a cross figure. The stone extracted intact with a laparoscopic stone grasper and placed in endobag. A short double J stent was placed via the pyelotomy incision and renal pelvis was closed using continuous 4.0 vicryl sutures. He was discharged from hospital after 3 days without any complication.

# **INTRODUCTION**

Pelvic kidney is a rare congenital renal locational anomaly with an incidence between 1/2200 and  $1/3000^{(1)}$ . The ectopic pelvic kidney is more susceptible to develop nephrolithiasis. This may be a result of the anteriorly placed pelvis, abnormal position of the uretero-pelvic junction and malrotation of the kidney<sup>(2)</sup>.

Despite the availability of many treatment modalities for the stones in pelvic kidneys, like shockwave lithotripsy (SWL), percutaneous nephrolithotomy (PNL), retrograde intrarenal surgery (RIRS), laparoscopy and open surgery; choosing the best treatment modality is still confusing<sup>(3)</sup>.

We present a patient diagnosed as ectopic pelvic kidney with complete staghorn, which was managed with laparoscopic pyelolithotomy (LPL).

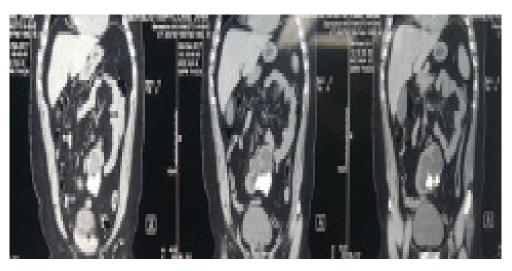

Figure1. CT scan shows a large renal calculi in an ectopic pelvic kidney.

<sup>1</sup>Endourology department of Shahid Labbafinejad Hospital, Urology and nephrology research center, Shahid Beheshti University of Medical Sciences (SBMU), Tehran, Iran.

<sup>2</sup>Urology department of Imam Khomeini Hospital, Urmia University of Medical Sciences, Urmia, Iran.

\*Correspondence: Endourology department of Shahid Labbafinejad Hospital, Urology and nephrology research center, Shahid Beheshti University of Medical Sciences (SBMU), Tehran, Iran.

E mail: mhsoltani60@gmail.com.

Received August 2017 & Accepted November 2017

Case Report 214

## **CASE REPORT**

A 40-year-old man was referred to our urology clinic due to vague abdominal pain and hematuria. In his past medical history, he had no previous history of urinary tract infection, renal stones, vesicoureteral reflux, or other renal diseases. On physical examination, no abnormalities were noted. Laboratory tests showed hematuria and sterile pyuria in urine analysis. A urine culture excluded urinary tract infection. Ultrasonography showed the ectopic left renal kidney with a large renal stone. Computed tomography (CT) without contrast material visualized an ectopic kidney in the left iliac fossa with a complete staghorn with Hounsfield unit of 1100 (**Figure 1**). The right kidney was in normal position.

After obtaining adequate informed consent, he was hospitalized in our department and planned for laparoscopic pyelolithotomy. The stone was larger than 2 cm so we decided not to perform SWL or RIRS for this patient. Also because the pelvis was extrarenal and anteriorly positioned, we preferred to choose pure laparoscopy instead of lap assisted PNL.

One gram of cephalotin was given to the patient preoperatively. Under general anesthesia, operation was done in supine position with a gentle lateral elevation on the left side. The surgeon stood on the right side of the patient. First, a 12 mm port was inserted at the umbilicus using the Hasson technique. After creation of pneumoperitoneum, operation was done through three 5 mm trocars arranged paraumbilical and the points between umbilicus and inguinal canal at left and right side.

Cecum and ascending colon were reflected medially by incising the white line of Toldt, and retroperitoneal space was entered. Renal pelvis was released and exposed. A vertical pyelotomy incision was made over the anterior pelvic wall and after several failed trials for stone extraction, extended to a cross figure. The stone extracted intact with a laparoscopic stone grasper (**Figure 2**) and placed in an endobag. A short double J stent was placed via the pyelotomy incision and renal pelvis was closed using continuous 4.0 vicryl sutures. Twelve mm port site was dilated and the endobag containing the stone was extracted (**Figure 3**). A drain was placed into the operation area through one port site, and the procedure was terminated.

The patient started oral intake after 24 hours. Drain was removed 48 hours after the operation when its output was < 30 mL. He was discharged from hospital after 3 days without any complication. Double J stent was removed under local anesthesia after 4 weeks.

#### DISCUSSION

The ectopic pelvic kidney is more susceptible to hydronephrosis and nephrolithiasis than normally positioned kidneys. The position of renal pelvis, ureteral insertion, kidney malrotation and renal vasculature can cause urine stasis and renal stone <sup>(4)</sup>. Choosing the best modality for treatment of nephrolithiasis is still a debate due to risk of injury to the aberrant vessels, adjacent organs and nerves. There are several management modalities to deal with stones of ectopic pelvic kidney like SWL, RIRS, percutaneous nephrolithotomy (PNL), laparoscopy and open surgery.

Although some studies show that SWL is a suitable option for treatment of renal stones in pelvic kidneys with stone free rate about 57% <sup>(2)</sup> there are some limitations and technical challenges for using this modality in a pelvic kidney. Pelvic kidney is surrounded by bony structures and pelvic bone interferes with shock wave transmission and results in less effectiveness of SWL. Some studies reported that SWL can be used as an effective modality in stone fragmentation, but abnormal drainage of pelvic kidney reduces stone free rate and increases residual fragments<sup>(5)</sup>. Some reports presented SWL as a first line treatment in pelvic kidney stones less than 2 cm<sup>(6)</sup>.

RIRS is another option for treatment of renal stones in pelvic kidneys, but tortuous ureter is often associates with difficulty in access to renal pelvis. The best results of SWL or RIRS are achieved in stones smaller than 2 cm in pelvic kidneys<sup>(4,7)</sup>. We did not use these modalities for our case, because the stone was a staghorn. Laparoscopic assisted PNL for the treatment of stones

in a pelvic kidney was described by Eshghi initially<sup>(8)</sup>.

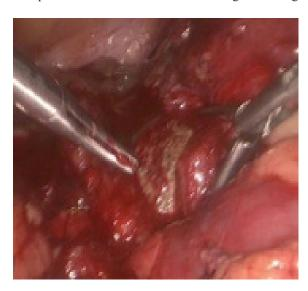

Figure 2. Twelve mm port site was dilated and the endobag containing the stone was extracted by using an Endobag.

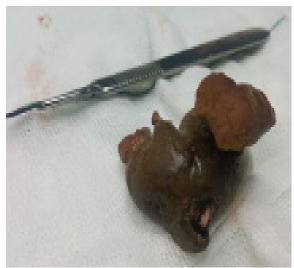

Figure 3. The extracted stone intact with a laparoscopic stone grasper.

The advantages of this modality include suitable exposure of the kidney, enhancing safe puncture and correct tract placement<sup>(4)</sup>. The majority of urologists choose this modality as preferred treatment for large stones in pelvic kidneys. In these years, successful laparoscopic pyelolithotomy for management of renal stones has advanced rapidly and some urologists prefer this modality. In comparison between PNL and LPL, risk of bleeding and nephron injury are higher in PNL related to transgression and dilation of renal parenchyma. In LPL, stones are extracted intact and stone free rate is very high in contrast to PNL in which fragmentation of stone may increase the residual fragments and decrease stone free rate<sup>(9)</sup>. It should be mentioned that LPL is appropriate approach for kidneys with anterior or laterally positioned extrarenal pelvis<sup>(10)</sup>. Also we experienced in our case that extending the pyelotomy incision will help to extract stones with complex shapes and suturing those incisions is possible through laparoscopy.

Laparoscopic pyelolithotomy can be performed intraperitoneally or retroperitoneally. Although the retroperitoneal access provides more appropriate access to the posterior aspect of the renal pelvis, avoids extensive dissection and eliminates peritoneal contamination with urine and blood, albeit it is not a suitable option in pelvic kidneys and we preferred the intraperitoneal route. Intraperitoneal approach is more familiar to urologists and provide better anatomical landmarks and large working space. Recently combination of laparoscopy and retrograde endoscopy has been used successfully for management of ureteral and pelvic stones<sup>(11,12</sup>). Simultaneous endoscopy can help to locate the stone site and displace the stone to more accessible location for laparoscopic manipulation.

In conclusion, laparoscopic pyelolithotomy is a safe and effective treatment modality and can be proposed as the first line treatment for staghorn stones in ectopic pelvic kidneys with anteriorly positioned large extrarenal pelvis with minimal bleeding and renal parenchymal injury.

### REFERENCES

- Zafar FS, Lingeman JS. Value of laparoscopy in the management of calculi complicating renal malformations. J Endourol 1996;10:379 –83.
- Tunc L, Tokgoz H, Tan MO, Kupeli B, Karaglan U, Bozkirli I. Stones in anomalous kidneys: resuts of treatment by shock wave lithotripsy in 150 patients. Int J Urol. 2004;11:831-6.
- 3. Ergin G, Kirac M, Unsal A, Kopru B, Yordam M, Biri H. Surgical management of urinary stones with abnormal kidney anatomy. Kaohsiung J Med Sci. 2017 Apr;33:207-11.
- 4. Cinman NM, Okeke Z, Smith AD. Pelvic kidney: associated diseases and treatment. J Endourol. 2007 Aug;21:836-42
- 5. Theiss M, Wirth MP, Frohmuller HG. Extracorporeal shock wave lithotripsy in patients with renal malformations. Br J Urol 1993;72:534–38.
- 6. Ahangar S, Durrani AM, Qadri SJ, Patloo AM, Ganaie RG, Khan M. Laparoscopic

- 7. Ölçücüoğlu E, Çamtosun A, Biçer S, Bayraktar AM. Laparoscopic pyelolithotomy in a horseshoe kidney. Turk J Urol. 2014 Dec;40:240-4.
- 8. Eshghi AM, Roth JS, Smith AD. Percutaneous transperitoneal approach to a pelvic kidney for endourological removal of staghorn calculus. J Urol 1985;134:525–27.
- **9.** Haggag YM, Morsy G, Badr MM, Al Emam AB, Farid M, Etafy M. Comparative study of laparoscopic pyelolithotomy versus percutaneous nephrolithotomy in the management of large renal pelvic stones. Can Urol Assoc J. 2013 Mar-Apr;7:E171-5.
- Sahin S, Resorlu B, Atar FA, Eksi M, Sener NC, Tugcu V. Laparoscopic Ureterolithotomy with Concomitant Pyelolithotomy Using Flexible Cystoscope.Urol J. 2016 10;13:2833-6.
- 11. Jurkiewicz B, Zabkowski T, Jobs K, Samotyjek J, Jung A. Combined Use of Pyelolithotomy and Endoscopy: An Alternative Surgical Treatment for Staghorn Urolithiasis in Children. Urol J. 2016;13:2599-604
- 12. Soltani MH, Simforoosh N, Nouralizadeh A, Sotoudeh M, Mollakoochakian MJ, Shemshaki HR. Laparoscopic Pyelolithotomy in Children Less Than Two Years Old with Large Renal Stones: Initial Series. Urol J. 2016;13:2837-40.