Urachal Adenocarcinoma

Big Dimensions Without Involvement of the Bladder Wall

Enis Rauf Coskuner, ¹ Burak Ozkan, ² Veli Yalcin ²

¹ School of Medicine, Acibadem University; Department of Urology, Acibadem Bakirkoy Hospital, Istanbul, Turkey ² Department of Urology, Acibadem Bakirkoy Hospital, Istanbul, Turkey **Keywords:** urachus, urachal adenocarcinoma, urinary bladder neoplasms

INTRODUCTION

Trachal adenocarcinoma is a very rare type of all the bladder neoplasms, typically arises in the remnant of the allantoic stalk. Its annual incidence is estimated to be 1 in 5 million individuals and the majority of patients are in the 5th and 6th decades of life with presenting symptoms of mucusuria, hematuria, irritative voiding symptoms, and palpable suprapubic mass.⁽¹⁾

Urachal adenocarcinomas typically involves the wall of the bladder and may exhibit ulceration of the overlying urothelium. We here report a case with a huge dimensions of urachal adenocarcinoma without involvement of the bladder wall.

CASE REPORT

A 52-year-old man presented to our clinic with vague suprapubic pain. Physical examination revealed a midline infra-umbilical mass. Ultrasonographic evaluations showed that it was not consistent with an obstructed bladder. Computed tomography and magnetic resonance imaging demonstrated lower abdominal wall mass extending from the dome of the bladder to the umblicus (Figure 1). Contrast enhancment and calcification were the typical characteristics of the mass to evaluate it as a malignancy. There was only an irregularity at the dome of the bladder without a sign of involvement.

The patient underwent partial cystectomy with resection of the urachus, posterior rectus fascia, and overlying peritoneum. The tumor measured $9 \times 6.5 \times 5$ cm with a weight of 77 g. A bilateral pelvic lymph node dissection was performed. Frozen section of the bladder margin was negative.

Corresponding Author:

Enis Rauf Coskuner, MD School of Medicine, Acibadem University; Department of Urology, Acibadem Bakirkoy Hospital, Halit Ziya Usakligil Cad. No: 1, 34140 Bakirkoy, Istanbul, Turkey

Tel: +90 542 421 55 50 E-mail: enisraufcoskuner@ hotmail.com

Received May 2010 Accepted December 2010

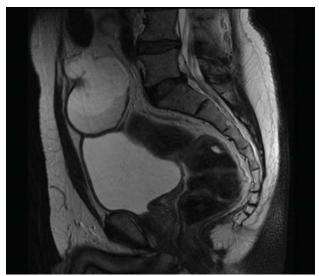

Figure 1. Magnetic resonance imaging showing a supravesical mass

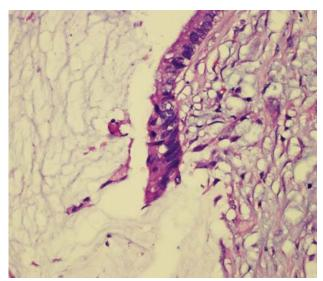

Figure 2. Microscopic view of the urachal adenocarcinoma.

The duration of catheterization and hospital stay were 5 days. There were no intra-or postoperative complications. Final histopathology confirmed enteric type urachal adenocarcinoma with abundant mucin formation (Figure 2). Further staging with computed tomography and bone scan was negative for distant metastases.

After evaluation in our department of oncology, we did not need any chemotherapy or radiation. The patient remains free from the disease after a 12-month follow-up period.

DISCUSSION

The natural disease course of urachal adenocarcinoma is hampered by the paucity of reported cases. Urachal adenocarcinomas typically involve the bladder wall and exhibit any kind of deformation of the mucosal layer. Their size ranges from a small mass to a bulky tumor. The clinicopathologic criteria for diagnosing urachal adenocarcinoma are tumor location in the bladder wall, demarcation line between tumor and surface epithelium, and exclusion of a primary adenocarcinoma in another location with secondary bladder involvement. (3,4) In one recent report of 130 patients with urachal masses, two predictors for malignancy were found; age over 55 years and presence of hematuria. No survival difference was identified between partial cystectomy and radical cystectomy. The 5-year cancer-specific survival rate was 49%. Surgical margins and tumor grade were independent predictors of mortality.(5)

Urachal adenocarcinomas' response to radiotherapy and chemotherapy is modest and the only effective therapeutic approach is surgical eradication. (6) Its poor prognosis is duo to late presentation of symptoms leading to advanced stage at diagnosis, a propensity of early local invasion, and distal metastasis.

Our case is a rare one of a big, enteric type urachal adenocarcinoma, with abundant mucin formation, but without the bladder wall involvement. We could not see enough data about the dimensions of urachal adenocarcinomas and their behaviors. Tumor size and its influence on the tumor behavior is another subject to examine for large serial ones.

CONFLICT OF INTEREST

None declared.

REFERENCES

- Cho SY, Moon KC, Park JH, Kwak C, Kim HH, Ku JH. Outcomes of Korean patients with clinically localized urachal or nonurachal adenocarcinoma of the bladder. Urol Oncol. 2011.
- Hong SH, Kim JC, Hwang TK. Laparoscopic partial cystectomy with en bloc resection of the urachus for urachal adenocarcinoma. Int J Urol. 2007;14:963-5.
- 3. Johnson DE, Hodge GB, Abdul-Karim FW, Ayala AG. Urachal carcinoma. Urology. 1985;26:218-21.
- Grignon DJ, Ro JY, Ayala AG, Johnson DE, Ordonez NG. Primary adenocarcinoma of the urinary bladder. A clinicopathologic analysis of 72 cases. Cancer. 1991;67:2165-72.
- Ashley RA, Inman BA, Sebo TJ, et al. Urachal carcinoma: clinicopathologic features and long-term outcomes of an aggressive malignancy. Cancer. 2006;107:712-20.
- Siefker-Radtke AO, Gee J, Shen Y, et al. Multimodality management of urachal carcinoma: the M. D. Anderson Cancer Center experience. J Urol. 2003;169:1295-8.