# Double Ureter and Duplex System A Cadaver and Radiological Study

Prakash,<sup>1</sup> Thimmiah Rajini,<sup>1</sup> Jayanthi Venkatiah,<sup>1</sup> Ajay Kumar Bhardwaj,<sup>2</sup> Deepak Kumar Singh,<sup>3</sup> Gajendra Singh<sup>4</sup>

**Purpose:** To study the prevalence of duplex system and double ureter in cadavers and intravenous pyelograms in Indian population.

**Materials and Methods:** Fifty cadavers were dissected and 50 intravenous pyelograms were examined on both (right and left) sides for the presence of duplex system and double ureter.

**Results:** One male cadaver aged 43 years showed complete double ureter and duplex system on the right side and incomplete double ureter and duplex system on the left side. Another male cadaver aged 56 years showed incomplete double ureter and duplex system only on the right side. An intravenous pyelogram of a 43-year-old man showed incomplete double ureter along with duplex system on the right side.

**Conclusion:** Developmental anomalies of the kidney, ureter, and urinary bladder should be kept in mind and promptly detected before the manifestations of aforementioned complications increase the morbidity of the affected individuals.

Keywords: ureter, cadaver, anatomy, dissection

Urol J. 2011;8:145-8. www.uj.unrc.ir

#### INTRODUCTION

Underlying embryological basis can be explained as development of two ureteral buds separately from a single mesonephric duct give rise to a duplex kidney with complete ureteral duplication. On the other hand, bifurcation of a single ureteral bud proximal to the ampulla (distal dilated part) gives rise to a duplex kidney with a bifid pelvis or ureter. (1) Double ureter, with the prevalence of 0.1% to 3%, (2,3) has been reported by various authors. (1,4-8)

Duplex system is explained as the kidney with two pyelocaliceal systems, which may have either single or bifid ureter (partial duplication) or double ureter draining separately into the urinary

bladder (complete duplication), with a single renal parenchyma that is drained by two pyelocaliceal systems.<sup>(9)</sup>

Double ureter and duplex system reported in the literature time and again have potential for future complications, such as the collecting system obstruction, lithiasis, ureterocele, and vesicoureteral reflux. (10-16) Hence, their early detection may be helpful in better management and increased survival rates.

Lee and colleagues through three-dimensional reconstructed computed tomography urography demonstrated that duplicated ureters on the right side joined at the upper proximal part of the

<sup>1</sup>Department of Anatomy, Vydehi Institute of Medical Sciences and Research Center, Whitefield, Bangalore, Kannataka, India

<sup>2</sup>Department of Ophthalmology, Katihar Medical College, Katihar, India

<sup>3</sup>Department of Biophysics, Santosh Medical College, Ghaziabad, UP, India

<sup>4</sup>Department of Anatomy, Institute of Medical Sciences, Banaras Hindu University, Varanasi U.P., India

Corresponding Author:
Prakash, MD
Department of Anatomy, Vydehi
Institute of Medical Sciences and
Research Center,
Whitefield, Bangalore, Karnataka,
India, 560066
Tel: +91 948 022 9670
E-mail: prakashrinku@rediffmail.com

Received March 2010 Accepted January 2011 ureter and duplicated ureters on the left side put together just above the ureterovesical junction. (17) Sun and associates presented one case of blindending bifid ureter originating from the middle third of the ureter. (18) Hasçalık and coworkers reported ureteral duplication with coexistent uterine myoma and colon adenocarcinoma in a young woman. (19) A case of double ureter and renal pelvis associated with double superior vena cava has been reported earlier. (3)

Sufficient information is lacking regarding study of duplex system and double ureter in Indian population. Cadaver study is important and relevant even in modern era of imaging techniques. Hence, present study was performed to study the prevalence of duplex system and double ureter in cadavers and intravenous pyelograms in Indian population.

#### MATERIALS AND METHODS

Properly embalmed and formalin-fixed cadavers were selected for the present study. Fifty cadavers, 38 men and 12 women, with the age range of 19 to 74 years, were dissected in the abdomen region. Skin incision was followed by fascia (superficial and deep) and muscles to expose the kidney, ureter, and urinary bladder. Each cadaver was examined on both (right and left) sides for the presence of duplex system and double ureter.

Fifty intravenous pyelograms (29 men and 21 women, in the age range of 16 to 65 years) collected from the radio-diagnosis department of our institute were studied for presence of double ureter and duplex system.

# **RESULTS**

Double ureter and duplex system were seen in a male cadaver aged 43 years (Figure 1). On the right side of the cadaver, the ureter draining the upper pole opened in the urinary bladder inferior and medial to the opening of the ureter draining the lower pole of the kidney. On the contrary, incomplete double ureter (Y-shaped), which joined in the middle of the duplex system was present on the left side of the aforementioned cadaver. The Y-shaped incomplete ureter on the left side was opening through a single opening on

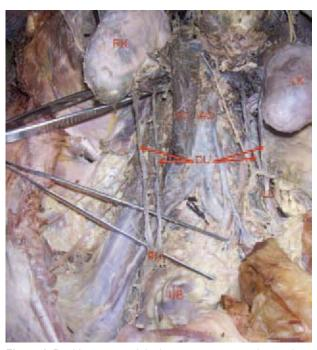

**Figure 1.** Double ureter and duplex system are seen in a male cadaver. RK, indicates right kidney; LK, left kidney; IVC, inferior vena cava; AO, abdominal aorta; DU, double ureter; LU, left ureter, RU, right ureter; and UB, urinary bladder.

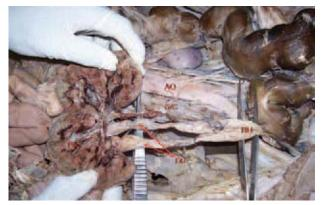

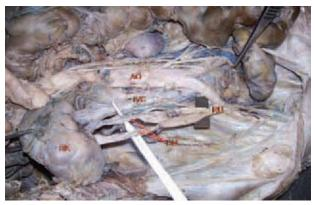

Figures 2 and 3. Incomplete double ureter (Y-shaped) in a male cadaver, which joined in the middle of the duplex system only on the right side. RK, indicates right kidney; IVC, inferior vena cava; AO, abdominal aorta; DU, double ureter; and RU, right ureter.

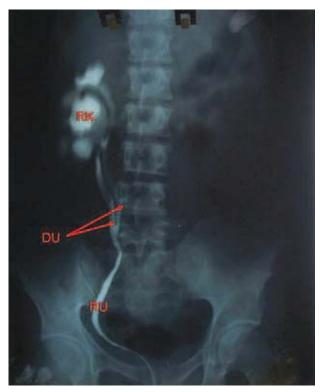

**Figure 4.** An intravenous pyelogram of a 43-year-old man with incomplete double ureter along with duplex system on the right side. RK, indicates right kidney; DU, double ureter; and RU, right ureter.

the posterior surface of the urinary bladder.

Another male cadaver aged 56 years showed incomplete double ureter (Y-shaped), which joined in the middle of the duplex system only on the right side (Figures 2 and 3). In the remaining 48 cadavers, single ureter and collecting system were present on both the right and left sides. An intravenous pyelogram of a 43-year-old man showed incomplete double ureter along with duplex system on the right side (Figure 4).

#### DISCUSSION

Ureteral bud develops as an outgrowth from the mesonephric duct and ascends with increase in vertical length till it fuses with metanephric blastoma, which gives rise to future adult ureter and kidney. (1) Sun and colleagues suggested that if two ureteral buds form and one fails to contact with the metanephrogenic blastema, the blindending bifid ureter with double ureteral orifices presents. (18)

According to Dähnert, the prevalence of partial

duplication of the ureter is three times more than complete duplication of the ureters as found on urograms. (2) Of 50 studied intravenous pyelograms in our study, incomplete duplication was observed on the right side of one subject. On the other hand, of 50 cadavers in our study, complete duplication of the ureter was observed on the right side of one cadaver. Furthermore, partial duplication was observed on the right side of one cadaver and left side of another one.

Dähnert reported that occurrence of complete duplication in first-degree relatives of a patient with complete duplication of the ureters is sixty times more likely. (2) Hasçalık and associates reported that ureteral duplication may be genetically determined by an autosomal dominant trait with incomplete penetrance. (19) On the contrary, Bruno and colleagues opined that ureteropelvic obstruction is more common when a duplex kidney exists and can be inherited as an autosomal dominant pattern. (20)

In approximately 85% of subjects with complete double ureters, according to Weigert-Meyer rule, the orifices of the ureters draining the upper pole open inferior and medial to the orifice draining the lower pole of the kidney. The same finding was observed in our study.

In a duplex kidney drained by double ureter, the lower pole system is dominant in majority of the individuals; and hence the lower moiety is more frequently affected in pelvic-ureteric junction obstruction as compared to the upper moiety. (8) A duplex kidney with ureterocele can be associated with vesicoureteral reflux in the lower pole of the duplex system. (21) Ureteropelvic junction obstruction can be associated with anomalies of the renal system. (22) Vesicoureteral obstruction reflux involving the lower pole in a duplex system usually results from maldevelopment of the valve mechanisms. On the other hand, stenosis of the upper pole ureteral orifice results in hydronephrosis involving the upper pole of the duplex system. Mahajan and associates suggested that a duplex renal system associated with massive dilatation of the upper pole moiety may result from either vesicoureteral reflux or error in development. (23)

# CONCLUSION

Developmental anomalies of the kidney, ureter, and urinary bladder should be kept in mind and promptly detected before the manifestations of aforementioned complications increase the morbidity of the affected individuals.

# CONFLICT OF INTEREST

None declared.

# REFERENCES

- Dalla Palma L, Bazzocchi M, Cressa C, Tommasini G. Radiological anatomy of the kidney revisited. Br J Radiol. 1990;63:680-90.
- Dähnert W. Radiology review manual. 6 ed. Philadelphia: Lipincott Williams Wilkins; 2007.
- Tohno S, Azuma C, Tohno Y, et al. A case of double renal pelves and ureters associated with double superior venae cavae. J Nara Med Assoc. 2008183-7.
- Braga LH, Moriya K, El-Hout Y, Farhat WA. Ureteral duplication with lower pole ureteropelvic junction obstruction: laparoscopic pyeloureterostomy as alternative to open approach in children. Urology. 2009;73:374-6; discussion 6.
- Ochoa Urdangarain O, Hermida Perez JA, Montes de Oca JO, Miranda Rosales F, Rivero Garcia C. [Complete triple ureter. Case report]. Arch Esp Urol. 2006;59:284-7.
- Dominici A, Travaglini F, Maleci M, di Cello V, Rizzo M. Giant stone in a complete duplex ureter with ureterocele. A case report. Urol Int. 2003;71:336-7.
- Lackgren G, Wahlin N, Skoldenberg E, Neveus T, Stenberg A. Endoscopic treatment of vesicoureteral reflux with dextranomer/hyaluronic acid copolymer is effective in either double ureters or a small kidney. J Urol. 2003;170:1551-5; discussion 5.
- 8. Horst M, Smith GH. Pelvi-ureteric junction obstruction in duplex kidneys. BJU Int. 2008;101:1580-4.
- Glassberg KI, Braren V, Duckett JW, et al. Suggested terminology for duplex systems, ectopic ureters and ureteroceles. J Urol. 1984;132:1153-4.
- Chacko JK, Koyle MA, Mingin GC, Furness PD, 3rd. Ipsilateral ureteroureterostomy in the surgical management of the severely dilated ureter in ureteral duplication. J Urol. 2007;178:1689-92.

- Chertin B, Mohanan N, Farkas A, Puri P. Endoscopic treatment of vesicoureteral reflux associated with ureterocele. J Urol. 2007;178:1594-7.
- Lebowitz RL, Avni FE. Misleading appearances in pediatric uroradiology. Pediatr Radiol. 1980;10:15-31.
- Morgan CL, Grossman H, Trought WS, Oddson TA. Ultrasonic diagnosis of obstructed renal duplication and ureterocele. South Med J. 1980;73:1016-9.
- Avni FE, Nicaise N, Hall M, et al. The role of MR imaging for the assessment of complicated duplex kidneys in children: preliminary report. Pediatr Radiol. 2001;31:215-23
- Wu F, Snow B, Taylor A, Jr. Potential pitfall of DMSA scintigraphy in patients with ureteral duplication. J Nucl Med. 1986;27:1154-6.
- Raman SS, Pojchamarnwiputh S, Muangsomboon K, Schulam PG, Gritsch HA, Lu DS. Surgically relevant normal and variant renal parenchymal and vascular anatomy in preoperative 16-MDCT evaluation of potential laparoscopic renal donors. AJR Am J Roentgenol. 2007;188:105-14.
- Lee S, Kim W, Kang KP, et al. Bilateral incomplete double ureters. Nephrol Dial Transplant. 2007;22:2720-1.
- Sun MH, Kung KL, Tsai HM, Lin YM. Blindending bifid ureter and its embryological correlation: a case report. Chin J Radiol. 2002;27:263-6.
- Hasçalık Ş, Celik Ö, Yılmaz M, Kırımlıoglu H. Coexistent Uterine Myoma, Colon Adenocarcinoma Ureteral Duplication in A Young Female Patient. İnönü Üniversitesi Tıp Fakültesi Dergisi. 2004;11:181-3.
- Bruno D, Delvecchio FC, Preminger GM. Successful management of lower-pole moiety ureteropelvic junction obstruction in a partially duplicated collecting system using minimally invasive retrograde endoscopic techniques. J Endourol. 2000;14:727-30.
- Calisti A, Oriolo L, Pisera A, Perrotta ML, Miele V. [Ureterocele associated to duplex system: an individualized approach to endoscopic incision]. Minerva Pediatr. 2002;54:449-53.
- Modi P, Goel R, Rizvi SJ. Case report: laparoscopic pyeloplasty for ureteropelvic junction obstruction of lower moiety in duplex system. J Endourol. 2007;21:1037-40.
- Mahajan NN, Sahay S, Kale A, Nasre M. Unilateral upper-pole giant hydroureter in a duplex renal system: an incidental finding in cesarean section. Arch Gynecol Obstet. 2008;278:149-51.