1	SUBMITTED 14 MAR 23
2	REVISIONS REQ. 1 MAY & 21 MAY 23; REVISIONS RECD. 5 MAY & 29 MAY 23
3	ACCEPTED 6 JUN 23
4	ONLINE-FIRST: JUNE 2023
5	DOI: https://doi.org/10.18295/squmj.6.2023.042
6	
7	Supra-Sternal Notch Tuberculous Abscess in Child
8	Mohamed Bhairis, <sup>1</sup> Massine El Hammoumi, <sup>1</sup> Meryem Kabiri, <sup>2,3</sup>
9	*El Hassane Kabiri, <sup>1,3</sup>
10	
11	<sup>1</sup> Department of Thoracic Surgery, Mohammed V Military Teaching Hospital, Rabat, Morocco;
12	<sup>2</sup> Department of Pediatrics, Rabat Children Hospital, Rabat, Morocco; <sup>3</sup> Faculté de Médecine et de
13	Pharmacie, Université Mohammed V, Rabat, Morocco
14	*Corresponding Author's e-mail: <u>hassankabiri@yahoo.com</u>
15	
16	A 14-year-old student boy was referred to our thoracic surgery department at a university hospital
17	in Rabat, Morocco (November 2019) for a growing swelling of the suprasternal notch observed five
18	weeks prior to his admission to our department (Figure: 1A). The vaccination protocol was complete
19	including bacillus Calmette-Guérin (BCG). Clinical examination showed a well-limited, fluctuating
20	swelling, 10 cm in diameter, located in the suprasternal notch, without movement on swallowing,
21	and without associated cervical or axillary nodes. Blood tests were normal, except for an elevated
22	erythrocyte sedimentation rate (45 mm/h). An ultrasound of the neck revealed a collection of thick
23	fluid independent of the thyroid gland. Neck and thorax Computed tomography (CT) scan shows a
24	fluid collection with densification of anterior and superior cervicothoracic fat.
25	
26	Anterior and superior cervicothoracic fat measuring approximately $125 \times 71 \times 52$ mm (Figure 1 B).
27	Fine-needle aspiration and cytology (FNAC) were performed with pus aspiration; With negative
28	microbiologic evaluation and cultures, the patient underwent surgical debridement (Figure 1 C).
29	Histopathologic examination (Figure 1D) showed the presence of a giganto-cellular granuloma with
30	caseous necrosis; mycobacterium tuberculosis culture was negative and the diagnosis of tuberculosis
31	was confirmed by rapid PCR assay.
32	
33	The patient received anti-tubercular treatment: 2 months of Rifampicin (R)-Isoniasid (H) -
34	Pyrazinamide (Z) and 4 months of Rifampicin - Isoniasid (2RHZ- 4RH) with a good clinical
35	response.

36

37 Written consent of the patient has been obtained for publication.

38 39

## Comment

- 40 Tuberculosis can involve and disseminate all organs; chest wall tuberculosis is a rare extrapulmonary
- 41 localization and reaching 20-40% of all tuberculosis cases.

42

- 43 Chest wall tuberculosis is a rare extrapulmonary location and accounts for 1-5% of all
- 44 musculoskeletal involvement<sup>1</sup>. Isolated supra-sternal soft tissue tuberculous cold abscess is
- 45 exceptional. Differential diagnosis includes thyroid swelling<sup>2,3</sup> vascular malformations, thyroglossal
- 46 duct cysts, dermoid cysts, or reactive and infectious lymphadenitis.
- 47 In the PubMed database Khalil<sup>4</sup>, Vijay<sup>2</sup> and Asayama<sup>3</sup> reported respectively three, one and one case
- 48 of suprasternal Notch2-4. it has been more described in immunocompetent individuals but
- 49 immunosuppression should be researched in all cases . The clinical expression is dominated by
- swelling, sometimes there is sternal pain<sup>2</sup>.

51

- 52 Chest CT is the best examination to demonstrate the presence of costal or sternal lysis,
- 53 pleuropulmonary and mediastinal lesions. Confirmation of TB disease is obtained by bacteriological
- 54 and/or pathological data.
- The geneXpert study is a rapid and efficient technique for the diagnosis of tuberculosis compared to
- 56 microscopy.

57

- 58 Therapeutic management combines anti-tubercular medical treatment (6 to 12 months) with fine
- 59 needle aspiration (FNA)<sup>2, 4</sup> for diagnosis and small swalling but surgical debridement is mandatory
- 60 to reduce the risk of recurrence <sup>1,3</sup> in other cases.

61

- 62 The resolution is generally good with the combination of anti-bacillary treatment within 6 months
- and complete surgical debridement can be performed to minimize local complications.

64

65

## **Authors' Contribution**

- MB performed the observation. MEH and MK composed the manuscript. EHK edited the final draft.
- All authors approved the final version of the manuscript.

68

## References

69

- 70 1. Riahi, I., Fradi, R., Jaafoura, H. et al. A cervical tuberculous abscess mimicking a fourth branchial
- 71 cleft cyst in a child: PCR, the key to fast diagnosis. Egypt J Otolaryngol 2020;36:14.
- 72 https://doi.org/10.1186/s43163-020-00016-
- 73 2. Vijay V, Vaishya R. Tuberculous suprasternal notch abscess in a child. BMJ Case Rep 2016; 19:
- 74 bcr-2015-214269. https://doi: 10.1136/bcr-2015-214269
- 75 3. Asayama I, Ishikawa T, Yamada T, Kitagawa W, Shimizu K. A case of tuberculous granuloma
- at the supra-sternal notch that was difficult to differentiate from a thyroid tumor. Med Sci Monit
- 77 2004;10: 37-40. PMID: 15278001
- 4. Khalil EA, Elsiddig KE, Elsafi ME, el-Hag IA, Elkhidir IM, Suleiman G, et al. Trans R Soc Trop
- 79 Med Hyg. 2000; 94:58-60. https://doi: 10.1016/s0035-9203(00)90440-1

80

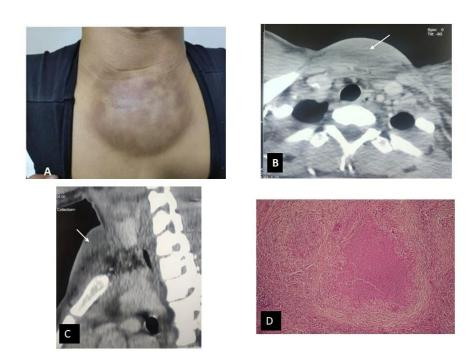

81 82

83

**Figure 1: (A):** Large fluctuant swelling in the suprasternal notch. **(B):** CT scan of the neck and chest showing a mass on suprasternal space. **(C):** Operative view debridement of the mass. **(D):** 

Pathological micrograph (HE x 40): Giganto-cellular granuloma with caseous necrosis