1	SUBMITTED 25 SEPT 22
2	REVISION REQ. 27 OCT 22; REVISION RECD. 17 NOV 22
3	ACCEPTED 18 DEC 22
4	ONLINE-FIRST: DECEMBER 2022
5	DOI: https://doi.org/10.18295/squmj.12.2022.064
6	
7	Giant Mediastinal Myxoid Pleomorphic Liposarcoma
8	*Adil H. Al Kindi,¹ Faiza A. Al Kindi,² Marwa Al Riyami,³ Essam Khalil¹
9	
10	¹ Division of Cardiothoracic Surgery and ³ Department of Pathology, Sultan Qaboos University
11	Hospital, Muscat, Oman; ² Radiology Department, Royal Hospital, Muscat, Oman.
12	*Corresponding Author's e-mail: alkindi2001@gmail.com; adil.h.alkindi@gmail.com
13	
14	Introduction
15	An 18 years old girl with no past medical history was experiencing progressive shortness of breath
16	for 3 months. At presentation, she was tachypneic, tachycardiac, hypotensive and was not able to
17	lie flat.
18	
19	Her chest x-ray revealed abnormal contouring of the mediastinum (Figure 1A). Contrasted CT of
20	the chest showed a large heterogenous mass occupying the anterior mediastinum, right and left
21	hemithorax with posterior displacement of the heart and atelectasis of the lungs. (Figure B, C) The
22	patient underwent urgent surgical resection. The mass was exposed thorough a clam shell incision
23	exposing the anterior mediastinum and bilateral pleura (Figure 2A). The mass was yellow,
24	encapsulated and lobulated. It was resected en-block with intra-operative frozen section
25	confirming negative margins. The mass weighed 3208 grams and was $22 \times 18 \times 13$ cms. (Figure
26	2B)
27	
28	Post-operatively, the patient did well with complete resolution of her symptoms. The final
29	histopathology proved the mass to be high grade malignant pleomorphic myxoid liposarcoma.
30	(Figure 3 & 4). MDM2 and cyclin-dependent kinase 4 were both negative. She received adjuvant
31	chemotherapy and is now on close surveillance by the oncologist.

Consent was taken from the patient for the publication of the case and images.

34

35

Comment

- Liposarcoma is a relatively uncommon malignant tumor of adipose tissue that can occur at anybody site. ¹ For rare instances it arises primarily in the mediastinum. ² The recent World Health Organization (WHO) classification has classified adipocytic tumors into: 1) Benign 2) Intermediate (locally aggressive) and 3) Malignant. Malignant tumors include: 1) Well differentiated liposarcoma: lipoma-like, sclerosing, inflammatory 2) Dedifferentiated liposarcoma
- 41 3) Myxoid liposarcoma 4) Pleomorphic liposarcoma 5) Myxoid pleomorphic liposarcoma. ^{3, 2, 4}

42

- 43 Myxoid pleomorphic liposarcoma is a new entity in this classification. Unlike other liposarcomas,
- 44 its most common anatomical site is in the mediastinum followed by the limbs and neck.
- 45 Histologically, it shows a mixture of both myxoid and pleomorphic liposarcoma.³ Mediastinal
- 46 liposarcoma may grow to substantial size before causing any symptoms. The most common
- 47 presentation is incidental finding on chest X-ray. Symptomatic patients may have cough, dyspnea,
- 48 dysphagia, and chest pain.⁵

- Radiologically, the tumor appears inhomogeneous in CT scan with a difficulty to differentiate it
- 51 from other forms of sarcoma. MRI can differentiate lipoma from well differentiated liposarcoma
- 52 (WDL).⁶ In Lipoma, MRI shows high intensity in T1 and T2 weighted images as this represents
- 53 the uniform structure with fatty tissue. In contrast, high grade liposarcoma show low intensity in
- T1 images. In addition, Liposarcomas tends to be larger and has more thick septa. ^{7,8} As the entity
- is rare, there are no randomized trials that assess different treatment modalities. Current practice
- 56 is based on case reports and series.⁴ Complete surgical resection remains the mainstay for the
- 57 treatment of myxoid pleomorphic liposarcoma. Wide resection with negative margins is the goal.
- However, anatomical location plays an important role whether this is possible. Patients with huge
- 59 mediastinal mass that present late may pose high risk surgical candidates as the compression of
- 60 vital structures, such as the heart and the lung, may cause critical hemodynamic issues during
- 61 surgery.⁹

- 63 Myxoid pleomorphic liposarcoma has an aggressive clinical presentation with high recurrence rate
- and distant metastasis following surgical resection Approximately 40% recur after surgery. Thus,
- discussion in a multidisciplinary tumor board is recommended to assess the need for adjuvant
- radiotherapy with or without chemotherapy after surgical resection. Although 90% of mediastinal
- WDL show 12q12-15 amplicon that represents amplified oncogenes MDM2 and CDK-4, no
- genetic aberration has been associated with myxoid pleomorphic liposarcoma.^{3,9}

- 70 In conclusion, primary mediastinal myxoid pleomorphic liposarcoma is a rare entity and tend to
- 71 present at an advanced stage. Recognition of the need for complete surgical resection followed by
- adjuvant therapy is very important.

73

74 Authors' Contribution

- 75 AHK performed the surgery of this case. EK assisted in the surgery. FAK prepared and reported
- the radiological images. MR prepared the pathology of the patient and reported the pathological
- images. AHK and EK drafted and edited the manuscript. All authors approved the final version of
- 78 the manuscript.

79

80 References

- 1. Dei Tos A. Liposarcoma: New entities and evolving concepts. Ann Diagn Pathol. 2000
- 82 Aug;4(4):252–66. doi: 10.1053/adpa.2000.8133
- 2. Suster DI, Suster S. Liposarcomas of the mediastinum. Mediastinum. 2020 Sep;4:27–27.
- 84 doi:10.21037/med-20-42
- 3. Choi JH, Ro JY. The 2020 WHO Classification of Tumors of Soft Tissue: Selected Changes
- and New Entities. Adv Anat Pathol. 2021 Jan;28(1):44–58.
- 87 doi:10.1097/PAP.0000000000000284
- 4. Sugiura Y, Hashizume T, Fujimoto H, Nemoto E. A giant mediastinal liposarcoma weighing
- 3500 g resected with clam shell approach, a case report with review of literature. Int J Surg
- 90 Case Rep. 2017;41:292–5. doi:10.1016/j.ijscr.2017.10.055
- 91 5. Ortega P, Suster D, Falconieri G, Zambrano E, Moran CA, Morrison C, et al. Liposarcomas of
- 92 the posterior mediastinum: clinicopathologic study of 18 cases. Modern Pathology. 2015 May
- 93 5;28(5):721–31. doi:10.1038/modpathol.2014.152

- 94 6. Patnaik S, Malempati A, Uppin M, Susarla R. Rare mediastinal masses imaging review. J
- 95 Cancer Res Ther. 2021;17(1):13. doi:10.4103/jcrt.JCRT_587_19
- 7. Nagano S, Yokouchi M, Setoguchi T, Ishidou Y, Sasaki H, Shimada H, et al. Differentiation
- of lipoma and atypical lipomatous tumor by a scoring system: implication of increased
- vascularity on pathogenesis of liposarcoma. BMC Musculoskelet Disord. 2015 Dec
- 99 22;16(1):36. doi:10.1186/s12891-015-0491-8
- 8. Mei X, Li M, Xia Y. A huge mediastinal, well-differentiated liposarcoma with heterogenous
- smooth muscle differentiation: a case report. Int J Clin Exp Pathol. 2019;12(7):2763–6.
- 9. Nassif NA, Tseng W, Borges C, Chen P, Eisenberg B. Recent advances in the management of
- liposarcoma. F1000Res. 2016 Dec 22;5:2907. doi:10.12688/f1000research.10050.1

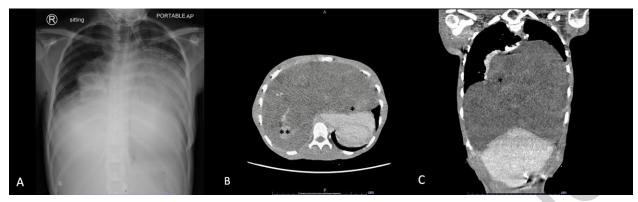

Figure 1: A: Anteroposterior chest radiograph showing an abnormal contouring of the mediastinum with a large lesion in the anterior mediastinum and the left lower hemithorax. Hilar overlay sign is noted with both hilar shadows identified through the opacity of the abnormal lesion. B & C: CT-scan Images of the chest with IV contrast, (B) Axial (C) Coronal, showing a large heterogenous mass occupying the anterior mediastinum, right and left hemithorax with posterior displacement of the heart and atelectasis of the lungs. The mass shows areas of low density (*) likely representing fat content and other areas of high density (**) representing calcification.

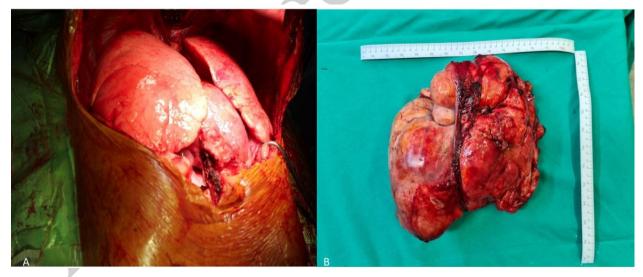

Figure 2: A: Clam-shell incision exposing the anterior mediastinum and bilateral pleura. **B:** The mass was yellow, encapsulated and lobulated measuring was $22 \times 18 \times 13$ cms.

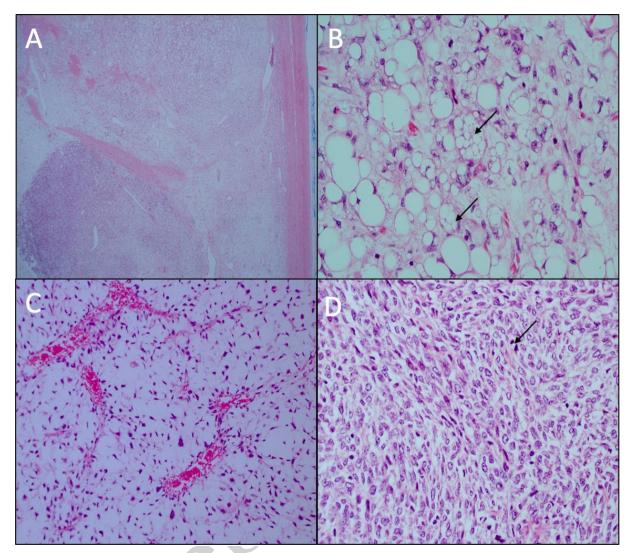

Figure 3: Microscopic examination showed an encapsulated multinodular malignant neoplasm of variable cellularity (**A**). There were lipomatous areas showing atypical multivacuolated lipoblasts (arrows) (**B**). Other areas showed myxoid stroma containing plump spindle to stellate cells (**C**). There were highly cellular nodules formed of fascicles of pleomorphic spindle cells with frequent mitotic figures (arrow) (**D**).

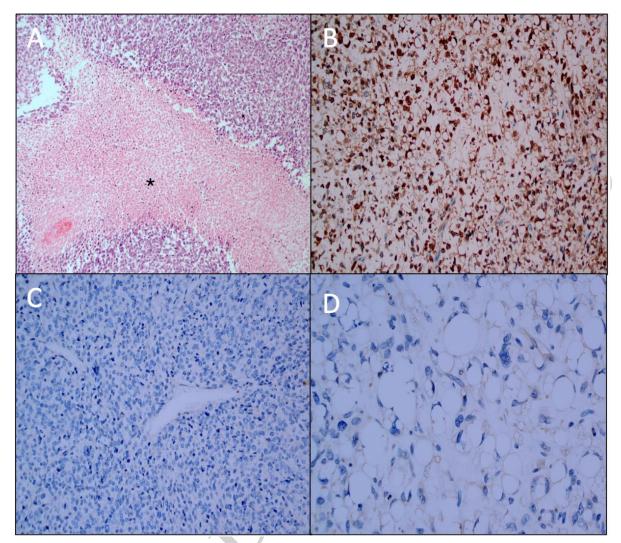

Figure 4: Areas of geographic coagulative type necrosis were seen (asterisk) (**A**). The tumor cells in the lipomatous areas were strongly positive for s-100 (**B**) but this was negative in the cellular pleomorphic areas (**C**). Tumor cells were negative for MDM2 and CDK4. CDK4 is shown here (**D**).