Selective Use of ¹⁸F-Fluorodeoxyglucose-Positron Emission Tomography and Computed Tomography in the Management of Metastatic Disease from Colorectal Cancer

Results from a regional centre

*Sadaf Jafferbhoy, Adam Chambers, James Mander, Hugh Paterson

الاستعمال الانتقائي للتصوير المقطعي ذو الانبعاث البيزوترويي المستخدم لمادة فلورو ديوكسي جلكوز والتصوير المقطعي في معالجة المرض المنتشر من سرطان القولون والمستقيم نتائج مركز إقليمي

صدف جعفربهوئی، آدم شامبیرز، جیمس ماندر، هیو باتیرسون

ABSTRACT: Objectives: Computed tomography (CT) scans are routinely used for primary staging and disease surveillance in patients with colorectal cancer. However, these scans have limited sensitivity in some organs and can only detect lesions with morphological changes, whereas ¹⁸F-fluorodeoxyglucose-positron emission tomography (18F-FDG-PET) scans are able to detect areas of metabolic change before morphological changes appear. The aim of this study was to evaluate the impact of ¹⁸F-FDG-PET/CT scans over conventional imaging during preoperative work-ups or follow-ups in a selected group of patients. *Methods:* This retrospective cohort study, which took place between July 2009 and May 2011, assessed 1,043 patient records from the South East Scotland Cancer Network colorectal cancer database. A total of 102 patients who underwent ¹⁸F-FDG-PET/CT scans in addition to conventional imaging were included in the study. These patients had potentially resectable metastases, equivocal findings on CT scans and elevated carcinoembryonic antigen levels with negative conventional imaging. Results: Of the 102 patients included in the study, 22 underwent a preoperative ¹⁸F-FDG-PET/CT scan and 80 underwent a follow-up 18F-FDG-PET/CT scan. In the preoperative scan group, the ¹⁸F-FDG-PET/CT scan had a major impact on 16 patients (72.75%) and no impact on six patients (27.25%). In the follow-up scan group, the ¹⁸F-FDG-PET/CT scan had a major impact on 51 (63.75%), a minor impact on four (5%), no impact on 22 (27.5%) and a negative impact on three (3.75%) patients. Conclusion: The results of this study demonstrated that ¹⁸F-FDG-PET/CT scans have a considerable effect on disease management when undertaken among indicated colorectal cancer patients.

Keywords: 18F Fluorodeoxyglucose; Positron Emission Tomography; Colorectal Cancer; Metastases; Cancer Staging; Recurrence; Carcinoembryonic Antigen; United Kingdom.

الملخص: الهدف: تستخدم فحوصات التصوير المقطعي (CT) روتينيا في التحديد الأولي لمرض سرطان القولون والمستقيم، وفي مراقبة المرضى ومتابعتهم غير أن هذه الفحوصات محدودة الحساسية في بعض الأعضاء، ولا يمكنها الكشف عن الإصابات والأذى إلا في الأعضاء التي حدثت فيها بالفعل تغيرات مورفولوجية. وعلى العكس من ذلك، فإن فحوصات التصوير المقطعي ذو الانبعاث البيزوتروني الأعضاء التي حدثت فيها بالفعل تغيرات مورفولوجية. وعلى العكس من ذلك، فإن فحوصات التصوير المقطعي ذو الانبعاث البيزوتروني الأعضاء، ولا يمكنها الكشف عن الإصابات والأذى إلا في الأعضاء التي حدثت فيها بالفعل تغيرات مورفولوجية. وعلى العكس من ذلك، فإن فحوصات التصوير المقطعي ذو الانبعاث البيزوتروني المستخدم لمادة فلورو ديوكسي جلكوز (CT)–957–⁴⁸) يمكنها الكشف عن مناطق الجسم التي حدثت فيها تغيرات أيضية قبل المستخدم لمادة فلورو ديوكسي جلكوز (CT)–187–18⁴) يمكنها الكشف عن مناطق الجسم التي حدثت فيها تغيرات أيضية قبل المستخدم لمادة فلورو ديوكسي جلكوز (CT)–187–18⁴)</sup> يمكنها الكشف عن مناطق الجسم التي حدثت فيها تغيرات أيضية قبل المهرز تغيرات مورفولوجية فيها. وغرض هذه الدراسة هو تقييم تأثير ومزايا فحوصات التصوير المويةة: تمت هذه الدراسة الاستعادية بين في مرحلة التشخيص قبل العملية، أو متابعة ذلك التأثير عند مجموعة مختارة من المرضى. المويةة: تمن هذه الدراسة الاستعادية بين يوليو 2009 ومايو 2011م ملفات بمراجعة ملفات مجموعة بها 1,043 مريضا في قاعدة بيانات مرض سرطان القولون والمستقيم في مرحلي المرطان في جذوب شرق اسكتلذا. وشملت الدراسة أيضا متابعة حالة 102 مريضا من هؤلاء الذين خضعوا لفحص بالتصوير بشبكة السرطان في جذوب شرق اسكتلذا. وشملت الدراسة أيضا متابعة حالة 102 مريضا من هؤلاء الذين خضعوا لفحص بالتصوير بن شبكة السرطان في جذوب شرق اسكتلذا. وشملت الدراسة أيضا متابعة حالة 200 مريضا في السرطان قابل للإزالة الجراحية، وكانت شبكة السرطان في جذوب شرق المكتلذا. وشملت الدراسة في عاد مرما مي ماعدة من مرغنا من هؤلاء الذين في والمستقيم، وكان أولئك المرضى لديهم انتشار في السرطان قابل للإزالة الجراحية، وكان أنائت فحصهم بالطرق القليدة. النتائج نتائج فحصهم بله حرح ما من موغوص التعليدية. النتائج نتائج فحصهم بولم حاكم مالم مالم من مرغ هذه الدراسة (وعددم 102)، وولاته، مالم ين مالم ينائم ما ميذ فحصمام بالطرق ا

¹⁸F-FDG-PET تأثير مهم في 51 مريضا (أي ما نسبته 63.75%)، وتأثير قليل عند أربعة مرضى (أي ما نسبته 5%)، وعند 22 مريضا (أي ما نسبته 27.5%) لم يكن هنالك أي تأثير. ووجد أن لذلك الفحص تأثيرا ضار في ثلاثة مرضى (3.75%). الخلاصة: أوضحت الدراسة أن فحوصات FFDG-PET/CT لها أثر كبير في معالجة مرض سرطان القولون والمستقيم عندما تجرى في أعداد كبيرة من المرضى المحددين.

مفتاح الكلمات: التصوير المقطعي؛ التصوير المقطعي ذو الانبعاث البيزوتروني المستخدم لمادة فلورو ديوكسي جلكوز؛ سرطان القولون والمستقيم؛ انتشار السرطان؛ تحديد درجة السرطان؛ عودة السرطان؛ مستضدات سرطانية مضغية؛ المملكة المتحدة.

Advances in Knowledge

- This study demonstrates that ¹⁸F-fluorodeoxyglucose (¹⁸F-FDG)-positron emission tomography (PET)/computed tomography (CT) is a useful diagnostic tool and can have a valuable impact on the disease management of indicated colorectal cancer patients.
- Only a select group of patients with colorectal cancer, i.e. those with potentially curable disease and resectable metastases, benefit from FDG-PET/CT in addition to CT during preoperative work-ups and disease follow-ups.
- ¹⁸*F*-*FDG*-*PET/CT* is beneficial during follow-up treatment for cancer patients, particularly in the identification of occult recurrence among those with elevated carcinogenicembryonic antigen levels.

Application to Patient Care

- ¹⁸F-FDG-PET/CT is useful in identifying metastatic or recurrent disease at an early stage in patients with colorectal cancer. Early identification may improve patient survival.
- Results from ¹⁸F-FDG-PET/CT scans can inform disease management in patients with potentially resectable disease or in those with equivocal findings from conventional imaging.

OLORECTAL CANCER IS ONE OF THE MOST common malignancies in the UK and is a major health problem worldwide.¹ Accurate disease staging is fundamental to making appropriate management decisions. Approximately 20% of cancer patients present with distant metastases; if untreated, these patients face a five-year survival rate of 7%.1 Furthermore, local and distant recurrences develop in 30–50% of patients during follow-up after primary surgery.2 The early detection of recurrence is vital because surgery, radiotherapy and chemotherapy (either separately or as part of a multidisciplinary approach) may improve patient survival and quality of life. Although only 20-30% of patients with recurrent metastatic disease are suitable candidates for curative resection, the five-year survival rate in this group is 30-40%.3

Metastatic disease in colorectal cancer is most commonly detected in the liver or lungs but can affect any part of the body. Conventional imaging has limitations of sensitivity and specificity depending on the disease and the organ affected. For example, computed tomography (CT) is usually performed for primary staging and surveillance but has a high false-positive rate for pulmonary and extrahepatic intra-abdominal lesions.4,5 These shortcomings have led to the increased use of ¹⁸F-fluorodeoxyglucose (¹⁸F-FDG)-positron emission tomography (PET)/CT as an additional imaging modality, both in preoperative settings and during follow-up. However, a recent review showed this modality to be cost-effective only in determining the staging of recurrent colorectal and metastatic cancers.6

In the Colorectal Unit of the Western General Hospital in Edinburgh, Scotland, ¹⁸F-FDG-PET/CT scans are performed selectively in patients who appear to have potentially curable metastatic disease on initial imaging or in those suspected of having occult recurrence. The aim of this study was to evaluate the clinical impact on patient management of performing ¹⁸F-FDG-PET/CT during preoperative work-up or follow-up in a select group of patients.

Methods

This retrospective cohort study took place between July 2009 and May 2011. Patient data were retrieved from the electronic South East Scotland Cancer Network (SCAN) colorectal cancer database during the study period. Records from the SCAN colorectal cancer database were included in the study if the patients had undergone ¹⁸F-FDG-PET/ CT in addition to conventional imaging. Indications for the use of ¹⁸F-FDG-PET/CT were as follows: potentially resectable metastases identified by a CT scan at primary staging or during post-resection surveillance; equivocal CT findings at primary tumour staging or during post-resection surveillance, and rising carcinogenicembryonic antigen (CEA) levels identified by negative conventional imaging during follow-up surveillance.

The following data were recorded from the electronic patient record database: primary operative procedure; pathological findings; neoadjuvant treatment; indications of the use of ¹⁸F-FDG-PET/CT; intervals between surgeries and ¹⁸F-FDG-PET/CT

Table 1: Comparison of conventional imaging and ¹⁸F-FDG-PET/CT findings among preoperative colorectal cancer patients (N = 22)

CT finding	¹⁸ F-FDG-PET/CT finding			Total
	Resectable	Unresectable	Negative	
Resectable	6	3	2	11
Equivocal	6	5	0	11

CT = computed tomography; ¹⁸F-FDG-PET/CT = ¹⁸F-fluorodeoxyglucosepositron emission tomography/computed tomography.

scans (where applicable); results of conventional imaging and ¹⁸F-FDG-PET/CT scans; clinical actions taken after ¹⁸F-FDG-PET/CT and/or CT scan results, and follow-up information.

Following data collection, the additional value of ¹⁸F-FDG-PET/CT over conventional imaging was assessed with regards to patient management. The clinical impact of ¹⁸F-FDG-PET/CT was divided into the following four categories. ¹⁸F-FDG-PET/CT imaging was determined to have had a major impact if there was evidence of inoperable disease that was either indeterminate or occult on prior conventional imaging or if there were additional ¹⁸F-FDG-PET/ CT findings which had altered disease management. Additionally, 18F-FDG-PET/CT was considered to have had a minor impact if CT findings were indeterminate and ¹⁸F-FDG-PET/CT did not identify any disease. Imaging was classified as having had no impact when ¹⁸F-FDG-PET/CT showed no additional findings and no alterations were made to planned treatments as a result. Finally, ¹⁸F-FDG-PET/CT scans were deemed to have had a potential negative impact in cases of falsepositive findings which had potentially led to further investigations or inappropriate disease management.

Ethical approval for this study was granted by the Audit Department of Western General Hospital, in Edinburgh, Scotland.

Results

A total of 1,043 patients were identified in the SCAN colorectal cancer database during the study period. Of these, 102 patients had undergone ¹⁸F-FDG-PET/CT as well as conventional imaging either as part of primary staging or for disease surveillance. There were 40 female and 62 male patients. The median age of the patients was 63 years (range: 29–88 years).

A total of 22 patients received ¹⁸F-FDG-PET/CT for preoperative staging while 80 patients received ¹⁸F-FDG-PET/CT during follow-up. Overall, ¹⁸F-FDG-PET/CT findings were concordant with conventional imaging results in only 28 patients (27.4%).

In the preoperative group, potentially resectable metastases were detected in 11 patients by $^{18}\mbox{F-FDG-}$

Table 2: Summary of the treatment and pathological findings of colorectal cancer patients during follow-up (N = 80)

Treatment	n	
Operative procedure	80	
Right hemicolectomy	25	
Anterior resection	17	
Anterior resection with TME	33	
Abdominoperineal resection of rectum	3	
Total colectomy	2	
Neoadjuvant treatment	27	
Short course radiotherapy	23	
Preoperative chemoradiotherapy	4	
TNM stage		
T stage	80	
T1	6	
Τ2	8	
Т3	43	
Τ4	23	
N stage	80	
N0	37	
N1	29	
N2	14	

TME = total mesorectal resetion; *TNM* = tumours/nodes/metastases staging system.

PET/CT whereas the other 11 patients had equivocal CT findings. Among those with detected resectable diseases, CT findings denoting resectable diseases were confirmed by ¹⁸F-FDG-PET/CT in six cases (54.5%). However, three patients whose CT results had detected potentially resectable metastases were instead deemed inoperable by ¹⁸F-FDG-PET/CT. Furthermore, two patients were downstaged after their ¹⁸F-FDG-PET/CT findings were negative. Of the 11 patients with equivocal CT findings, ¹⁸F-FDG-PET/CT identified six patients with resectable metastases and five patients with unresectable metastases. A comparison of CT and ¹⁸F-FDG-PET/CT findings is provided in Table 1.

In the follow-up group, indications for ¹⁸F-FDG-PET/CT included rising CEA levels identified by negative CT results (n = 10), resectable metastases or local recurrence on conventional imaging (n = 31) and equivocal CT findings (n = 39). The operative and pathological details of the patients in the followup group can be seen in Table 2. The mean interval between surgery and ¹⁸F-FDG-PET/CT scanning was 587 days (range: 15–2,555 days). Of the 10 patients

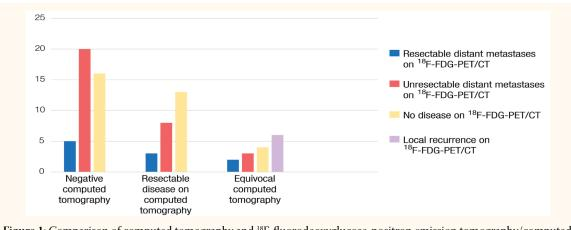

Figure 1: Comparison of computed tomography and 18 F-fluorodeoxyglucose-positron emission tomography/computed tomography findings among colorectal cancer patients during follow-up (N = 80).

with rising CEA levels, two patients had negative ¹⁸F-FDG-PET/CT scan results, five patients were found to have resectable disease and three patients had unresectable distant metastases. Of the 31 patients with resectable disease findings on CT scans, ¹⁸F-FDG-PET/CT confirmed these findings in 20 patients, demonstrated unresectable metastases in eight patients and excluded local or distant recurrence in three patients. Among the 39 patients with equivocal CT findings, ¹⁸F-FDG-PET/CT scans demonstrated negative results in four patients, resectable local recurrence or distant metastases in 22 patients and unresectable disease in 13 patients [Figure 1].

Combined ¹⁸F-FDG-PET/CT imaging had a major clinical impact for 16 patients (72.7%) in the preoperative group, including eight patients whose treatment was altered from curative to palliative due to the presence of inoperable disease, six with resectable metastases identified after an indeterminate CT scan and two who avoided unnecessary surgery due to negative ¹⁸F-FDG-PET/CT findings. Furthermore, ¹⁸F-FDG-PET/CT findings had a major impact and altered disease management for 51 patients (63.7%) in the follow-up group. Of these, 24 patients were offered palliative treatment due to findings which indicated inoperable recurrent disease that had not been diagnosed from CT scans; this included 13 patients with indeterminate CT findings, eight whose CT findings had indicated resectable metastases and three with negative CT results. Resectable recurrent disease was found in 24 patients (five and 19 patients with negative and indeterminate CT findings, respectively). All of the patients who underwent curative resection were later confirmed to have recurrent colorectal cancer on histological examination. Surgery was avoided in three patients whose CT results had detected resectable disease but subsequent ¹⁸F-FDG-PET/CT imaging had revealed a negative result. These patients remained under close follow-up with no clinical or radiological evidence of disease recurrence.

A minor impact on the clinical disease management of four patients (5%) in the follow-up group was noted due to ¹⁸F-FDG-PET/CT imaging. These patients had had equivocal CT scan results but were downstaged as a result of their ¹⁸F-FDG-PET/CT results. Three of these patients had lesions detected in their lungs and one patient had a liver lesion which was ¹⁸F-FDG-PET/CT-negative and which remained unchanged on serial imaging.

Disease management remained unaltered for six patients (27.2%) in the preoperative group and 22 patients (27.5%) in the follow-up group. In these cases, ¹⁸F-FDG-PET/CT imaging had no impact as the combined imaging confirmed the original CT findings. In the follow-up group, a total of 20 patients were found to have recurrent disease while two patients with elevated CEA levels had a negative result from both CT and ¹⁸F-FDG-PET/CT scans. Two patients with liver metastases confirmed by CT and ¹⁸F-FDG-PET/ CT findings refused surgery and one patient underwent a hepatic segmentectomy for a malignant lesion which had a complete response to chemotherapy.

The clinical impact of ¹⁸F-FDG-PET/CT imaging was negative in three patients (3.7%) who had equivocal CT findings and positive ¹⁸F-FDG-PET/ CT results revealing uptake at the anastomotic site. All three patients underwent direct visualisation of the anastomosis; two via colonoscopies with biopsy and one via an examination under anaesthesia with biopsy. No histological or clinical evidence of disease recurrence was found for any of the patients. In addition, one patient underwent excision of an umbilical lesion identified on both CT and ¹⁸F-FDG-PET/CT scans. This lesion was later revealed to be histologically benign.

In terms of patient outcomes, 56 patients (54.9%) were offered curative surgery and 50 underwent metastasectomies as a result of their ¹⁸F-FDG-PET/CT findings. Metastatic lesion resection was performed in 46 patients, including the liver only (n = 32), the lungs (n = 7), the abdominal wall (n = 3)and the peritoneum (n = 3). Additionally, one patient underwent a synchronous renal tumour and liver resection. Four patients did not undergo surgery; this was either due to the progression of the lesion to an unresectable form (n = 1), the complete resolution of a lung lesion following chemotherapy (n = 1), comorbidities (n = 1) or the patient's choice (n = 1). Palliative treatment was offered to 32 patients (31.3%). Nine patients (8.8%) were downstaged, three (2.9%) were over-investigated (PET/CT showed suspected local recurrence but there was no evidence of this on endoscopic examination) and two (1.9%) did not require further investigations or treatment.

Discussion

The present study investigated the role of ¹⁸F-FDG-PET/CT imaging in the clinical management of 102 patients with metastatic or recurrent colorectal cancer being considered for curative resection. The data in the current study showed that ¹⁸F-FDG-PET/ CT scans are a useful diagnostic tool in managing patients with colorectal cancer since treatment based on conventional CT imaging was modified in almost two-thirds of the cohort.

In this study, ¹⁸F-FDG-PET/CT findings were consistent with conventional imaging findings in only 27.4% of the patients, which is much lower than other studies reported in the literature.^{7,8} A possible explanation is that ¹⁸F-FDG-PET/CT scans were carried out selectively among the studied cohort, in patients whose management could have been altered by the additional imaging. Combined ¹⁸F-FDG-PET/ CT imaging proved particularly useful in differentiating lesions which were considered indeterminate on CT scans, allowing more accurate characterisation in almost half of the patients in this cohort.

The liver is the most common site for colorectal metastases and the reported sensitivity of ¹⁸F-FDG-PET/CT scans in detecting hepatic metastases varies. Selzner *et al.* found that while ¹⁸F-FDG-PET/CT was comparable to conventional CT in detecting liver lesions, it was superior in detecting extrahepatic lesions.⁹ In their study, ¹⁸F-FDG-PET/CT imaging was performed on all patients being considered for liver metastasis resection and had a major impact on 21%. A study by Ruers *et al.* showed that the rate of futile laparotomies among their cohort was reduced from 45% to 28% through the utilisation of ¹⁸F-FDG-

PET/CT scans.¹⁰ Weiring *et al.* also demonstrated the utility of ¹⁸F-FDG-PET/CT scans, as this modality was found to reduce futile laparotomies by 38%.¹¹ There have been no large series or comparative studies so far between ¹⁸F-FDG-PET/CT scans and conventional CT scans concerning the detection of pulmonary metastases. The accurate determination of pulmonary metastases which are indeterminate via CT imaging is particularly important if curative resection is being considered elsewhere in the body. In the present study, six patients with liver metastases were also found to have lung metastases on ¹⁸F-FDG-PET/CT scans.

Serum CEA levels are commonly monitored during follow-up in colorectal cancer patients, in addition to physical examinations and conventional imaging. While some researchers consider CEA levels to be the most effective indicator in detecting recurrent disease,12 others have found marginal benefits and concluded that the majority of potentially curable recurrent tumours are detected by surveillance imaging techniques when CEA levels are normal.13,14 Patients with elevated tumour markers and negative results on conventional imaging pose a clinical challenge. Several studies have demonstrated the value of ¹⁸F-FDG-PET/CT imaging in patients with rising serum CEA levels and no identifiable lesions on conventional imaging.^{15–17} In the present study, eight out of 10 patients with elevated CEA levels were found to have metastatic disease even when conventional imaging did not show disease recurrence. The other two patients with normal ¹⁸F-FDG-PET/CT results showed no clinical or radiological signs of subsequent disease recurrence. Other studies have also reported that a negative ¹⁸F-FDG-PET/CT scan result is accurate in excluding recurrence.18,19 In the case of local recurrence at the site of primary colorectal cancer, CT findings are often difficult to interpret due to benign post-surgical or radiotherapeutical changes. Selzner et al. reported a 93% accuracy rate in detecting local recurrence with the use of ¹⁸F-FDG-PET/ CT imaging.9 However, three out of eight patients with equivocal CT results in the current study had false-positive ¹⁸F-FDG-PET/CT readings, suggesting anastomotic recurrence. These cases required direct visual examination to exclude disease recurrence.

Although the current study's results showed that the use of ¹⁸F-FDG-PET/CT imaging had a primarily positive impact on disease management, several disadvantages of this modality have been reported. Research has indicated that ¹⁸F-FDG-PET/CT imaging has reduced sensitivity in detecting subcentimetre lesions, which means that small metastatic deposits can therefore be missed on the scans.²⁰ In addition, ¹⁸F-FDG-PET/CT imaging can reportedly yield false-positive readings among patients with benign inflammatory conditions and false-negative readings for patients with high blood glucose levels or those who have had recent chemotherapy treatments.^{9,21} A major limitation of this study was the lack of histopathological confirmation of ¹⁸F-FDG-PET/CTpositive lesions in 36 out of 88 patients (41%). This lack of histopathological confirmation occurred primarily because the distant metastases in question were inoperable. The results of this study should therefore be interpreted in light of this.

Conclusion

This study demonstrates that, when undertaken in selected colorectal cancer patients for clear indications, ¹⁸F-FDG-PET/CT imaging provides valuable information and has a considerable impact on disease management in a significant proportion of patients. This impact was primarily seen via improvements in staging accuracy and the avoidance of unnecessary surgeries. Additionally, ¹⁸F-FDG-PET/CT imaging enabled the identification of recurrent disease at an early stage at which point curative surgery can be offered to the patient.

CONFLICT OF INTEREST

The authors declare no conflicts of interest.

References

- Cancer Research UK. Cancer Incidence Statistics. From: www. cancerresearchuk.org/cancer-info/cancerstats/incidence/ukcancer-incidence-statistics Accessed: Dec 2012.
- Chen LB, Tong JL, Song HZ, Zhu H, Wang YC. (18)F-DG PET/ CT in detection of recurrence and metastasis of colorectal cancer. World J Gastroenterol 2007; 13:5025–9. doi: 10.3748/ wjg.v13.i37.5025.
- Elias D, Sideris L, Pocard M, Ouellet JF, Boige V, Lasser P, et al. Results of R0 resection for colorectal liver metastases associated with extrahepatic disease. Ann Surg Oncol 2004; 11:274–80. doi: 10.1245/ASO.2004.03.085.
- Pfannschmidt J, Bischoff M, Muley T, Kunz J, Zamecnik P, Schnabel PA, et al. Diagnosis of pulmonary metastases with helical CT: The effect of imaging techniques. Thorac Cardiovasc Surg 2008; 56:471–5. doi: 10.1055/s-2008-1038887.
- Wiering B, Ruers TJ, Krabbe PF, Dekker HM, Oyen WJ. Comparison of multiphase CT, FDG-PET and intra-operative ultrasound in patients with colorectal liver metastases selected for surgery. Ann Surg Oncol 2007; 14:818–26. doi: 10.1245/ s10434-006-9259-6.
- Brush J, Boyd K, Chappell F, Crawford F, Dozier M, Fenwick E, et al. The value of FDG positron emission tomography/ computerised tomography (PET/CT) in pre-operative staging of colorectal cancer: A systematic review and economic evaluation. Health Technol Assess 2011; 15:1–192. doi: 10.3310 /hta15350.
- Heriot AG, Hicks RJ, Drummond EG, Keck J, Mackay J, Chen F, et al. Does positron emission tomography change management in primary rectal cancer? A prospective assessment. Dis Colon Rectum 2004; 47:451–8. doi: 10.1007/s10350-003-0089-3.

- Ruers TJ, Langenhoff BS, Neeleman N, Jager GJ, Strijk S, Wobbes T, et al. Value of positron emission tomography with [F-18]fluorodeoxyglucose in patients with colorectal liver metastases: A prospective study. J Clin Oncol 2002; 20:388–95. doi: 10.1200/JCO.20.2.388.
- Selzner M, Hany TF, Wildbrett P, McCormack L, Kadry Z, Calvien PA. Does the novel PET/CT imaging modality impact on the treatment of patients with metastatic colorectal cancer of the liver? Ann Surg 2004; 240:1027–34. doi: 10.1097/01. sla.0000146145.69835.c5.
- Ruers TJ, Wiering B, van der Sijp JR, Roumen RM, de Jong KP, Comans EF, et al. Improved selection of patients for hepatic surgery of colorectal liver metastases with (18)F-FDG PET: A randomized study. J Nucl Med 2009; 50:1036–41. doi: 10.2967/ jnumed.109.063040.
- Wiering B, Adang EM, van der Sijp JR, Roumen RM, de Jong KP, Comans EF, et al. Added value of positron emission tomography imaging in the surgical treatment of colorectal liver metastases. Nucl Med Commun 2010; 31:938–44. doi: 10.1097/MNM.0b013e32833fa9ba.
- Graham RA, Wang S, Catalano PJ, Haller DG. Postsurgical surveillance of colon cancer: Preliminary cost analysis of physician examination, carcinoembryonic antigen testing, chest x-ray, and colonoscopy. Ann Surg 1998; 228:59–63.
- Tan E, Gouvas N, Nicholls RJ, Ziprin P, Xynos E, Tekkis PP. Diagnostic precision of carcinoembryonic antigen in the detection of recurrence of colorectal cancer. Surg Oncol 2009; 18:15–24. doi: 10.1016/j.suronc.2008.05.008.
- Bleeker WA, Mulder NH, Hermans J, Otter R, Plukker JT. Value and cost of follow-up after adjuvant treatment of patients with Dukes' C colonic cancer. Br J Surg 2001; 88:101–6. doi: 10.1046/j.1365-2168.2001.01638.x.
- Flamen P, Hoekstra OS, Homans F, Van Cutsem E, Maes A, Stroobants S, et al. Unexplained rising carcinoembryonic antigen (CEA) in the postoperative surveillance of colorectal cancer: The utility of positron emission tomography (PET). Eur J Cancer 2001; 37:862–9. doi: 10.1016/S0959-8049(01)00049-1.
- 16. Libutti SK, Alexander HR Jr, Choyke P, Bartlett DL, Bacharach SL, Whatley M, et al. A prospective study of 2-[18F] fluoro-2-deoxy-D-glucose/positron emission tomography scan, 99m Tc-labeled arcitumomab (CEA-scan), and blind second-look laparotomy for detecting colon cancer recurrence in patients with increasing carcinoembryonic antigen levels. Ann Surg Oncol 2001; 8:779–86. doi: 10.1007/s10434-001-0779-9.
- 17. Zervos EE, Badgwell BD, Burak WE Jr, Arnold MW, Martin EW. Fluorodeoxyglucose positron emission tomography as an adjunct to carcinoembryonic antigen in the management of patients with presumed recurrent colorectal cancer and nondiagnostic radiologic workup. Surgery 2001; 130:636–43. doi: 10.1067/msy.2001.116919.
- Kyoto Y, Momose M, Kondo C, Itabashi M, Kameoka S, Kusakabe K. Ability of 18F-FDG PET/CT to diagnose recurrent colorectal cancer in patients with elevated CEA concentrations. Ann Nucl Med 2010; 24:395–401. doi: 10.1007/s12149-010-0372-z.
- Ozkan E, Soydal C, Araz M, Kir KM, Ibis E. The role of 18F-FDG PET/CT in detecting colorectal cancer recurrence in patients with elevated CEA levels. Nucl Med Commun 2012; 33:395–402. doi: 10.1097/MNM.0b013e32834f7dbe.
- Zealley IA, Skehan SJ, Rawlinson J, Coates G, Nahmias C, Somers S. Selection of patients for resection of hepatic metastases: Improved detection of extrahepatic disease with FDG PET. Radiographics 2001; 21:S55–69. doi: 10.1148/ radiographics.21.suppl_1.g01oc05s55.
- Staib L, Schirrmeister H, Reske SN, Beger HG. Is (18) F-fluorodeoxyglucose positron emission tomography in recurrent colorectal cancer a contribution to surgical decision making? Am J Surg 2000; 180:1–5. doi: 10.1016/S0002-9610(00)00406-2.