## **Behçet's Disease**

Bilateral Pulmonary Arterial Aneurysms Presenting as Pulmonary Embolism

Rajeev Jain<sup>1</sup>, Samir S Hussein<sup>1</sup>, \*Sukhpal Sawhney<sup>1</sup>

**مرض بهجت** ام الدم في الشريانين الرئويين الظاهر على شكل انصمام رئوي

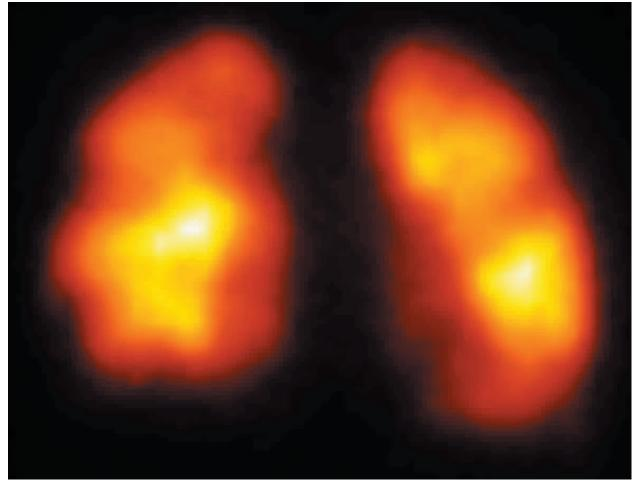

**Figure 1:** Perfusion lung scintigraphy with 99mTc-MAA.Multiple segmental defects in both lungs. High probability of pulmonary embolism)

\*To whom correspondence should be addressed. Email: sukh@squ.edu.om

<sup>&</sup>lt;sup>1</sup>Department of Department of Radiology and Molecular Imaging, Sultan Qaboos University Hospital, P. O. Box 35, Al-Khod 123, Sultanate of Oman

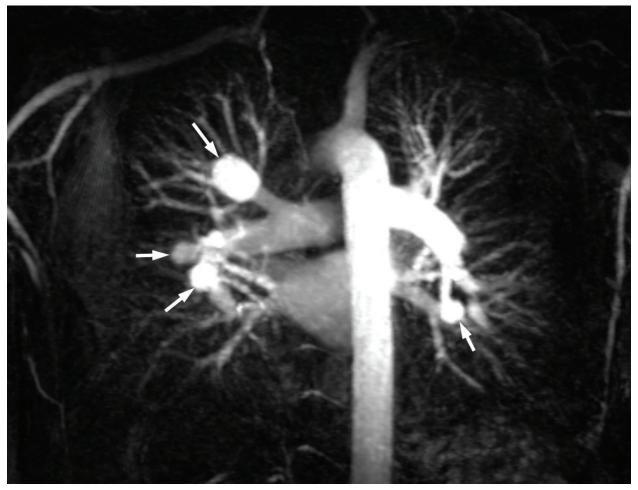

**Figure 2:** Maximum intensity projection (MIP) of contrast-enhanced Magnetic Resonance angiogram of the pulmonary arteries shows multiple aneurysms (open arrows) of the right pulmonary arterial branches and a branch of the left inferior pulmonary artery

A 30 years old soldier presented with a three-year history of recurrent oral ulcers and stomatitis, recurrent lobar pneumonias with hemoptysis, intermittent fever and weight loss.

## COMMENT

Pulmonary artery aneurysms associated with pulmonary artery thromboses are characteristic features of Behçet's Disease.<sup>1,2</sup> Pulmonary artery aneurysm formation has a very poor prognosis,<sup>3</sup> and death typically results from the rupture of aneurysms and massive hemoptysis.<sup>4</sup>

## REFERENCES

- 1. Ahn JM, Im JG, Ryoo JW, et al. Thoracic manifestations of Bechet syndrome: radiographic and CT findings in nine patients. Radiology 1995; 194:199-203.
- 2. Winer-Muram HT, Headley AS, Menke P, Eltorky M. Radiologic manifestations of thoracic vascular Bechet's disease in African-American men. J Thorac Imaging 1994; 9:176-179.
- 3. Erkan F, Gul A, Tasali E. Pulmonary manifestations of Bechet's disease. Thorax 2001; 56:572-578.
- 4. Durieux P, Bletry O, Huchon G, Wechsler B, Chretien J, Godeau P. Multiple pulmonary arterial aneurysms in Bechet's disease and Hughes-Stovin syndrome. Am J Med 1981; 71:736-741.