## Musculoskeletal case

S K Misser, MB ChB, FCRad (D)
P Mercouris, MB BCh, FF Rad

Lake Smit and Partners, Durban

## **Presentation**

An active 43-year-old woman hockey player presented with subacute left hip pain after a mountain-biking accident. The following images were obtained. We invite you to describe the relevant findings and provide the most appropriate clinical diagnosis. Please submit your response to <a href="mailto:shalendramisser@hotmail.com">shalendramisser@hotmail.com</a> by 10 February 2011. The winning respondent will receive a R1 000 prize from the RSSA. A detailed diagnosis will appear in the next issue of the SAJR.

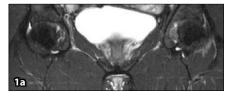

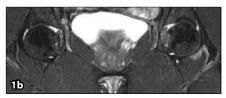

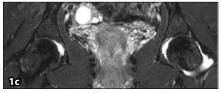

Fig. 1 Unenhanced coronal fat-suppressed proton density MRI sequences. Figs 1a - c from anterior to posterior.





