Arm pain after syncope

S K Misser, MB ChB, FCRad (D)

Lake Smit and Partners, Durban

Corresponding author: S Misser (shalendramisser@hotmail.com)

Presentation

A chronically ill 49-year-old woman presented to the trauma unit with acute on chronic right arm pain after a syncopal episode. The following radiographic images were obtained (Figs 1 - 3).

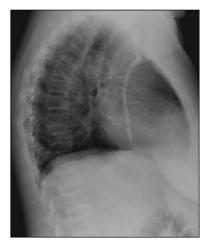

Fig. 1. Lateral chest radiograph.

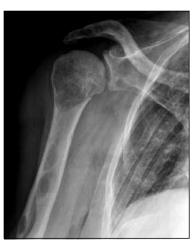

Fig. 2. Antero-posterior view of the right shoulder.

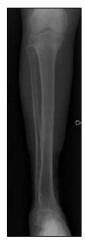

Fig. 3. Antero-posterior view of the right tibia.

At subsequent follow-up, plain radiography and an ultrasound scan were performed. Figs 4a and 4b are plain abdominal radiographs, and Fig. 5 is a gallbladder sonar image.

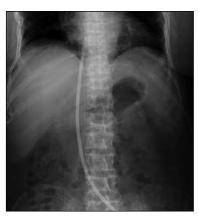

Fig. 4a

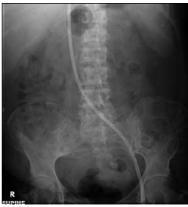

Fig. 4b

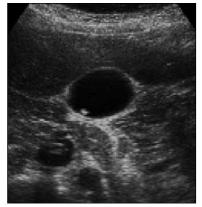

Fig. 5

Findings

Describe the relevant findings and provide the most appropriate clinical diagnosis. Please submit your response to shalendramisser@hotmail.com before 29 July 2011. The winning respondent will receive a R1 000 award from the RSSA. A detailed diagnosis and discussion will appear in the next issue of the *SAJR*.