# Posterior Circulation Positional Transient Ischaemic Attacks due to Persistent Primitive Hypoglossal Artery with Redundancy

#### Michael Hoffmann\* MBBCh, FCP(SA)Neurol

#### Peter Corr+ MBChB, FFRad(D)SA, FRCR, MMed (UCT)

\* Department of Vascular Surgery, Cerebrovascular section, Department of Medicine; Stroke Unit, Entabeni Hospital

> + Department of Radiology, University of Natal

## Abstract

A persistent primitive hypoglossal artery was the sole identifiable stroke risk factor for a patient presenting with positional, posterior circulation ischaemic episodes. Diagnosis was made by magnetic resonance arteriography and verified by conventional angiography. Tortuosity and coiling of the hypoglossal artery was also present. Dynamic transcranial Doppler sonography was normal and SPECT brain scanning revealed an area of posterior hemisphere hypoperfusion. Redundancy of the primitive hypoglossal artery is the postulated mechanism of cerebral ischaemia.

## Introduction

Four different primitive arteries connect future anterior and posterior circulations in the embryonic state.<sup>1</sup> The trigeminal, otic, hypoglossal or proatlantal arteries normally regress and are replaced by the posterior communicating arteries but may persist in adult life. These four arteries may persist with differing frequencies and varying complications such as cerebral aneurysms,<sup>2</sup> cranial nerve palsies<sup>3</sup> and as a route of anterior to posterior circulation embolism.<sup>4</sup> Brain ischaemia and infarction have recently been described with such primitive anastomoses without any other cause of embolism or in association with carotid stenosis at the presumed donor emboligenic site.5-7 Hypoglossal arteries are said to be present in 0.05% of cerebral angiograms and have been reported to be associated with aneurysms,<sup>8,9</sup> arteriovenous malformations,<sup>10-12</sup> moyamoya disease<sup>13</sup> and Arnold Chiari malformation.<sup>14</sup> Cerebral ischaemia has been described in one case.<sup>15</sup> The mere presence of the congenital anomaly alone is insufficient to imply causation. A relatively young patient, free of cerebrovascular risk factors is presented with a hypoglossal artery with the additional abnormality of extensive coiling (redundancy) of the vessel in the neck.

## **Case report**

A 48 year old right handed, white woman reported a sudden onset of bilateral visual impairment lasting several minutes, followed by intermittent shaking on both sides of her body lasting about 2 hours. Episodes of the body becoming "spastic" every 4-5 minutes were observed by her husband, lasting about 5 minutes at a time. He described the attacks as the arms and legs extending, and her lifting off the bed. The neck would become very stiff and she would arch her spine consistent with opisthotonic posturing. She was totally

## THINK WIDE!



For over ten years now and for decades to come, GE provides MR users with early access to some of the most significant breakthroughs made in MRI, enabling them to stay at the leading edge of MRI from both clinical and economic standpoints.

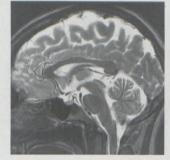

#### Wide Application Range

Today's radiology suites need extreme system performance to adapt to healthcare changes. Signa products are designed to deliver imaging capabilities with state-of-

the-art advanced applications and to remain at the forefront of technology with the GE MR Continuum. These include digital phased-array imaging, ultrafast sequences, advanced vascular and cardiac imaging, echoplanar imaging, and a wide range of surface and digital phased-array coils to support all applications.

That is the key to success in this exciting new era of MR. Join us in our quest for the future.

For more information, please call on (011) 452 1196 or fax (011) 452 2005.



**GE Medical Systems** We bring good things to life

### Wide Product Range

Pioneering in magnet technologies, GE offers an extremely wide product range from permanent 0.2 Tesla to high field 1.5 T supraconductive magnets. From maximum image quality on Signa Horizon with HiSpeed and Echospeed capabilities and wide imaging capabilities to the most innovative and dedicated open-magnet systems, surgeons will be able to operate and image patients in real-time with Signa MRT.

#### Wide Magnets

GE magnets are designed with patient comfort in mind. Whatever the type of application you are looking for, GE has the patient-friendly answer with Signa Horizon (1.0 and 1.5 T), Signa Contour (0.5 T), or Signa Profile (0.2 T).

## Posterior Circulation Positional Transient Ischaemic Attacks

conscious during these episodes. Pins and needles were perceived on both sides but more on the right. Numbness of the tongue, partial deafness of the right ear and dizzy spells were other frequent intermittent symptoms. A second similar attack occurred one week later. Of note is that turning her head to the left for more than 1-2 minutes invariably provoked dizziness. Looking down, such as when going down stairs and turning her head to either side would provoke dizziness. Tinnitus was invariable. No headache, weakness, diplopia or imbalance was associated. Her past history was notable in that she was diagnosed to have had a right sided "Bell's palsy" (of sudden onset) on the 20 July 1995 which lasted about 2 weeks. She had no cerebrovascular risk factors. General and neurological examination was normal save for mild dysmnesia and visuospatial impairment, the latter tested with the Rey Complex Figure Test. The clinical assessment at time of first visit included a differential of posterior circulation ischaemia, partial seizures or cardiac dysrhythmias.

The basic cerebrovascular relevant blood screen, chest radiograph, electrocardiogram, electroencephalogram, computerised tomography brain scan and cardiac investigations including cardiac echogram were normal. The magnetic resonance imaging (MRI) brain scan showed a very small hyperintense focus in the left frontal region of dubious significance. An abnormal signal void due to a carotid basilar anastomosis was detected (Figure 1). This anastomosis was confirmed on time of flight magnetic resonance (MR) angiography as a very dilated tortuous hypoglossal artery with an aplastic right vertebral and hypoplastic left vertebral artery (Figure 2). Selective angiography confirmed the MR angiogram findings (Figure 3). The single photon computed tomography (SPECT) brain scan showed

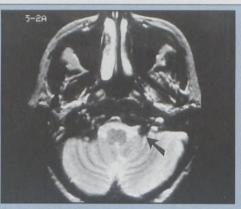

Figure 1: A T2 weighted axial scan demonstrates a signal void from the carotid basilar anastomosis (arrow).

left hemisphere hypoperfusion to visual inspection and semiquantitative analysis (Figure 4). The asymmetry index was calculated as 22%, significantly different to the normal controls (n=5) with a mean value of 4.2% for the parieto-occipital region (standard deviation  $\pm$  2.7, range 0 - 9.5).

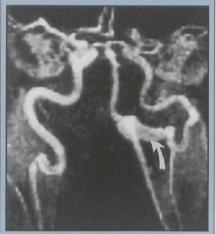

Figure 2: MR angiogram demonstrates the tortuous left hypoglossal artery (arrow). Note the aplastic right vertebral artery (arrowhead).

The cerebral vasomotor response was tested with intravenous Diamox without any further abnormalities noted on the SPECT scan. Transcranial Doppler sonography including dynamic studies with head rotation and flexion was normal. Specifically basilar artery velocity was unchanged with head rotation to the right and left for 2 minutes each. She was treated

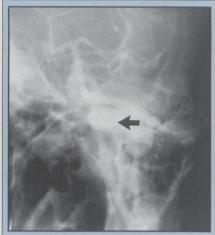

Figure 3: Selective left vertebral angiogram confirms the tortuous left hypoglossal arterial anastomosis (arrow).

with Aspirin 150 mg daily and presently remains well at 2 months follow up.

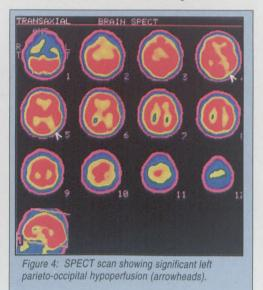

## Discussion

A series of case reports has implicated primitive caroticovertebral arteries in stroke and cerebral ischaemia. There is also a known stroke risk associated with cervicocephalic redundancy, with various mechanisms such as thrombosis and embolism postulated and dissection significantly associated.<sup>16</sup> The most likely mechanism of ischaemia in our patient is a transient hypoperfusion or thromboembolism from the redundant coils of the primitive

hypoglossal artery which was the main posterior circulatory supply vessel in this patient. When these primitive arteries persist, aplasia or hypoplasia of the vertebrobasilar system is usual as in the patient under discussion. Positional ischaemia in anatomically normal vessels and atherostenosis with neck turning is well described by Sturzenegger et al.<sup>17</sup> In our patient, head turning to either side but more to the left as well as flexion provoked dizziness. Both embolic and haemodynamic mechanisms could be pathomechanisms with the normal dynamic transcranial Doppler study marshalling evidence against the latter. This could be a mechanism of ischaemia especially as the abnormal hypoglossal artery served as the sole posterior circulation supply without the benefit of the normally dual vertebral arterial supply. Although no posterior circulation infarct was imaged with the aid of an MRI brain scan, functional imaging with SPECT scanning revealed left posterior hemisphere hypoperfusion, a finding that would correlate well with the symptomatology. The reported Bell's palsy was more likely to have been a minor pontine infarct as the clinical presentation was compatible with brain stem ischaemia. Although surgical reconstruction of carotid redundancy has been reported to abolish symptoms of cerebrovascular insufficiency, such treatment would theoretically be contraindicated in our patient in view of the anatomically abnormal posterior circulation.

This case demonstrates the utility of MR angiography in the detection of uncommon vascular abnormalities in patients with unexplained transient ischaemic attacks. The hypoglossal artery when present is usually the only functional artery to the brain stem and cerebellum and is associated with aplasia or hypoplasia of the vertebral arteries as demonstrated in our patient.<sup>18</sup>

To our knowledge, this is the first

reported instance of a primitive, persistent hypoglossal artery associated with redundancy without other identifiable cause of positional cerebral ischaemia/infarction. The causal relationship of these dual stroke risk factors seems certain. The need to exclude such vasculopathy in patients presenting with posterior circulation insufficiency is emphasised as the mechanism is amenable to treatment. Diagnosis by noninvasive magnetic resonance angiography should suffice.

#### References

1. Padget DH. The development of the cranial arteries in the embryo. *Contrib Embryol* 1948;**212**:259-261.

2. Fortner AA, Smoker WRK. Persistent primitive trigeminal artery aneurysm evaluated by MR imaging and angiography. *J Comput Assist Tomogr* 1988;**2(5)**:847-850.

 Ibezaki K, Fuji K, Kishikawa T. Persistent primitive trigeminal artery: a possible cause of trigeminal and abducens nerve palsy. J Neurol Neurosurg Psychiatry 1989;52(12):1449-1450.

4. Leipzig TJ, Dohrmann GJ. The tortuous or kinked carotid artery: pathogenesis and clinical considerations. A historical review. *Surg Neurol* 1986;**25**:478-486.

5. Bhasi YZ, Uysal H, Peker S, Yurdakul M. Persistent primitive proatlantal intersegmental artery (proatlantal artery 1) results in "Top of the Basilar Syndrome". *Stroke* 1993;242114-2117.

6. Gasecki AP, Fox AJ, Lebrun LH, Daneault N; for the collaborators of the North American Carotid Endarterectomy Trial. Bilateral Occipital Infarctions Associated with Carotid Stenosis in a Patient with Persistent Trigeminal Artery. *Stroke* 1994;**25**:1520-1523.

7. Zeman A, Anslow P, Greenhall R. Persistent Trigeminal Artery and Brain Stem Stroke. *Cerebrovasc Dis* 1993;3:236-240.

8. Kanai H, Nagai H, Wakabayashi S, Hashimoto N. A large aneurysm of the persistent primitive hypoglossal artery. *Neurosurgery* 1992;**30**:794-797.

 Yamamoto S, Sunada I, Matsuoka Y, Hakuba A, Nishimura S. Persistent primitive hypoglossal artery aneurysms - report of two cases. *Neurol Med Chir* (Tokyo) 1991;31:199-202.

10. Shibata Y, Hyodo A, Saito A, Yoshii Y, Nose T. Large arteriovenous malformation associated with persistent primitive hypoglossal artery - case report. *Neurol Med Chir* (Tokyo) 1991;**31**:804-808.

11. Yeh H, Heiss JD, Tew JM Jr. Persistent hypoglossal artery associated with basilar artery aneurysm. *Neurochinurgica* (Stuttg) 1987;**30**:158-159.

12. Murayama Y, Fujimoto N, Matsumoto K. Bilateral persistent primitive hypoglossal arteries associated with a large ruptured aneurysm on one side. *Surg Neurol* 1985; **24**: 498 - 502.

13. Kurose K, Kishi H, Sadatoh T. Moyamoya disease with persistent primitive hypoglossal artery. *Neurol Med Chir* (Tokyo) 1989;**29**:528-532.

14. Matsumura M, Norjiri K, Yumoto Y. Persistent primitive hypoglossal artery associated with Arnold Chiari type I malformation. *Surg Neurol* 1985;24:241-244.

15. Stern J, Correll JW, Bryan N. Persistent hypoglossal artery and persistent trigeminal artery persisting with posterior fossa transient ischaemic attacks; report of 2 cases. *J Neurosurg* 1978;49:614-619.

16. Barbour PJ, Castaldo JE, Rae Grant AD, Gee W, Reed JF 3rd, Jenny D, Longennecker J. Internal carotid artery redundancy is significantly associated with dissection. *Stroke* 1994;**25**:1201-1206.

17. Sturzenegger M, Newell DW, Douville C, Byrd S, Schoonover K. Dynamic transcranial Doppler assessment of positional vertebrobasilar ischaemia. *Stroke* 1994;**25**:1776-1783.

18. Osborn A. In *Diagnostic Radiology*. St Louis, Mosby, 1994:128-132.