CASE REPORT

Paediatric calvarial tuberculosis

S. Andronikou FC Rad Diag (SA)

> C. Welman MBChB

> > E. Kader MBChB

Department of Paediatric Radiology, University of Cape Town and Institute of Child Health, Red Cross War Memorial Children's Hospital, Rondebosch, Cape Town

Corresponding author S. Andronikou Department of Paediatric Radiology Red Cross War Memorial Children's Hospital Cape Town 7700 Telephone: 021-6585442 Fax: 021-6585101 E-mail: docsav@mweb.co.za

Abstract

Calvarial tuberculosis is a rare presentation of tuberculosis. We present two cases seen in the paediatric age group of tuberculosis involving the sphenoid bone. One of the patients was positive for the human immunodeficiency virus (HIV). The literature is reviewed in brief.

Key words Calvarial, skull, tuberculosis, HIV, CT

Introduction

While tuberculosis (TB) is common in South Africa, it does not commonly affect bone. When it does, skull involvement is rare. We present two paediatric cases of calvarial TB with discussion of the relevant literature.

Case 1

A three-and-a-half year-old boy presented with a two-month history of a slowly increasing swelling over the right frontoparietal region of the skull. There were no constitutional symptoms of TB or TB contacts. The swelling was non-tender and was not fluctuant. A skull X-ray (Figure 1a) and a subsequent CT brain (Figures 1b and c) were performed. The diagnostic differential at this stage included

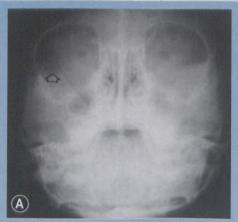

Figure 1a: Lucency involving the lateral right orbit with lytic destruction (open arrow) of the right greater wing of sphenoid.

TB, eosinophilic granuloma, neuroblastoma metastases and a primary bone tumour. The ESR was raised (55 mm/hour) and the Mantoux was strongly reactive. Chest X-ray was suggestive of bilateral hilar adenopathy. Full blood count and bone marrow aspirate were normal. Biopsy demonstrated necrotising granulomatous inflammation in keeping with TB.

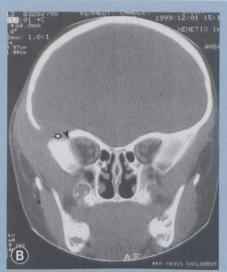

Figure 1b: Coronal post-contrast CT of the head demonstrates lytic destruction of the right greater wing of sphenoid (open arrow) and lateral wall of orbit (arrowhead) with associated soft tissue mass extending into the temporal fossa.

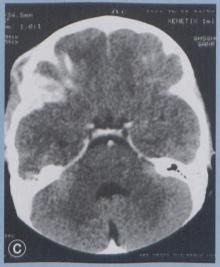

Figure 1c: Axial post-contrast CT of the head shows soft tissue swelling in the right frontoparietal region with contrast enhancing soft tissue on both sides of the calvarium and in the region of the right anterior temporal lobe.

Contrast agents - Wide choice

DOTAREM®

Contains: Gadoteric Acid 27.932g / 100ml (0,5mol/l) corresponding to 20.932g/ 100ml Dota and 9.062g/ 100ml Gadolinium Oxide.

ST Reg. No: 31/28/0550

Available in 10, 15 and 20ml.

XENETIX® 250, 300, 350

Contains: Tobitridol 54,84g, 65,81g, 76,78g / 100ml equivalent to Todine content of 250, 300 and 350mg Todine per ml

> S1 Reg. No. 31/28/0552 31/28/0553 31/28/0554

Available in 50, 100, 200 and 500ml.

HEXABRIX® 320

Contains: Meglumine loxaglate and Sodium loxaglate equivalent to 320mg lodine per mi.

S1 Reg. No: P/28/131

Available in 50,100 and 200ml

LIPIODOL® ULTRA-FLUID

Contains: An lodine addition product of Ethyl Ester of the fatty acids obtained from poppy seed oil

S1 Ref No: H2829 (Act T01/1966)

Available in ampules of 10ml.

Danene Pharmaceuticals (Pty) Ltd. P.O.Box 39482 Garsfontein East 0060



DOTAREM





CORP/422/0799

Tel: 27 12 993-2474 27 12 998-7366 Fax: 27 12 993-2478 17b Garsfontein Park 645 Jacqueline Drive Garsfontein East 0060

juerbe

Further information on request from:



from page 20

He was commenced on three-drug anti-TB treatment. At follow-up at three months, the child was well and the mass was decreasing in size.

Case 2

A 22-month-old HIV-positive boy presented with fever and cough. He had received four months of anti-TB treatment for pulmonary TB, ending six months prior to the current admission. There were no features of meningitis but he was noted to have marked developmental delay and a CT brain was performed (Figures 2a and b). CSF studies were supportive of a diagnosis of tuberculous meningitis. He was commenced on four-drug antituberculous therapy.

Discussion

TB is endemic in developing countries and is becoming more prevalent with the rise in human immunodeficiency virus (HIV) infection. Calvarial TB is rare, with only a few cases described in the current literature.¹⁻⁴ About 0.01% of mycobacterial infection involves the skull. It is a disease of children, with 50% of the cases under 10 years of age and 90% under 20 years of age. It usually presents with a painless scalp swelling (Case 1) or a discharging sinus.¹ The outward expansion of the calvarium produces Pott's puffy tumour.⁵ Lesions are usually single, well-circumscribed and lytic with involvement of the frontal or parietal bones, and rarely in the sphenoid (Cases 1 and 2) and occipital bones. The calvarial lesions can penetrate both the inner and outer table and

have an associated soft tissue component. They rarely penetrate the dura. There may occasionally be diffuse involvement of the calvarium or a single lytic lesion with surrounding sclerosis.¹ Most skull involvement is seen

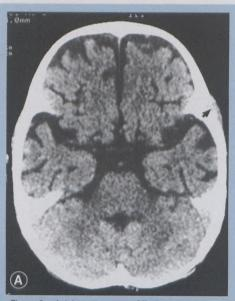

Figure 2a: Axial post-contrast CT of the head demonstrates extracranial enhancing soft tissue (arrow) in the left frontotemporal region.

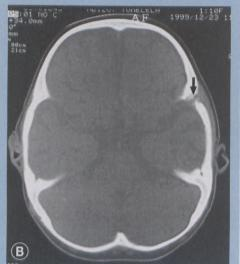

Figure 2b: Axial post-contrast CT of the head shows that the focus of the enhancing tissue seen in Figure 2a is associated with a lytic bone lesion (arrow).

in children with disseminated disease.³ The differential diagnosis for a lytic lesion seen on the skull radiographs includes pyogenic osteomyelitis, metastasis, haemangioma, aneurysmal bone cyst, meningioma and histiocytosis.² CT is useful to exclude a concurrent intracranial TB component.¹ While isolation of acid fast bacilli from the lesion would be ideal, a combination of clinical, radiological and histopathological findings in association with a good response to antituberculous therapy are often used for diagnosis.² Treatment is with four-drug anti-TB therapy for 18 months. Surgery is reserved for cases of uncertain diagnosis or for those where the suspected calvarial TB, with an extradural collection, is associated with neurological deficits, sinus formation or a large pocket of caseating material.1

Conclusion

Calvarial TB is a rare manifestation of a disease that is endemic in South Africa and may be imaged incidentally or because of symptomatology. Changes in the bone will be seen on skull radiographs, but a CT head is required to exclude intracranial TB.

References

- Jadhav RN, Palande DA. Calvarial tuberculosis. Neurosurgery 1999; 45 (6):1345-1350.
- Ünüvar E, Oğuz F, Sidal M, Ones, Ü, Tetekkurt S. Calvarial tuberculosis. J Paediatr Child Health 1999; 35: 221-222.
- 3. Pelteret RM. Tuberculous osteitis of the skull. Ann Trop Paediatr 1989; 9 (1): 40-42.
- 4. Echeverria J, Kaude JV. Multifocal tuberculous osteomyelitis. *Pediatr Radiol* 1978; 7 (4): 238-240.
- Cremin BJ, Jamieson DH. Imaging of skeletal tuberculosis. In: Cremin BJ, Jamieson DH, Childhood tuberculosis: Modern imaging and clinical concepts. Berlin: Springer. 1995: 99-106.