'The ghost in the machine'

Ian C Duncan
FFRad (D) SA

Unitas Interventional Unit Centurion

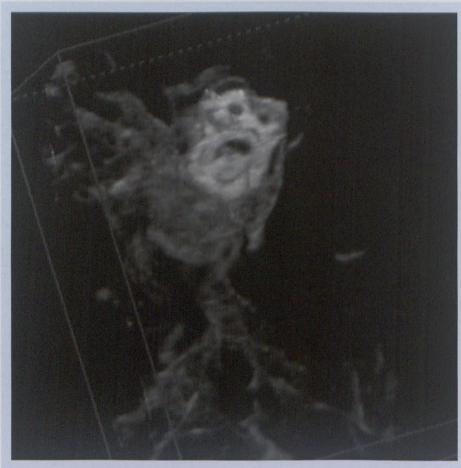

An artefactual image created by superimposition of the temporal bones in a nearlateral projection after mask acquisition and three-dimensional computer-generated reconstruction during a cerebral digital subtraction rotational angiographic study.