# CEREBRAL CAVERNOMAS IN THE ADULT. REVIEW OF THE LITERATURE AND ANALYSIS OF 61 SURGICALLY TREATED PATIENTS

# ANGELA NEACSU MD, PROF. RADU MIRCEA GORGAN MD PHD, NARCISA BUCUR MD PHD, MIHAI VIOREL PRUNA MD

First Neurosurgical Clinic, Fourth Neurosurgical Department Clinic Emergency Hospital "Bagdasar-Arseni", Bucharest

**Background and Purpose**. Authors review the latest data regarding modern, multimodal management of single and multiple intracranial cavernomas, based on their experience, on a consecutive series of 61 cases. **Methods**. During 2001 to 2009, 61 patients (33 men, 28 women) with intracerebral cavernous angiomas underwent surgical treatment in our center, and they were included into the present uncontrolled clinical study. The average age of the patients at the time of operation was 41.4 years. All patients underwent preoperative magnetic resonance imaging, and pre and postoperative clinical examination. The clinical course was documented using the Karnofski performance scale. A simplified version of Engel's classification of the outcome of the patients with chronic seizures was applied. **Results**. The most common clinical presentation of cavernous angiomas was seizures, significant part of which was chronic. In the group of patients presenting with headache, sporadic seizures, or intracerebral hemorrhage, good postoperative outcome was achieved in 86,84% of the patients. Of the patients who underwent operation for seizure control, significant seizure reduction or elimination after surgery was observed in 80,95% of the patients. **Conclusions**. Cavernomas are benign lesions, surgically resectable; the excision must be complete, any rests causing rebleeding. Microsurgical removal of cavernous angiomas and surrounding hemosiderin plate tends to significant reduction or elimination of epileptic seizures and improved postoperative neurological status.

Keywords: cavernous angioma, cavernomas, epilepsy, hemorrhage, surgery

#### INTRODUCTION

Cavernous angiomas (CAs) or cavernomas are benign vascular malformations, which can be found at any region within the brain as well as in other organs (22, 33). CAs affecting the central nervous system represent approximately 5 to 10% of the central nervous system malformations (23, 24) and are present in about 0.4 to 0.8% of the population, according to the findings of autopsy series (26) and large magnetic resonance imaging (MRI)-based studies (13, 29). Most commonly, cavernomas are found at the supratentorial region (75%) and rarely in the brainstem, accounting for approximately 20% of all intracerebral cavernous angiomas(23, 24, 31).

Despite numerous case reports, retrospective or prospective studies and reviews, cerebral cavernous

angiomas remain as one of the most negotiable and controversial topics in neurological and neurosurgical practice. In the present study, we present a statistical evaluation of initial presentation, preoperative neurological findings, surgical and outcome of 61 consecutive surgically treated patients with intracerebral cavernous angiomas.

#### MATERIAL AND METHODS

Patients. During 2001 to 2009, 61 patients (33 men, 28 women) with intracerebral CAs underwent surgical treatment in Fourth Neurosurgical Department, Clinic Emergency Hospital "Bagdasar-Arseni", Bucharest, and these were included into the present uncontrolled clinical study. The average age of the patients at the

# CEREBRAL CAVERNOMAS IN THE ADULT

time of operation was 41.4 years (age range, 18-72 years). All patients underwent preoperative MRI included standard T1- and T2- weighted sequences. A board-certified neuroradiologist reviewed all images. In each patient, lesions were identified based on typical characteristics and were classified according to number, location, size, and presence or absence of extralesional hemorrhage. Extralesional hemorrhage was defined as blood signal intensity extending beyond the low-signal-intensity rim of the lesion. The definition of hemorrhage was taken to be the presence of extralesional hemorrhage accompanied by a change in clinical status. 21 patients had a history of chronic seizures, and 11 patients presented with sporadic seizures. The data on age at the onset of seizures and the response to antiepileptic drugs were recorded retrospectively. All patients underwent pre- and postoperative clinical examination. The clinical course was documented using the Karnofski Performance Scale (KPS). A simplified version of Engel's classification of the outcome of the patients with chronic seizures was applied in the categories seizurefree, improved, no change, and worse (34).

Surgery. Operative removal of cavernous angioma was performed under standard microsurgical conditions. The surgical strategy was lesionectomy, limiting the removal to the CA and surrounding hemosiderin plate. In some patients, extralesional hematoma was also removed if it was present. Clinical follow-up data for the patients with chronic seizures were obtained at clinic visits.

# RESULTS

There were 71 cavernous angiomas in 61 patients. Lesions were solitary in 55 patients (90,16%) and multiple in 6 patients (9,83%). Of the patients with multiple lesions, 3 had two lesions, 2 had three lesions and 1 had four lesions. The locations of 71 cavernous angiomas in 61 patients are presented in Table 1.

Supratentorial 59 (83.09%)	Subtentorial 12 (16.90%)
Frontal 24 (33.80%)	Cerebellar 5 (7.04%)
Temporal 21 (29.57%)	Brainstem 7 (9.85%)
Parietal 11 (15.49%)	
Occipital 2 (2.81%)	
Deep supratentorial	
(thalamus) 1 (1.40%)	

Table 1 Location of 71 cavernous angiomas in 61 patients

CT and MRI of cavernomas of different location are presented in Fig. 1-3.

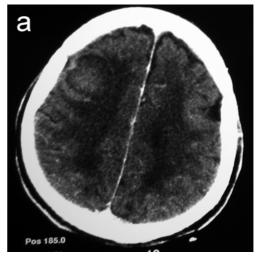

FIG. 1A

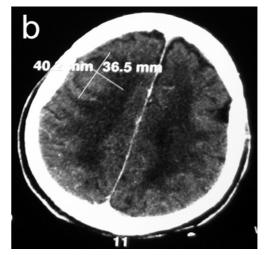

FIG. 1B

# ANGELA NEACSU

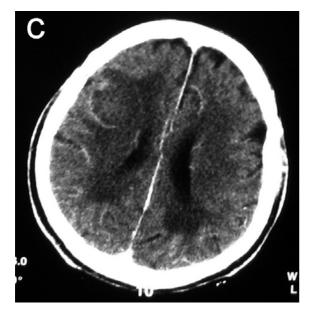

FIG. 1A,1B,1C CT cavernous angioma in the frontal lobe, sagital section, native and contrast, revealing a isodense lesion with contrast ring enhancement, in a phase of subacute bleeding, with regional mass effect (male, 65 yo, frontal syndrome and sporadic seizures)

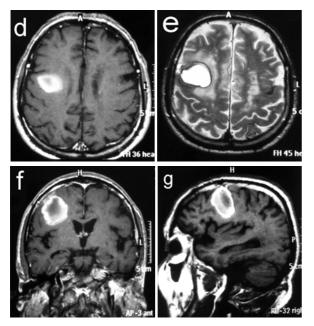

FIG. 1D,1E,1F,1G Preoperative MRI, axial, sagital, and coronar sections,T1 and T2, to the same patient, revealing subacute bleeding with hemosiderin products, and regional mass effect

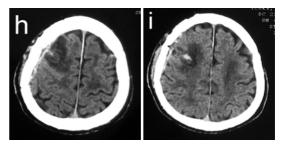

FIG. 1H,1I CT scan, axial sections, to the same patient, postoperative, without contrast, revealing a hipodense zone, in the area of the removed lesion

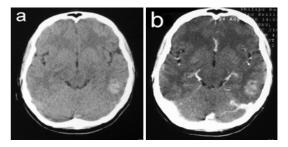

FIG. 2A, 2B Axial CT with contrast, of cavernous angioma, revealing pseudotumoral mass contrast enhancing, with perilesional edema, in the posterior temporal lobe, due to repeated bleeding and healing (female, 33 yo, chronic seizures)

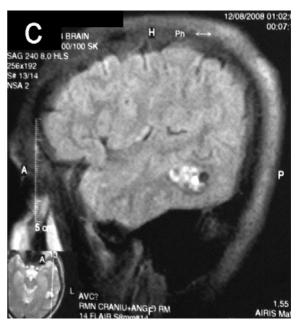

FIG. 2C

# CEREBRAL CAVERNOMAS IN THE ADULT

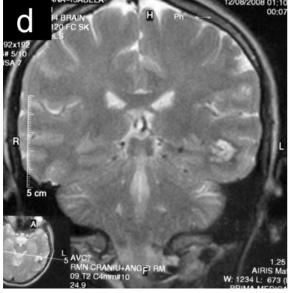

FIG. 2D

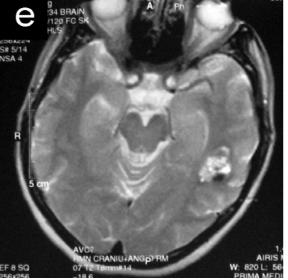

FIG. 2E

FIG. 2C, 2D, 2E Preoperative MRI, sagital, coronar and axial sections, T2 with contrast, revealing gliotic peri-lesional area with different age hemosiderin products, in the same patient

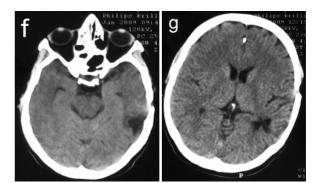

FIG. 2F, 2G Postoperative axial CT without contrast, revealing the hypodense area of the resected lesion

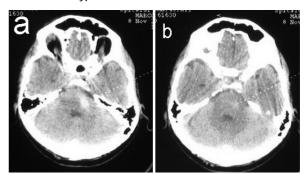

Fig. 3A, 3B CT scan of cavernous angioma in brain stem, revealed with trauma occasion in a patient of 37 yo, who suffered a car crash. In the image appears a small hematoma within the left cerebellar peduncule

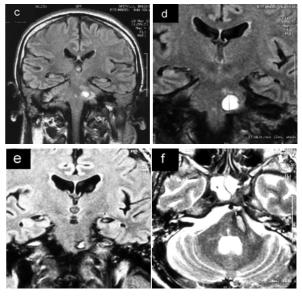

FIG. 3C, 3D, 3E, 3F

# ANGELA NEACSU

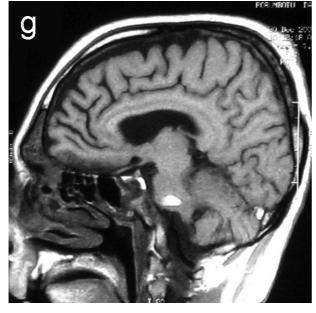

FIG. 3G Fig. 3C, 3D, 3E, 3F, 3G Magnetic resonance imaging in the same patient, coronar sections T1, axial sections T2, and sagital sections T1, without contrast, in the subacute phase, revealing the tumoral nodule and perilesional hemosiderin ring, corresponding to hematoma resorbtion

At initial presentation, headache was reported in 19 patients, seizure in 32, and focal neurological deficit in 27 (Table 2). Twenty-one (34.42%) patients presented with symptomatic extralesional hemorrhage. There were no statistically significant differences between males and females in regard to initial clinical presentation.

Table 2 Clinical presentation of 61 patients with cavernous				
angioma*				

angionna					
Headache	Seizure	Focal	Hemorrhage		
No(%)	No(%)	deficit	No(%)		
		No(%)			
19 (31.14)	32 (52.45)	27 (44.26)	21 (34.42)		

#### \*Some patients presented with more than one symptom.

The size of cavernomas ranged from 0.3 cm to 5.0 cm (median, 2.0 cm) in their largest diameter.

21 patients with seizures had a history of chronic epilepsy and a longer mean duration of illness; 11 patients had only single or sporadic seizures and a fast diagnosis of cavernous angioma and surgical treatment. Four patients with seizures had multiple lesions. This accounted for 66.66% (4/6) of all patients with multiple lesions in a group. The results of the preoperative neurological examination were normal in 23 patients.

The other 9 had focal neurological signs. Five patients had intracerebral bleeding, which in 3 of these 5 was subsequent to the onset of epilepsy. After exclusion of patients with multiple lesions, temporal location of cavernous angioma was more frequent in both the patients with chronic seizures and those with sporadic seizures. According to the KPS, out of 38 patients presenting with headache, sporadic seizures, or intracerebral hemorrhage, preoperative neurological status was inferior or equal to 70 in 12 patients and superior or equal to 80 in 26. In 33 (86.84%) patients of this group, the KPS score at discharge was 80 to 90 (good outcome).

Lesion location	Patients	Headache	Seizure	Focal deficit	Hemorrhage
	No	No(%)	No(%)	No(%)	No(%)
Supratentorial	47	15(31.91)	28(59.57)	17(36.17)	16(34.04)
Frontal	19	4(21.05)	10(52.63)	8(42.10)	7(36.84)
Temporal	20	7(35)	14(70)	5(25)	6(30)
Parietal	7	4(57.14)	3(42.85)	4(57.14)	3(42.85)
Occipital	1	-	1	-	-
Subtentorial	8	3(37.5)	-	8(100)	3(37.5)
Cerebellar	3	2(25)	-	3(100)	1(12.5)
Brainstem	5	1(12.5)	-	5(100)	2(25)

Table 3 Clinical	presentation by	lesion location in 55	patients with	single lesion

Poor outcome was defined by death in 1 patient (2.63%) or a postoperative KPS inferior or equal to 70 in 4 patients (10.52%). Postoperative focal neurological signs (sensorimotor defects) were present in 3 patients (7.89%). Of the 21 patients who underwent operation for seizure control, 17 (80.95%) reported significant seizure reduction or elimination after surgery. Three patients reported the same frequency and type of seizures as before operation. Worsening of epileptic seizures was observed in one patient (4.76%) of the group.

# DISCUSSION AND LITERATURE REVIEW

Cavernous angiomas are considered congenital vascular hamartomas composed of closely approximated endothelial-lined sinusoidal collections without significant amounts of interspersed neural tissue. Cavernous angiomas are not encapsulated, but well separable from brain parenchyma. However, the surrounding brain usually exhibits evidence of prior microhemorrhage, hemosiderin, discoloration, and hemosiderin-filled macrophages. This indicates recurrent microbleedings or leakage of red blood cells. Thrombi of varying age are characteristic and are present within many of the vessels. Calcification and surrounding gliosis typify the margins of the lesion.

Although CAs have been generally regarded as congenital lesions that arise as a result of disordered mesodermal differentiation during the early stages of embryogenesis, recent studies have documented the growth and "de novo" appearance of sporadic or familial Repeated CAs (15). intralesional microhemorrhages and their breakdown products can also initiate a series of responses such as cellular proliferation and fibrosis that promote new vessel formation and hemorrhagic angiogenic proliferation. However, the molecular mechanisms underlying the genesis and maintenance of these abnormal vascular phenotypes are not well known. Despite many detailed radiologic and pathologic studies on the subject, controversy still exists regarding their classification as true vascular malformations or as capillary vessels slow-growing tumors, due to their occurrence and growing pattern, which is still incomplete elucidated (35).

Cavernomas may occur sporadically (18), after radiation therapy (3) and hereditarily following an autosomal dominant trait(19).

Cavernous angiomas can be found in any part of the brain because they can occur at any location along the vascular bed. Frontal and temporal lobes are the most common sites of occurrence (8), and 80-90% of the lesions are supratentorial (11, 13, 22). Cavernomas are preferentially located cortically or in the subcortical white matter. A deep location in the basal ganglia, hypothalamus, or ventricular system is infrequent. In our series, just one patient had a cavernous angioma located in the right thalamus.

Cerebral cavernomas are dynamic lesions that are prone to vary in number and size over time (2, 27). The size of cavernomas reported in the literature ranges from 0.1 cm to 9 cm in their largest diameter (21). Usually cavernomas reach a larger size in children (6.7 cm on average) than in adults, in whom it tends to be 2–3 cm (25). We have not observed such a tendency, as two largest cavernomas were observed in 24- and 32-year-old female patients. Well in accord with the results of other studies, we have also found no associations between size of cavernoma and the initial presentation of cavernoma (25, 30).

Many authors have reported imaging and/or surgical evidence of an association between cavernoma and local developmental venous anomalies (1, 20). In our series, just one patient had venous angioma in addition to cavernous angioma what is much lower compared to other reports.

Most studies support equal male/female prevalence for CAs (13,16, 29), and our results confirm these findings.

According to the literature, the prevalence of multiple cavernoma varies between 3% and 50% (22, 23, 24, 28). In our series, nearly 10% of the patients had multiple cavernomas.

Patients with cavernous angioma present with a variety of symptoms. Seizures are reported as the most common symptom, accounting for 38%–55% of patient's complaint.

Other symptoms include focal neurologic deficits in 12%-45% of patients, recurrent hemorrhage in 4%-32%, and chronic headaches in 5%–52% (11, 13, 22, 30). Intracranial hypertension syndrome and/or focal neurological deficits are usually related to acute hemorrhage, which is recognized as the first clinical presentation in nearly 40% of cases (13, 22, 33). Any hemorrhage found on CT scans in a relatively young patient should be characterized further, and cavernous angioma must be considered a possible etiology. In the workup of a patient with a seizure disorder, cavernous angioma must be considered the underlying etiology, especially if the patient is aged 20-40 years. Brainstem cavernomas nearly never cause seizures. Most of these patients do have typical brainstem symptoms like diplopia, face or body sensory disturbances, or ataxia.Without imaging, this subgroup of patients with infratentorially located cavernomas can closely mimic the clinical picture of multiple sclerosis. The majority of patients become symptomatic between the third and fifth decade, and there is no definite association between symptoms and gender. The frequency of asymptomatic cavernomas is not precisely known, but according to the reports of Zabramski et al. (36) and Brunereau et al. (4, 5) it seems to be as high as 40%.

Thus, our series is not different and fits well within the reported ranges. Most common clinical presentation of CAs was seizures (52,45%), significant part of which was chronic. 34.42% patients presented with symptomatic extralesional hemorrhage. No significant differences in the likelihood of presenting with hemorrhage between supratentorial and subtentorial lesions were detected. 31,14% patients prezented with headache and 44,26% with focal deficit.

MRI is the method of choice for the long-term follow-up of patients with cavernous angiomas and for the assessment of family members in whom similar lesions are suspected. In addition, MRI is extremely helpful in presurgical planning to assess the extent of the lesion, define borders, and plan the surgical approach and exposure. Most cavernous malformations are angiographically occult, and when they are evident on angiograms, the findings are nonspecific. When the lesions occur in combination with other vascular malformations, as they do in as many as 30% of patients with venous malformations, MRI characteristics become more complicated and less specific. In these patients, angiography can be helpful in further defining the lesions.

Treatment indication in cavernous angioma depends mainly on the natural course of the lesion, as well as its location and surgical accessibility. The latter depends on the skill of the surgeon and the position of the lesion relative to eloquent areas of the brain. In general, therapeutic strategies include: observation of patients with asymptomatic or inaccessible lesions; surgical excision of symptomatic and accessible lesions; radiosurgery for progressively symptomatic but surgically inaccessible lesions (questionable). The recommendations for the management of patients with cavernous angioma have varied throughout the years and are still not homogeneous.

Treatment of intracranial cavernomas must be individualized in each patient. A multidisciplinary medical team, formed by specialists in cerebrovascular pathology (neurologist, neurosurgeon, neuroradiologist), together with the patient and his family, decide whether treatment is mandatory and which is the best therapeutical option.

Difficulties and controversies in decision making are especially in asymptomatic, incidental or deep lesions, without hemorrhage.

In the group of patients presenting with headache, sporadic seizures, or intracerebral hemorrhage, good postoperative outcome was achieved in 86.84% of the patients. Of the patients who underwent operation for seizure control, significant seizure reduction or elimination after surgery was observed in 80.95% of the patients.

Our results indicate that the excision of CAs leads to a favorable epilepsy outcome as it was pointed out by other studies (14,22). A proportion of those seizurefree or with a marked reduction in seizure frequency was somewhat higher than that reported by Churchyard et al. (9) or by Moran et al. (22) yet lower compared to the overall positive effect of surgery in which up to 94% of the patients became seizure-free, or at least experienced a marked reduction in seizure frequency (6,11,32,33). The unfavorable epilepsy outcome observed in one patient of our series was presumably caused by the presence of multiple CAs.

In order to cure epilepsy, according to some authors it is necessary to remove the hemosiderin capsule surrounding the malformation (11,12) and possibly representing an irritating element (17,33). Other authors do not judge this to be necessary because it is in many cases difficult to discern it from the surrounding compressed or atrophied brain (25) or because they failed to find any substantial evidence that the additional excision of the hemosiderin-stained tissue around the cavernoma provided better results than merely resection of the cavernoma (7,37). We prefer to remove the hemosiderin plate surrounding the cavernoma as we support the hypothesis that breakdown products of blood could facilitate the initiation of seizures (17,33).

### CONCLUSION

Cavernomas are benign lesions, surgically resectable; the excision must be complete, any rests causing re-bleeding. Asymptomatic patients are encouraged to live a normal life, without any solicitant physical activity. Removal of cavernous angiomas together with surrounding hemosiderin plate or/and intracerebral hemorrhage using microsurgical techniques was relatively safe procedure that significantly reduced the frequency or even eliminated epileptic seizures as well as improved postoperative neurological status in the majority of our patients with chronic seizures, and with headache, sporadic seizures or intracerebral hemorrhage, respectively.

#### REFERENCES

1.Abe T, Singer RJ, Marks MP, Norbash AM, Crowley RS, Steinberg GK. Coexistence of occult vascular malformations and developmental venous anomalies in the central nervous system: MR evaluation. Am J Neuroradiol 1998;19:51-7.

2.Aiba T, Tanaka R, Koike T, Kameyama S, Takeda N, Komata T. Natural history of intracranial cavernous malformations. J Neurosurg 1995;83:56-9.

3.Amirjamshidi A, Abbassioun K (2000) Radiation-induced tumors of the central nervous system occurring in childhood and adolescence. Four unusual lesions in three patients and a review of the literature. Childs Nerv Syst 16:390–397

4.Brunereau L, Labauge P, Tournier Lasserve E, Laberge S, Levy C, Houtteville JP (2000a) Familial form of intracranial cavernous angioma: MR imaging findings in 51 families. French Society of Neurosurgery. Radiology 214:209–216

5.Brunereau L, Levy C, Laberge S, Houtteville J, Labauge P (2000b) De novo lesions in familial form of cerebral cavernous malformations: clinical and MR features in 29 non-Hispanic families. Surg Neurol 53(5):475–482; discussion 482–483

6.Cappabianca P, Alfieri A, Maiuri F, Mariniello G, Cirillo S, de Divitiis E. Supratentorial cavernous malformations and epilepsy: seizure outcome after lesionectomy on a series of 35 patients. Clin Neurol Neurosurg 1997;99:179-83.

7.Casazza M, Broggi G, Franzini A, Avanzini G, Spreafico R, Bracchi M, et al. Supratentorial cavernous angiomas and epileptic seizures: preoperative course and postoperative outcome. Neurosurgery 1996;39:26-32.

8.Cavalheiro S, Braga FM. Cavernous angiomas. In: Choux M, Di Rocco C, Hockley AD, Walker ML, editors. Pediatric neurosurgery.London: Churchill Livingstone; 1999. p. 691-701.

9.Churchyard A, Khangure M, Grainger K. Cerebral cavernous angioma: a potentially benign condition? Successful treatment in 16 cases. J Neurol Neurosurg Psychiatry 1992;55:1040-5.

10.Ciricillo SF, Cogen PH, Edwards MSB (1993) Cryptic vascular malformations in children: presentation, radiology, treatment and outcome in 36 consecutive patients. J Neurosurg 78:354

11.Cohen DS, Zubay GP, Goodman RR. Seizure outcome after lesionectomy for cavernous angiomas. J Neurosurg 1995;83: 237-42.

12.Cosgrove GR. Occult vascular malformations and seizures. Neurosurg Clin N Am 1999;10:527-35.

13.Del Curling O Jr, Kelly DL Jr, Elster AD, Craven TE. An analysis of the natural history of cavernous angiomas. J Neurosurg 1991;75:702-8.

14.Hennessy MJ, Elwes RDC, Rabe-Hesketh S, Binnie CD, Polkey CE. Predictors of outcome and pathological considerations in the surgical treatment of intractable epilepsy associated with temporal lobe lesions. J Neurol Neurosurg Psychiatry 2001;70:450-8.

15.Keun-Hwa Jung MD et al.: Cerebral Cavernous Malformations With Dynamic and Progressive Course, Arch Neurol. 2003;60:1613-1618

16.Kondziolka D, Lunsford LD, Kestle JRW. The natural history of cerebral cavernous malformations. J Neurosurg 1995;83: 820-4.

17.Kraemer DL, Awad IA. Vascular malformations and epilepsy: clinical considerations and basic mechanisms. Epilepsia 1994; 35(Suppl 6):S30-43.

18.Kupersmith MJ, Kalish H, Epstein F, Yu G, Berenstein A, Woo H, Jafar J, Mandel G, De Lara F (2001) Natural history of brainstem cavernous malformations. Neurosurgery 48:47–53

19.Labauge P, Laberge S, Brunerau L, Levy C, Tournier Lasserve E (1998) Hereditary cerebral cavernous angiomas: clinical and genetic features in 57 French families. Societe Fran-caise de Neurochirurgie. Lancet 352:1892–1897

20.Latchaw RE, Truwit CL, Heros RC. Venous angioma, cavernous angioma, and haemorrhage. Am J Neuroradiol 1994;15: 1255-7.

## ANGELA NEACSU

21.Maraire JN, Awad IA. Intracranial cavernous malformations: lesion behavior and management strategies. Neurosurgery 1995;37:591-605.

22.Moran NF, Fish DR, Kitchen N, Shorvon S, Kendall BE, Stevens JM. Supratentorial cavernous haemangiomas and epilepsy: a review of the literature and case series. J Neurol Neurosurg Psychiatry 1999;66:561-8.

23.Moriarity JL, Clatterbuck RE, Rigamonti D. The natural history of cavernous malformations. Neurosurg Clin N Am 1999;10:411-7.

24.Moriarity JL, Wetzel BS, Clatterbuck RE, Javedan S, Sheppard J-M, Hoenig-Rigamonti K, et al. The natural history of cavernous malformations: a prospective study of 68 patients. Neurosurgery 1999;44:1166-71.

25.Mottolese C, Hermier M, Stan H, Jouvet A, Saint-Pierre G, Froment JC, et al. Central nervous system cavernomas in the pediatric age group. Neurosurg Rev 2001;24:55-71.

26.Otten P, Pizzolato GP, Rilliet B, Berney J. A propos de 131 cas d'angiomes caverneux (cavernomes) du s.n.c., repérés par l'analyse rétrospective de 24 535 autopsies. (131 cases of cavernous angioma (cavernomas) of the CNS, discovered by retrospective analysis of 24,535 autopsies.) Neurochirurgie 1989;35:82-3.

27.Pozzati E, Acciari N, Tognetti F, Marliani F, Giangaspero F. Growth, subsequent bleeding, and de novo appearance of cerebral cavernous angiomas. Neurosurgery 1996;38:662-70.

28.Rigamonti D, Drayer BP, Johnson PC, Hadley MN, Zabramski J, Spetzler PF. The MRI appearance of cavernous malformations (angiomas). J Neurosurg 1987;67:518-24.

29. Robinson JR, Awad IA, Little JR. Natural history of the cavernous angioma. J Neurosurg 1991;75:709-14.

30.Robinson JR, Awad IA, Magdinec M, Paranadi L. Factors predisposing to clinical disability in patients with cavernous malformations of the brain. Neurosurgery 1993;32:730-5.

31.Sandalcioglu IE, Wiedemayer H, Secer S, Asgari S, Stolke D. Surgical removal of brain stem cavernous malformations: surgical indications, technical considerations, and results. J Neurol Neurosurg Psychiatry 2002;72:351-5.

32.Schroeder HW, Gaab MR, Runge U. Supratentorial cavernous angiomas and epileptic seizures: preoperative course and postoperative outcome. Neurosurgery 1997;40:885.

33.Stefan H, Hammen T. Cavernous hemangiomas, epilepsy and treatment strategies. Acta Neurol Scand 2004;110:393-7.

34.Vickrey BG, Hays RD, Engel J Jr, Spitzer K, Rogers WH, Rausch R, et al. Outcome assessment for epilepsy surgery: the impact of measuring health-related quality of life. Ann Neurol 1995;37:158-66.

35.William P. Dillon, University of California, San Francisco: Cryptic Vascular Malformations: Controversies in Terminology, Diagnosis, Pathophysiology, and Treatment, AJNR 18:1839–1846, Nov 1997

36.Zabramski JM, Wascher TM, Spetzler RF, Johnson B, Golfinos J, Drayer BP, Brown B, Rigamonti D, Brown G (1994) The natural history of familial cavernous malformation: results of an ongoing study. J Neurosurg 80:422–432

37.Zevgaridis D, van Velthoven V, Ebeling U, Reulen HJ. Seizure control following surgery in supratentorial cavernous malformations: a retrospective study of 77 patients. Acta Neurochir Wien 1996;138:672-7