ISSN 1220-8841 (Print) ISSN 2344-4959 (Online)

# romanian NEUROSURGERY

Vol. XXXVII | No. 2 June 2023

Delayed intraoperative rupture of clipped aneurysm during the awaking from anaesthesia

> Mustafa Ismail, Bandar Mohammed Al-Hadeethi, Amir Ibrahim Moushib, Hagar A. Algburi, Aktham O. Al-Khafaji, Hosam Al-Jehani, Samer S. Hoz



## Delayed intraoperative rupture of clipped aneurysm during the awaking from anaesthesia

### Mustafa Ismail<sup>1</sup>, Bandar Mohammed Al-Hadeethi<sup>1</sup>, Amir Ibrahim Moushib<sup>2</sup>, Hagar A. Algburi<sup>1</sup>, Aktham O. Al-Khafaji<sup>1</sup>, Hosam Al-Jehani<sup>3</sup>, Samer S. Hoz<sup>4</sup>

<sup>1</sup> Department of Neurosurgery, College of Medicine, University of Baghdad, Baghdad, IRAQ

<sup>2</sup> Department of Anaesthesia, Neurosurgery Teaching Hospital, Baghdad, IRAQ

<sup>3</sup> Department of Neurosurgery, King Fahad Hospital of the

University, Imam Abdulrahman Alfaisal University, Dammam, SAUDI ARABIA

<sup>4</sup> Department of Neurosurgery, University of Cincinnati, Cincinnati, OH, USA

#### ABSTRACT

**Introduction.** Intraoperative rupture (IOR) of an aneurysm is a frightful complication that causes significant morbidity and mortality worldwide. IOR can be attributed to various parameters, including hypertension, increased intracranial pressure (ICP), fragility of the vessels, and inadequate anaesthesia. IOR due to insufficient anaesthesia is scarcely reported in the literature. Here, we describe a re-ruptured anterior communicating artery (ACoA) after incomplete clipping of the neck during craniotomy closure due to unintended early wake-up from anaesthesia with a discussion about the management.

**Case description.** A 38-year-old male suddenly developed a severe headache, a brief loss of consciousness, and vomiting. Computed tomography (CT) scan showed a subarachnoid haemorrhage in the basal cistern. CT angiography showed a bilobed right ACoA aneurysm with a wide neck and Murphy's teat. The patient was considered for surgery. Clipping of the aneurysm neck was done through two curved clips. During craniotomy closure, the patient started coughing and gagging then a huge IOR was encountered. These events can be mainly attributed to unintended inadequate anaesthesia, particularly muscle relaxants. The bleeding ceased after two suction catheters were inserted, temporary clips were applied, and the readjustment of permanent clips. After surgery, the patient showed a left-sided weakness. His postoperative CT scan showed a right distal anterior cerebral artery (ACA) territory infarction. The weakness improved in the follow-up period.

**Conclusion.** Delayed IOR due to early awaking from anaesthesia should be considered a potential source of complications and bad outcomes in aneurysm surgery.

#### Keywords

microsurgical clipping, intraoperative rupture, inadequate anaesthesia

 $\ge$ 

#### Corresponding author: Samer Hoz

Department of Neurosurgery, University of Cincinnati, Cincinnati, OH, USA

hozsamer2055@gmail.com

Copyright and usage. This is an Open Access article, distributed under the terms of the Creative Commons Attribution Non-Commercial No Derivatives License (https://creativecommons .org/licenses/by-nc-nd/4.0/) which permits noncommercial re-use, distribution, and reproduction in any medium, provided the original work is unaltered and is properly cited. The written permission of the Romanian Society of Neurosurgery must be obtained for commercial re-use or in order to create a derivative work.

> ISSN online 2344-4959 © Romanian Society of Neurosurgery



First published June 2023 by London Academic Publishing www.lapub.co.uk

#### INTRODUCTION

Intraoperative rupture (IOR) of aneurysm is a dreadful complication that causes significant morbidity and mortality worldwide [2]. The overall incidences of IOR are 6.7 percent per aneurysm and 7.9 percent per surgery [10]. IOR can be classified according to specific times within the surgery into pre-dissecting, dissecting, clipping, and post-clipping [10]. Regarding its causes, IOR can be attributed to a variety of parameters, including hypertension, increased intracranial pressure (ICP), the fragility of the vessels due to comorbidities, procedural related, and inadequate anesthesia [4,5]. In surgery, rerupture of the aneurysm intraoperatively due to insufficient anesthesia is scarcely reported. Here, we described a case of a re-ruptured anterior communicating artery (ACoA) aneurysm after incomplete clipping of the aneurysmal neck during craniotomy closure due to unintended early wake-up from anesthesia.

#### **CASE DESCRIPTION**

An otherwise healthy 38-year-old male suddenly developed a severe headache, brief loss of consciousness, and vomiting. The patient presented no weakness and uncontrollable hypertension, and he is a heavy smoker. His initial computed tomography (CT) scan showed subarachnoid hemorrhage (SAH) in the basal cistern. CT angiography exhibiting a bilobed right inferiorly directed ACoA aneurysm (9 mm) with a wide neck and Murphy's teat. The patient was considered for surgery. The endovascular option is usually not applicable in Iraq due to its high cost and absence of proper health insurance.

Following the typical operative steps of the right supra-orbital approach, the aneurysm was identified. The application of a temporary clip was performed on the ipsilateral A1 for proximal control. Clipping of the aneurysm neck was done through two curved clips. However, Severe arachnoid adhesions due to SAH renders the confirmation of complete clipping, which is not feasible. Next, muscle wrapping is applied around the aneurysmal neck to enforce the clipping construct, followed by hemostasis.

During the closure, the patient suddenly moved his head and started coughing (resisting the endotracheal tube). Concretely, a huge IOR has been encountered, and bleeding fills the operative field. These events can be mainly attributed to unintended inadequate anesthesia, particularly muscle relaxants. Here, two suction catheters were used to control the bleeding with the application of temporary clips under a microscope. To be noticed, the permanent clips were moved after the IOR. Eventually, the clips were adjusted to include the whole aneurysmal neck, and the IOR stopped. This takes around seventeen minutes from the moment of rupture. Postoperatively, the patient showed a left-sided weakness grade of 0 on The Medical Research Council of Canada (MRC) scale. His postoperative CT scan showed a right distal anterior cerebral artery (ACA) territory infarction (Figure 1). The weakness improved to grade 4 over the next three weeks. At a 3-month follow-up, the patient was neurologically intact with the imaging showed no aneurysm.

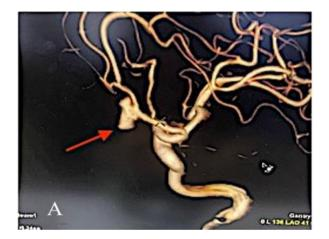

**Figure 1.** (**A**) (Pre-Operative) 3D constructed imaging of cerebral catheter angiography showing a right bilobed inferiorly directing anterior communicating artery aneurysm (Red arrow) with a superiorly directing Murphy's teat.

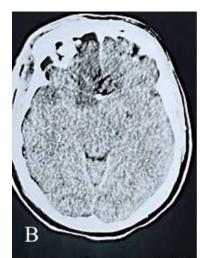

(**B**) (Post-Operative) CT scan (axial view) showing ipsilateral anterior communicating artery (ACA) distal territory infarction.

#### DISCUSSION

The incidence of overall IOR has recently varied between 15 and 50 % [7]. Leipzig TJ et al, reported that the ruptured aneurysms rate is significantly higher than the unruptured (10.7 versus 1.2 %, P <0.0001). Among the 970 ruptured aneurysms treated surgically, 104 of the cases have IORs, and its rate in the ruptured aneurysms constitutes 92 % of all IORs [10]. They also reported that IOR in the ruptured aneurysms during clipping occurred in 49 cases (47.1%) while occurred in 42 cases (40.4%) during the dissection [10]. However, pinpointing the exact cause of IOR is quite challenging.

The location of the aneurysm is a major risk factor for IOR. The ACoA and posterior communicating artery aneurysms and the posteroinferior cerebellar artery aneurysm were more likely to rupture intraoperatively [4,10]. However, Sundt et al, discovered no association between aneurysm site and IOR [13]. Aneurysms originating from the ACoA and anterior cerebral artery had a greater incidence of IOR, with a rate of 36.9%, according to Schramm and Cedzich [12]. In contrast, neither Giannotta et al nor Houkin et al found evidence that ACoA aneurysms had greater IOR rates [7,9]. Middle cerebral artery aneurysms were found to have lower IOR rates in various studies [7]. In our report, the site was inferiorly directed ACoA aneurysm.

Other factors predisposing to IOR can be categorized into preprocedural and intraprocedural [4]. Preprocedural rupture of cerebral aneurysms, though uncommon, can result in devastating consequences with a high fatality rate. This phase of IOR is influenced by factors associated with anesthesia. There is a delicate balance Between mean arterial pressure, ICP, and transmural pressure (TMP). Acute changes in hemodynamics during the induction, surgical incision, and skull pin fixation may raise transmural pressure and may predispose IOR [8]. Sudden coughing or gagging at this stage can cause an abrupt increase in blood pressure and ICP, resulting in a premature rupture [15]. On the other hand, intraprocedural-related factors are primarily determined by arterial wall fragility, which can be influenced by various comorbidities such as a history of coronary artery disease, hyperlipidemia, COPD, and race [6]. IOR can be encountered during different phases of surgery, such as in the pre-dissection phase, dural and arachnoid opening, clipping, hematoma evacuation, or during brain retraction [4,6].

On the other hand, brain swelling is a significant factor for IOR during the dissection phase [9]. During the clipping phase, IOR may occur due to 1) increased turgor in the aneurysm's dome due to pressure transmitted from the neck while applying the clip, 2) detachment of an adherent dome as the clip closure slightly moves the aneurysm, 3) tearing of the neck due to clip misapplication, or 4) shearing of the aneurysmal neck from the parent arterial wall [10]. In our case, the IOR occurred during craniotomy closure (post clipping) which is a very rare phenomenon and an equally challenging situation. The main factor that contributed to the IOR during the closure, in this case, is the unintended inadequate anesthesia resulting in the patient awakening during the craniotomy closure, where he experiences recurrent coughing and gagging.

This was attributed to insufficient muscle relaxant dosing or quality that resulted in a sudden increase in the ICP and eventually the IOR. Despite the patient history of heavy smoking and uncontrollable hypertension, these risk factors may lead to early rupture rather than delayed (post clipping) rupture.

The confirmation of complete clipping is usually difficult due to the challenging anatomy of the ACoA complex and thick adhesions from the SAH, which led to constructing the clipping with muscle wrapping. This step is usually sufficient to protect the aneurysm from rupture. However, in our case, the early waking from anesthesia made the clipping construct fails and resulted in IOR.

The management of IOR has surgical and nonsurgical aspects. Surgery-wise, the use of temporary clipping aid in accurate aneurysm clipping and reduce the risk of IOR [1,3,14]. Factors that influence the success of temporary clipping may include aneurysm location, duration of application, and age [11]. The non-surgical aspects of IOR management may consist of cerebral protection, temperature regulation (hypothermia), hemodynamic set points adjustment, and neurophysiological monitoring. These treatment options may all have an impact on temporary occlusion results. However, the current evidence on the usage and benefit of each option is debatable [16]. The prevention of IOR will depend on identifying all potential factors and treating them accordingly. Thus, ensuring IOR-related complication avoidance and improving the overall patient outcome.

The current literature is mixed regarding the outcome of IOR and its long-term neurological outcomes in the form of stroke. Some studies have found that intraoperative rupture has a negative impact on the outcome; however, these findings should be interpreted in light of a variety of parameters, including size, location, treatment (clipping vs. coiling), age, management strategies, and the surgeon expertise. The outcome of IOR with its re-rupture in our case is an ischemic stroke in the distal circulation territory of ipsilateral (right) ACA due to prolong application of the temporary clip after re-rupture. However, our patient is fortunate enough that the deficit is eventually resolved with rehabilitation.

In summary, patients with delayed IOR during the post-clipping phase can be managed with the typical steps of treating Intraoperative bleeding with a relatively higher risk of complications. Prevention of the delayed IOR can be achieved with adequate anesthesia toward the end of surgery. When construction of the clipping is not straightforward, it may become vulnerable to external circumstances.

#### **C**ONCLUSIONS

Intraoperative rupture during aneurysm surgery closure due to early wakeup from anesthesia should be highlighted as a potential source of complications and poor outcomes. Sufficient anesthesia is necessary to prevent delayed intraoperative rupture.

#### REFERENCES

- Ausman J, Diaz F. Intraoperative aneurysmal rupture: Incidence, outcome, and suggestions for surgical management. Neurosurgery. 1986;18:706-7.
- Bederson JB, Connolly ES Jr, Batjer HH, Dacey RG, Dion JE, Diringer MN, Duldner JE Jr, Harbaugh RE, Patel AB, Rosenwasser RH; American Heart Association. Guidelines for the management of aneurysmal subarachnoid hemorrhage: a statement for healthcare professionals from a special writing group of the Stroke Council, American Heart Association. Stroke. 2009 Mar;40(3):994-1025.
- Bellotti C, Oliveri G, Allegra G, et al. Temporary clipping in the surgery of endocranial aneurysms. Journal of Neurosurgical Sciences. 1998;42(1):77–79.
- Chowdhury T, Cappellani RB, Sandu N, Schaller B, Daya J. Perioperative variables contributing to the rupture of

intracranial aneurysm: an update. The Scientific World Journal. 2013 Jan 1;2013.

- 5. Chowdhury T, Petropolis A, Wilkinson M, Schaller B, Sandu N, Cappellani RB. Controversies in the anesthetic management of intraoperative rupture of intracranial aneurysm. Anesthesiology Research and Practice. 2014 Mar 3;2014.
- Elijovich L, Higashida RT, Lawton MT, et al. Predictors and outcomes of intraprocedural rupture in patients treated for ruptured intracranial aneurysms: the CARAT study. Stroke. 2008;39(5):1501–1506.
- Giannotta SL, Oppenheimer JH, Levy ML, Zelman V. Management of intraoperative rupture of aneurysm without hypotension. Neurosurgery. 1991 Apr 1;28(4):531-6.
- Guy J, McGrath BJ, Borel CO, Friedman AH, Warner DS. Perioperative management of aneurysmal subarachnoid hemorrhage: Part 1. Operative management. Anesthesia & Analgesia. 1995 Nov 1;81(5):1060-72.
- 9. Houkin K, Kuroda S, Takahashi A, et al. Intra-operative premature rupture of the cerebral aneurysms. Analysis of the causes and management. Acta Neurochirurgica. 1999;141(12):1255–1263.
- Leipzig TJ, Morgan J, Horner TG, Payner T, Redelman K, Johnson CS. Analysis of intraoperative rupture in the surgical treatment of 1694 saccular aneurysms. Neurosurgery. 2005 Mar 1;56(3):455-68.
- Ogilvy CS, Carter BS, Kaplan S, Rich C, Crowell RM. Temporary vessel occlusion for aneurysm surgery: risk factors for stroke in patients protected by induced hypothermia and hypertension and intravenous mannitol administration. Journal of Neurosurgery. 1996;84(5):785–791.
- Schramm J, Cedzich CC. Outcome and management of intraoperative aneurysm rupture. Surgical neurology. 1993 Jul 1;40(1):26-30.
- 13. Sundt TM, Kobayashi S, Fode NC, Whisnant JP. Results and complications of surgical management of 809 intracranial aneurysms in 722 cases: related and unrelated to grade of patient, type of aneurysm, and timing of surgery. Journal of neurosurgery. 1982 Jun 1;56(6):753-65.
- 14. Taylor CL, Selman WR, Kiefer SP, Ratcheson RA. Temporary vessel occlusion during intracranial aneurysm repair. Neurosurgery. 1996;39(5):893–906.
- Tsementzis SA, Hitchcock ER. Outcome from "rescue clipping" of ruptured intracranial aneurysms during induction anaesthesia and endotracheal intubation. Journal of Neurology Neurosurgery & Psychiatry. 1985;48(2):160–163.
- Zhou LF, Li SQ, Yang ML. Temporary arterial occlusion during intracranial aneurysm surgery. Chinese Medical Journal. 1993;106(11):803–808.