Romanian NEUROSURGERY

Vol. XXXVI | No. 3 September 2022

Haemorrhagic progression of contusions after traumatic brain injury in orally anticoagulated patient. The Rule of (6l's)

> Tariq Janjua, Ebtesam Abdulla, Amit Agrawal, Moshiur Rahman, Ivan Lozada, Yelson Alejandro Picon Luis Rafael Moscote-Salazar

DOI: 10.33962/roneuro-2022-052



Haemorrhagic progression of contusions after traumatic brain injury in orally anticoagulated patient. The Rule of (6I's)

Tariq Janjua¹, Ebtesam Abdulla², Amit Agrawal³, Moshiur Rahman⁴, Ivan Lozada⁵, Yelson Alejandro Picon⁵, Luis Rafael Moscote-Salazar⁵

¹ Department of Critical Care Medicine, Physician Regional Medical Centre, Naples, FL

² Department of Neurosurgery, Salmaniya Medical Complex, Manama, Bahrain

³ Department of Neurosurgery, All India Institute of Medical Sciences, Saket Nagar, Madhya Pradesh, INDIA

⁴ Department of Neurosurgery, Holy Family Red Crescent Medical College Hospital, Dhaka, BANGLADESH

⁵ Colombian Clinical Research Group in Neurocritical Care, Bogota, COLOMBIA

ABSTRACT

Traumatic brain injury carries a high risk of neurological disability and fatality¹⁻⁸. The extent of the injury to the neuronal tissue following a head impact defines the primary injury. The acceleration energy delivered at the time of impact provokes this injury. There are numerous secondary responses to the injury that mostly intensify the primary injury. When a head impact causes a contusion, the hemorrhagic injury frequently progresses over the first few hours after impact, either growing or developing new, non-contiguous hemorrhagic lesions, a condition known as the hemorrhagic progression of a contusion^{1,2,4,7,9-14}.

ILLUSTRATED CASE

An 88-year-old woman was admitted with a severe headache, multiple emetic episodes, and a brief loss of consciousness after falling while doing housework. Her past medical history included anticoagulation with warfarin for atrial fibrillation (international normalized ratio (INR): 3.75). She had normal vital signs and a grossly intact neurological examination on admission. A cranial computed tomography (CT) scan was performed 45 minutes after arrival to the emergency department, which revealed small bifrontal contusions (Fig 1). It was decided to transfer her to the intermediate care unit with non-invasive hemodynamic monitoring, analgesia, continuous neurological evaluation, and neurosurgical evaluation. At 18 hours, she started Keywords intracerebral hemorrhage, contusion, traumatic brain injury

 \succ

Corresponding author: Ebtesam Abdulla

Department of Neurosurgery, Salmaniya Medical Complex, Manama, Bahrain

Dr.Ebtesam@hotmail.com

Copyright and usage. This is an Open Access article, distributed under the terms of the Creative Commons Attribution Non-Commercial No Derivatives License (https://creativecommons .org/licenses/by-nc-nd/4.0/) which permits noncommercial re-use, distribution, and reproduction in any medium, provided the original work is unaltered and is properly cited. The written permission of the Romanian Society of Neurosurgery must be obtained for commercial re-use or in order to create a derivative work.

> ISSN online 2344-4959 © Romanian Society of Neurosurgery



First published September 2022 by London Academic Publishing www.lapub.co.uk having emetic episodes and drowsiness. An emergent follow-up cranial CT scan showed extensive bifrontal and bitemporal contusions with intraventricular bleeding (Fig 2). Due to rapid deterioration of the respiratory pattern, the airway was protected with a sequence of rapid intubation, sedation, protective mechanical ventilation, osmotherapy, fresh frozen plasma, and prothrombin complex concentrate. The patient progressed to coma and expired 36 hours after her presentation.

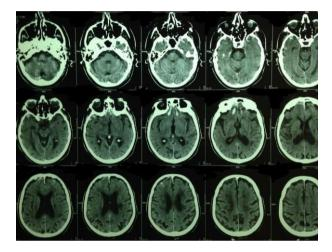

Figure 1. CT scan head on admission

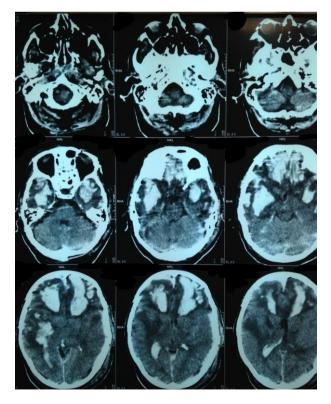

Figure 2. Follow-up CT scan showing marked changes with extensive intracerebral bleeding

ANTICOAGULANT-ASSOCIATED ICH

Anticoagulated patients represent a major neurocritical care burden, as anticoagulation is one of the leading risk factors for intracranial hemorrhage (ICH) after a head impact.¹⁵ The risk of developing ICH after a head injury is 42.2 times higher in patients on oral anticoagulants than in control patients.¹⁶ Aggravating factors associated with anticoagulant-induced bleeding complications include older age, alcohol abuse, renal and hepatic insufficiency, uncontrolled anticoagulant, the targeted intensity of anticoagulant, prior stroke, anti-platelet concomitant therapy, and hypertension.^{6,8,9-13} As a result, prompt screening strategies, and interventions that promote better neurological outcomes in the anticoagulated population after head impact are critical.

WARFARIN VERSUS DIRECT ORAL ANTICOAGULANTS (DOACs)

Recent randomized trials on orally anticoagulated participants for atrial fibrillation have demonstrated a 50% reduction in the incidence of ICH with DOACs compared to warfarin.¹⁷⁻²⁰ Nevertheless, given the high prescription rates of DOACs and unavailability of the specific reversal agents, ICH development with DOACs has become an important issue and can result in permanent disability and fatality, as with warfarin.¹⁸⁻²¹ In a randomized clinical trial by Hankey et al²² (2014), the fatality rate from anticoagulantassociated ICH was 49% (85/172), and among 85 participants who experienced fatality due to anticoagulant-associated ICH, 50% (54/85) were assigned with warfarin and 48% were assigned with rivaroxaban (31/85). Given the fact that there is an insignificant difference in fatality rate between DOAC and warfarin, the natural history of DOAC-associated ICH should be broadly investigated, and prospective studies on hematoma expansion in this specific group are warranted.

EUROPEAN FEDERATION OF NEUROLOGICAL SOCIETIES (EFNS) GUIDELINES

In 2002, EFNS set guidelines targeting all anticoagulated participants with normal initial CT scans after sustaining a minor head impact.⁴⁻⁶ The EFNS guidelines entailed one-day admission for close neurological observation, and a second head CT scan before discharge to rule out delayed ICH.⁴⁻⁶ However, the growing body of research showed heterogenicity

to support EFNS recommendations for anticoagulated patients after minor head impacts.

A recently published meta-analysis by Puzio et al⁷ (2021) estimated 2.43% (95% CI, 1.31-3.88%) and 2.31% (95% CI, 1.26-3.66%) for delayed ICH on DOACs and warfarin, respectively. Only a minority of 0.6% (2/1263) and 0.48%(8/1788) of those on DOACs and warfarin, respectively, reported fatalities, while the majority 86% (59/69) had no clinical complications. The authors concluded that screening for delayed ICH for those on oral anticoagulants is not warranted based on their estimated overall crude risk of fatality 0.36% (11/3051).⁷

In contrast, in a published study by Menditto et al¹ (2012) on the delayed ICH in orally anticoagulated participants, it was found that 6% (5/87) of participants with normal initial scans, developed delayed ICH, which was evident in a CT scan performed 24 hours after the trauma. The estimated relative risk of delayed ICH with an initial INR greater than 3.0 was 14 (95% CI, 4-49).¹ In a meta-analysis by Betchelor et al¹⁴ (2012) the estimated higher odd ratio of fatalities in patients on warfarin with the head impact was 2.0008 (95% CI, 1.634-2.467). Accordingly, the authors supported the advisability of a second head CT scan as advocated by EFNS guidelines.

CONFOUNDING FACTORS OF HAEMORRHAGIC

PROGRESSION

The challenges in defining the confounding factors of hemorrhagic progression in specific patients on oral anticoagulants include a paucity of relevant clinical data. However, various predictors have been reported in the literature concerning post-traumatic hematomas associated with trauma in general participants.

I. Increased age

In a published study by Melamed et al²³ (1980) and Purkayastha et al²⁴ (2014), increased age has been associated with contusion progression through several mechanisms. Increased age induces structural weakness in the cerebral microvasculature, endothelium loss, and reduced resting cerebral blood flow, which can consequently contribute to contusion progression.^{23,24}

II. Intractable headache and emesis

The most common symptoms of a cerebral contusion are headache, emesis, concentration

problems, and memory loss.²⁵ Patients struggling with continued symptoms despite proper medical management should warrant a second screening with a CT scan as the progression of contusion is highly expected.

III. Increased systemic blood pressure (BP) at admission

In a retrospective study by Wan et al⁸ (2017), hypertensive participants had 4.5 times the incidence of ICH progression compared to normotensive participants, which can be ascribed to increased baseline blood-brain barrier permeability.

IV. Inclined Glasgow coma score (GCS) at admission The initial GCS has been a predictor for contusion progression. The contusion progression was reported with GCS <14 by White et al⁹ (2009), GCS \leq 5 by Qureshi et al¹⁰ (2015), and GCS <8 by Carnevale et al¹¹ (2018).

V. INR level >1.2, Platelet count <100 × 10⁹ /L

Regarding laboratory parameters, White et al⁹ (2009) and Wan et al⁸ (2017) demonstrated contusion progression three times in participants whose initial INR was>1.2 compared to participants whose initial INR was ≤1.2. It has been shown by Sharma et al¹² (2016) that contusion progression increases seven times for each unit increase in INR. Additionally, Juratli et al¹³ (2014) showed a strong association between contusion progression and platelet count <100 × 10⁹/L, about six times the increased risk.

VI. Intoxication by alcohol

Several studies have shown a higher frequency of contusion progression with alcohol intoxication.^{11,13, 26.27} Alcohol intoxication contributes to coagulopathy through several mechanisms, including impairment of platelet function and reduction of vascular tone; both counteract each other on contusion progression.²⁷ Although the association has been reported, the causality remains unknown.

6l's Rule

1.	Increased age
2.	Intractable Headache and emesis
3.	Increased systemic BP at admission
4.	Inclined GCS at admission
5.	INR Level >1.2, PLT < 100 × 109 /L
6.	Intoxication by alcohol

As a goal to prevent deaths in patients with head impact and oral anticoagulants, we proposed the 6 Is rule (Table 1). The presence of any of the (i) in context with the history of current oral anticoagulant use indicates admission and performance of serial CT scans after 24 hours or according to neurosurgeon criteria. Applying and spreading the rule of the (6Is) will facilitate the identification of high-risk individuals and thus early recognition of possible delayed ICH or contusion progression. This can be a potentially useful, and reliable objective screening tool for emergency physicians, nurses, and nursing assistants.

REFERENCES

- Menditto V, Lucci M, Polonara S, et al. Management of minor head injury in patients receiving oral anticoagulant therapy: A prospective study of a 24- hour observation protocol. Annals of Emergency Medicine.2012: 59 (6): 451-455.
- Nishijima D, Offerman S, Ballard D, et al. Risk of traumatic intracranial haemorrhage in patients with head injury and preinjury Warfarin or Clopidogrel Use. Academic Emergency Medicine.2013: 20: 140-145.
- Sharif-Alhoseini M, Khodadadi H, Chardoli M, et al. Indications for brain computed tomography scan after minor head injury. Journal of Emergencies, Trauma and Shock.2011: 4 (4): 472-476.
- Leiblich A, Mason S. Emergency management of minor head injury in anticoagulated patients. Emerg Med J. 2011;28:115- 118.
- 5. Lavoie A, Ratte S, Clas D, et al. Preinjury warfarin use among elderly patients with closed head injuries in a trauma center. J Trauma. 2004;56:802-807.
- 6. Karni A, Holtzman R, Bass T, et al. Traumatic head injury in the anticoagulated elderly patient: a lethal combination. Am Surg. 2001;67:1098-1100.
- Puzio TJ, Murphy PB, Kregel HR, et al. Delayed Intracranial Hemorrhage after Blunt Head Trauma while on Direct Oral Anticoagulant: Systematic Review and Meta-Analysis. J Am Coll Surg. 2021;232(6):1007-1016.e5.
- Wan X, Fan T, Wang S, et al. Progressive hemorrhagic injury in patients with traumatic intracerebral hemorrhage: characteristics, risk factors and impact on management. Acta Neurochir. 2017;159(2):227–35.
- White CL, Griffith S, Caron J-L. Early progression of traumatic cerebral contusions: characterization and risk factors. J Trauma Inj Infect Crit Care. 2009;67(3):508–15.
- Qureshi Al, Malik AA, Adil MM, Defillo A, Sherr GT, Suri MFK. Hematoma enlargement among patients with traumatic brain injury: analysis of a prospective multicenter clinical trial. J Vasc Interv Neurol. 2015;8(3):42–9.
- 11. Carnevale JA, Segar DJ, Powers AY, et al. Blossoming

contusions: identifying factors contributing to the expansion of traumatic intracerebral hemorrhage. J Neurosurg. 2018;129(5):1305–16.

- Sharma M, Mittal R, Sharma A, Gandhi A. Posttraumatic contusion: clinical and radiologic factors for progression in early postinjury period. Indian J Neurotrauma. 2016;13(1):1–6.
- 13. Juratli TA, Zang B, Litz RJ, et al. Early hemorrhagic progression of traumatic brain contusions: frequency, correlation with coagulation disorders, and patient outcome: a prospective study. J Neurotrauma. 2014;31(17):1521–7.
- 14. Batchelor JS, Grayson A. A meta-analysis to determine the effect of anticoagulation on mortality in patients with blunt head trauma. Br J Neurosurg. 2012;26(4):525-530.
- Dowlatshahi D, Butcher KS, Asdaghi N, Nahirniak S, Bernbaum ML, Giulivi A, et al. Poor prognosis in warfarinassociated intracranial hemorrhage despite anticoagulation reversal. Stroke 2012;43:1812–7.
- 16. Brown JD, Shewale AR, Dherange P et al. A Comparison of Oral Anticoagulant Use for Atrial Fibrillation in the Preand Post-DOAC Eras. Drugs Aging.2016: 33, 427–436.
- 17. Ruff CT, Giugliano RP, Braunwald E, et al. Comparison of the efficacy and safety of new oral anticoagulants with warfarin in patients with atrial fibrillation: a meta-analysis of randomised trials. The Lancet. 2014: 383(9921), 955–962.
- Katsanos AH, Mavridis D, Parissis J, Deftereos S, Frogoudaki A, Vrettou AR, et al. Novel oral anticoagulants for the secondary prevention of cerebral ischemia: a network meta-analysis. Ther Adv Neurol Disord 2016;9:359–68.
- 19. Caldeira D, Barra M, Pinto FJ, Ferreira JJ, Costa J. Intracranial hemorrhage risk with the new oral anticoagulants: a systematic review and meta-analysis. J Neurol 2015;262:516–22.
- Boulouis G, Morotti A, Pasi M, Goldstein JN, Gurol ME, Charidimou A. Outcome of intracerebral haemorrhage related to non-vitamin K antagonists oral anticoagulants versus vitamin K antagonists: a comprehensive systematic review and meta-analysis. J Neurol Neurosurg Psychiatry 2018;89:263–70.
- Kasliwal MK, Panos NG, Munoz LF, Moftakhar R, Lopes DK, Byrne RW. Outcome following intracranial hemorrhage associated with novel oral anticoagulants. J Clin Neurosci 2015;22:212–5.
- 22. Hankey GJ, Stevens SR, Piccini JP, et al; ROCKET AF Steering Committee and Investigators. Intracranial hemorrhage among patients with atrial fibrillation anticoagulated with warfarin or rivaroxaban: the Rivaroxaban Once Daily, Oral, Direct Factor Xa Inhibition Compared With Vitamin K Antagonism for Prevention of Stroke and Embolism Trial in Atrial Fibrillation. Stroke. 2014;45(5):1304-1312.
- 23. Melamed E, Lavy S, Bentin S, Cooper G, Rinot Y. Reduction in regional cerebral blood flow during normal aging in man. Stroke. 1980;11(1):31–5.

- 24. Purkayastha S, Sorond FA. Cerebral hemodynamics and the aging brain. Int J Clin Neurosci Ment Heal. 2014;1(Suppl. 1):S07.
- 25. Kushner D. Mild traumatic brain injury toward understanding manifestations and treatment. Arch Intern Med. 1998;158:1617–1624
- 26. Mehta P, Mehta J, Lawson D, Patel S. Ethanol stimulates

prostacyclin biosynthesis by human neutrophils and potentiates anti-platelet aggregatory effects of prostacyclin. Thromb Res. 1987;48(6):653–61.

27. Zink BJ, Walsh RF, Feustel PJ. Effects of ethanol in traumatic brain injury. J Neurotrauma. 1993;10(3):275–86.