Romanian

NEUROSURGERY

Vol. XXXIV | No. 3

September 2020

Very late recovery of vision after removal of giant pituitary tumour

Forhad H. Chowdhury, Mohammod Raziul Haque

DOI: 10.33962/roneuro-2020-071



Very late recovery of vision after removal of giant pituitary tumour

Forhad H. Chowdhury, Mohammod Raziul Haque

- ¹ Neurosurgery, National Institute of Neurosciences and Hospital, Shere-e-Bangla Nagar, Dhaka, BANGLADESH
- ² Neurosurgery, Dhaka Medical College and Hospital, Dhaka, BANGLADESH

ABSTRACT

Visual impairment is the most common clinical presentation of the pituitary tumour. Visual recovery usually occurs within days to months after surgical removal of the tumor. We report a case of a giant pituitary tumour where preoperatively there was severe visual impairment. Postoperatively he recovered vision in one eye within three months and the other eye remained completely blind for 5 years, then it began to recover very slowly to a serviceable vision in the next six years.

A 22 years old young man presented with progressive loss of vision in both eye for last 2 years. He was near totally blind on right side and could see with to some extent by the left eye. Clinical examination showed, there were only PL and PR on right side where as visual acuity was 6/36 on left side. Confrontation test revealed blind right eye with temporal hemi field cut on left side, which was confirmed by perimetry. Fundoscopy revealed early atrophic changes in left eye and atrophic changes in right eye. Contrast MRI showed giant pituitary adenoma extending into suprasellar and subfrontal region. His hormonal study was normal. He under-went transnasal transspenoidal removal of tumor first but it failed to remove the tumor satisfactorily. So second surgery was done within few days to remove the tumor through right lateral supraorbital frontal craniotomy. Postoperatively his vision on left side began to recover quickly. By the end of three month after operation, visual acuity and visual field on left side recovered completely whereas on the right side it remained as preoperative without any improvement. He was on regular follow up. Five year after operation his vision on right eye began to recover very slowly. It continued to recover for next four years and perimetry showed central and nasal field recovery on the left side [Figure 1]. By the end of 09 years after operation, His visual acuity was 6/6 on left side where as on the right side it was 6/20. MRI showed small residual tumor without further growing for last 09 years [Figure2].

Keywords

very late recovery of vision, giant pituitary tumour



Corresponding author: Forhad Hossain Chowdhury

Assistant Professor, Neurosurgery, National Institute of Neurosciences and Hospital, Shere-e-Bangla Nagar, Dhaka-1207, Bangladesh

forhadchowdhury74@yahoo.com

Copyright and usage. This is an Open Access article, distributed under the terms of the Creative Commons Attribution Non-Commercial No Derivatives License (https://creativecommons.org/licenses/by-nc-nd/4,0/) which permits non-commercial re-use, distribution, and reproduction in any medium, provided the original work is unaltered and is properly cited.

The written permission of the Romanian Society of Neurosurgery must be obtained for commercial re-use or in order to create a derivative work.

> ISSN online 2344-4959 © Romanian Society of Neurosurgery



First published September 2020 by London Academic Publishing www.lapub.co.uk Many factors influences in visual recovery after pituitary surgery such as types of tumor, size of tumor, consistency of tumor, extension and location of tumor, preoperative duration and severity of symptoms, preoperative state of fundus, type and approach of surgery, type of resection, optic canal and optic apparatus decompression etc. 1

Most of the visual recovery occurs with 3-6 month but it may continue several years.2 Although a previous study has reported that the recovery of visual field progresses over several years and that most of the recovery (>50%) occurs in the first 3 to 6 months after surgery, the time course of visual function recovery after transsphenoidal surgery for

pituitary adenomas is unclear.3,4 But after scleral buckling procedure of rhegmatogenous retinal detachment involving the macula the vision may continue to recover up to 10 years.5

To best of our knowledge there is no report (of post pituitary surgery) where visual recovery started 5 years after surgery and that continued for another four years. In our case in early postoperative period less severely affected eye recovered with in three month but blind eye remained blind for five years after operation and there after it went for slow recovery. How and why such thing happened, it's a big question.





Figure 1. Visual fields analysis (VFA). A- before pituitary surgery, left nasal field was the only remaining field of vision. B-04 years after operation, VFA showing left eye fields recovered whereas right eye was totally blind. C- 07 years VFA operation, showing recovery of left sided central and nasal field of vision. D-9 years after operation VFA showing recovery of left sided central and nasal field of vision.

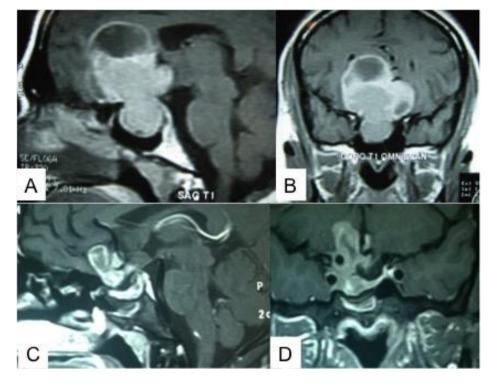

Figure 2. Contrast MRI of brain. A&B – Preoperative MRI; sagittal and coronal view showing giant pituitary tumor. C&D- Post operative MRI 09 years after operation; sagittal and coronal view showing small residual tumor.

REFERENCES

- Carlson AP, Stippler M, and Myers O. Predictive Factors for Vision Recovery after Optic Nerve Decompression for Chronic Compressive Neuropathy: Systematic Review and Meta-Analysis. J Neurol Surg B Skull Base. 2013 Feb; 74(1): 20–38. doi: 10.1055/s-0032-1329624.
- 2. Cohen AR, Cooper PR, Kupersmith MJ, Flamm ES, Ransohoff J.Visual recovery after transsphenoidal removal of pituitary adenomas. Neurosurgery. 1985 Sep;17(3):446-452.
- 3. Okamoto Y, Okamoto F, Yamada S, Honda M, Hiraoka

- T, Oshika T. Vision-Related Quality of Life after Transsphenoidal Surgery for Pituitary Adenoma. Investigative Ophthalmology & Visual Science July 2010, Vol.51, 3405-3410. doi:10.1167/iovs.09-3763.
- Johnson MD Woodburn CJ Vance ML . Quality of life in patients with a pituitary adenoma. Pituitary. 2003;6:81– 87.
- Chang SD, Kim IT. Long-term visual recovery after scleral buckling procedure of rhegmatogenous retinal detachment involving the macula. Korean J Ophthalmol. 2000 Jun;14(1):20-6.