Romanian

NEUROSURGERY

Vol. XXXIV | No. 1 March 2020

Computed tomography-based morphometric measurements of the atlas (C1) posterior arc

Yasar Karatas, Bulent Kaya, Mehmet Fatih Erdi, Fatih Keskin, Densel Arac, Emir Kaan Izci, Mehmet Uyar, Ali Sami Kıvrak, Erdal Kalkan

DOI: 10.33962/roneuro-2020-013



Computed tomography-based morphometric measurements of the atlas (C1) posterior arc

Yasar Karatas¹, Bulent Kaya¹, Mehmet Fatih Erdi², Fatih Keskin², Densel Arac², Emir Kaan Izci³, Mehmet Uyar², Ali Sami Kıvrak¹, Erdal Kalkan¹

- ¹ Medova Hospital, Turkey
- ² Necmettin Erbakan University, Meram Medical Faculty, Turkey
- ³ Meram Training and Research Hospital, Department of Neurosurgery, Turkey

ABSTRACT

Study design: Single-center retrospective study

Objectives: This study is performed to determine the anatomic feasibility of the C1 posterior arc screw and help select an optimal screw trajectory in treating patients with craniovertebral junction pathologies.

Material and Methods: We reported a single-centre retrospective study. Forty patients (20 male and 20 female) who underwent cervical computed tomography (CT) were chosen from the hospital records. Based on CT images, we measured left laminar length (LLL), right laminar length (RLL), left laminar angle (LLA), right laminar angle (RLA), left laminar axial thickness (LLAT), right laminar axial thickness (RLAT), left laminar coronal thickness (RLCT), and craniocaudal angle (CCA) of the C1 posterior arc.

Results: The mean values and standard deviations (SD) for nine parameters at the C1 posterior arc were determined. LLL, RLL, LLCT, and RLCT were statistically longer in men than women. RLAT was bigger in men but there was no statistical difference. RLA was statistically wider in women than men. LLA and CCA were wider in women but there was no statistical difference, LLAT was bigger in women but there was no statistical difference in measurements by age.

Conclusion: The results of this study are important to avoid neurovascular injury and pedicle breakage because of choosing large screw while performing C1 laminar screw fixation.

INTRODUCTION

The first cervical vertebra is also referred to the atlas¹. Posterior wiring^{2,3}, transarticular screws⁴, and pedicle or lateral mass screws⁵ methods largely used for C1 posterior fixation. Recently, the screw fixation has been preferred instead of wiring or hooks because of providing rapid stability and great fusion rate⁶. However, screw fixation is associated with an increased risk of vertebral artery (VA), spinal cord, and root injury. Missing to identify VA anomalies can cause iatrogenic

Keywords

computed tomography, morphometric measurements, atlas (C1) posterior arc



Corresponding author: Yasar Karatas

Medova Hospital, Turkey

yasarkrts@gmail.com

Copyright and usage. This is an Open Access article, distributed under the terms of the Creative Commons Attribution Non-Commercial No Derivatives License (https://creativecommons.org/licenses/by-nc-nd/4,0/) which permits non-commercial re-use, distribution, and reproduction in any medium, provided the original work is unaltered and is properly cited.

The written permission of the Romanian Society of Neurosurgery must be obtained for commercial re-use or in order to create a derivative work.

> ISSN online 2344-4959 © Romanian Society of Neurosurgery



First published March 2020 by London Academic Publishing www.lapub.co.uk VA injury and cerebrovascular accidents in cervical spine surgery⁷. The most dangerous level is the C1-2 level for a posterior approach and C7 for an anterior approach. Therefore, an excellent assessment for the variations in the course of the VA is vital for surgeons working from a posterior approach in the upper cervical spine⁸. In this study, we measured C1 posterior arc parameters to create an alternative surgical way to lateral mass screws and pedicular screws.

MATERIALS AND METHODS

Fourty patients (20 male and 20 female) who underwent cervical computed tomography (CT) between 2017 and 2019 in our hospital were chosen from the hospital's picture archiving and communication system (PACS). None of the patients included in the study had cervical spine or craniovertebral junction trauma. Siemens Somatom Perspective 128 slices CT was used to perform CT examinations and measurements on patients. CT scans were performed by the same team. Heads of all patients were fixed in the same position on

computed tomography. We assessed axial, sagittal, and coronal CT cuts and measured nine parameters on the C1 posterior arc. Left and right laminar lengths (LLL, RLL) were calculated by measuring the line from posterior tubercle to transverse foramen (Figure 1). Left and right lamina angles (LLA, RLA), which also mean mediolateral angle, were calculated as the angle of the lamina with the line passing through the anterior and posterior tubercle (Figure 2). Left and right axial laminar thicknesses (LLAT, RLAT) were measured from the middle of the lamina (Figure 3). Left and right coronal laminar thicknesses (LLCT, RLCT) were measured from the middle of the lamina (Figure 4). Craniocaudal angle (CCA) was measured as the angle of the lamina with the line that parallel to the earth (Figure 5). We investigated the difference between men and women and patients under fifty and patients over fifty years. Data were analyzed by SPSS (version 24.0, SPSS Inc.) and expressed as mean ± SD. Comparisons were made using the t-test. Differences among the groups were assessed using the independent samples test. A p value < 0.05 was considered statistically significant.

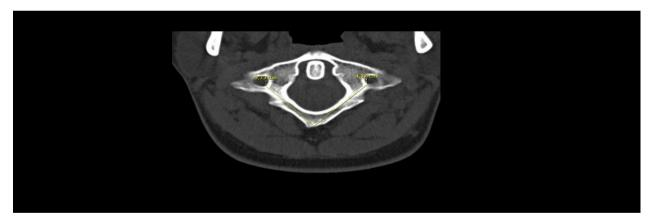

Figure 1. Laminar length was defined as linear measurement from posterior tubercle to transverse foramen both right and left side.

Figure 2. Laminar angles were defined as the angle of the lamina with the line passing through the anterior and posterior tubercle.

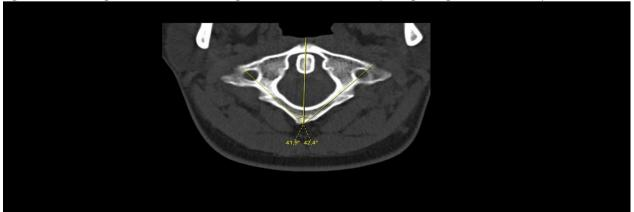

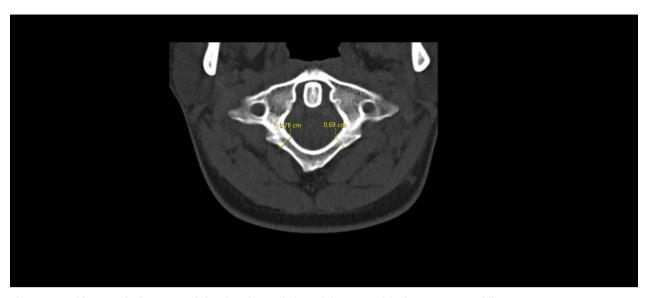

Figure 3. Axial laminar thickness was defined as the mediolateral diameter of the lamina at its middle point.

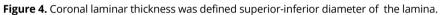

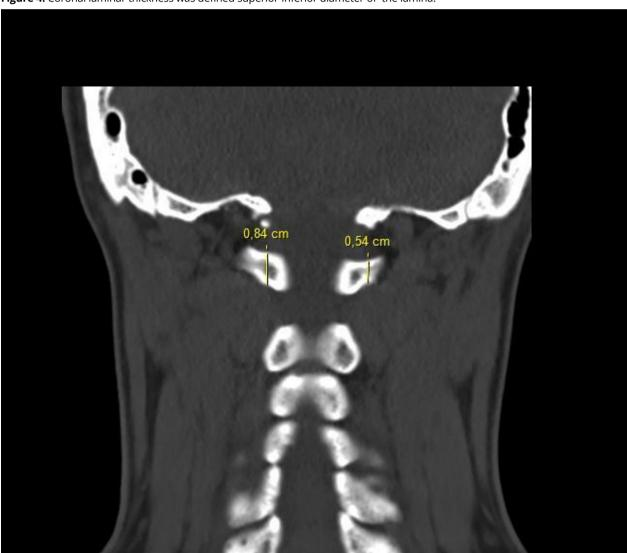

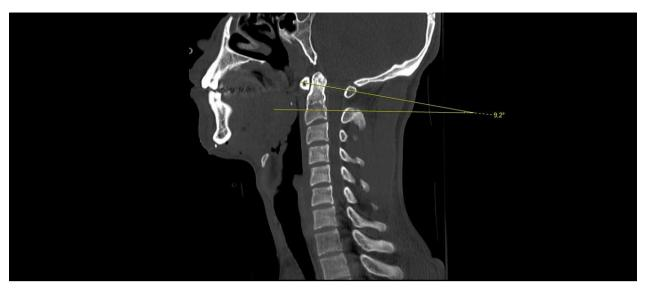

Figure 5. Cranio-caudal angle (CCA) was measured as the angle of the lamina with the line that parallel to the earth.

RESULTS

A total of 40 patients and their lamina were analyzed. Measurements belong to men and women are presented in Table 1. There were 20 men and 20 women in the study. The mean LLL 350,8500±26,12374 mm in male and 315,0000±26,24380 mm in female. There was a statistical difference between male and female by LLL(p=.000). The average laminar length in right side (RLL) significantly in men was longer (342,0500±22,48854 mm) than that in women (314,5000±24,15411 mm) (p=0.001). statistically wider in women (48,2650±3,49666 mm) than men (40,5650±15,85308 mm). LLA was measured 45,1800±10,04084 mm in men and 48,3200±2,94379 mm in women. These results revealed that no statistical significance was detected in the LLA along with men and women (p > 0.050). LLAT was measured 60,9000±9,74355 mm in men and 61,1000±10,70121 mm in women. There were no statistical differences between the groups. RLAT was measured 63,6000±10,89858 mm in men and 61,2500±11,77363 mm in women. There were no statistical differences between the groups. RLCT were statistically longer in men (57,1000±11,87611 mm) than women (44,9500±12,06768 mm). LLCT was measured 55,5500±10,56048 mm in men and 46,0000±12,13520 mm in women. There were no statistical differences between the groups. The mean CCA was 10,0250±5,07459 mm in male and 10,3700±5,19535 mm in female. There were no statistical differences between the groups. There were 25 patients (62.5%) under 50 years and 15 patients (37.5%) upper 50 years. Measurements belong to age are presented in Table 2. There was no statistical difference in any measurements by age.

DISCUSSION

Craniovertebral junction (CVI) is osteoligamentous membranous complex composed between brain and spinal cord. Layers of muscles, ligaments, and membranes promote bony complex of occiput, atlas, and axis from all around which helps in providing motion as well as stability to this field. CVJ can be affected by congenital, developmental, degenerative, traumatic, and neoplastic pathologies^{9, 10}. It is very hard to diagnose instability of the CVJ and treat due to their complex anatomical composition and biomechanical characteristics. CVJ injuries may lead to sudden fatality or delayed impairment of neurological function¹¹. Especially C1-2 fixation techniques have been improved to overcome those troubles. C1 lateral mass - C2 pedicle screw fixation using has been raised since it was presented in 1994 by Goel and Laheri⁵ and modified in 2001 by Harms and Melcher⁶. The patients that have anomalies on the bone or VA anatomy are under injury risk while performing these techniques. The authors reported C1 posterior arch screw to reduce the risk of VA injury¹². The coexistence of a small pedicle and high riding vertebral artery is a risk factor for vertebral artery injury¹³. Interlaminar screw placement is safe in patient that have unilateral vertebral artery occlusion, patients have large paravertebral venous plexus, patients with fracture near lateral mass or pedicle screw placement site^{14, 15}. Studying near the fracture site can cause much bleeding. While interlaminar screw placement, surgeons don't study around large venous plexus. This situation provides to avoid much bleeding. Zarro et al compared the pullout strength of C1 lateral mass screw with unicortical C1 posterior arc screw. They found that unicortical C1 posterior arc screw is stronger than the C1 lateral mass screw in the axial direction¹⁶. Jin et al. showed that there is no statistical difference between unilateral C1 posterior arc screw- C2 laminar screw combined with unilateral C1-2 pedicular screw and whole pedicular screw insertion as performing acute stability in cadaver study¹⁷. As a result, the C1 interlaminar screw placement is safe salvage technique for craniovertebral junction stabilization and provides strong fusion.

CONCLUSION

The appropriate laminar screw sizes in the left side in men are 350 mm length, 60 mm axial thickness and 55 mm coronal thickness. The appropriate laminar screw trajectories in the left side in men angles were 45' medio-lateral angle and 10' craniocaudal angle. The appropriate laminar screw sizes in right side in men are 342 mm length, 40 mm axial thicknes and 57 mm coronal thickness. The appropriate laminar screw trajectories in the right side in men angles were 40' mediolateral angle and 10' craniocaudal angle. The appropriate laminar screw sizes in left side in women are 315 mm lenght, 61 mm axial thickness and 46 mm coronal thickness. The appropriate laminar screw trajectories in the left side in men angles were 48' mediolateral angle and 10' craniocaudal angle. The appropriate laminar screw sizes in the right side in women are 314 mm length, 61 mm axial thickness and 44 mm coronal thickness. The appropriate laminar screw trajectories in the left side in men angles were 48' mediolateral angle and 10' craniocaudal angle.

REFERENCES

 Arslan SG, Dildes N, Kama JD. Cephalometric investigation of first cervical vertebrae morphology and hyoid position in young adults with different sagittal skeletal patterns. Sci World J. 2014;2014:159784.

- Gallie WE. Fractures and dislocations of the cervical spine. Am J Surg. 1936;46:495-9.
- Brooks AL, Jenkins EB. Atlanto-axial arthrodesis by the wedge compression method. J Bone Joint Surg Am. 1978;60:279-84.
- Grob D, Magerl F. Surgical stabilization of C1 and C2 fractures. Orthopade. 1987;16:46-54.
- Goel A, Laheri V. Plate and screw fixation for atlantoaxial subluxation. Acta Neurochir (Wien). 1994;129: 47-53.
- Harms J, Melcher RP. Posterior C1-C2 fusion with polyaxial screw and rod fixation. Spine (Phila Pa 1976). 2001;26:2467-71.
- 7. Burke JP,Gerszten PC,WelchWC. latrogenic vertebral artery injury during anterior cervical spine surgery. Spine J. 2005;5(5):508-514.
- 8. Smith MD, Emery SE, Dudley A, Murray KJ, Leventhal M. Vertebral artery injury during anterior decompression of the cervical spine. A retrospective review of ten patients. J Bone Joint Surg Br. 1993;75-B(3):410-415.
- Rhoton AL., Jr The foramen magnum. Neurosurgery. 2000;47(Suppl 1):S155–93. [PubMed]
- Kawashima M, Tanriover N, Rhoton AL, Jr, Ulm AJ, Matsushima T. Comparison of the far lateral and extreme lateral variants of the atlanto-occipital transarticular approach to anterior extradural lesions of the craniovertebral junction. Neurosurgery. 2003;53:662–74.
- Dickman CA, Papadopoulos SM, Sonntag VK, Spetzler RF, Rekate HL, Drabier J: Traumatic occipitoatlantal dislocations. J Spinal Disor. 1993;6: 300-313.
- 12. Jin GX, Wang H, Li L, et al. C1 posterior arch crossing screw fixation for atlantoaxial joint instability. Spine (Phila Pa 1976). 2013; 38(22): E1397–E1404.
- 13. Yeom JS, Buchowski JM, Kim HJ, Chang BS, Lee CK, Riew KD. Risk of vertebral artery injury: comparison between C1-C2 transarticular and C2 pedicle screws. Spine J. 2013;13:775–785.
- Matsubara T, Mizutani J, Fukuoka M, et al. Safe atlantoaxial fixation using a laminar screw (intralaminar screw) in a patient with unilateral occlusion of vertebral artery: case report. Spine (Phila Pa 1976). 2007; 32(1): E30–E33.
- Ma XY, Yin QS, Wu ZH, et al. C1 pedicle screws versus C1 lateral mass screws: comparisons of pullout strengths and biomechanical stabilities. Spine (Phila Pa 1976). 2009; 34(4): 371–377.
- Zarro CM, Ludwig SC, Hsieh AH, et al. Biomechanical comparison of the pullout strengths of C1 lateral mass screws and C1 posterior arch screws. Spine J. 2013; 13(12): 1892–1896.
- Jin GX and Huan W. Unilateral C-1 posterior arch screws and C-2 laminar screws combined with a 1-side C1-2 pedicle screw system as salvage fixation for atlantoaxial instability. J Neurosurg Spine. 2015; 24: 315–320.