Case Report

A Rare Case of Tuberous Sclerosis with Giant Cell Astrocytoma

Sidra Masood¹, Mudassar Sharif Bhatti²

¹ Postgraduate Trainee, Benazir Bhutto Hospital, Rawalpindi.

DOI: https://doi.org/10.37939/jrmc.v26i1.1019

Audassar Sharif Bhatti² ² Associate Professor, Department of Paediatrics, Benazir Bhutto Hospital, Rawalpindi,

Kawaipinai.	benazii bhatto i tospitai, itawaipinai.	
Author's Contribution	Corresponding Author	Article Processing
¹ Conception of study	Dr. Sidra Masood,	Received: 01/10/2019
¹ Experimentation/Study conduction	Postgraduate Trainee,	Accepted: 18/01/2022
^{1,2,3} Analysis/Interpretation/Discussion	Benazir Bhutto Hospital,	
^{1,2} Manuscript Writing	Rawalpindi	
^{1,2,3,4} Critical Review	Email: masood.sidra@gmail.com	
^{1,3,4} Facilitation and Material analysis	-	
<i>Cite this Article:</i> Masood, S., Bhatti, M. Case of Tuberous Sclerosis with G	5	Access Online:
Astrocytoma. Journal of Rawalpindi Medica	0	
31 Mar. 2022; 26(1): 155-158.		727 2972

Abstract

Tuberous sclerosis complex (TSC) is a neurocutaneous disease inherited in an autosomal dominant pattern with

variable penetration. This case report is of a 12-year-old boy who presented with complaints of headache,

vomiting, and fits. His neurocutaneous stigmata combined with radiological imaging led us to the diagnosis of

TSC with sub-ependymal giant cell astrocytoma (SEGA). His family screening revealed interesting details of how

the disease is running in his family. He is now scheduled for surgery at our neurosurgery department for the

removal of SEGA.

This case is significant because it is a typical depiction of the classic pattern of autosomal dominant inheritance of

TSC with evident variable penetration within members of the same family.

Introduction

Tuberous Sclerosis Complex (TSC) is a relatively rare but important neurocutaneous syndrome. It is a multisystem heterogeneous disease that is characterized by the formation of multiple benign tumors called hamartomas in various organs of the body. In the brain, these occur in the form of cortical and subcortical tubers, subependymal nodules, and subependymal giant cell astrocytomas (SEGAs). Other organs involved in different degrees include kidneys, skin, heart, eyes, and lungs. Disease manifestations can occur at any age, with no set clinical presentation.¹ High index of suspicion often leads to the diagnosis.

Case Report

A 12-year-old boy was brought by his parents with complaints of headache, vomiting for one and a half months; and two episodes of generalized tonic fits. He was otherwise a developmentally normal child, a product of non-consanguineous marriage with unremarkable history. He had one elder brother who was a known epileptic on anticonvulsant medications with poorly controlled fits. He had one accompanying EEG which showed intermittent delta waves in bilateral parieto-occipital regions. On examination, he was vitally stable with BP within normal centiles. He had nodulopapular rash on his face (facial angiofibromas) and three hypomelanotic spots on his body. The rest of his general physical, systemic, and CNS examination was unremarkable. His fundoscopic examination revealed bilateral papilledema.

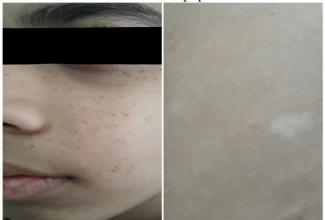

Figure 1: (A) Facial angiofibromas. (B) Hypomelanotic macules of the index case He was admitted with initial suspicion of a space-

he was admitted with initial suspicion of a spaceoccupying lesion. CT scan, followed by MRI showed Subependymal giant cell astrocytoma, subependymal calcifications, and cortical tubers with the tumour being just adjacent to Foramen of Monro and causing hydrocephalus; obstructive thus radiologically confirming Tuberous Sclerosis with giant cell echocardiography, astrocytoma. His retinal examination for hamartomas, renal ultrasonography, and chest X-ray, all performed for associated features of TSC were normal. Thus 5 the major diagnostic criteria of TSC were fulfilled in the patient. (Figure 2, Figure 3)

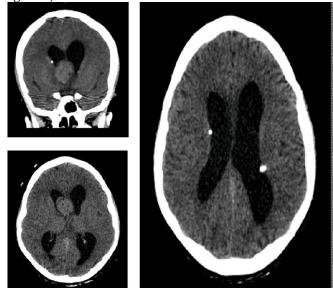

Figure 2 (A) CT Scan image showing giant cell astrocytoma and a single subependymal calcification.

(B) An axial view of Giant cell astrocytoma.

(C) Two subependymal calcifications in an axial view.

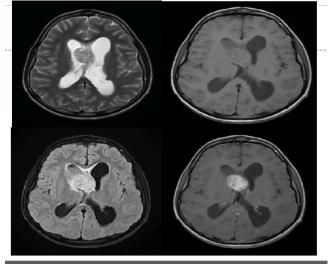

Figure 4: MRI of the index case with a clear view of giant cell astrocytoma near the right Foramen of Monro. It appears hyperintense on T1WI

heterogeneously hyperintense on T2WI, and hyperintense on FLAIR sequence; with heterogenous post-contrast enhancement

His family was then screened and on examination, his elder brother, who was already an epileptic, also had facial angiofibromas and multiple hypomelanotic macules, fulfilling two of the major criteria for TSC. Radiological features of TSC were absent. The patient's mother also had facial angiofibromas but no other clinical features of TSC.

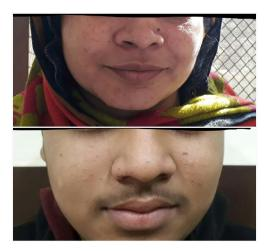

Figure 5: (A) Facial angiofibromas in index case's mother.

(B) Facial angiofibromas in index cases brother.

He was medically managed with oral sodium valproate, and since his SEGA was symptomatic and warranted surgical intervention, neurosurgical consultation was sought. The child was then shifted to the neurosurgical department for surgery.

Discussion

The name Tuberous Sclerosis is derived from the Latin word tuber (root-shaped growths) and the Greek word skleros (hard), referring to thick, firm 'tubers' found in the brains of patients with TSC. It was first described by Desire-Magloire Bourneville in 1880.² Scarce literature estimating the incidence of TSC has been published in the last decade, but older studies estimate the birth incidence to be 1 in 6000 newborns.³ TSC is an autosomal dominant disorder with variable penetrance. It is caused by heterozygous mutations in either *TSC1* or *TSC2*. TSC1 and TSC2 genes encode *hamartin* and *tuberin* proteins respectively. These two proteins bind and work together in a cell. Thus the loss

of either results in the non-functioning of the other. Both TSC1 and 2 are tumour suppressor genes, and their loss of function is what results in the formation of the TSC characteristic benign tumours which are named hamartomas. There are more than 1,500 known pathogenic variants for *TSC1* and *TSC2*, leading to loss of function effects on TSC1 and TSC2. ⁽⁴⁾ Mutations in either *TSC1* or *TSC2* result in hyperactivation of the mTOR gene, which in turn results in accelerated nucleotide and protein synthesis resulting in increased cell growth but with decreased autophagy.⁵

Clinical manifestations vary widely among individuals suffering from TSC; as well as amongst members of the same family inheriting the same gene mutation. Moreover, spectra of disease manifestations change and evolve during the lifetime of the patient.¹ Therefore, TSC is diagnosed based on a set diagnostic criterion, which encompasses some major and some minor components. The diagnostic criterion considers both clinical and radiological findings. The presence of two or more major or one major and two or more minor criteria confirm the diagnosis.⁶ (Table 1 and Table 2)

Table 1:

Major Criteria	
Cortical Tubers	
Subependymal nodules	
Subependymal giant cell astrocytoma	
Facial angiofibroma or forehead plaque	
Ungal or periungal fibromas	
Hypomelanotic macules (>3)	
Shagreen patch	
Multiple renal hamartomas	
Cardiac rhabdomyoma	
Renal angiomyolipoma	
Pulmonary lymphangioleiomyomatosis	

Table 2:

Minor Criteria	
Cerebral white matter migration lines	
Multiple dental pits	
Gingival fibromas	
Bone cysts	
Retinal achromatic patch	
Confetti skin lesions	
Non-renal hamartomas	
Multiple renal cysts	
Hamartomatous rectal polyps	

The hallmark of TSC is central nervous system involvement. The most common neurological

manifestations consist of epilepsy, cognitive impairment, and psychiatric or autism spectrum disorders. Next commonly involved systems include the dermatological and renal systems.⁷ Infants may present with infantile spasms with a hyps-arrhythmic EEG pattern; often followed by virtually any other seizure type, leading to refractory epilepsy in up to 75% of cases.⁸

Once diagnosed, the patient should be screened for all the associated features. The family of the index case should also be screened. Patients should be kept on long-term follow-up and a multidisciplinary approach should be used. Follow-up screening included brain MRI and renal imaging every 1-3 years. Complications should be dealt with as encountered.

Rapamycin has a proven role in facial angiofibromas and hypomelanotic macules.^{9,10} Everolimus is an FDAapproved drug with proven efficacy for both asymptomatic sub-ependymal giant cell astrocytomas (SEGAs), as well as renal angiomyolipomas.¹¹ Everolimus is also gaining popularity for the treatment of multi-drug-refractory epilepsy.¹² Symptomatic SEGAs require neurosurgical intervention.

Renal lesions are the main cause of death among patients with TSC and warrant vigilant surveillance. Other causes include sudden death due to epilepsy and pulmonary lesions.¹³

Prenatal screening should be offered to all expectant mothers suffering from or having a family history of TSC. Fetal echocardiography for cardiac rhabdomyomas, and targeted genomic sequencing are the possible options.¹⁴

Conclusion

- A pediatrician should have a keen eye for any unusual skin spots or lesions to not let any neurocutaneous stigmata unnoticed.
- On diagnosing a patient with TSC, the index case's family must be screened keeping in mind varying clinical presentations of the disease.
- Each diagnosed case must be followed up yearly for disease progression and for performing screening MRI.

References

1. Frost M, Hulbert J. Clinical management of tuberous sclerosis complex over the lifetime of a patient. Pediatric health, medicine and therapeutics. 2015;6:139.

2. Jansen FE, Van Nieuwenhuizen O, Van Huffelen AC. Tuberous sclerosis complex and its founders. Journal of Neurology, Neurosurgery & Psychiatry. 2004 May 1;75(5):770-.

3. Hallett L, Foster T, Liu Z, Blieden M, Valentim J. Burden of disease and unmet needs in tuberous sclerosis complex with neurological manifestations: systematic review. Current medical research and opinion. 2011 Aug 1;27(8):1571-83.

4. Caban C, Khan N, Hasbani DM, Crino PB. Genetics of tuberous sclerosis complex: implications for clinical practice. The application of clinical genetics. 2017;10:1.

5. Lam HC, Nijmeh J, Henske EP. New developments in the genetics and pathogenesis of tumours in tuberous sclerosis complex. The Journal of pathology. 2017 Jan;241(2):219-25.

6. Northrup H, Krueger DA, Roberds S, Smith K, Sampson J, Korf B, Kwiatkowski DJ, Mowat D, Nellist M, Povey S, de Vries P. Tuberous sclerosis complex diagnostic criteria update: recommendations of the 2012 International Tuberous Sclerosis Complex Consensus Conference. Pediatric neurology. 2013 Oct 1;49(4):243-54.

7. Kingswood C, Bolton P, Crawford P, Harland C, Johnson SR, Sampson JR, Shepherd C, Spink J, Demuth D, Lucchese L, Nasuti P. The clinical profile of tuberous sclerosis complex (TSC) in the United Kingdom: a retrospective cohort study in the Clinical Practice Research Datalink (CPRD). european journal of paediatric neurology. 2016 Mar 1;20(2):296-308.

8. Curatolo P, Moavero R, de Vries PJ. Neurological and neuropsychiatric aspects of tuberous sclerosis complex. The Lancet Neurology. 2015 Jul 1;14(7):733-45.

9. Koenig MK, Bell CS, Hebert AA, Roberson J, Samuels JA, Slopis JM, Tate P, Northrup H. Efficacy and safety of topical rapamycin in patients with facial angiofibromas secondary to tuberous sclerosis complex: the TREATMENT randomized clinical trial. JAMA dermatology. 2018 May 23.

10. Arbiser JL. Efficacy of Rapamycin in Tuberous Sclerosis– Associated Hypopigmented Macules: Back to the Future. JAMA dermatology. 2015 Jul 1;151(7):703-4.

11. Franz DN, Belousova E, Sparagana S, Bebin EM, Frost MD, Kuperman R, Witt O, Kohrman MH, Flamini JR, Wu JY, Curatolo P. Long-term use of everolimus in patients with tuberous sclerosis complex: final results from the EXIST-1 study. PLoS One. 2016 Jun 28;11(6):e0158476.

12. Krueger DA, Wilfong AA, Mays M, Talley CM, Tudor C, Capal J, Holland-Bouley K, Franz DN. Long-term treatment of epilepsy with everolimus in tuberous sclerosis. Neurology. 2016 Dec 6;87(23):2408-15.

13. Amin S, Lux A, Calder N, Laugharne M, Osborne J, O'callaghan F. Causes of mortality in individuals with tuberous sclerosis complex. Developmental Medicine & Child Neurology. 2017 Jun;59(6):612-7.

14. Gu X, Han L, Chen J, Wang J, Hao X, Zhang Y, Zhang J, Ge S, He Y. Antenatal screening and diagnosis of tuberous sclerosis complex by fetal echocardiography and targeted genomic sequencing. Medicine. 2018 Apr;97(15).