# Immunohistochemistry on cell blocks a method for pre-operative diagnosis of papillary thyroid carcinoma by FNAC

Hussain A. Aljebori \* MBChB, MSc Pth, CABPath, PhD

### Abstract:

2018; Vol.60, No .2

Background: Papillary thyroid carcinoma (PTC) is the commonest thyroid cancer. Cases in category-5a of Bethesda system (suspicious for papillary carcinoma) are treated by surgical lobectomy followed by total thyroidectomy if histopathology confirms papillary carcinoma. In order to reduce surgical procedures to one this was conducted.

J Fac Med Baghdad Objectives: evaluation of role of immunohistochemistry in pre-operative diagnosis of papillary thyroid carcinoma on cell blocks. Received Aug. 2018

Materials and Method: Cell blocks were taken from cases labelled category-5a for histopathology and Accepted Sep. 2018 immunohistochemistry using three markers (CK-19, Thyro-peroxidase, and BRAF<sup>v600E</sup> mutation).

Results: were highly sensitive, and specific. The use of more than markers increases sensitivity of the procedure.

Conclusion: immunohistochemical stains on cell blocks is a reliable method for pre-operative diagnosis of papillary thyroid carcinoma.

Keywords: Papillary thyroid carcinoma, FNAC, Cell blocks, IHC.

## Introduction:

Papillary thyroid carcinoma (PTC) is the commonest malignant thyroid tumor constituting 83% of thyroid cancer [1]. Clinical and sonographic suspicious thyroid nodules are managed by fine needle aspiration cytopathology (FNAC) [2, 3]. In order to unify terminology and increases communication between pathologists and clinicians Bethesda system for reporting thyroid cytopathology was introduced [4, 5]. It includes six categories, with approximate percentage of occurrence, risk of malignancy of each category and suggested management, table-1. Category-4a includes cases suspicious of papillary thyroid carcinoma. These cases are treated by lobectomy and followed by total thyroidectomy if histopathology confirm papillary thyroid carcinoma. Two stages operation will have a burden on health and financial state of patients. In order to overcome this problem, the current study was designed for preoperative confirmation or exclusion of papillary thyroid carcinoma using three immunohistochemical markers (Cytokeratin-19, Thyro-peroxidase and BRAF V600E). They are applied on cell blocks taken from FNAC in order to reduce the number of two stages surgery. Cytokeratin-19 (CK19) is present in most cells of papillary thyroid carcinoma. It has a low molecular weight and present in basal cell and epithelium [6, 7]. Thyro-peroxidase (TPO) is an enzyme essential in thyroid function and iodine metabolism. It is present in normal and benign thyroid tissues but negative in papillary thyroid carcinoma [6, 8]. The common genetic mutation in papillary thyroid carcinoma is (BRAF) gene

\*Dept. of Pathology/ College of Medicine/University of Al-Mustansiriyah. E-mail: abbadyhussain@gmail.com.

mutation which results in substation of valine to glutamic acid in codon 600 (BRAF<sup>V600E</sup>). This mutation is not seen in benign or other malignant thyroid lesions [9, 10].

Table-1: Diagnostic categories of Bethesda system for reporting thyroid cytopathology.

Diagnostic category	Risk of malignancy	Management
1. Non- diagnostic or unsatisfactory	5–10%	Repeat FNA with ultrasound guidance.
2. Benign	0-3%	Clinical and sonographic follow-up
3. Atypia of undetermined significance or follicular lesion of undetermined significance.	6 – 18%	Repeat FNA, molecular testing, or lobectomy
4. Follicular neoplasm or suspicious for a follicular neoplasm.	10-40%	Molecular testing, or lobectomy
5. Suspicion for malignancy.	45 - 60%	Near-total thyroidectomy or lobectomy
6. Malignant.	94 - 96%	Near-total thyroidectomy or lobectomy

#### Materials and methods:

Ninety-two patients with clinical, sonographic suspicious thyroid nodule(s) underwent FNAC smears and cell blocks were taken. All ninety-two cases were categorized as suspicious for papillary thyroid carcinoma (category-5a). Patients attending teaching hospital/department of Al-Yarmouk surgery in the period from March 2015 to January 2018. They were 64 females and 28 males and their ages range from 14 to 68 years. Patients after

cytopathologic diagnosis were treated by surgery in form of lobectomy or thyroidectomy.

# Methods

Fine needle aspiration (FNAC) was performed under ultrasound, smears taken for cytopathology and remaining materials for cell blocks. Immunohistochemistry for CK-19, TPO, and  $BRAF^{V600E}$  were performed. After diagnosis by FNAC as category-5a the mass was removed by lobectomy or thyroidectomy followed by histopathology. Results of histopathology were taken as gold standard method for diagnosis. The work was achieved in department of pathology/Al-Mustansiriyah college of medicine. Study was approved by College Ethical Committee and signed consents were taken from all participants.

# Statistical analysis:

Microsoft 2010 and IBM 24 version soft wares employed in the statistical analysis. Results of numerical data as standard error and mean. The *t-test* was used for comparison between two groups when data were normally distributed. Data that were not normally distributed were assessed by Mann-Whitney U test. Data with *p-value* <0.05 were considered statistically significant.

# **Results:**

**Clinical findings:** Total number of patients was 92, 60 were females and 32 were males. Thirty-five of females and 23 of males have papillary thyroid carcinoma by histopathology. Twenty-five of females and 9 of males have benign thyroid lesions, figure-1.

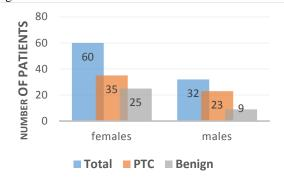

Figure-1: Clinical and histopathologic findings.

Immunohistochemical findings on cell blocks: Cytokeratin-19 (CK-19) was positive in 50 cases of papillary thyroid carcinoma (86.21%) and negative in 8 (13.79%). CK-19 is negative in all benign thyroid lesions. Thyro-peroxidase (TPO) was negative 46 cases of PTC (79.31%) and positive in 12 (20.69%). PTO was positive in all benign cases. BRAF<sup>v600E</sup> mutation was positive in 52 (89.66%), negative in 6 (10.34%) cases of PTC, and negative in all benign thyroid conditions. Employing all three markers together 56 (96.55%) were positive and 2 (3.45%) were negative figure-2.

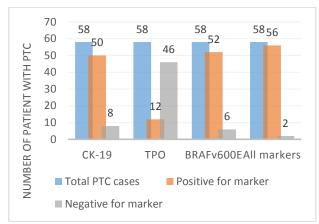

Figure-2: Immunohistochemical findings in cases of papillary thyroid carcinoma.

# Discussion

The histopathology results of resected specimens were considered as a gold standard method for diagnosis, i.e. cases with papillary carcinoma are considered as papillary carcinoma and benign cases are benign despite the results of IHC. Histopathology on resected specimens from cases of category-5a (suspicious for papillary carcinoma) showed papillary thyroid carcinoma and benign conditions in 63.04% and 36.96% respectively. This coincides with risk of carcinoma in category-5a of Bethesda system, and with other international studies [3, 4, 5]. Present work showed the studied markers were perfectly stained in cell blocks taken from FNAC of thyroid. On IHC, CK-19 was positive in 50/58 (86.21%), negative in 8/58(13.79%) cases of papillary thyroid carcinoma (PTC). CK-19 was negative in all benign thyroid cases (no false positive results seen). The sensitivity and specificity of CK-19 in diagnosis of PTC were 86.21% and 100% respectively. These findings are in agreement with studies by Hemanathan Guhanandam et al and Haiyan Liu et al [6,7]. Thyro-peroxidase (TPO) is present in normal and benign thyroid tissues but negative in most cases of papillary thyroid carcinoma [7, 8]. In current study it was negative in 46/58 (79.31%), positive in 12/58 (20.69%) of PTC cases diagnosed by histopathology. The TPO was positive in all benign cases (no false positive results). The sensitivity and specificity of TPO were 79.31%, and 100% respectively. The IHC findings of TPO were also in agreement with other international studies by Liu Z et al [12], and Lihua Huang [13]. BRAF<sup>v600E</sup> mutation by IHC was positive in 52 (89.66%), negative in 6 (10.34%) of cases of thyroid papillary carcinoma, and it is also negative in all benign thyroid conditions. The sensitivity and specificity of BRAF<sup>v600E</sup> in papillary thyroid carcinoma approaching 89.66%, and 100% respectively. There is no positive mutation of BRAF<sup>v600E</sup> in all benign conditions (there is no false positive results). Results of BRAF<sup>v600E</sup> mutation in the current study is consisting with other internal studies by Najla Fakhruddin et al [14], and Efisio Puxeddu et al [15]. The sensitivity and specificity of the three markers together by IHC (CK-19, TPO, and  $BRAF^{v600E}$ ) were 96.55%, and 100% respectively.

# Conclusion:

Any thyroid lesion positive for CK-19, BRAF<sup>v600E</sup>, and/or negative for TPO is considered as a thyroid papillary carcinoma and the use of more than one marker increases the sensitivity of the procedure.

### **References:**

- 1.Jemal A, Siegel R, Xu J and Ward E. Cancer statistics, 2010. CA Cancer J Clin 2010; 60: 277- 300.
- 2.Syed Obaid, and Anand Auti. The reliability of fine needle aspiration cytology in the diagnosis of thyroid swelling. Int Surg J. Dec 2017;4(12):3827-3832.
- 3.Layfield LJ, Cibas ES, Gharib H, Mandel SJ. Thyroid aspiration cytology: Current status. CA Cancer J Clin. 2009;59:99–110. [PubMed].
- 4. Cibas ES, and Ali SZ. The Bethesda System for Reporting Thyroid Cytopathology. Am J Clin Pathol. 2009 Nov; 132(5):658-65.
- 5. Cibas ES, and Ali SZ. The 2017 Bethesda System for Reporting Thyroid Cytopathology. Thyroid. 2017 Nov;27(11):1341-1346. doi: 10.1089/thy.2017.0500.
- 6. Hemanathan Guhanandam, Revathishree Rajamani, Naseen Noorunnisa, and Manimaran Durairaj. Expression of Cytokeratin-19 and Thyroperoxidase in Relation to Morphological Features in Non-Neoplastic and Neoplastic Lesions of Thyroid. J Clin Diagn Res. 2016 Jun; 10(6).
- 7. Haiyan Liu, and Fan Lin. Application of Immunohistochemistry in Thyroid Pathology Arch Pathol Lab Med—Vol 139, January 2015.
- 8.Yurena Caballero, Eudaldo M. López-Tomassetti,, Julián Favre, José R. Santana, Juan J. Cabrera, and Juan R. Hernández. The value of thyroperoxidase as a prognostic factor for differentiated thyroid cancer -- a long-term followup study.Thyroid Res. 2015; 8: 12.

- 9. Agnieszka Czarniecka, Małgorzata Oczko-Wojciechowska, and Marcin Barczyńsk. BRAF V600E mutation in prognostication of papillary thyroid cancer (PTC) recurrence. Gland Surg. 2016 Oct; 5(5): 495–505.
- 10.Lee S-T, Kim SW, Ki C-S, et al. Clinical implication of highly sensitive detection of the BRAF V600E mutation in fine-needle aspirations of thyroid nodules: a comparative analysis of 3 molecular assays in 4585 consecutive cases in a BRAF V600E mutation prevalent area. J Clin Endocrinol Metab. 2012;97:2299-2306.
- 11.ADELA NECHIFOR-BOILĂ, RAMONA CĂTANĂ, ANDRADA LOGHIN, TATIANA GEORGIANA RADU, and ANGELA BORDA. Diagnostic value of HBME-1, CD56, Galectin-3 and Cytokeratin-19 in papillary thyroid carcinomas and thyroid tumors of uncertain malignant potential. Rom J Morphol Embryol 2014; 55(1):49–56.
- 12. Liu Z, Yu P, Xiong Y, Zeng W, Li X, Maiaiti Y, Wang S, et al. Significance of CK19, TPO, and HBME-1 expression for diagnosis of papillary thyroid carcinoma. Int J Clin Exp Med. 2015 Mar 15;8(3):4369-74.
  - 13.Lihua Huang, Xuming Wang, Xuan Huang, Huawei Gui, Yan Li, and Qiongxia Chen et al. Diagnostic significance of CK19, galectin-3, CD56, TPO and Ki67 expression and BRAF mutation in papillary thyroid carcinoma. Oncology letters; April 2018, Volume 15 Issue 4:1792-1074.
  - 14.Najla Fakhruddin, Mark Jabbour, Michael Novy, Hani Tamim, Hisham Bahmad, Fadi Farhat. BRAF and NRAS Mutations in Papillary Thyroid Carcinoma and Concordance in BRAF Mutations Between Primary and Corresponding Lymph Node Metastases. Sci Rep. 2017; 7: 4666.
  - 15.Efisio Puxeddu, and Sebastiano Filetti. BRAF mutation assessment in papillary thyroid cancer: are we ready to use it in clinical practice? Endocrine, April 2014, Volume 45, Issue 3, pp 341–343.