A comparison of the prevalence of anti-Liver/Kidney Microsome antibody type-1(LKM-1) in individuals with chronic hepatitis C and those with autoimmune hepatitis

Eman Sh. AL- Obeidy* M.Sc Nahida R. Abbs** MSc. Aida R. AL-Derzi *** M.Sc., F.I.C.M. path.

Summary:

J Fac Med Baghdad 2007; Vol. 49, No.2 Received Sep. 2006 Accepted March 2007 **Background:** Autoantibodies are frequently found in patients with chronic hepatitis C, which suggests that HCV elicit an immune response in the host.). The relationship of type-2 AIH to chronic hepatitis C (HCV) is an interesting and as yet unresolved problem. Importantly, antibodies to liver/kidney microsome type-1 (LKM1), the serologic marker of type 2-AIH, have been recognized in serum of some patients with chronic hepatitis C.

Methods: Anti-liver kidney microsome type 1 (LKM-1) autoantibodies were studied by indirect immuno florescence assay (IIF) and confirmed by immunoblot in the serum of 73 Iraqi patients with autoimmune hepatitis (AIH) in comparison with 50 patients control (HCV infection) and 50 healthy individuals.

Results: anti-LKM 1 with high titers ($\geq 1/160$) present in serum of all patients with AIH-2, whereas they present in titer ($\leq 1/80$) in serum of 19 patients with chronic HCV, while all healthy control group are negative.

Conclusion: AIH is easily distinguished from chronic viral hepatitis since patients with AIH are more commonly women than those with chronic viral hepatitis, and they have higher serum levels of aspartate aminotransferase, bilirubin, gamma-globulin, IgG, alkaline phosphates, and higher frequency of multilobular necrosis on histologic examination than counters with chronic viral hepatitis.

Introduction:-

Autoimmune hepatitis (AIH) is a selfperpetuating hepatocellular inflammation of mysterious aetiology, characterized by the presence of interface hepatitis on histologic examination, hypergammglobulinaemia, and circulating autoantibodies, which in most cases, respond to immunosuppressive treatment (1,2).

Three types of AIH have been proposed based on distinctive immunoserologic markers (2).

The autoantibodies that characterize autoimmune hepatitis may occur in conjunction with antibodies to hepatitis A, B, and C viruses (2,3). The concurrence of these markers not only confounds the diagnosis but has rekindled speculation that AIH is caused by a virus (4,5,6,7). The relationship of type-2 AIH to chronic hepatitis C (HCV) is an interesting and as yet unresolved problem. Importantly, antibodies to liver/kidney microsome type-1 (LKM1), the serologic marker of type 2-AIH, have been recognized in serum of some patients with chronic hepatitis C (8).

This has important therapeutic implications because inappropriate treatment of autoimmune chronic hepatitis with interferon-a may exacerbate liver disease (9). Conversely, corticosteroid therapy for chronic hepatitis C may enhance HCV replication (10,11), which could worsen underlying liver disease.

Aim of the study:

To define the prevalence and clinical significance of anti-LKM 1 Abs in Iraqi patients with chronic hepatitis C in comparison to those with autoimmune hepatitis type-2 (AIH-2).

Subject and Methods: -

Patients: fifty patients (37 male, 13 female), their age ranged between 19-75 years with chronic hepatitis C (HCV), and seventy-three patients, their age ranged between 8-62 years with AIH attending The Teaching Hospital for Gastroenterology and liver disease in a period between November 2003 and July 2004 were enrolled in this study, compared with 50 healthy individuals (age and sex matched).

Laboratory investigation: -

Anti-smooth muscle antibody (SMA), antimitochondrial antibody (AMA), and anti-liver/kidney microsome antibody type -1 (anti-LKM 1) Abs were detected on serial dilutions of sera by indirect immunoflurescent technique (IIF) on rat liver-kidney- stomach (triple substrate) cryostat section; for anti-nuclear antibody (ANA), slides of mouse liver were used. Significant titer for ANA, SMA, AMA and anti-LKM 1 Abs were ≥ 1:20, ≥1: 40, ≥1: 40 and ≥1: 80 respectively. Positive results were recognized by presence of specific pattern of flurescence. Euro line methods for presence of solube liver antigen/liver pancreas antibody (SLA/LP) and anti-LKM 1 Abs (as confirmatory test) were done and positive results were recognized

^{*} Immunology, Medical city..

^{**}Immunology,Institute of medical technology/Al-Mansor ***Immunology / MD, Medical College/ University of Baghdad.

by presence of visible line. Positive and negative controls were included at all stages according to the manufacturers' instructions and to confirm the validity of the test.

Euro immune has supplied the above kits company, Germany.

Serum antibodies to HCV were measured by third generation ELISA-based screening test that uses antigen coated beads with an antibody coupled with an enzyme to produce florescent end product that is proportional to the amount of bound antibody. Patients with positive results were retested using a more specific test, a RIBA-based test that allows for the detection of antibodies against specific HCV antigens. Further tested for the presence of HCV RNA by PCR-based test. Quantitation of serum Igs of the study groups were carried by single radial immuodiffusion (SRID) test and the concentration were expressed as mg/dl. Biochemical test (AST, ALT, TSB and Alk. Phosphates) were performed using commercially available kits (Randox-UK).

Fourteen HCV and thirteen AIH patients underwent liver biopsy.

Results:-

All patients sera (n=50) tested positive for antibodies to hepatitis C virus (HCV) by ELISA, RIBA, and PCR. Autoimmune hepatitis patients (n=73) and healthy control group (n=50) were negative for HCV antibodies by ELISA.

It was shown that, 49(67%) of patients had type 1(ANA and/or SMA were positive) whereas, 16 (22%) had type 2 (anti-LKM 1 Abs were Positive), and 8 (11%) had type 3-AIH Anti-SLA/LP Abs were positive), figure-1.

In this work, there was significant difference in the mean age of patients with AIH compared to those with chronic HCV infection as well as healthy control group, since 76% were young 8-39 years, while 19.2% with intermediate age and the rest 4.1% fall in old age compared to those with HCV infection, since, 17.9% were young 19-39 years while 82.1% fall in old age 50-75 years. There were 8 males and 11 females with HCV infection were develop anti-LKM 1 in comparison to 12 females and 4 males with AIH (table-1).

Interestingly, this study showed that anti-LKM 1 with high titers ($\geq 1/160$) present in serum of all patients with AIH-2, whereas they present in titer ($\leq 1/80$) in serum of 19 patients with chronic HCV, while all healthy control group are negative.

The Igs concentrations were measured in mg/dl. our result pointed out to a significant changes in the level of IgG between AIH and HCV patients and in comparison with healthy subjects . Since a higher value of mean serum IgG level (2447.36 ± 248.95) with significant differences found in AIH-2 patients (P<0.001) compared to (1535 ± 636) and (1169.56 ± 248.32) for HCV

patients and healthy subjects respectively. On the other hand, the serum IgA level in type 2-AIH patients (62.14 ± 22.18) was significantly lower than those in chronic HCV patients and in healthy control (283.8 ± 38.3) and (191.94 ± 68.83) respectively (P<0.001)(table-2).

Furthermore, IgM level in studied groups were higher than those in healthy control though statistically not significant, while there was no difference in their level between AIH and HCV patients (P>0.05).

On the other hand, higher serum gamma globulin was observed among patients with AIH-2 patients in comparison to those with HCV infection, figure-2.

In the present study, several important biochemical parameters that are of value in diagnosis of liver diseases were evaluated in comparison to healthy control.

Table-2 revealed a significant elevation of serum AST, ALT and TSB in studied groups in comparison to healthy control (P<0.001), alkaline phosphates were usually 1 to 2 fold elevation, though was not statistically significant.

In addition our study shows a significant increase of mean serum AST, ALT, and TSB level in AIH-2 patients as compared to HCV patients.

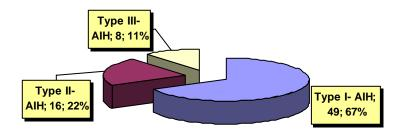

Figure 1: The frequency distribution of AIH types.

Table- 1 Age and gender distribution of the studied groups

	БСС	uicu groups			
Groups		Healthy controls (N=50)	AIH-2 patients (N=16)	HCV patients (N=18)	
Parameters		No (%) NO (%)		NO (%)	
	(years) Range	31±17.7 9-67	27.2 ± 9.44 8-62	43.3 ± 16.1 19-75	
Gender	Male	35 (70)	4 (25)	11 (57.8)	
	Female	15 (30)	12 (75)	8 (42.2)	
	Total	50	16	19	

Figure-2: The level of γ -globulin (g/dl) of the studied groups.

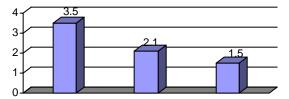

IH patients HCV patients Healthy group

Table 2: The biochemical parameters findings between AIH compared to HCV and healthy control group.

control group.									
Biochemical arameters	AIH-2 (n=16)	HCV (n=19)	Healthy control (n=50)	P value					
AST	79.63 <u>+</u> 32.9	47.35 <u>+</u> 21.8	14.0 <u>+</u> 2.5	<0.00					
	45-142	30-80	12-20	1					
ALT	79.7 <u>+</u> 31.62	39.1 <u>+</u> 14.6	13.5 <u>+</u> 3.5	<0.00					
	24-160	12-55	10-19	1					
Alkaline	137±25.1	142±29.3	71.1 <u>+</u> 5.8	>0.05					
phosphates	80-195	75-210	62-82						
TSB	9.5±4.6	3.96 <u>+</u> 1.67	0.4 <u>+</u> 0.3	<0.00					
	0.7-18.0	1.5-7.7	0.1-0.9	1					

As it is shown in table-3, additional autoimmune disorders often occur in patients with AIH-2 compared to those present in patients with chronic HCV infection. IDDM, autoimmune thyroditis, vitiligo, alopecia, and nail dystrophy were the most common associated disease that detected in patients with type 2-AIH, whereas other diseases were less frequent.

Some patients with AIH-2 had more than one extrahepatic disorder.

Table-3: The distribution of concurrent immune diseases in the studied groups.

diseases in the studied groups.									
Immune diseases	Chronic HCV (n=18)		AIH Type II (n=16)		Healthy Group (n=50)				
	No	%	No	%	No	%			
Glumerulonephritis	1	5.5	-	-	-	-			
Gravis	1	5.5	-	-	-	-			
AI thyroiditis	1 -	-	4	25.0	-	-			
Vitiligo	-	-	3	18.75	-	-			
Psoriasis	-	-	1	6.25	-	-			
IDDM*	1	5.5	4	25.0	-	-			
Alopecia	-	-	2	12.5	-	-			
Nail dystrophy	-	-	2	12.5	-	-			

*P<0.01 (Significant).

Regarding the histological characteristics in patients with chronic HCV compared to AIH-2 patients the present study revealed that, (18%) with portal lymphoid aggregate (44%) with bile duct damage and (38%) with steatosis, in contrast, no sever chronic hepatitis was recorded for any HCV

patients, whereas svever lobular inflammation, moderate to sever piecemeal necrosis, plasma cell infiltration of the portal tract and broad areas of parenchymal collapse are typical of AIH.

Discussion:-

The observation in this study that the mean age was lower among patients with AIH since it was shown to be (27.2 ± 9.44) , while it was (43.3 ± 16.1) among patients with HCV infection. These finding was almost comparable to other abroad studies (12, 13).

Regarding the sex differences, unlike AIH, there were no significant differences in the prevalence of positive LKM-1 Abs among men and women with chronic HCV. In keeping with the experience of most centers, a high percentage of our patients with chronic HCV were men.

The detection of serum autoantibodies is presumptive evidence for AIH and other autoimmune disorders. Therefore, when compared with autoantibody profile of HCV patients, AIH – associated anti-LKM 1 Abs, exhibited a higher prevalence (100% vs. 36%) . Its well known that, autoantibodies are common in chronic hepatitis C, but their subspecificities are distinct from those occurring in AIH.

Although only a few patients with **HCV** develop **AIH**, these patients appear to have a genetic predisposition that makes them more likely to develop AIH, compared to **HCV**-infected individuals without that predisposition. In such cases, the liver cells are damaged not only by the virus but also by the body's own immune system (14).

However; LKM-1 antibodies in viral infection recognize more conformational and diverse epitope than those in genuine AIH (15). This distinction is relevant because it form the basis for mutually exclusive therapeutic strategies of immunosuppression in AIH, and interferon in chronic virus hepatitis (16,17).

The prevalence showed in the present study for autoantibodies are substantially in line with previous reports (16, 17), which used the same IFA screening dilution employed here. However, the current study indicated the presence of negative association of healthy control with the above autoantibodies.

The exact significances of the appearance of auto antibodies such as anti-LKM 1 Abs during the course of viral hepatitis is not known at present, however, most reports agree that autoantibody positivity dose not influence either clinical or biochemical profile of chronic hepatitis C (12).

Immunoglobulin G was significantly higher in AIH patients, possible explanation of the above data was since AIH, characterized by the presence of many kinds of autoantibodies majority of them are of class IgG which was proved by the electrophoresis

picture. On the other hand, IgA concentration is proportionally associated with it consumption due to alternative pathway complement activation.

Hypergammaglobulinemia is well accepted to be distinct feature of AIH, thus our result is in agreement with many investigators who collectively cited that serum level of γ -globulin rises in patients with AIH in comparison to HCV infection and healthy controls (13, 16). The explanation for this finding that the increased synthesis of Abs in AIH due to increased number of plasma cell in marrow, and even in liver itself.

With the availability of highly sensitive assay techniques, some biochemical tests become standard laboratory procedures in clinical practice for diagnostic and prognostic purposes. Therefore, in the present study biochemical parameters including serum AST, ALT, alkaline phosphates, and total serum bilirubin were selected, there was significant association of aminotransferases with AIH, since this study showed that the highest concentration of aminotransferase (AST and ALT) as well as total serum bilirubin were observed among patients with AIH in comparison to those with HCV infection, and this is probably due to the fact that AIH are aggressive form of the disease since the level of serum aminotransferase reflect severity of disease. One clue to distinguish AIH from chronic viral hepatitis may be the coexistence of AIH with other disease of immune or autoimmune features. This fact was very clear in this study since, 11 patients with type 2-AIH had concurrent immunologic disease, including IDDM 25.0%, autoimmune thyroiditis 25.0%, vitiligo 18.75%, and psoriasis 6.25% while alopecia and nail dystrophy, 12.5% for each, are another extrahepatic manifestation associated with this type. Thus our result is quite similar to other abroad studies (17, 18).

Although AIH and chronic HCV have similar histologic features, our study revealed that moderate to sever plasma cell infilteration of the portal tracts is more common in patients with AIH while, portal lymphoid aggregates, steatosis, and bile duct damage are more common in patients with chronic HCV infection. Thus our result is quite similar to other abroad studies(18,19) Despite the prevalence of autoimmune markers in our patients with chronic HCV, treatment with IFN did not worsen hepatitis, and response to therapy was the same in those without. Finally, our findings reinforce the belief that in most instance, AIH is easily distinguished from chronic viral hepatitis since patients with AIH are more commonly women than those with chronic viral hepatitis, and they have higher serum levels of aspartate aminotransferase, bilirubin, gamma-globulin, IgG, alkaline phosphates, and higher frequency of multilobular necrosis on histologic examination than counters with chronic viral hepatitis.

Reference:-

1.Abdel Rahman MM, el Nasr MS, Mahmaud SA, Soliman A, and Salama MM. Plasma fibronectin and serum complement C_3 levels in chronic active hepatitis following virus B versus virus C infection. J. Egypt Soc. Parasitol. 1993; 23(2): 579-580

2.Ahmed EMM. Short lived suppresser cell function in chronic liver disease caused by HBV infection and/or shistosomiasis. MD Thesis. Suez, Suez Canal University, Faculty of Medicine 1990.

3- Bayraktar Y, Bayraktar M, Guraker A, Hassanein TI, Van Thiel DH. A comparison of the prevalence of autoantibodies in individuals with chronic hepatitis C and those with autoimmune hepatitis: The role interferon in the development of autoimmune disease Hepatogastroenterology 2003; 44: 417-425.

4--Frank MM, Austen KF, claman HN, unanue ER. Immunology of hepatobiliary disease. Santer's Immunologic Disease 2004; 12: 1119-1150.

5. Lenzi M, Johnson PJ, McFarlane IG, Ballardini G, Smith HM, McFarlane BM, et al. Antibodies to hepatitis C virus in autoimmune liver disease: evidence for geographical heterogeneity. Lancet. 1991; 338:277-80.

6. Czaja AJ. Autoimmune hepatitis. Sleisenger and Fordtran's Gasterointestinal and liver disease. 7th edition 2002: 1462-1473.
7. Merican I, Sherlock S, McIntyre N, Dusheiko GM. Clinical biochemical and histological features in 102 patients with chronic hepatitis C virus infection. Q J Med. 1993; 86:119-25.

8. Shantha S, Thyagarajan SP, Premavathy RK, Sukumar RG, Mohan K, Palanisamy KR, Rajasambandam P. Correlation of autoimmune reactivity with hepatitis B and C (HBV and HCV) infection in histologically proven chronic liver diseasese. Official Publication of Indian Association of Medical Microbiologists. 2002; 20 (1): 12-15.

9. Papo T, Marcellin P, Bernuau J, Durand F, Poynard T, Benhamou JP. Autoimmune chronic hepatitis exacerbated by @r-interferon. Ann Intern Med. 1992; 116:51-3.

10. Black M, Peters M. Alpha-interferon treatment of chronic hepatitis C: need for accurate diagnosis in selecting patients (Editorial). Ann Intern Med. 1992; 116:86-8.

11. Fong TL, Valinluck B, Govindarajan S, Charboneau F, Adkins RH, RedekerAG. Short-term prednisone therapy affects aminotransferase activity and hepatitis C virus RNA levels in chronic hepatitis C. Gastroenterology.1994; 107:196-9.

12. Cassani F, Cataleta M, Valentini P, Muratori P, Giostra F, Francesconi R, Muratori L, Lenzi M, Bianchi G, Zauli D, Bianchi FB. Serum autoantibodies in chronic hepatitis C: comparison with autoimmune hepatitis and impact on the disease profile. Hepatology. 1997 sep; 26 (3):561-6.

13-Manns MP, MD, Petra Obermyer-Straub, PhD. Basic mechanism in autoimmune hepatitis. Am J Gasteroentrol 2000; 90: 1206-1211.

14-Michalska Z, Stalke P, Witczak-Malinowaska K, Lakomy EA, Sikors Radowska D, Stolarczyk J, Trocha H. Autoimmune reactions in HBV and HCV. Med Sci Monit. 2001;7 (1):175-180

15-Kitazawa E, Igarashi T, Kawaguchi N, Matsuchima H, Kawashima Y, Hankins RW, Miyakawa H. Differences in anti-LKM-1 autoantibody immunoreactivity to CYP2D6 antigenic sites between hepatitis C virus-negative and positive patients – J-Autoimmune 2001; 17(3): 243-294.

16-Manns MP, Rambusch EG. AIH and extrahepatic manifestation. J Hepatology 1999; 31: 39-42.

17-Baranov AA, MD, Kaganov BS, MD, Gundobina OS, MD, Zainudinov ZM, MD. AIH in children. International pediatrics 2003; 18: 1803-1813.

18- Hitomi Sezaki, Yasuji Arase, Akihito Tsubota, Yoshiyuki Suzuki, Masahiro Kobayashi, Saitoshi Saitoh, Fumitaka Suzuki, Norio Akuta, Takashi Someya, Kenji Ikeda, Hiromitsu Kumada. Type C- chronichepatitis patients who had autoimmune phenomenon and developed jaundice during interferon therapy. Journal of Gastroenterology. 2003:38 (5):493-500.

19- Unnithan VR, David C W. Autoimmune hepatitis.E-medicin.2004.