# **Case report**

# Sacrococcygeal teratoma with yolk sac elements (endodermal sinus tumors) in two years old child

Lubab F. Talal\* FICMS Enam A. Khalid\*\* DMRD

## **Summary:**

Fac Med Baghdad

2009; Vol. 51, No. 1

Received Nov.2008

Accepted Dec. 2008

**Background:** Sacrococcygeal teratoma is seen in 1 in every 35000 live births, and is the most common tumor presenting in newborn and children but also reported in adults.(1)

Sacrococcygeal teratoma are the most common type of germ cell tumors (both benign and malignant) diagnosed in neonates, infants and children younger than 4 years.(2)

**Case report:** A 2 years old male child presented with a visible lump or mass under the skin at the top of the buttocks crease after falling on the ground on his buttocks, and the parents give a history that the child had a constipation since birth.

The case was diagnosed as endodermal sinus tumor with yolk sac elements on the bases of clinical examination, ultrasonography, CTscan and fine-needle aspiration cytology.

After diagnoses patient referred to the oncologist for multi-drug chemotherapy and surgical removal by the pediatric surgeon after shrinkage of the tumor mass.

**Conclusion:** Infants and young children present with a palpable mass in the sacropelvic region have a greater likelihood of being malignant.

Keywords: endodermal sinus tumors, sacrococcygeal teratoma, yolk sac tumor

#### Introduction

Sacrococcygeal germ cell tumors in neonates and infants are nearly always primary. (3) From 75%-90% of the cases occur in females. They exhibit 2 peaks in incidence: the first approximately 2 years of age represents congenital neoplasms, the second in late adolescence.(4) In some cases of sacrococcygeal teratoma, there is an association with twinning or malformations.the most common location in descending order of frequency are the sacrococcygeal area head and retroperitoneum, mediastinum and central nervous system.(10) The most common type is the mature (approximately 75% tumor)presenting at birth in the sacrococcygeal region or protruding through the abdominal cavity .it may be very large, is usually cystic and multilocular and may appear malignant to the surgeon because of its adherence to the neighboring structures . This fixation is of an inflammatory nature. (5) About 12% are malignant and lethal, the remainder is immature teratoma and their malignant potential correlates with amount of the immature tissue, usually immature neuroepithelial elements present. Most of the clearly malignant teratomas have the appearance of Yolk sac (endodermal sinus) tumor, either pure or associated with other germ cell component, like embryonal carcinoma. (6, 7, 8). An interesting clinical observation is that the large majority of

sacrococcygeal teratomas present at birth is benign, whereas tumor in the same location discovered after The age of 2 months is often malignant. (3, 4, 9) Regarding treatment and prognosis: most teratomas involve some combination of surgery and chemotherapy, before modern chemotherapy, this type of neoplasm was highly lethal, but the prognosis has significantly improved since 90% survival rate when treated effectively. (11, 12)

# **Case report:**

A 2 years old male child presented with a visible lump or mass under the skin at the top of the buttocks crease after falling on the ground on his buttocks, and the parents give a history that the child had a constipation since birth, referred to us in the teaching laboratory, the cytological department at Baghdad teaching hospital, for fine needle aspiration cytology. The ultrasonographic report reveals a pelvic mass in relation to the sacroccyx... CTscan exam showing a large retrorectal mass, infront of the sacrococcygeal area with contrast enhancement which is diagnostic of malignant teratoma. Fine needle aspiration under local anesthesia done with disposable plastic syringe, 10 ml (22-23gauge). The aspirate smeared between 2 standard microscope slides, fixed in 95% ethyl alcohol, stained with Papanicolaou stain and examined by light microscope. The smears show large cells with vesicular, pleomorphic nuclei, pale nuclear chromatin but coarsely granular and irregularly distributed. Nucleoli are large eosinophilic, the cytoplasm stains variably and usually vacuolated, cell borders are indistinct. (Figure 1) Cells usually

<sup>\*</sup> Lecturer, department of pathology, Baghdad medical college.

<sup>\*\*</sup> Radiologist, Baghdad teaching hospital, CTscan unit.

form aggregates with a microglandular pattern and papillary clusters... (Figure 2) Fragments of highly cellular tissue composed of smaller spindle cells are found representing primitive mesenchymal tissue. (figure3). This cytological picture is highly diagnostic of endodermal sinus tumor (yolk sac tumor), which is malignant.

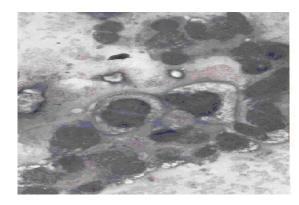

Figure 1: endodermal sinus tumors; showing loose cluster of large malignant epithelial cells with prominent cytoplasmic vaculations. (Pap stain,HP)

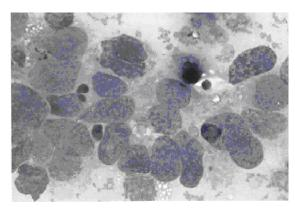

Figure 2: adenocarcinoma- like clusters of large malignant cells with large nuclei and very coarse chromatin. (Pap stain, HP)

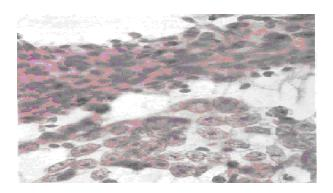

Figure 3: fragment of undifferentiated mesenchymal tissue (above); cluster of malignant epithelial cells;large vesicular nuclei;prominent large nucleoli (below).(Pap stain,H

# **Discussion and conclusion:**

An interesting clinical observation is that the large majority of sacrococcygeal teratomas present at birth are benign, whereas tumors in the same general location discovered after the age of 2 months are often malignant.(6) This has been taken by some to indicate that a malignant transformation has supervened in that short period we doubt that this is the case. It seems to us that this clinical observation can better be explained by postulating the existence of 2 groups of teratomas. One arises in the very distant portion of the sacrococcygeal region, is therefore clinically obvious at the time of birth, and nearly always mature. The other arises more proximaly in the retrorectal or adjacent retroperitoneal region, is malignant from the start and grows in the sacrococcygeal area to become clinically evident only sometime after birth, this being responsible for the clinical observation that teratomas associated with marked bowel or bladder dysfunction are often malignant. (11, 12).

## **References:**

1. Rescorla FJ, Sawin RS, Coran AG: Long-term outcome for infants and children with sacrococcygeal teratoma.

J Pediatrics Surg 1998; 33(2): 171-176.

2. Rescorla FJ: Pediatric germ cell tumors.

Semin Surg Oncol 1999; 16(2): 144-158.

3. Ein SH, Mancerk , Adeyemi SD: Malignant sacrococcygeal teratoma-endodermal sinus , yolk sac tumor- in infants and children.

J Pediatr Surg 2006; 20: 473-477.

4. Hawkins EP, Finegold MJ, Hawkins HK, Krischer JP, Starling KA, Weinberg A: Nongerminomatous malignant germ cell tumors in children.

Cancer2003; 58:2579-2584.

5. Noseworthy J, Lack EE, Kozakewich HPW, Vawter GF, Welch KJ: sacrococcygeal germ cell tumors in childhood.

J Pediatr Surg1981; 16: 358-364.

6. Berry CL, Keelnig J, Hilton C: Teratoma in infancy and childhood. A review of 91 cases.

J Pathol 2001; 98: 241-252.

7. Donnellan WA, Swenson O: Benign and malignant sacrococcygeal teratoma.

Surgery 2006; 64: 834-846.

8. Billmire DF, Grosfeld JL: Teratomas in childhood. Analysis of 142 cases.

J Pediatr Surg 1986; 21: 548-551.

9. Conklin J, Abell MR. Germ cell neoplasm of sacrococcygeal region.

Cancer 1967; 20: 2105-2117.

10. Dehner LP, Mills A, Talerman A, Billman GF, Krous HF, Platz CE: Germ cell neoplasms of head and neck soft tissue. A pathologic spectrum of teratomatous and endodermal sinus tumors.

Hum Pathol 1990;21: 309-318.

11. Gonzalez-Crussif, Winkler RF, Mirkin DL: Sacrococcygeal teratoma in infants and children. Relationship of histology and prognosis in 40 cases. Arch Pathol Lab Med 1978; 102: 420-425.
12. Tapper D, Lack EE: Teratomas in infancy and childhood. A 54 year experience at children's hospital medical center.
Ann Surg 1983; 198: 398-410.

J Fac Med Baghdad 111 Vol. 51, No. 1, 2009