DERMATOLOGY PRACTICAL & CONCEPTUAL

www.derm101.com

Melanoma in situ colonizing basal cell carcinoma: a case report and review of the literature

Silvia E. Mancebo¹, Michael A. Marchetti¹, Travis J. Hollmann², Ashfaq A. Marghoob¹, Klaus J. Busam², Allan C. Halpern¹

Dermatology Service, Department of Medicine, Memorial Sloan Kettering Cancer Center, New York, New York, USA
Dermatopathology Service, Department of Pathology, Memorial Sloan Kettering Cancer Center, New York, New York, USA

Key words: basal cell carcinoma, malignant melanoma, colonized tumors

Citation: Mancebo SE, Marchetti MA, Hollmann TJ, Marghoob AA, Busam KJ, Halpern AC. Melanoma in situ colonizing basal cell carcinoma: a case report and review of the literature. Dermatol Pract Concept 2015;5(1):4. doi: 10.5826/dpc.0501a04

Received: September 22, 2014; Accepted: October 27, 2014; Published: January 30, 2015

Copyright: ©2015 Mancebo et al. This is an open-access article distributed under the terms of the Creative Commons Attribution License, which permits unrestricted use, distribution, and reproduction in any medium, provided the original author and source are credited.

Funding: None.

Competing interests: The authors have no conflicts of interest to disclose.

All authors have contributed significantly to this publication.

Corresponding author: Michael A. Marchetti, MD, Dermatology Service, Department of Medicine, Memorial Sloan Kettering Cancer Center, 16 East 60th Street, Room 4302, New York, NY 10022, USA. Tel. 646 888 6016; Fax: 646 227 7274. Email: marchetm@mskcc.org

ABSTRACT Colonization of basal cell carcinoma (BCC) by melanoma cells is a unique and uncommonly reported cutaneous entity. We describe a bluish nodule on the left forearm found during routine skin cancer surveillance examination with suspicious dermatoscopic findings including central-blue-white veil, sparse atypical dots, and a surrounding pink vascular blush with focal irregular tan-brown pigmentation at the periphery. Histopathology demonstrated a pigmented BCC with an overlying and adjacent melanoma in situ (MIS), as well as colonization of the BCC nodule by melanoma cells. We performed a review of the literature on the topic and discuss other presentations of cutaneous neoplasms composed of both BCC and melanoma, including collision, combined, and biphenotypic tumors. The prognostic and management challenges inherent to this distinctive neoplasm are summarized.

Case presentation

A man in his eighties with a past medical history notable for 4 primary cutaneous melanomas (all AJCC Stage IA or 0), squamous cell skin cancer, and severe actinic damage presented for routine skin cancer surveillance follow-up. On the left dorsal forearm, a new 8 mm bluish nodule was detected during photographically assisted examination using total body photography digital images (Figure 1). The patient was unaware of the lesion and denied the presence of any symptoms, including pain, itching, or bleeding. Non-polarized contact dermatoscopic examination revealed a central bluewhite veil, scale, sparse atypical blue and black dots focally at the periphery, and a surrounding pink vascular blush with focal irregular tan-brown pigmentation (Figure 2). No lymphadenopathy was present in the bilateral epitrochlear, axillary, supraclavicular, or cervical nodal basins, and there were no systemic symptoms.

Clinical concern for melanoma prompted an excisional biopsy. Histopathologic examination of the biopsy specimen revealed a nodular basaloid tumor abutting from the epidermis with mucinous stroma, stromal retraction, and small cys-

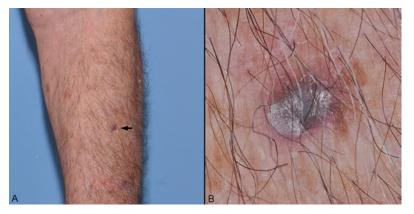

Figure 1. (A) Clinical overview image of a new 8 mm bluish nodule (black arrow). (B) Close-up image reveals a pink halo and peripheral tan pigmentation. (Copyright: ©2015 Mancebo et al.)

tic spaces filled with mucin and melanin pigment (Figure 3). Many atypical melanocytes were identified within the tumor as well as in the adjacent epidermis (Figures 3 and 4). The nodular basaloid tumor stained with BerEp4 (Figure 5). The

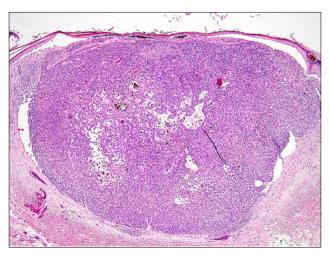

Figure 3. Histopathologic examination revealed a nodular basaloid tumor island budding from the epidermis, stromal retraction, and small cystic spaces filled with mucin and pigment (hematoxylin-eosin, x40). (Copyright: ©2015 Mancebo et al.)

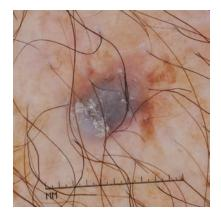

Figure 2. Nonpolarized contact dermoscopic image showing central blue-white veil, scale, sparse atypical blue and black dots focally at the periphery, and a surrounding pink vascular blush with irregular tan-brown pigmentation. (Copyright: ©2015 Mancebo et al.)

atypical melanocyte population within the tumor and along the dermal-epidermal junction stained with HMB-45 (Figure 6A and 6B), A103, and Sox10. No invasive melanoma was identified in the dermal stroma outside the basaloid nodule. These findings were interpreted as melanoma in situ (MIS) colonizing a nodular basal cell carcinoma (BCC). Surgical excision with 1 cm margins was performed and revealed residual MIS at a peripheral margin. Two additional excisions, each with 5 mm margins, were required to achieve negative histopathologic margins.

Discussion

Cutaneous neoplasms with two or more distinct cell populations are rare but well documented entities that frequently pose a diagnostic challenge to both clinicians and pathologists. Multiple unique presentations regarding the specific co-existence of BCC with melanoma or melanocytic nevi

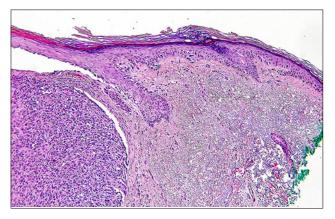

Figure 4. Histopathologic examination also demonstrated atypical melanocytes as single cells and clusters within the basaloid nodule and along the dermal-epidermal junction (hematoxylin-eosin, x400). (Copyright: ©2015 Mancebo et al.)

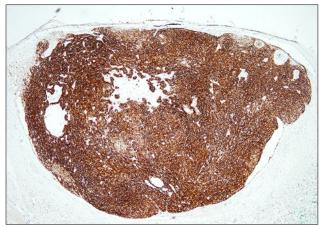

Figure 5. BerEP4 labeled the nodular basaloid tumor, consistent with a diagnosis of basal cell carcinoma (x40). (Copyright: ©2015 Mancebo et al.)

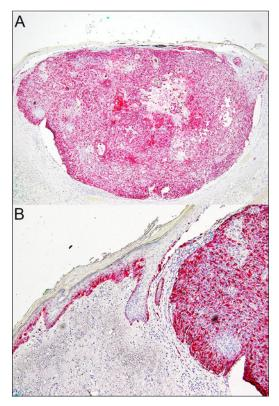

Figure 6. HMB45 highlighted the atypical melanocytes present in the (A) BCC tumor island as well as the (B) dermal-epidermal junctional (A, x40; B, x200). (Copyright: ©2015 Mancebo et al.)

have been reported, often with confusing, overlapping, or imprecise nomenclature. Based on a review of the literature, Satter et al proposed simplifying the terminology used for these lesions and classifying them as collision, combined, colonized, or biphenotypic tumors [1].

Collision tumors are defined as two distinct neoplasms that occur within close proximity of each other but maintain sharp distinct boundaries [1,2]. Pierard et al retrospectively searched a histopathologic case series of 78,000 primary cutaneous cancers and identified 11 collision tumors of melanoma with BCC [3]. Case reports have similarly documented other examples of collisions between BCC and melanoma [4-10], but also with melanocytic nevi [8,11-15] and blue nevi [16,17]. Boyd and Rapini performed a retrospective evaluation of 40,000 cutaneous biopsies and found 69 examples of collision tumors. BCC with melanocytic nevus (n=14) was the most frequently identified collision tumor in their series [11]. The coexistence of BCC and melanoma was not found.

Neoplasms consisting of two phenotypically different, yet imperceptibly intertwined populations of malignant cells are referred to as combined tumors [1,2,18]. Often immunohistochemical stains are required to appreciate the intermingling of two tumor cell populations. Using the above definition, authors have suggested reclassifying some neoplasms previously reported as collision or colonized tumors, as examples of combined BCC and melanoma lesions [1,2,10,19-30].

Biphenotypic tumors are exceptionally rare neoplasms that arise from a common stem cell precursor that undergoes divergent differentiation. The tumor cell populations that arise exhibit overlapping immunohistochemical and molecular properties, such as cytoplasmic organelles normally seen in two different cell lines [1]. Rodriguez et al described two cases of cutaneous neoplasms with combined phenotypical features of BCC and melanoma, employing the term "basomelanocytic" tumor [20]. Nonetheless, the authors could not conclusively demonstrate tumor cells showing combined staining for keratinocytic and melanocytic markers, and these tumors are likely better classified at present as combined neoplasms [1]. In contrast, there is a report of a biphenotypic squamomelanocytic tumor reported by Rosen et al in which dual expression of both S-100 and keratin could be detected, along with expression of both premelanosomes and keratin tonofilaments in the cytoplasm of cells by electron microscopy [31].

A unique situation arises when MIS permeates an adjacent or underlying BCC tumor. In these cases, atypical melanocytes from an adjacent MIS are found interspersed among, but always restricted to basaloid epithelial cell aggregates (i.e., no invasive melanoma component exists). The case presented herein represents an example of such a phenomenon (Table 1) [32-36]. Care must be used with the term "colonization" as this term has also been used to describe the situation where large dendritic non-neoplastic melanocytes populate various neoplasms [2,37-39]. The discovery of colonization of BCC by melanoma cells specifically led Florell et al to analyze nests of BCC using immunohistochemistry. They found that all 10 BCC tumors studied were populated by either dendritic melanocytes at the periphery (5/10) or evenly throughout the tumor (5/10) [37]. The authors further compared the density of melanocytes in BCC tumor islands to a single example of BCC colonized by MIS and found that when BCC is infiltrated by melanoma cells, the melanocyte density is higher and clusters of melanocytes can be observed [37].

Including the case presented herein, the majority of patients who have developed colonization of BCC by MIS have been males (5/6), often with significant risk factors for melanoma including a history of prior invasive melanomas [32-34], severe actinic damage [32,33], CDKN2A gene mutation [32], or xeroderma pigmentosum variant [33]. Anatomic sites with chronic ultraviolet light exposure including the face, ears, forearm, and scalp are most frequently affected. Dermatoscopy or reflectance confocal microscopy (RCM) was rarely used in the evaluation of these neoplasms. Recently, these two diagnostic technologies have emerged as valuable tools for the diagnosis of cutaneous neoplasms with two or more distinct cell populations [8,15,32,40,41]. In one study of 20 benignmalignant collision tumors, dermatoscopy and RCM was successful in identifying the malignant tumor in 14 and 19

| Author | Age | Sex | Anatomic Site | Past Medical History | Unical Description | Dermatoscopic Features | RCM Features | Treatment and/or Outcome |
|---------------------------------|----------|----------|------------------|---|--|--|--|--|
| Burkhalter and White [35] | 69 | Μ | Ear | No melanoma | Irregular pigmented lesion | 1 | | Conservative local excision |
| Wang et al [34] | 72 | М | Eyelid | Basal cell carcinoma | 1 cm scaly reddish-brown nodule | | 1 | Local excision with negative SLN biopsy |
| Salerni et al [32] | 60 | М | Back | CDKN2A mutation; 2 prior melanomas; atypical mole syndrome; severe actinic damage | 2.6 × 1.6 cm brown to blue plaque | Asymmetric multicomponent lesion with atypical network, irregular globules, multiple colors, and blue color in center | Disarranged epidermal architecture with bright roundish nucleated cells in the spinous layer; non-edged dermal papillae and roundish atypical cell aggregates; dermal nodules with peripheral cleft-like dark spaces | Not provided |
| Smith and Husain [33] | 54 | ц | Forearm | Xeroderma pigmentosum variant; multiple invasive melanomas; multiple NMSCs | 2 cm keratotic nodule | ļ | ļ | Local excision; Died of metastatic melanoma (unknown primary but history of multiple prior invasive melanomas) |
| Goeser and Dimaio [34] | 83 | Μ | Scalp | Desmoplastic melanoma | Pigmented lesion | | | Not provided |
| Current Case | 80s | М | Forearm | 4 prior melanomas; multiple SCCs; severe actinic damage | 8 mm brown to blue nodule with pink halo | Blue-white veil; scale; irregular blue/black dots; peripheral vascular blush and irregular tan- brown pigmentation | | No evidence of disease after 3 local excisions |
| RCM = Reflectanc | se confo | cal micr | oscopy; CDKI | RCM = Reflectance confocal microscopy; CDKN2A = cyclin-dependent kinase inhibitor 2A; NMSC = Non-melanoma skin cancer | ; inhibitor 2A; NMSC | c = Non-melanoma skin cance | | |

TABLE 1. Summary of Reported Cases of Colonization of Basal Cell Carcinoma by Melanoma In Situ (Copyright: @2015 Mancebo et al.)

NUM – NEUCOMICE CONDOCA INICIOSCOPY, CUMUZA – C) SCC = Squamous cell carcinoma cases, respectively [8]. In our case, the dermatoscopic features observed correlated well with histopathologic findings. The blue-white veil and blue-black dots are due to melanin and aggregates of pigmented neoplastic cells within the dermal nodule. The irregular tan-brown color at the periphery of the lesion corresponds to lentiginous proliferation of in-situ neoplastic melanocytes along the dermal-epidermal junction.

Colonization of BCC by MIS raises important etiologic, prognostic, and therapeutic questions. Currently, the mechanism of colonization is not well elucidated. We suggest an "interaction theory" [2] may be a contributing factor for the colonization of BCC by MIS. We believe that increased secretion of cytokines and growth factors from the BCC may create a favorable environment for the unrestrained proliferation of melanoma cells [2]. Furthermore, it is plausible that a BCC may be populated by melanoma due to poor physical cohesion of BCC cells, allowing melanoma cells to proceed without mechanical resistance. With regards to prognosis, the biologic significance of the Breslow depth of melanoma cells colonizing, but restricted within a BCC tumor island remains unclear. Burkhalter and White originally suggested that the BCC simply acts as a conduit for the extension of neoplastic melanocytes, similar to that seen when MIS extends along adnexa, and therefore does not represent true invasion [35]. We agree with previous authors who have similarly stated that these lesions are unlikely true invasive melanomas with metastatic potential [32-36]. Nonetheless, the following two cases highlight the caution that should be exercised before issuing a diagnosis of BCC colonization by MIS.

Belisle et al report a case of an 82-year old woman where the initial biopsy of a papule on the nose demonstrated lentigo maligna with permeation of BCC nests by melanoma cells [21]. No atypical melanocytes were detected in the dermis outside the BCC epithelium or between collagen bundles. A subsequent re-excision, however, demonstrated true dermal melanoma invasion beyond the limits of the BCC, suggesting invasion of melanoma into the dermis from the overlying epidermis. In a similar case, Taibjee et al report the presentation of a BCC with an overlying lentigo maligna on the nose of a 78-year old man [29]. Atypical melanocytes, both as single cells and clusters, were additionally present in basaloid islands but also throughout the surrounding BCC dermal stroma. It remains unclear in this later case whether melanoma cells entered the dermis through invasion of the epidermis or via the epithelia of the basaloid tumor islands.

In summary, we report a case that may best be interpreted as a melanoma in situ colonizing a BCC. We are of the opinion that these tumors developed independent of each other and the BCC served as a conduit for the extension of melanoma cells. The alternate hypothesis of a biphenotypic tumor with a common precursor diverging towards both epithelial and melanocytic differentiation seems less plausible. Given the absence of adequate prospective data on outcomes, we suggest that these neoplasms should be treated on an individual case-by-case basis, taking into account the adequacy of the original biopsy, the anatomic site of the lesion, and the age and underlying comorbidities of the patient. New technologies, particularly RCM, may be useful in accurately identifying these tumors prior to skin biopsy.

References

- Satter EK, Metcalf J, Lountzis N, et al. Tumors composed of malignant epithelial and melanocytic populations: a case series and review of the literature. J Cutan Pathol 2009;36(2):211-19.
- Cornejo KM, Deng AC. Malignant melanoma within squamous cell carcinoma and basal cell carcinoma: is it a combined or collision tumor?—a case report and review of the literature. Am J Dermatopathol 2013;35(2):226-34.
- Pierard GE, Fazaa B, Henry F, et al. Collision of primary malignant neoplasms on the skin: the connection between malignant melanoma and basal cell carcinoma. Dermatology 1997;194(4):378-79.
- 4. Martorell A, Botella-Estrada R, Nagore E, et al. Dermoscopic features of a collision tumour composed of a pigmented basal cell carcinoma and a melanoma. J Eur Acad Dermatol Venereol 2010;24(8):982-84.
- 5. Miori L, Bellosta M, Del Forno C, et al. Pigmented BCC and LMM in a single lesion. J Dermatol Surg Oncol 1989;15(12):1301-2.
- Sina B, Samorodin C. Basal cell carcinoma surrounded by lentigo maligna. Cutis 1989;44(1):81-2.
- 7. Bhawan J, Mehregan AH, Jung-Legg Y, et al. Pigmented basal cell carcinoma and superficial spreading malignant melanoma: an unusual combination. J Cutan Pathol 1984;11(6):471-75.
- Moscarella E, Rabinovitz H, Oliviero MC, et al. The role of reflectance confocal microscopy as an aid in the diagnosis of collision tumors. Dermatology 2013;227(2):109-17.
- Hirakawa E, Miki H, Kobayashi S, et al. Collision tumor of cutaneous malignant melanoma and basal cell carcinoma. Pathol Res Pract 1998;194(9):649-53.
- King R, Lyons J, Meyers AL, et al. Primary invasive melanoma and basal cell carcinoma (collision tumor) with blue nevus-like cutaneous metastases. J Cutan Pathol 2007;34(8):629-33.
- Boyd AS, Rapini RP. Cutaneous collision tumors. An analysis of 69 cases and review of the literature. Am J Dermatopathol 1994;16(3):253-57.
- 12. Taira JW, Flaming JA, Weigand DA. Basal cell carcinoma and melanocytic nevus in the same lesion. Cutis 1992;49(1):40-2.
- de Giorgi V, Massi D, Sestini S, et al. Cutaneous collision tumour (melanocytic naevus, basal cell carcinoma, seborrhoeic keratosis): a clinical, dermoscopic and pathological case report. Br J Dermatol 2005;152(4):787-90.
- Schellander F, Marks R, Jones EW. Basal cell hamartoma and cellular naevus: an unusual combined malformation. Br J Dermatol 1974;90(4):413-19.
- Zaballos P, Llambrich A, Puig S, et al. Dermoscopy is useful for the recognition of benign-malignant compound tumours. Br J Dermatol 2005;153(3):653-56.
- Litak J, Behroozan D, Binder S. Co-existing basal cell carcinoma and blue nevus in an African-American woman. J Cutan Pathol 2009;36(10):1114-16.

- Betti R, Inselvini E, Crosti C. Blue nevi and basal cell carcinoma within a speckled lentiginous nevus. J Am Acad Dermatol 1999;41(6):1039-41.
- Miteva M, Herschthal D, Ricotti C, et al. A rare case of a cutaneous squamomelanocytic tumor: revisiting the histogenesis of combined neoplasms. Am J Dermatopathol 2009;31(6):599-603.
- Erickson LA, Myers JL, Mihm MC, et al. Malignant basomelanocytic tumor manifesting as metastatic melanoma. Am J Surg Pathol 2004;28(10):1393-96.
- 20. Rodriguez J, Nonaka D, Kuhn E, et al. Combined high-grade basal cell carcinoma and malignant melanoma of the skin ("malignant basomelanocytic tumor"): report of two cases and review of the literature. Am J Dermatopathol 2005;27(4):314-18.
- Belisle A, Gautier MS, Ghozali F, et al. A collision tumor involving Basal cell carcinoma and lentigo maligna melanoma. Am J Dermatopathol 2005;27(4):319-21.
- 22. Busam KJ, Halpern A, Marghoob AA. Malignant melanoma metastatic to a basal cell carcinoma simulating the pattern of a basomelanocytic tumor. Am J Surg Pathol 2006;30(1):133-36.
- 23. de Almeida Barbosa A, Jr., Sales Guimaraes N, de Lourdes Lopes M, et al. Malignant melanoma and basal cell carcinoma in a combined tumour. Br J Dermatol 1999;140(2):360-61.
- 24. Cowley GP, Gallimore A. Malignant melanoma metastasising to a basal cell carcinoma. Histopathology 1996;29(5):469-70.
- 25. Braun-Falco M. Combined malignant melanoma and basal cell carcinoma tumor of the intermingled type. J Cutan Pathol 2007;34(9):731-35.
- 26. Coskey RJ, Mehregan AH. The association of basal cell carcinomas with other tumors. J Dermatol Surg Oncol 1987;13(5):553-55.
- Hanson IM, Banerjee SS, Menasce LP, et al. A study of eleven cutaneous malignant melanomas in adults with small-cell morphology: emphasis on diagnostic difficulties and unusual features. Histopathology 2002;40(2):187-95.
- 28. Charlton RE. A melanomatous carcinoma. A case report and commentary. Am J Dermatopathol 1984;6 Suppl:221-9.
- 29. Taibjee SM, Gee BC, Sanders DS, et al. Lentigo maligna involving the tumour nests and stroma of a nodular basal cell carcinoma. Br J Dermatol 2007;157(1):184-88.

- Papa G, Grandi G, Pascone M. Collision tumor of malignant skin cancers: a case of melanoma in basal cell carcinoma. Pathol Res Pract 2006;202(9):691-94.
- Rosen LB, Williams WD, Benson J, et al. A malignant neoplasm with features of both squamous cell carcinoma and malignant melanoma. Am J Dermatopathol 1984;6 Suppl:213-9.
- Salerni G, Lovatto L, Carrera C, et al. Correlation among dermoscopy, confocal reflectance microscopy, and histologic features of melanoma and basal cell carcinoma collision tumor. Dermatol Surg 2011;37(2):275-79.
- 33. Smith LJ, Husain EA. Colonisation of basal cell carcinoma and actinic keratosis by malignant melanoma in situ in a patient with xeroderma pigmentosum variant. Clin Pract 2012;2(2):e47.
- 34. Goeser M, Dimaio DJ. A colonization of basal cell carcinoma by malignant melanoma in situ resembling a malignant basomelanocytic tumor. Am J Dermatopathol 2014;36(11):e179-82. doi:10.1097/DAD.00000000000047
- Burkhalter A, White WL. Malignant melanoma in situ colonizing basal cell carcinoma. A simulator of invasive melanoma. Am J Dermatopathol 1997;19(3):303-7.
- Wang H, Benda PM, Piepkorn MW. Parasitism of basal cell carcinoma by lentigo maligna melanoma. J Am Acad Dermatol 2003;48(5 Suppl):S92-4.
- Florell SR, Zone JJ, Gerwels JW. Basal cell carcinomas are populated by melanocytes and Langerhans [correction of Langerhan's] cells. Am J Dermatopathol 2001;23(1):24-8.
- Satter EK. Pigmented squamous cell carcinoma. Am J Dermatopathol 2007;29(5):486-89.
- Schubert B, Rudolph P. Basal cell carcinoma: a natural milieu for melanocytes? Am J Dermatopathol 2001;23(6):558-60.
- 40. Menezes N, Rita G, Ines L, et al. Letter: Collision tumor: importance of the new auxiliary tools for diagnosis (an illustrative case report). Dermatol Online J 2011;17(7):12.
- 41. Fernandez-Canedo I, Blazquez N, de Troya M, et al. [Collision tumor detected by dermatoscopy]. Actas Dermosifiliogr 2009;100(7):617-9.