Dermoscopic Features of Herpes Zoster: Case Series and Review of the Literature

Giulia Bazzacco¹, Claudio Conforti¹, Ludovica Toffoli¹, Enrico Zelin¹, Iris Zalaudek¹, Nicola di Meo¹

1 Dermatology Clinic of Trieste, Maggiore Hospital, University of Trieste, Trieste, Italy

Key words: Herpes, zoster, dermoscopy, clue, halo

Citation: Bazzacco G, Conforti C, Toffoli L, Zelin E, Zalaudek I, di Meo N. Dermoscopic Features of Herpes Zoster: Case Series and Review of the Literature. *Dermatol Pract Concept.* 2023;13(3):e2023149. DOI: https://doi.org/10.5826/dpc.1303a149

Accepted: January 14, 2023; Published: July 2023

Copyright: ©2023 Bazzacco et al. This is an open-access article distributed under the terms of the Creative Commons Attribution-NonCommercial License (BY-NC-4.0), https://creativecommons.org/licenses/by-nc/4.0/, which permits unrestricted noncommercial use, distribution, and reproduction in any medium, provided the original authors and source are credited.

Funding: None.

Competing interests: None.

Authorship: All authors have contributed significantly to this publication.

Corresponding author: Giulia Bazzacco, MD, Dermatology Clinic of Trieste, Maggiore Hospital, University of Trieste, Trieste, Italy Phone: +39 0403992056 E-mail: giuliabazzacco@gmail.com

Ethics Statement: The patients in this manuscript have given written informed consent to publication of their case details.

Introduction

Herpes zoster (HZ) is a major health burden that affects individuals of any age. The typical skin manifestation is a painful and unilateral vesicular exanthema, limited to a single or contiguous dermatomes [1]. Diagnosis is usually easy and occurs with just clinical evaluation, however recognition of atypical HZ can be a challenge for clinicians. When clinical presentation is ambiguous, laboratory tests such as polymerase chain reaction (PCR), Tzanck preparation and histopathology are the gold standard for diagnosis. However, laboratory test usually takes at least one day to perform it and histopathology is an invasive procedure [1]. Thus, dermoscopy, a non-invasive rapid diagnostic tool, can be helpful for early diagnosis of HZ, but there are limited descriptions on dermoscopic patterns in the literature. The aim of this study was to compare a case series of HZ with the relevant literature, evaluating the role of dermoscopy as a useful tool able to provide an early diagnosis. Reviewing and comparing the available data, we observed a new dermoscopic pattern only partially described in literature.

Case Presentation

A group of patients with atypical HZ diagnosed within the last 6 months were retrospectively retrieved from our secondary referral centers. Dermoscopic evaluation was performed by a polarized handheld dermoscope with x10 magnification. The study included 14 patients (8 males, 6 females) aged between 29 and 84 (mean 54 years), skin phototype (Fitzpatrick) ranged from I/II (71%) to V/VI (29%). Clinical diagnosis of the atypical eruption was difficult for three main reasons: early stage of rash with only few and small lesions, in most cases (50%) (Figure 1); in 28,5% of cases HZ arose on skin of color and the erythema was less clear (Figure 2); in 21,5% there was a diffuse non-dermatomal eruption in immunocompromised hosts. Dermoscopically, according to the existing literature [2-4],

white polyglobular structures were the most common features (100%), followed by meliceric crusts (100%), and erythematous background (71%).

Conclusions

In literature a total of 75 patients, irrespective of age and gender, with a clinical presentation suggestive of HZ were evaluated for dermoscopic features [2-4]. Erythematous background (increased vascularity) was the most common finding (100%), followed by round cloudy white polyglobular structures (grouped vesicles) 53%-80%, and central brown dots 50%-80% (Table 1).

Comparing the available data, one interesting finding arising from our study: the "Halo sign". It was an annular white/yellowish structure, that was present in the total of the retrospectively cases analyzed. "Halo sign" was due to the contrast between the yellowish/brownish crusted center of vesicular lesions and the red color of the erythematous background which create an annular pattern around every element of the skin rash. It has been previously only partially described by Narkhede et al and it could be a significant and easy method to recognize dermoscopic clue [2].

The role of dermoscopy for the early diagnosis of HZ has previously been reported, it facilitated an earlier diagnosis by 1.62 days [2]. Form our data analysis there were three clinical situations in which dermoscopy demonstrated its utility:

(1) early-stage lesions (2) skin of color (Phototypes V/VI) and (3) immunocompromised host [5,6]. Limited data are available but dermoscopy is a useful tool to allow an early diagnosis and antiviral treatment when clinical presentation is uncommon. Due to the lack of literature, these observations need further confirmation on larger series of patients.

References

- Patil A, Goldust M, Wollina U. Herpes zoster: A Review of Clinical Manifestations and Management. *Viruses*. 2022;14(2):192.
 DOI: 10.3390/v14020192. PMID: 35215786. PMCID: PMC8876683.
- Narkhede ND, Nikham B, Jamale V, Hussain A, Kale M. Evaluation of Dermoscopic Patterns of Vesiculobullous Disorders. *Indian J Dermatol.* 2021;66(4):445. DOI: 10.4103/ijd. IJD_294_20. PMID: 34759418. PMCID: PMC8530039.
- 3. Rao KMS, Gaikwad S, Dermoscopy in viral infections: An observational study. *IP Indian J Clin Exp Dermatol.* 2020;6(3): 261-267. DOI: 10.18231/j.ijced.2020.053.
- Nayak SS, Mehta HH, Gajjar PC, Nimbark VN. Dermoscopy of general dermatological conditions in Indian population: A descriptive study. Clin Dermatol Rev. 2017;1:41-51.
- Dayan RR, Peleg R. Herpes zoster typical and atypical presentations. *Postgrad Med.* 2017;129(6):567-571. DOI: 10.1080/00325481.2017.1335574. PMID: 28540752.
- 6. Lewis DJ, Schlichte MJ, Dao H Jr. Atypical disseminated herpes zoster: management guidelines in immunocompromised patients. *Cutis.* 2017;100(5):321;324;330. PMID: 29232422.

Table 1. Dermoscopic features of herpes zoster in literature references. The relevant literature was found by searching different databases: PubMed, Google Scholar. The following keywords alone or in combination were used: "Herpes", "Zoster", "Dermoscopy", "Viral", and "Infection". A wide review of the bibliography of each of the selected article was performed.

		Dermoscopic features, Percentage (%)								
References	Patients (N)	Erythematous background	Cloudy white poly- globular structures	Central brown dots	White halos	Grey to black dots	Erosions	Grayish structureless areas	White globules	Dermoscope employed
Narkhede et al [2]	50	100%	+++	50%	+++	50%	NR	20%	20-80%	DermLite DL 4 dermatoscope
Rao et al [3]	10	100%	80%	80%	NR	30%	20%	NR	NR	Handheld contact dermoscope, Derm Lite 4
Nayak et al [4]	15	+++	53%	53%	NR	NR	NR	NR	NR	Handheld pocket dermoscope Dermlite II Pro

NR = not reported; +++ = well represented.

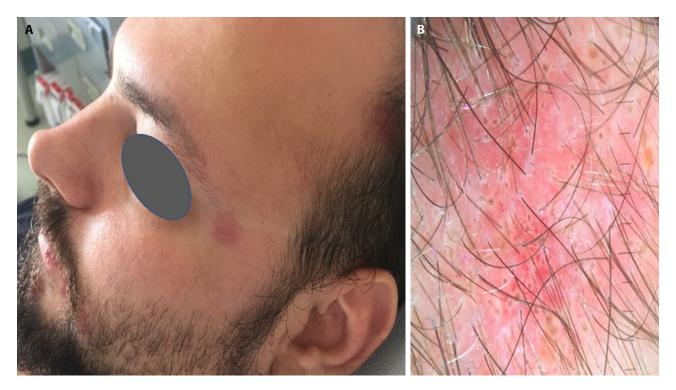

Figure 1. (A) Clinical image of herpes zoster involving left mandibular branch of trigeminal nerve. (B) Dermoscopy shows millimetric brownish crusts on white polyglobular structures and an erythematous background (Halo sign).

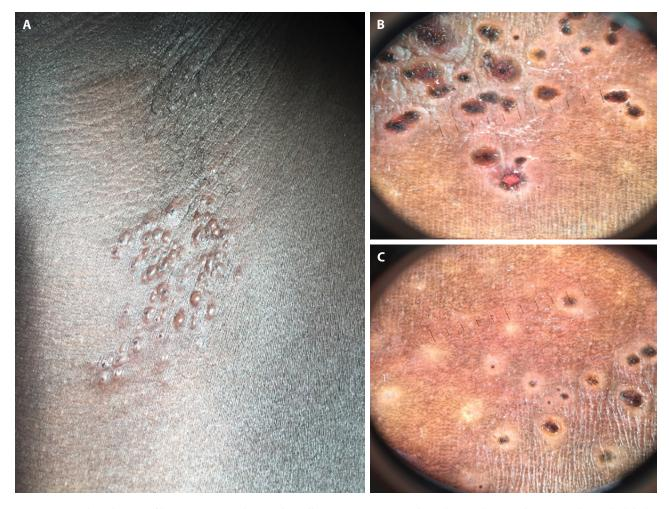

Figure 2. (A) Clinical image of herpes zoster involving right axilla. (B,C) Dermoscopy shows brownish crusts that cover white polyglobular structures on skin of color (Halo sign).