## **Dermoscopy of Diabetic Dermopathy**

Montserrat Navarro-Gilo<sup>1</sup>, Nuria Alberti-Masalleras<sup>2</sup>, Mercedes de Gea-Fernández<sup>1</sup>, Anna Domingo<sup>3</sup>, Marc Sagristà<sup>3</sup>

- 1 EAP, Pineda de mar, Spain
- 2 EAP, Tordera, Spain
- 3 Sant Jaume de Calella Hospital, Calella, Spain

Citation: Navarro-Gilo M, Alberti-Masalleras N, de Gea-Fernández M, Domingo A, Sagristà M. Dermoscopy of diabetic dermopathy. Dermatol Pract Concept. 2022;12(4):e2022185. DOI: https://doi.org/10.5826/dpc.1204a185

Accepted: March 23, 2022; Published: October 2022

Copyright: ©2022 Navarro-Gilo et al. This is an open-access article distributed under the terms of the Creative Commons Attribution-NonCommercial License (BY-NC-4.0), https://creativecommons.org/licenses/by-nc/4.0/, which permits unrestricted noncommercial use, distribution, and reproduction in any medium, provided the original authors and source are credited.

Funding: None.

Competing interests: None.

Authorship: All authors have contributed significantly to this publication.

Corresponding author: Marc Sagristà, Department of Dermatology and Venereology, Sant Jaume de Calella Hospital, C/Sant Jaume, 209-217. Calella, Spain. E-mail address: marc\_sagrista@yahoo.es

## Case presentation

A 43-year-old man presented with asymptomatic multiple, bilateral, small, brown macules on pretibial areas which had

been present for the last 3 years (Figure 1A). The patient was diagnosed with type 2 diabetes 18 years ago, with associated retinopathy and nephropathy.

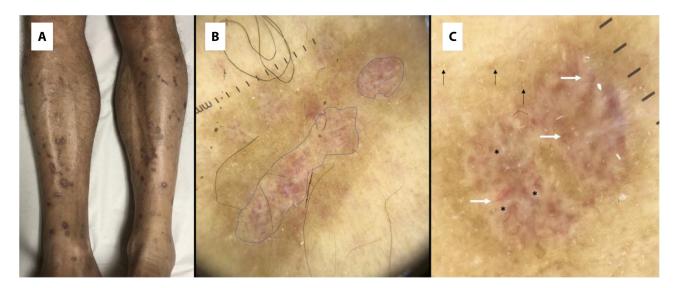

**Figure 1.** (A) Clinical picture. (B) Dermoscopic image shows two central areas (inside blue dotted-line) surrounded by an ill-defined brown peripheral rim. (C) High magnification dermoscopic image. "Ring-like" globular structures can be identified in the brown peripheral rim (black arrows). Fine scarcely branching linear vessels (white arrows) are separated by blurred grayish-white streaks (\*) which look like dusky Wickham striae.

Dermoscopic evaluation of the lesions revealed a distinctive pattern which was characterized by a one or multiple central area/s surrounded by an ill-defined brown peripheral rim (Figure 1B). "Ring-like" globular structures could be identified in the brown peripheral rim. Finally, central areas dermoscopically demonstrated several fine scarcely branching linear vessels separated by blurred greyish-white streaks which resembled dusky Wickham striae (Figure 1C).

The diagnosis of diabetic dermopathy was confirmed by histopathological assessment. These dermoscopic features show an excellent correlation with histologic findings [1,2]. Thus, the greyish-white color of the central area probably corresponds to increased collagen density and fibroblastic proliferation, and the fine branching vessels probably are telangiectasias in the papillary dermis underlying an atrophic epidermis. The brown peripheral rim can be explained by hemosiderin deposition in dermis and increased melanin of basal cells.

## Teaching point

Dermoscopic features of diabetic dermopathy (as described above) are different from other diseases that can also present with pretibial pigmented patches, such as early lesions of necrobiosis lipoidica, pigmented purpuric dermatosis or lichen planus.

## References

- 1. Morgan AJ, Schwartz RA. Diabetic dermopathy: A subtle sign with grave implications. *J Am Acad Dermatol*. 2008;58(3):447-451. DOI: 10.1016/j.jaad.2007.11.013. PMID: 18155320.
- Naik PP, Farrukh SN. Clinical Significance of Diabetic Dermatopathy. *Diabetes Metab Syndr Obes*. 2020;13: 4823-4827.
  DOI: 10.2147/DMSO.S286887. PMID: 33324080. PMCID: PMC7733392.