Aneurysmal Dermatofibroma After Varicose Vein Surgery

Pablo Villagrasa-Boli¹, Juan Monte-Serrano¹, Sara Martínez-Cisneros¹, Alejandro Martínez-García²

- 1 Dermatology Service, Lozano Blesa University Hospital, Zaragoza, Spain
- 2 Pathology Service, Lozano Blesa University Hospital, Zaragoza, Spain

Citation: Villagrasa-Boli P, Monte-Serrano J, Martínez-Cisneros S, Martínez-García A. Aneurysmal dermatofibroma after varicose vein surgery. *Dermatol Pract Concept.* 2022;12(4):e2022149. DOI: https://doi.org/10.5826/dpc.1204a149

Accepted: January 15, 2022; Published: October 2022

Copyright: ©2022 Villagrasa-Boli et al. This is an open-access article distributed under the terms of the Creative Commons Attribution-NonCommercial License (BY-NC-4.0), https://creativecommons.org/licenses/by-nc/4.0/, which permits unrestricted noncommercial use, distribution, and reproduction in any medium, provided the original authors and source are credited.

Funding: None.

Competing interests: None.

Authorship: All authors have contributed significantly to this publication.

Corresponding author: Pablo Villagrasa Boli, Dermatology Service, Lozano Blesa University Hospital. San Juan Bosco Avenue, 15, 50009, Zaragoza, Spain. E-mail: pablovillaboli@gmail.com

Case presentation

A 45-year-old man was referred to dermatology consultations for evaluation of a pigmented lesion on the left leg. The lesion appeared at the incision site of a varicose vein surgery performed one year prior.

Clinical examination revealed an indurated 12 mm brown plaque (Figure 1A). Dermoscopy showed at the center white network surrounded by bluish areas and a rainbow pattern, and at the periphery a homogeneous brown color (Figure 1B). Histopathological examination revealed blood-filled spaces with peripheral hemosiderin deposits, and a dense collagenous

stroma containing spindle cells (Figure 1C). Immunohistochemical tinctions for Factor XIIIa (Figure 1D) and for CD68 were positive, while human herpesvirus 8 was not detected.

Teaching point

Aneurysmatic dermatofibroma represents approximately 1.7% of all types of dermatofibromas [1]. Like any dermatofibroma, this subtype may appear after local trauma. Its clinical diagnosis can be difficult due to its resemblance to malignant tumors, such as Kaposi sarcoma, angiomatoid malignant fibrous histiocytoma and melanoma [2].

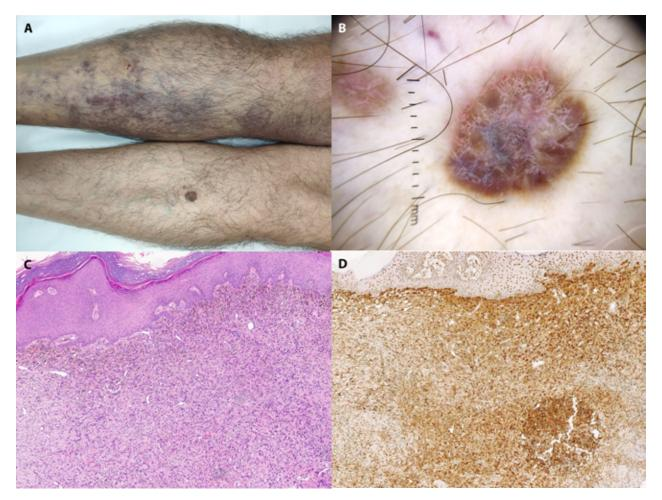

Figure 1. (A) Clinical examination of the lower limbs. The hematoma on the right leg is unrelated to the reason for consultation. (B) Multi-component dermoscopic pattern composed of central white stripes with rainbow areas, and a peripheral brown network. (C) Dense tumoral stroma with congested blood vessels; the epidermis shows basal layer hyperpigmentation, acanthosis and hyperkeratosis. (D) diffuse positivity for factor XIIIa throughout the tumor.

References

- Güngör Ş, Erdemir AT, Öztürk Sarı Ş, Büyükbabani N, Kocatürk E, Gürel MS. Aneurysmatic dermatofibroma with dermoscopic and reflectance confocal microscopic features. *J Eur Acad Dermatol Venereol*. 2016;30(5):880-883. DOI: 10.1111/jdv.13046. PMID: 25690844.
- Zaballos P, Llambrich A, Ara M, Olazarán Z, Malvehy J, Puig S. Dermoscopic findings of haemosiderotic and aneurysmal dermatofibroma: report of six patients. *Br J Dermatol*. 2006;154(2):244-250. DOI: 10.1111/j.1365-2133.2005.06844.x. PMID: 16433792.