Dermoscopy as a Supportive Tool to Differentiate Lichen Amyloidosus From Clinical Mimickers

Emilia N. Cohen Sabban¹, Enzo Errichetti², Horacio A. Cabo¹, Esteban Maronna³

- 1 Dermatology Department "Instituto de Investigaciones Médicas A. Lanari", University of Buenos Aires, Argentina
- 2 Institute of Dermatology, "Santa Maria della Misericordia" University Hospital, Udine, Italy
- 3 Histopathology Department, Hospital F.J. Muñiz, Buenos Aires, Argentina

Citation: Sabban ENC, Errichetti E, Cabo HA, Maronna E. Dermoscopy as a supportive tool to differentiate lichen amyloidosus from clinical mimickers. *Dermatol Pract Concept.* 2022;12(3):e2022133. DOI: https://doi.org/10.5826/dpc.1203a133

Accepted: December 2, 2021; Published: July 2022

Copyright: ©2022 Sabban et al. This is an open-access article distributed under the terms of the Creative Commons Attribution-NonCommercial License (BY-NC-4.0), https://creativecommons.org/licenses/by-nc/4.0/, which permits unrestricted noncommercial use, distribution, and reproduction in any medium, provided the original authors and source are credited.

Funding: None.

Competing interests: None.

Authorship: All authors have contributed significantly to this publication

Corresponding author: Emilia N. Cohen Sabban, Dermatology Department "Instituto de Investigaciones Médicas A. Lanari", University of Buenos Aires, Argentina, E-mail: emicohensabban@gmail.com

Case Presentation

A 52-year-old woman presented with a 5-year history of itchy hyperkeratotic brownish papules on the legs (Figure 1A) dermoscopically typified by central brown globules surrounded by a pigmented halo (Figure 1B). Histology showed compact ortho-hyperkeratosis, irregular acanthosis, and amorphous eosinophilic material in the upper dermis which displayed positive Congo red staining and a green fluorescence under polarized microscopy (Figure 1C), consistently with a diagnosis of lichen amyloidosis.

Teaching point

Dermoscopy may be of aid in recognizing lichen amyloidosis by showing a peculiar pigmentary pattern resulting from the presence of melanin granules within amyloid deposition in dermal papilla (central globule) and basal layer hyperpigmentation/dermal pigment incontinence (peripheral pigmentation) [1]. Indeed, such dermoscopic clues are different from those visible in similar conditions, ie, pretibial pruritic papular dermatitis (dotted/globular vessels over a pinkish-white background) (Figure 1D), lichen myxedematous (white structureless areas) (Figure 1E), and lichen planus (Wickham striae) (Figures 1F) [1,2].

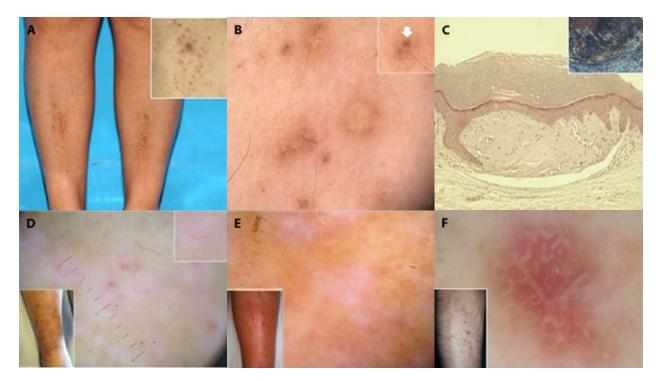

Figure 1. (A) Clinical examination shows hyperkeratotic brownish papules on the legs (better seen in the inset). (B) Dermoscopically characterized by central brown globules surrounded by a pigmented halo (magnification in the inset). (C) Histology (H&E; 100x) reveals compact orthohyperkeratosis, irregular acanthosis, and amorphous eosinophilic material in the upper dermis which is typified by a green fluorescence under polarized microscopy (inset). (D-F) Dermoscopic features of the main clinical mimickers of lichen amyloidosus, namely, pretibial pruritic papular dermatitis (dotted vessels over a pinkish-white background – magnification in the upper right inset) (D), lichen myxedematous (white structureless areas) (E), and lichen planus (Wickham striae) (F).

References

- Errichetti E, Lallas A. Other infiltrative conditions. In: Lallas A, Errichetti E, Ioannides D, eds. *Dermoscopy in General Dermatology*. 1st ed. Boca Raton, FL: CRC Press; 2018:2-46.
- Errichetti E, Stinco G. Dermoscopy for improving the diagnosis of pretibial pruritic papular dermatitis. *Australas J Dermatol.* 2018;59(1):e74-e75. DOI: 10.1111/ajd.12610. PMID: 28636138.