# Follicular Becker Nevus: an Unusual Clinical and Dermoscopic Manifestation

Li-wen Zhang<sup>1</sup>, Xue Shen<sup>1</sup>, Lei Xu<sup>1</sup>, Hai-peng Shi<sup>2</sup>, Tao Chen<sup>1</sup>

1 Department of Dermatovenereology, Chengdu Second People's Hospital, Chengdu, Sichuan, China

2 Department of Pathology, Chengdu Second People's Hospital, Chengdu, Sichuan, China

Key words: Becker nevus, follicular, dermoscopy, papule

Citation: Zhang L, Shen X, Xu L, Shi H, Chen T. Follicular Becker's nevus: an unusual clinical and dermoscopic manifestation. *Dermatol Pract Concept.* 2022;12(2):e2022074. DOI: https://doi.org/10.5826/dpc.1202a74

Accepted: September 8, 2021; Published: April 2022

Copyright: ©2022 Zhang et al. This is an open-access article distributed under the terms of the Creative Commons Attribution-NonCommercial License (BY-NC-4.0), https://creativecommons.org/licenses/by-nc/4.0/, which permits unrestricted noncommercial use, distribution, and reproduction in any medium, provided the original authors and source are credited.

Funding: None.

Competing interests: None.

Authorship: All authors have contributed significantly to this publication.

Corresponding author: Tao Chen, Department of Dermatovenereology, Chengdu Second People's Hospital, 165 Caoshi Street, Chengdu 610017, Sichuan, China. E-mail: 13980427003@163.com

## Introduction

Becker nevus (BN) is characterized by a unilateral, hairy, pigmented macule usually involving the chest or scapular region. We hereby reported a specific case of follicular BN presenting follicular macules and maculopapules, and described its dermoscopic manifestation.

#### Case Presentation

A 20-year-old female presented with a 12-year history of multiple clustered asymptomatic brown macules and maculo-papules affecting the inside of the left upper arm (Figure 1A). The pigmented lesions gradually increased in the initial phase and then stabilized. No other accompanied systemic abnormality was found. Familiar and medical histories were unremarkable. The dermoscopy revealed multiple brown round perifollicular macules with thicker hairs in the follicles (Figure 1B). The histopathological examination showed hyperkeratosis, acanthosis, and darkly pigmented basal cell layer (Figure 1C). A diagnosis of follicular BN was made.

#### Discussion

BN, also called pigmented hairy epidermal nevus, is characterized by a unilateral, hairy, pigmented macule usually involving the upper chest or the scapular region, a few cases present multiple or bilateral. The pathogenesis is still unclear. The plausible explanations for BN include mosaicism and an androgen-dependent lesion [1]. BN has male predilection, with a 2:1 to 5:1 predominance of men over women [1]. BN commonly appears during adolescence and some cases are congenital. The lesions usually present as an asymptomatic well-demarcated, irregular, brown macule with a geographic or block-like configuration. However, Manchanda et al first reported an unusual clinical manifestation of BN in 2020, which presented follicular lesions [2]. They speculated that some BN might begin from perifollicular lesions and follicular epithelium might hold a significant role in the etiopathogenesis. The mechanism of follicular BN and the pathogenesis of BN remain to be further studied.

BN usually do not require treatment, and some potential therapeutic options were taken due to cosmetic requirement,

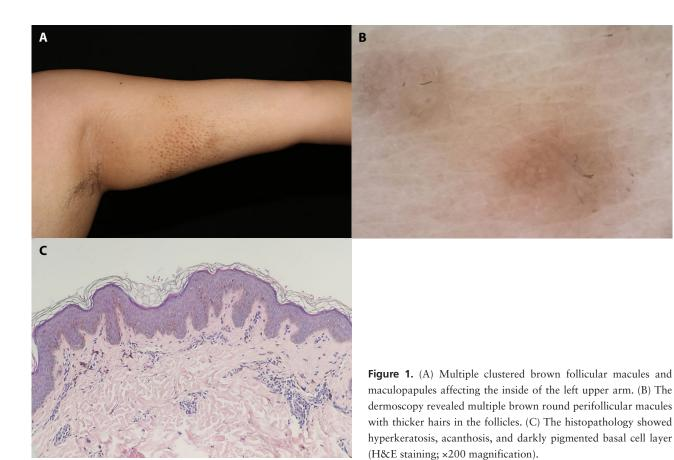

including electrolysis, waxing, makeup, laser treatment, and topical therapy. Currently, no consensus has yet been reached in the literature regarding which treatment is preferred and success with each treatment varies widely.

## **Conclusions**

Follicular BN is an unusual clinical variant. The dermatologist should be aware of the unusual clinical manifestation of BN, which could permit to quickly solve the clinical doubts and reassure the patient.

# References

- Danarti R, Konig A, Salhi A, Bittar M, Happle R. Becker's nevus syndrome revisited. *J Am Acad Dermatol.* 2004;51(6):965-969. DOI: 10.1016/j.jaad.2004.06.036. PMID: 15583590.
- Manchanda Y, Khaitan BK, Ramam M, Das S, Al-Mutairi N. Follicular Becker's Nevus: A New Clinical Variant. *Indian J Dermatol.* 2020;65(2):130-132. DOI: 10.4103/ijd.IJD\_476\_18. PMID: 32180599. PMCID: PMC7059461.