Ring Pressure Sign: When Long Lasting Dermoscopic Observation Leads the Decision

Vincenzo Piccolo, Teresa Russo, Giuseppe Argenziano

Dermatology Unit, University of Campania "Luigi Vanvitelli", Naples, Italy.

Key words: ring pressure sign, dermoscopy, dermatoscopy, melanoma, mole check

Citation: Piccolo V, Russo T, Argenziano G. Ring pressure sign: when long lasting dermoscopic observation leads the decision. *Dermatol Pract Concept.* 2021;11(4): e2021125. DOI: https://doi.org/10.5826/dpc.1104a125

Accepted: May 8, 2021; Published: September 2021

Copyright: ©2021 Piccolo et al. This is an open-access article distributed under the terms of the Creative Commons Attribution License BY-NC-4.0, which permits unrestricted noncommercial use, distribution, and reproduction in any medium, provided the original authors and source are credited.

Funding: None.

Competing interests: None.

Authorship: All authors have contributed significantly to this publication.

Corresponding author: Vincenzo Piccolo, MD, Dermatology Unit, University of Campania "Luigi Vanvitelli", Naples, Italy. Email: piccolo. vincenzo@gmail.com

Dermoscopy is an indispensable tool for early detection of skin cancer. Beyond that, its widespread use can be attributed to the fact that dermoscopy is not time consuming. Indeed, experienced dermoscopists take less than 1 second to analyze each of their patients' lesions through a handheld dermoscope. This is possible due to prompt ('gestalt') cerebral recognition of the overall appearance of the lesion, as benign or suspicious, which does not require a detailed pattern analysis. The so-called "blink" approach allows for a rapid check of most lesions, although some cases require more time to be diagnosed and a "think" approach is necessary to take a decision [1,2]. Indeed, there are cases in which the dermoscopist occasionally stops and

takes time to examine a single lesion, sometimes requiring up to one minute of examination. In cases that require longer observation times, when using a contact dermoscope, a ring might appear around the observed lesion. This is due to the dermoscope pressure exerted on the patient's skin (Figures 1 and 2).

While clear-cut benign or malignant lesions do not require long time to be detected, doubtful lesions are responsible for the appearance of the so-called "ring pressure sign", which in most cases leads to excision. This sign is probably due to our inability to promptly categorize the lesion as benign or malignant; while not an absolute sign, it may be considered a good indicator for the dermoscopist's suspicion.

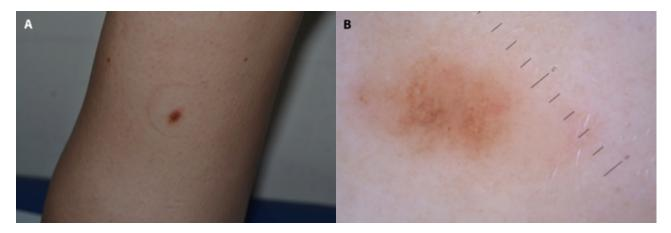

Figure 1. (A) A ring caused by pressure due to the long observation through contact dermoscopy is seen in this young female with this not clear cut malignant lesion. Histology showed melanoma in situ. (B) Dermoscopy showed in the context of light brown background a delicate irregular network.

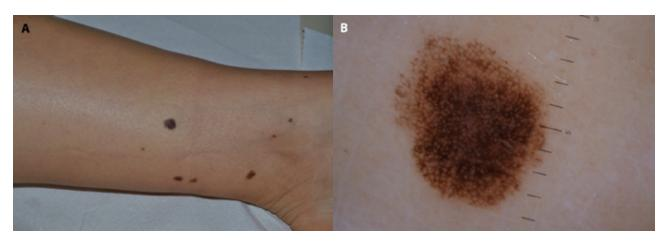

Figure 2. (A) "Ring pressure sign" determined by prolonged pressure of contact dermoscope in a 23-year-old woman, whose lesion was excised and melanoma in situ was diagnosed at histology. (B) Pigmented network with sharp demarcation at periphery, that showed irregularity concerning thickness at dermoscopy.

References

- 1. Blum A, Argenziano G. Metaphoric and descriptive terminology in dermoscopy: Combine "blink" with "think". *Dermatol Pract Concept.* 2015;5(3):23. DOI: 10.5826/dpc.0503a05.
- 2. Russo T, Piccolo V, Lallas A, Giacomel J, Moscarella E, Alfano R, Argenziano G. Dermoscopy of Malignant Skin Tumours: What's New? *Dermatology*. 2017;233(1):64-73. DOI: 10.1159/000472253.