# Spitz Nevus of the Vulva: a Very Rare Presentation of the Genital Region

Mario Vaccaro<sup>1</sup>, Marialorena Coppola<sup>1</sup>, Maria Lentini<sup>2</sup>, Francesco Borgia<sup>1</sup>, Elvira Moscarella<sup>3</sup>, Giuseppe Argenziano<sup>3</sup>

- <sup>1</sup>Department of Clinical and Experimental Medicine, Dermatology, University of Messina, Messina, Italy
- <sup>2</sup> Department of Human Pathology in Adult and Developmental Age, University of Messina, Messina, Italy

Key words: Spitz nevus, vulva, dermoscopy, melanoma

Citation: Vaccaro M, Coppola M, Lentini M, Borgia F, Moscarella E, Argenziano G. Spitz nevus of the vulva: a very rare presentation of the genital region. *Dermatol Pract Concept.* 2022;12(2):e2022050. DOI: https://doi.org/10.5826/dpc.1202a50

Accepted: August 8, 2021; Published: April 2022

Copyright: ©2022 Vaccaro et al. This is an open-access article distributed under the terms of the Creative Commons Attribution-NonCommercial License (BY-NC-4.0), https://creativecommons.org/licenses/by-nc/4.0/, which permits unrestricted noncommercial use, distribution, and reproduction in any medium, provided the original authors and source are credited.

Funding: None.

Competing interests: None.

Authorship: All authors have contributed significantly to this publication

Corresponding author: Mario Vaccaro, Department of Clinical and Experimental Medicine, - Dermatology-University of Messina, Messina, Italy. Via C. Valeria, Gazzi. 98125 Messina, Italy. E-mail:vaccaro@unime.it

## Introduction

Spitz nevi of special sites, such as the vulva, appear rare and can pose a challenge as they may display worrisome clinical-dermoscopic or histopathological features [1-4]. Here we clinically, dermoscopically and histopathologically describe an extremely rare case of Spitz nevus occurring on the vulva of a 47-year-old woman.

### Case Presentation

A healthy 47-year-old Italian woman presented with a 2-month history of a rapidly growing lesion on the outer surface of the left labium majus of the genitalia, without pain, pruritus or hemorrhage. Physical examination showed an asymmetric, dark-brown papule, 9 mm in diameter, well circumscribed (Figure 1A). No inguinal lymphadenopathy was revealed. Dermoscopy showed an asymmetric melanocytic lesion with a basically cobblestone pattern, a diffuse blackish pigmentation

with grayish shades and large brown-black globules, widely spaced and arranged asymmetrically (Figure 1B). An excision biopsy was made, and histological examination revealed a compound Spitz nevus, characterized by a proliferation of pigmented and epithelioid melanocytes, with no mitoses or atypical features, arranged in dermal nests and partially aligned at the dermo-epidermal junction. Melanocytes showed vesicular nuclei, small nucleoli and a homogeneous cytoplasm with many melanin granules. Mild perilesional lymphocytic infiltration was observed (Figure 2, A\_C). Given the peculiar area, recent onset, rapid growth and dermoscopic features, the lesion was completely removed with clear surgical margins, and no recurrence was observed in the 6 months after the excision.

#### Discussion

Melanocytic lesions of the female genital area are estimated to occur in 10% to 12% of women and arise mainly in the vulva. These lesions, commonly detected during routine

<sup>&</sup>lt;sup>3</sup> Unit of Dermatology, Luigi Vanvitelli University of Campania, Naples, Italy

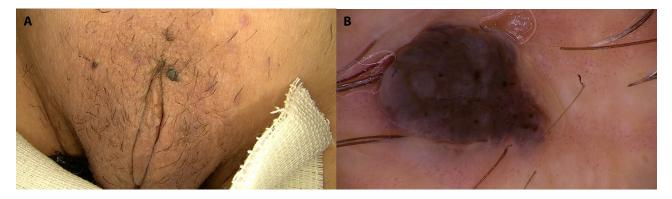

Figure 1. Spitz nevus of the vulva. (A) Clinical features. (B) Dermoscopic features.

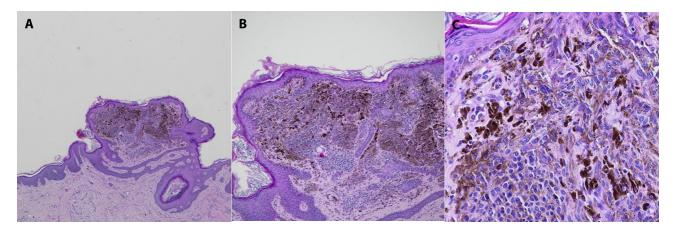

**Figure 2.** (A) Pigmented melanocytic proliferation expanding superficial dermis with mild epidermal hyperplasia (H%E, scanning magnification x10). (B) Proliferation of pigmented and epithelioid melanocytes arranged in dermal nests and partially aligned at the dermo-epidermal junction (H&E, scanning magnification x20). (C) Melanocytes with vesicular nuclei, small nucleoli and a homogeneous cytoplasm with many melanin granules (H&E, scanning magnification x40).

dermatologic or gynecologic examination, include melanocytic nevi, melanosis, Spitz nevi, atypical melanocytic nevi of the genital type, dysplastic nevi and melanomas [4]. Spitz nevi of the vulva are very rare, with only a few cases described in the literature. . Polat et al. described a case of an 11-year-old girl with a Spitz nevus on the inner surface of the labium majus of the genitalia [5]. In another retrospective study about the clinical and dermoscopic characteristics of genital melanocytic nevi in children, 2more cases of Spitz nevi on the labia majora have been reported [6]. In adult patients spitzoid lesions may pose diagnostic difficulties as melanoma may mimic Spitz nevi from a morphological point of view. Melanoma is the second most common malignancy of the vulva after squamous cell carcinoma. It generally affects postmenopausal women, with a peak incidence in the sixth and seventh decades of life, but can also affect younger women [4]. Primary vulvar melanoma most frequently develops on the labia majora, followed by the labia minora and clitoral hood. Roughly half of vulvar melanomas arise on glabrous (mucosal) skin, 38% at the hairy-glabrous skin junction, and 13% on hairy skin of the external genitalia [6].

## Conclusions

In presence of new onset pigmented papules or nodules in the genital area of women, melanoma should be included in the differential diagnosis and especially in those older than 50 years, histological examination should be performed to rule out melanoma. In this report, given the peculiar area, recent onset, rapid growth and dermoscopic features, surgical excision was warranted. Our case highlights the importance of assessing the genital region during routine skin cancer screening examination, with particular attention about any new or changing lesions.

## References

- Vaccaro M, Borgia F, Cannavò SP. Dermoscopy of pigmented variant of acral Spitz nevus. *J Am Acad Dermatol.* 2015;72(1 Suppl):S11-S12. DOI: 10.1016/j.jaad.2014.03.036.PMID: 25500025.
- Vaccaro M, Romeo U, Romeo C, Lentini M. Spitz Nevus: A Rare Lesion of the OralCavity. Pediatr Dermatol. 2016;33(2):e154-e155. DOI: 10.1111/pde.12785.PMID: 27001333.

- 3. Vaccaro M, Marafioti I, Giuffrida R, Borgia F, Zalaudek I.Clinical and dermoscopic characterization of pediatric Spitz nevi of the ear. *Pediatr Dermatol.* 2021;38(4):895-898. DOI: 10.1111/pde.14616..PMID: 34152025.
- Ferrari A, Zalaudek I, Argenziano G, et al. Dermoscopy of pigmented lesions of the vulva: a retrospective morphological study. Dermatology. 2011;222:157-166.DOI: 10.1159/000323409. PMID: 21311169
- 5. Polat M, Topcuoglu MA, Tahtaci Y, Hapa A, Yilmaz F. Spitz nevus of the genital mucosa. *Indian J Dermatol VenereolLeprol*. 2009;75(2):167-169. DOI: 10.4103/0378-6323.48663.
- 6. Murzaku EC, Penn LA, Hale CS, Pomeranz MK, Polsky D. Vulvar nevi, melanosis, and melanoma: an epidemiologic, clinical, and histopathologic review. *J Am Acad Dermatol.* 2014;71(6):1241-1249. DOI: 10.1016/j.jaad.2014.08.019. PMID: 25267379.