

Unilateral Nevoid Telangiectasia After Pregnancy

Astrid Herzum¹, Claudia Micalizzi¹, Aurora Parodi¹

1 Department of Dermatology, Di.S.Sal., University of Genoa, San Martino Polyclinic Hospital IRCCS, Genoa, Italy

Citation: Herzum A, Micalizzi C, Parodi A. Unilateral nevoid telangiectasia after pregnancy. *Dermatol Pract Concept.* 2021; 11(4):e2021119. DOI: https://doi.org/10.5826/dpc.1104a119

Accepted: March 14, 2021; Published: October, 2021

Copyright: ©2021 Herzum et al. This is an open-access article distributed under the terms of the Creative Commons Attribution License BY-NC-4.0, which permits unrestricted noncommercial use, distribution, and reproduction in any medium, provided the original authors and source are credited.

Funding: None.

Competing interests: None.

Authorship: All authors have contributed significantly to this publication.

Corresponding author: Astrid Herzum, MD, Department of Dermatology, Di.S.Sal., University of Genoa, San Martino Polyclinic Hospital IRCCS, Largo Rosanna Benzi 10, 16132 Genoa, Italy. Email: astridherzum@yahoo.it

Case Presentation

A 40-year-old woman presented to the dermatology clinic after pregnancy for new-onset of asymptomatic patches of superficial telangiectasia, partially blanchable, mostly arranged unilaterally on the right side of her upper body, including neck, shoulder, and arm. Lesions also involved bilaterally the cervical dermatomes on the chest (Figure 1A). Dermoscopy showed ectatic, tortuous, and thin capillaries (Figure 1B). Diagnosis of unilateral nevoid telangiectasia (UNT) was made upon clinical and dermoscopic findings.

Teaching Point

UNT is a rare, nevertheless underdiagnosed, and underreported capillary malformation, associated with increased estrogen levels [1]. It may have a striking appearance, but patients should be reassured about the benignity of the condition [2].

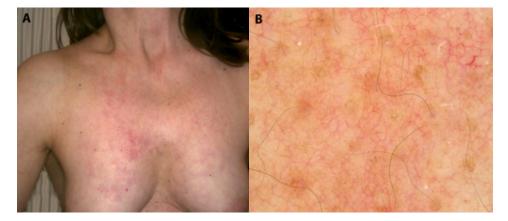

Figure 1.(A) Patches of superficial telangiectasia involving the chest bilaterally. (B) Dermoscopic image of ectatic, tortuous, and thin capillaries.

References

- Claudia M, Astrid H, Cozzani E, et al. Unilateral nevoid telangiectasia: a rare and underdiagnosed skin disease. *Eur J Dermatol.* 2020;30(5):601-602. DOI: 10.1684/ejd.2020.3867. PMID: 33185531.
- Tanglertsampan C, Chanthothai J, Phichawong T. Unilateral nevoid telangiectasia: case report and proposal for new classification system. *Int J Dermatol.* 2015; 52:608-10. DOI: 10.1111/j.1365-4632.2011.05279.x. PMID: 23590376