DEVELOPMENTAL STUDY OF THE OLFACTORY BULB IN RABBITS Oryctolagus cuniculus

Ali Faris Reshag¹

Shaker Muhmood Mirhish

Dept. of Veterinary anatomy, histology and embryology, College of Vet. Med., University of Baghdad/Baghdad-Iraq.

¹Corresponding author: dr0ali1961@gmail.com

ABSTRACT

This study was conducted to investigate the development of olfactory bulb (OB) in indigenous rabbit. A total of 40 healthy rabbits were divided into two groups according to their ages, the first group involved the prenatal stages, while the second group involved the post natal ages. All specimens for this study processed by the routine paraffin method and stained with H and E stain. The light microscopy examination revealed that, At 20 day old fetuses the olfactory bulb consisted of two layers. The marginal zone formed of axons of the olfactory sensory neurons and the ensheathing progenitors cells surrounded amass of cells. At 28 day of gestation and one day postnatal, the olfactory bulb consisted of three layers, olfactory nerve layer, mitral cell layer, and granule cell layer and at (7-14) day old pups glomeruli appeared as spherical structure surrounded by periglomerular cells and the glomerular layer was clearly distinguished. The mitral cell layer appeared as cellular zone. 21 days old pups. The six layers of olfactory bulb was clearly appeared (olfactory nerve layer, glomerular layer, external plexiform layer, mitral cell layer, internal plexiform layer, and granule cell layer). At 30 day age pups the histological structure of the olfactory bulb was completely developed.

Key words: Development, olfactory bulb, rabbit pups.

INTRODUCTION

The olfactory bulb is laminal structure located at the most rostral region of brain protected by cribriform plat. It is part of limbic system, embryologically originated from the prosnencephalon. It consists of two types of neurons involve the mitral and tufted cells which considered as the principal neurons beside the granule cells and short axons cells which considered as intrinsic neurons. The olfactory bulb involved in the following function: Detection of odors, Discrimination between odors, Filtering out many back ground odors and Permitting higher brain areas involved in modify the odor detection and discrimination. The olfactory bulb is a path way to transduction of odor to the brain via the tract of olfactory bulb (Butter and Hodos, 2005; Benignus and

Prah, 1982; Afifi and Bergman, 1986). The sense of smell in animals is depended on the size and function of olfactory bulb, which is developed with age (Stephan, 1983; Buschhuter *et al.*, 2008; Kavio and Jameela, 2011). The processing of different odor and cues occur through olfactory bulb to hypothalamus, hippocampus and other part of brain. The olfaction controlling animals behavior in feeding, mating, maternal relation (Hardy *et al.*, 2005; Lin *et al.*, 2005; Sanchez-Andrad and Kendrick, 2009).

MATERIALS AND METHODS

The study involved ten (20, 28) day old, the age of fetuses detected by measured of crown-ramp length by digital caliber according to (Mc Laughlin and Chiasson, 1999). The group of postnatal ages was divided into six subgroups, each group involved five pups, according to their ages as following, one day old (P1), one week (P7) two weeks (P14), three weeks (P21), four weeks (P30) and eight weeks (P60). The animals of post natal group were sacrificed by over dose intra muscular injection of Ketamine 15 mg BW⁻¹, and 5 mg BW⁻¹ Xylazine. The lower jaw, skin, muscles and the skull bones were cut and removed. The olfactory bulb fixed by using 15% formalin solution and 2 grams of ammonium bromide for at least 48 hours. All specimens processed upgrading with ethanol alcohol for paraffin section examination, then sectioned serially in frontal plane at 7 μm. The prepared sections were stained with Hematoxylin and Eosin according to Luna (1968).

RESULTS AND DISCUSSION

The current study revealed that the six layers of olfactory bulb showed several changes in their histological structure according to different ages included the following: Olfactory nerve layer (ONL): Fetus at 20 day of gestation period: This layer consisted of the axons which originated from the olfactory sensory neurons, these axons were grew and migrated with ensheathing progenitor cells through the mesenchymal tissue (Fig. 1). The axons penetrated and inter the developing olfactory bulb and forming marginal zone which later developed into the definitive olfactory nerve layer of olfactory bulb, Fig. 1. These findings agree with the results of Graziadie *et al.*, (1980) and Doneett (1989) in mice and with Treloar *et al.*, (1999). This result suggest that, the growth and migration of the axons of olfactory sensory neurons toward the developing olfactory bulb were under the effects of many growth factors, these factors include the factors release from the ensheathing glial cells, mesenchymal tissue and the factors release from olfactory bulb (Runyan and Phelps, 2009; Trcloar *et al.*, 2010). Fetus at 28 day of gestation—One day old pup: The

olfactory nerve layer appeared as regular mass of axons and glial cells which surrounded the cellular population of developing olfactory bulb which consisted mainly of an mature mitral and tufted cells (Fig. 2). At 7 days old pup: This layer appeared more regular and their axons were clearly identified and presented many of glial cells (Fig. 3). The present result compatible with the results of Qin-guo et al., (2008). The olfactory nerve layer play a role in transduction the impulses which detected by the olfactory sensory neurons to the olfactory bulb (Benignus and Prah, 1982; Afifi and Bergman, 1986). Glomerular Layer (GL). Fetus at 20 day of gestation – one day old pup day: the glomerular layer was not distinguished and there were no individual glomeruli (Fig. 1). This observation was similar with result of Greer et al., (1982) in rat pups during sucklines period, and with result of Schneider et al., (2009) in the fetuse and neonate of tammar wallaby. At this age the axons of the olfactory sensory neurons made up the synapses with dendrites of mitral and tufted cells without forming the typical individual glomeruli (Treloar et al., 1999). At 7 day old pup: The individual glomerulus appeared as small spherical densely stained structure and wasn't completely surrounded by the periglomerular and glial cells (Fig. 3). At 14 day pup: The individual glomerulus was clearly distinguished, and appeared completely surrounded by round periglomerular cells of dark nucleus, and glial cells (Fig. 3). These results were corresponding with the results of Price and Powell (1970); Jeune and Jourdan (1991) and with result of Meisami and Sendero (1993); Willey (2004). At 21-30 days pup: The glomerular layer was very clearly distinguished and individual glomeruli were closely surrounded by the periglomerular and glial cells (Fig. 5 "a and b"). The present result shows that at P 30 days the glomerular layer appeared similar to that of adult. These results parallel result of Greer (1982); McLLean and Shipley (1987); Kathleen and Christina (2002). The olfaction information can be converged the olfactory impulse and conducted it to reach the mitral - tufted cells and periglomerular cells. The axons of the olfactory sensory neurons synapses with the dendrites of mitral and tufted cells and the periglomerular cells and short axons cells forming the individual glomeruli (Kosaka and Kosaka, 2005). The glomeruli with the olfactory nerve axons and the mitraltufted dendrites forming functional unit, which distributed to form the odor map. Each individual glomeruli respond to specific odor molecule detected by specific olfactory sensory neurons, these specific glomeruli of olfactory bulb helping the brain to understand the odor stimulance, these opinion agree with results of Mori et al., (2006) and Lin et al., (2006). External plexiform layer and the internal plexiform layers (EPL) (IPL). Fetus at 20 day of gestation: The external and internal plexiform layers were absent at this age (Fig. 1). Fetus at 28 day of gestation-one day old pup: The development of two layers could not be distinguished because the mitral cells was diffused (Fig. 2). These observation supported with the results of Green *et al.*, (1982) in rat, Schneider *et al.*, (2009) in tamor Wallaby and Yokosuka *et al.*, (2011) in rat and Crow.

At 7 day old pup: The layers began to be noticed (Fig. 3). At 14 day old pup: The two layers were clearly distinguished where the mitral cell layer separated between them. The external plexiform layer consisted of few granule cells which appeared small rounded with dark stained nucleus and fusiform mitral cells of different sizes and pale stained nucleus (Fig. 4). At 21 day old pup: The two layers were taken the form of adult pattern (Fig. 5 a). These results confirmed to the finding of Creer et al., (1982) in rat and Qin-guo et al., (2008) in dog, and Young and Less (1999). Mitral cell layer (MCL), Fetus at 20 day of gestation: The development of mitral and tufted cells was not organized into layers, and appeared as mass of non-differentiated immature cells (Fig. 1). This observation confirmed the results of Hinds (1968); Hinds and Ruffett (1973); Baye (1983); Bergmann et al., (1993) and Winpenny et al., (2011). The development and maintenance of the mitral cells and tufted cells affected by the arrival of olfactory nerve axons and it's contact with developing olfactory bulb (Couperleo and Brunjes, 2003). Fetus 28 day of gestation-one day old pup: The mitral and tufted cells appeared diffused forming cellular band consisted of many cell layers. The mitral and tufted cells (large cells) in developing olfactory bulb originated and differentiated earlier before the interneuron (small cells) (Fig. 2). At 7 day old pup: The mitral and tufted cells formed an identitive band between the external and internal plexiform layers (Fig. 3). At 14 day old pup: the mitral cells layer consisted mainly of large pyramidal cells contained large and round pale nucleus, and few oval or fusiform tufted cells which were smaller than mitral cell. Small round with dark nucleus granule cells were noticed in the margin of the layer (Fig. 6). These finding agree with Greer et al., (1982), Schneider et al., (2009) and Yokoswka et al., (2011). At 21 day old pup: The mitral cells body arranged into 1-2 cells layers. The granule cells aggregated at the margin of the mitral layer and intermingling with its cells. The tufted cells were clearly present. (Rosselli- Austin and Altman, 1979; Royet et al., 1998). At 30 day old pup: The Mitral cells were similar to that of adult and no important changes were noticed. This result agree with results of Greer et al., (1982) and Qin – guo et al., (2008). The relationship between mitral-tufted cells and the periglomerular cells is dendrodendritic synapses formed between this opinion is explained by Kasaka and Kosaka (2005). The secondary lateral dendrites of mitral and tufted cells form dendrodendritic synapses with granule cells in the external plexiform layer this agree with result which mentioned by Price and Pwell (1970). The axons of the mitral and tufted cells extended through the lateral olfactory tract to reach different regions in the brain this mentioned by many authors like the Afifi and Borgmeans (1986); Seveg (1999); Mast and Griff (2005); Nagayama et al., (2010). The Mitral and tufted cells different in their sizes, but both have similar function (Christie et al., 2001). The mitral and tufted cells when stimulated by axon of olfactory sensory neurons which release glutamate that act as neurotransmitters causes stimulation to the periglomerular and granule cells, Ayluin et al., (2005) and Eyre et al., (2009). Granule cell layer (GCL) Fetus at 20 day of gestation: the granule cell layer was absent (Fig. 42). This finding agree with the result of Baye (1983) and Bergmann et al., (1993) and Winpenny (2011), they revealed that the interneuron are three cells (periglomerular cells, short axons cells and granule cells), these proregenerated at late prenatal and postnatal from the subventricular zone of proencephalon (Wang et al., 2005). The interneuron continuous in neurogenesis even in adult life of animal, the same results observed by Baye (1983); Mayoshi et al., (2009). Fetus at 28 day of gestationone day old pup: This layer was occupied by granule cells which scattered and diffused within layer spaces (Fig. 2). At 7 day old pup: the granule cells began to cluster with each other (Fig. 3) Its width was 517 µm. At 14-21 day old pups: The granule cells clusters to form nest of cells arranged centrifugally (Fig. 4 and 5 a). At 30-60 day old pups. There were no important histological changes (Fig. 8). The development sequence of the granule cells layer was proved the finding of Greer et al., (1982) and Kathleen and Christina (2002) in rat and Qin-guo et al., (2008) in dog, and Schneider et al., (2009) in Tammar Wallaby. The clustering of the granule cells was very important for cells, performance and response to the same impulses and participates in inhabitation and odor discrimination. The results go with the results of Reyha et al., (1991); Gheusi et al., (2000). The present result suggests that, the mechanism of neurogenesis of new granule cells due to the effects of new odor stimulants and its migration to the olfactory bulb by mechanism similar to that of lymphocyte by the lymphatic system when new irritant or antigen. This opinion supported by result of Dong et al., 2007; Heinbockel et al., 2007; Laaris et al., 2007). The results of this study showed that the width of olfactory bulb layers and the diameters of glomeruli of glomerular layer were increased with age (Rossell-Asustin and Altman, 1979; Geune and Gordan, 1991; Mesami and Sendera, 1993; Qin-gou, 2009; Kilkash *et al.*, 2010). The structural organization of olfactory bulb and the mature lamination reach the adult pattern at P 30 (Graziadei and Graziadei, 1980; McLen and Shipley, 1987; Mesami and Sendera, 1993; Gordan, 1991; Youn and Lee, 1994 and Kathleen and Christina, 2002).

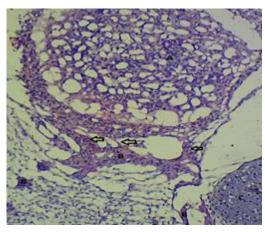

Figure 1. Histological section of OB. (E. 20) shows: (A) Neuroblast. (B) Nerve fibers. (C) Hyaline cartilage. (Arrows show penetrations of nerve fiber to olfactory N L. (H and E x 100)

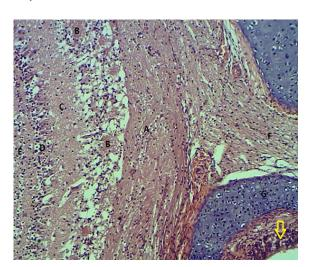

Figure 3. Histological section of OB. (P7) shows: (A) ONL (B) Glomeruli of GL. (C) EPL. (D) Band of mitral cells. (E) IPL. (F) Projected nerve from olfactory epithelium toward olfactory bulb. (G) Cribriform plate. Arrow shows olfactory epithelium (H and E x 100)

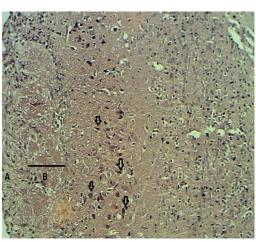

Figure 2. Histological section of Olfactory bulb (E28-P1) day shows: (A) olfactory nerve layer. (B) Non differentiated G L. Arrows show diffused cells. (H and E x 40)

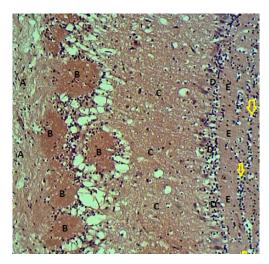

Figure 4. Histological section of Olfactory bulb (P14) days shows:
(A) ONL. (B) Glomeruli of GL. (C) EPL. (D) Mitral cells layer (E) IPL. (F) GCL. aggregation of granule cells (Arrows head) (H and E x 200)

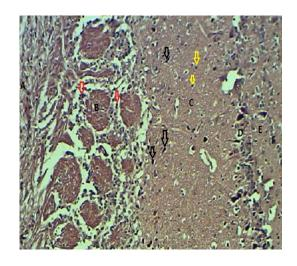

Figure 5 a. Histological section of OB (21-30) day shows: (A) ONL. (B) Glomeruli of GL. (C) EPL (D) MCL (E) IPL (F) GCL(Black arrow shows tufted cells, granule cells (yellow arrow), periglomerular (red arrow) (H and E x 200)

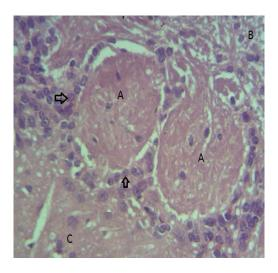

Figure 5 b. Histological section of GL (30-60) day shows: (A) Individual glomerulus. (B) ONL (C) EPL. (Arrows show periglomerular cells. (H and E x 400)

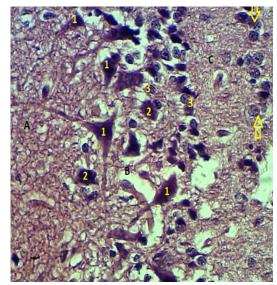

Figure 6. Histological section of mitral cells layer (14 day): (A) EPL (B) MCL. (C) IPL. (1) Mitral cells. (2) Tufted cells. (3) Granule cells. GCL (Arrows showed). (H and E x 400)

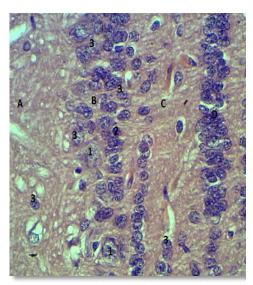

Figure 7. Histological section of MCL (30-60) day old pup shows: (A) EPL (B) MCL. (C) IPL. (1) Mitral cells. (2) Tufted cells. (3) Granule cells. (D) Granule cells layer. (H and E x 400)

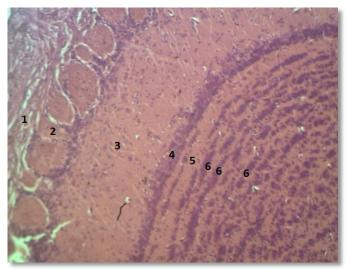

Figure 8. Histological section of OB (60) day shows:1- ONL. 2- GL. 3- EPL. 4- MCL. 5- IPL. 6- GCL. (H and E x 400)

REFERENCES

- Afifi, A. A. and A. B. Ronald. 1986. Basic Neurocience.2nd, Ed. Ubranand schwarzenberg, Baltimore-Munich. PP: 306-307.
- Bayer, S. A. 1983. H-thyme den radiographic studies of neurogenesis in the rat olfactory bulb. *Experimental Brain Research* .50(2-3): 329-340.
- Benignus, A. and D. P. James. 1982. Olfaction: Anatomy, Physiology and Behavior. *Envi. Health. Perspective*, 44: 15-21.
- Buschhuter, D., M. Smitka, S. Puschmann, J. C. Gerber, M. Witt, N. D. Abolmaali and T. Hummel. 2008. Correlation between olfactory bulb volume and olfactory function. *Neuroimage*, 42: 498-502.
- Cheusi, G., H. Cremer, H. Mc lean, G. Cazal, J. Vincent and P. Liedo. 2000. Important of newly generated neurons in the adult olfactory bulb for odor discrimination. *PNAS*. 97(4): 1823-1828.
- Christie, J. A., O. N. James and S. I. Mark. 2001. Tufted cell dendrodendritic inhibition in the olfactory bulb is dependent on NMDA receptor activity. *J. Neurophysiol.* 85: 169-173.
- Dong, H., H. Abdalla and E. Matthew. 2007. Activation of group I metabotropic glutamate receptors on main olfactory bulb granule cells and periglomerular cells enhances synaptic inhabitation of mitral cells. *J. Neur.* 23: 5654-5663.
- Doucette, R. 1989. Development of the nerve fiber layer in olfactory bulb of mouse embryos. *J. Comp. Neurol.* 285(4): 514-527.

- Eyre, M. D., K. Kerti and Z. Nusser. 2009. Molecular diversity of deep short-axon cells of the rat main olfactory bulb. *European Journal of neuroscience*. 29: 1397-1402
- Graziadei, G. A., R. S. Stanley and P. P. Graziadei. 1980. The olfactory marker orotein in the olfactory system of mouse during development. *Neuroscience*, 6(7): 1239-1262.
- Greer, C. A., W. B. Stewart, M. H. Teicher and G. M. shepherd. 1982. Functional development of the olfactory bulb and aunique Glomerular complex in the neonatal rat. *Journal of Neuroscience*. 2(12): 1744-1795.
- Hardy, A. B., I. Aloun, C. Baly, M. Caillol, R. Salesse, P. Duchamp. 2005. Orexin a modulates Mitral cell activity in rat olfactory bulb patch-Clamp study on slices and immunocyt-chemical localization of orexin receptors. *Endocrinology*. 146(9): 4042-4053.
- Heinbockel, T., N. Laaris and M. Ennis. 2007. Metabotropic glutamate receptors in the main olfactory bulb drive granule cell–mediated inhibition. *J. neuropysiol.* 97: 858-870
- Hinds, J. W. and T. L. Ruffett. 1973. Mitral cell development in the mouse olfactory bulb: reorlentation of the perikaryon and maturation of the axon Intial segment. *Journal of comparative neurology*. 151(3): 281-305.
- Kathleen, G. and G. Christine. 2002. Anatomic mapping neuronal odor responses into developing rat olfactory bulb. *Journal of comparative neurology*. 455: 56-71.
- Kavoi, B. M. and H. Jameela. 2011. Comparative morphometeric of the olfactory bulb tract and Steria in human, dog and goat. Morhol. 29(3): 939-946.
- Kosaka, K. and K. Kosaka. 2005. Structural organization of the glomerulus in the main olfactory bulb. *Chem. Senses* 30: 107-108.
- Laaris, N. A. Puche and E. Mathew. 2007. Complementary potsynaptic activity patterns elicited in olfactory bulb by stimulation of mitral/ tufted cells and centrifugal fibre inputs to granule cells. *J. Neurophysiol.* 97: 296-306.
- Lin, D. Y., Z. Shao, B. Eric and C. K. Lawrence. 2005. Encoding scial signals in the mouse main olfactory bulb. *Nature dio nature*: 1-11.
- Lin, Y. D., D. Shen and L. C. Katz. 2006. Representation of natural stimulation in the rodent main olfactory bulb. *Neuron*, 50: 937-949.
- Mc lean, J. H. and M. T. Shipley. 1987. Serotonergic afferents to the rat olfactory bulb: 11. Changes in fiber distribution during development. *Journal of neuroscience*. 7(10): 3029-3039.

- Meisami, E. and T. Sender.1993. Morphometry of rat olfactory bulbs stained for cytochrom oxidase reveals the entire population of glomeruli forms early in the neonatal period. Brain research. *Developmental Brain Research*. 71(2): 253-257.
- Mori, K., H. Campenhonsen and yoshihare. 2000. Zonal organization of the mammalian main and accessory olfactory system. *Phil. Trans. R. Soc. Land. B.* 355: 1801-1812.
- Price, J. l. and T. P. S. powell. 1970. The mitral and short-axon cells of the olfactory bulb. *J. cell Sci.* 7: 631-651.
- Qin, Z. P., M. Y. Shw, Z. D. Ti and Y. S. Gong. 2005. postnatural development exposure of calbiniding and paraalbumin in mouse main olfactory bulb. *Achta Biochemi. Et. Biophysical sci.* 37: 276-282.
- Rosselli-Astin, L. and J. Altman. 1979. The postnatal development of the main olfactory bulb of the rat. *Journal of developmental physiology*. 1(4): 295-313.
- Sanchez, G. A. and K. K. Eithm. 2009. The main olfactory system and social learning in mammals. *Behavior Brain Research*. 200: 333-335.
- Schneider, N. Y., T. P. Fletcher, G. Schaw and M. B. Renfree. 2009. The olfactory system of Tammar wallaby is developed at birth and directs the neonate to its mother pouch odours. *Reprod.* 138: 849-857.
- Schneider, N. Y., T. P. Fletcher, G. Schaw and M. B. Renfree. 2009. The olfactory system of Tammar wallaby is developed at birth and directs the neonate to its mother pouch odours. *Reprod.* 138: 849-857.
- Stephan, H. 1983. Evolutionary Tends in Limbic Structures Biobehaviaral *Neuroscience and Reviews*, 7: 367-374.
- Treloar, H. P., A. M. Miller, A. Ray and C. A. Greer. 2010. Development of olfactory system, Chapter 5, the neurobiology of olfaction. Menini A. ed. Boca Roton (FL): CRC.
- Vacca, L. L. 1985. Laboratory Manual of Histochemistry. Raven press, New York. USA.
- Wang, T., H. Zhang and J. M. Parent. 2005. Retinoic acid regulates postnatal neurogensis in the murine subventricular zono of olfactory bulb pathway. *Development*, 132: 2721-2732.
- Weisbroth, S. H. and R. E. Flatt. 1974. The Biology of The Laboratory rabbits. Academic Press, London. Colony husbandry. Pp: 25-26.

Young, R. S. and H. L. lee. 1994. Ultrastructural pattern of synapses in the rat olfactory bulb during postnatal development. *Korean J. Electron microscopy*. 2(44): 22-33.

دراسة تطورية للبصلة الشمية في الارانب Oryctolagus Cuniculus

شاکر محمود مرهش

على فارس رشك1

فرع التشريح والانسجة والاجنة - كلية الطب البيطري، جامعة بغداد - بغداد - العراق.

dr0ali1961@gmail.com :المسؤول عن النشر

المستخلص

أجريت هذه الدراسة لبحث تطور البصلة الشمية للارنب، فقد تم استخدام 40 ارنباً سليماً قسمت المجموعة الثانية مجموعتين اعتمادا على العمر، ضمت المجموعة الأولى اعمار ماقبل الولادة وضمت المجموعة الثانية اعمار ما بعد الولادة. جميع العينات (البصلة الشمية) تم تمريرها بطريقة البرافين العادية واستخدمت صبغة الهيماتوكسلين ايوسين للتصبيغ. اظهر الفحص بالمجهر الضوئي ان البصلة الشمية في جنين عمره 20 يوماً تتكون من طبقتين، الطبقة الخارجية وتتألف من محاور الخلايا الشمية الحسية المظهارة الشمية المبطنة للتجويف الانفي وتحيط بهذه المحاور الخلايا المولدة للخلايا الغمدية، اما الطبقة الداخلية فتتكون البصلة من كتلة من خلايا غير متمايزة، أما في الجنين بعمر 28 يوماً وعمر يوم واحد بعد الولادة فتتكون البصلة الشمية من ثلاث طبقات، الطبقة الخارجية تمثل طبقة العصب الشمي، والطبقة الثانية تتكون من الخلايا المترالية التي تكون منتشرة التوزيع، والطبقة العميقة او الداخلية فتمثل الخلايا الحبيبية. تبدأ الكبيبات بالظهور عند عمر 7- 14 يوماً بعد الولادة بالظهور على شكل تراكيب كروية داكنة الصبغة ومحاطة بشكل غير كامل بالخلايا الدبقية لتكون طبقة رابعة (الطبقة الكبيبية) وبهذا العمر ايضا تبدأ طبقة الذلايا المترالية بالظهور على شكل حزام خلوي مما يؤدي الى بداية ظهور الطبقات التشابكية الداخلية المترالية بالظهور على شكل حزام خلوي مما يؤدي الى بداية ظهور الطبقات التشابكية الداخلية والخارجية، وعند عمر 21- 30 يوماً تلاحظ الطبقات الست النموذجية المكونة للبصلة الشمية كاملة. استنتجت الدراسة ان البصلة الشمية للارنب تتغير نسجيا بتقدم العمر ويكتمل نموها بعمر شهر من الولادة. الكلمات المفتاحية: النطور، البصلة الشمية، جراء الأرنب.