# Clinical evaluation of packable resin Class I restorations after 7 years

João Batista Novaes Junior<sup>1</sup>; Patrícia Valente Araújo<sup>2</sup>; Fernanda Damas<sup>3</sup>; Alfonso Gala-Garcia<sup>2</sup>; Maria Esperanza Cortés<sup>4</sup> <sup>1</sup>DDS, MS, PhD, Associated Professor, Department of Clinic, Pathology and Surgery, CPC <sup>2</sup>DDS, MS, Graduate Student, Department of Restorative Dentistry <sup>3</sup>DDS, Private Practitioner <sup>4</sup>DDs, MS, PhD, Associated Professor, Department of Restorative Dentistry Federal University of Minas Gerais

Received for publication: May 06, 2008 Accepted: September 09, 2008

#### Abstract

Aims: Compactable composite resins have been indicated as amalgam substitutes. However, longitudinal clinical trials are necessary to verify their wear resistance and integrity maintenance. The purpose of this study was to evaluate the clinical performance of a packable resin in Class I restorations after 7 years. Methods: Forty restorations were placed in 15 young patients aged 13 to 30 years. The restorative material (Prodigy/OptiBond-KERR<sup>a</sup>) was used according to standard recommendations. The restorations were assessed at baseline at the year 2000 and after 2 and 7 years according to the USPHS (United State Public Health Service) criteria. Results: After 7 years, 50% of the restorations were observed in only one restoration and none of them presented postoperative sensibility. Conclusion: In accordance with the USPHS method used, the packable resin presented appropriate clinical performance after a 7-year clinical evaluation.

#### Key words:

Packable resin, USPHS criteria, clinical evaluation.

### Introduction

In recent years, the placement of resin-based direct composite restorations has become a routine and wellestablished dental procedure. Despite the excellent longterm results obtained with amalgam restorations, speculation about the possible healthy risks associated with mercury and the demand for esthetic restorative materials have contributed to the increase use of composite resins in posterior applications. In addition, bonded restorations provide a more conservative cavity preparation by preserving valuable tooth structure<sup>1</sup>.

Composite resins were introduced in the 1970s, but their clinical use revealed serious problems such as excessive wear, leakage, secondary caries and postoperative sensitivity<sup>2</sup>. Some modifications were done and with the improvement of the physical and chemical properties, the composite resins started being indicated for posterior teeth restorations. At the present moment, they are substantially superior to those produced years ago, even though secondary caries and wear resistance still continue being reasons for investigation.

### Correspondence to:

Patricia Valente Araujo Av. Antônio Carlos, 6627 - Pampulha Belo Horizonte – MG - CEP 31270-901 Email: patbhz@terra.com.br In face of these difficulties, changes in the handling characteristics of composite resins have been made with the aim of improving the composite placement, and several new products, called condensable or packable resin composite, were introduced to the dental market<sup>3</sup>. The packable resins present a linear thermal contraction coefficient of 1.8% and 80% of load percentage in volume. The particles occupy their space more efficiently and due to a greater percentage of loads, the volume of matrix is reduced, resulting in a much smaller curing contraction and producing a superior marginal integrity than the conventional composite resins. The packable resins are indicated to recover areas of great masticatory efforts because of their capacity to resist to the deformation and because they have better viscoelasticity than the amalgam<sup>4</sup>. For some authors the wear resistance is similar to the one of the amalgam<sup>5-6</sup>. Nevertheless, when these materials were compared with conventional resins, the chemical components were practically the same, only differing in proportions<sup>7</sup>, and the mechanical properties did not present great differences<sup>8-9</sup>.

Although analysis of mechanical and physical properties provides valuable information, no *in vitro* method can totally subject the materials to the comprehensive and hard test conditions of the oral cavity. Ultimately, the clinical qualification can only be obtained in clinical studies<sup>3</sup>.

A clinical evaluation of restorative materials, by clinical

observation, was described by Cvar and Ryge<sup>10</sup> in 1971 and used in the method United State Public Health Service (USPHS). This method has been used in several studies in the evaluation of direct restorative materials, mainly for materials that would replace the amalgam restorations. The purposed evaluation made a longitudinal analysis of the restorative material, independent of other factors that could interfere with their clinical performance<sup>11</sup>.

The aim of this *in vivo* study was to evaluate the clinical performance of Classe I restorations restored with a packable resin, after 7 years, using the USPHS method.

## Material and Methods

This study was approved by Research Ethics Committee of Federal University of Minas Gerais. Patients in treatment in the Primary Attention Clinic 1 and 2 of the Dental School of the Federal University of Minas Gerais were selected. Forty restorations were made in patients at ages ranging from 13 to 30 years. The clinical and radiographic diagnosis indicated the need of restoration of occlusal lesions. After a suitable disease control, including plaque control and sealing cavities to eliminate any microbial niche, the restorative treatment was executed. The packable resin used was Prodigy/OptiBond-KERR<sup>a</sup>. The restorations were done by following clinical steps: rubber dam isolation, removal of decay, preparation of the cavity and protection of the dentin-pulp complex. The specific operating steps of the material like acid conditioning, application of adhesive systems, material insertion and photopolymerization followed the manufacturer's instructions. The restorations were made by the students supervised by the professors. The re-evaluations were made at baseline and after 2 and 7 years, by two calibrated operators. The criteria and codes used were those of method USPHS, as described below:

# Color match

Alfa (A): No mismatch of color, shade and translucency between restoration and adjacent tooth

Bravo (B): Slight mismatch of color shade and translucency, but within normal clinical limits

Charlie (C): Mismatch of color and non-esthetic appearance. Unacceptable clinically.

Marginal staining

Alfa (A): No penetration of staining at the marginal interface

Bravo (B): Penetration along the margin, but not in a pulpal direction

Charlie (C): Penetration at the margin to the level of dentin or in a pulpal direction. Unacceptable clinically.

Secondary caries:

Alpha (A): No caries lesions present in the restoration margins;

Bravo (B): Caries lesions present in the restoration margins, indicating change of the restoration.

Superficial texture:

Alpha (A): Smooth superficial texture similar to that of the enamel, as compared by the explorer;

Bravo (B): Superficial texture slightly rougher than that of the enamel. Acceptable clinically;

Charlie (C) Superficial texture moderately rougher than that of the enamel. Sandy surface texture, similar to that of chemically polymerized resins. Acceptable clinically; Delta (D): Rough surface in depth and extension stopping the sliding of the explorer in the surface in a continuous way.

When disagreements arose during evaluations, consensus was reached between examiners. Because of the non-normal distribution observed by the Shapiro-Wilk test, the Mc Nemar test non parametric was performed at a significance level of  $\dot{a} = 0.05$ . The analysis was performed with the data collected at baseline, 2-year and 7-year period.

# Results

The results are summarized in Table1. At baseline, the 40 restorations evaluated received Alpha score in all categories. All restorations were re-evaluated after 2 years, and an increase in marginal staining could be observed. No secondary caries was observed after 2 years (100% Alpha). Nevertheless, some restorations presented postoperative sensitivity and had to be replaced. After 7 years, only 8 restorations could be evaluated. One of them

Table 1 - Clinical evaluation of packable resin after 2 and 7-year according to the USPHS criteria

|                     | -               |   |   |               |    |   |               |   |   |
|---------------------|-----------------|---|---|---------------|----|---|---------------|---|---|
|                     | Baseline (n=40) |   |   | 2 year (n=40) |    |   | 7 year (n=40) |   |   |
| Criteria            | A               | В | С | А             | в  | С | Α             | В | С |
| Marginal staining   | 40              | - | - | 26            | 14 | - | 4             | 3 | - |
| Color match         | 40              | - | - | 34            | 6  | - | 4             | 3 | - |
| Secondary Caries    | 40              | - | - | 40            | -  | - | 6             | 1 | - |
| Superficial texture | 40              | - | - | 34            | 6  | - | 4             | 3 | - |

had been replaced by amalgam in the period between the evaluation of 2 and 7 years. There was no postoperative sensitivity in any of the restorations evaluated after 7 years, and only 1 presented secondary caries.

All restorations evaluated in this study demonstrated acceptable clinical performance within the evaluation period based on the Alfa and Bravo ratings for clinically satisfactory restorations. Figure 1 shows the frequency

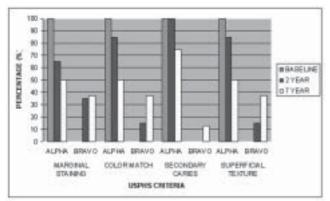

Fig. 1 - Frequency distribution of USPHS criteria

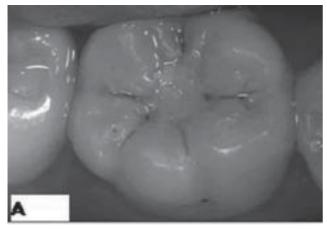

Fig. 2A and 2B - Packable composite resins restorations after 2 years of evaluation, showing Alpha score according to USPHS criteria.

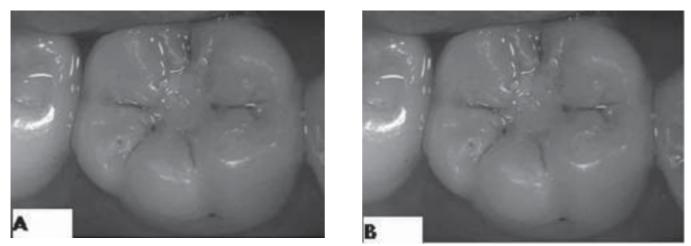

Fig. 3A and 3B - Packable composite resins restorations after 2 years of evaluation, showing Bravo score for marginal staining, according to USPHS criteria.

distribution of the evaluated criteria.

The Figures 2 and 3 show the restorations evaluated after 2 years, presenting Alpha and Bravo criteria and the Figure 4 shows restorations evaluated after 7 years.

A statistically significant difference (p < 0.05) was observed for marginal staining, surface texture and color match after 2 years follow-up and there was no significant difference (p > 0.05) regarding secondary caries during this period. Although a statistically significant difference (p < 0.05) could be observed for the above-mentioned criteria, all restorations were considered clinically acceptable, since this difference was attributed to variations between Alpha or Bravo criteria, both considered satisfactory from a clinical standpoint. Because of the low rate of patients evaluated after 7 years, statistical analysis was not possible.

# Discussion

Resin-based composites have been increasingly used as restorative materials and the new brands have been marketed in the same rate. Thus, the greatest problem with clinical trials in the evaluation of posterior composite restorations is that the brands are constantly changed by manufacturers.

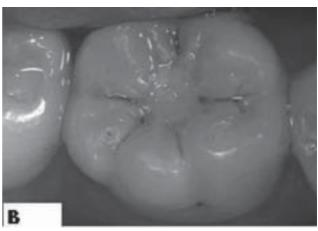

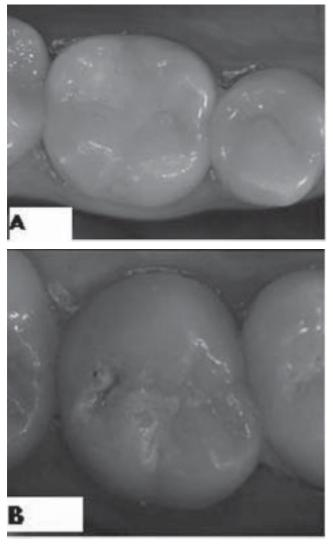

Figure 4A and 4B - Packable composite resins restorations after 7 years of evaluation, showing Alpha and Bravo score respectively.

However, clinical investigations with composite resins are important for predicting the longevity of current and future  $ones^{2-3}$ .

Interest in clinical studies focuses on the reasons for clinical failures. While Collins et al.<sup>12</sup> described the most common types of failures in composite resin restorations as bulk fractures and secondary caries, Burke et al.<sup>13</sup> reported secondary caries as the most prevalent reason for replacement of restorations. In the present clinical study, secondary caries were not observed in any of the restorations after 2 years and in only 1 restoration after 7 years. A possible explanation for this good clinical performance is the fact that all restorations were done in conservative cavities with all margins in enamel, which probably contributed for the more effective sealing, reducing marginal infiltration. In addition, all patients were instructed about oral hygiene and the restorations were done after a suitable disease control, including plaque

control and sealing cavities.

The marginal seal is another important parameter to be considered in a clinical evaluation. Regarding marginal adaptation, a restoration could be considered clinically acceptable when no visible evidence of crevice along margin can be detected by explorer (Alpha score) or when the crevice is detected, but without exposure of the dentin or base (Bravo score). The Charlie score presents dentin or base exposed and in the Delta score the restoration is mobile or fractured. These last two scores are considered clinically unacceptable. Although in this study we did not include this criterion in the clinical evaluation using USPHS method, the lower percentage of secondary caries could indicate a good marginal adaptation. Moreover, during the follow-up investigation fractures were not observed. Other studies demonstrated a good marginal adaptation after clinical evaluation: in a 3-year evaluation, Loguercio et al.<sup>3</sup> observed that only 10% of the restorations showed evidence of a slight crevice along the marginal interface (Bravo score). Burke et al.<sup>13</sup> evaluated the packable resin Solitaire<sup>a</sup> and found good results for marginal adaptation, when 88% of the restorations were considered Alpha or Bravo after a 2 years evaluation.

Although almost all restorations were considered clinically acceptable in the evaluated period, being rated Alpha mostly and Bravo in some cases, important findings were noted and must be mentioned. The most affected criterion was the marginal staining, where 35% of the restorations received Bravo score after 2 years. This is consistent with findings of Lopes et al.<sup>2</sup>, who reported that the performance of the Prodigy Condensable/Optibond Solo® (KERR) after 2 years was different from that at baseline. This composite resin showed a significant increase in marginal staining<sup>2</sup>. After 7 years, 37% of the evaluated restorations had Bravo score for marginal staining. According to Lopes et al.<sup>2</sup>, this might be due to the patients, especially their habits, oral hygiene, and the extent to which they are influenced by external factors such as drinks, food, cigarettes and other things that possess stain elements.

The alterations in surface texture can be attributed to many variables related to the inorganic filler of resin composites like size, hardness and amount of inorganic loading. The color match is thought to be involved with the organic matrix of resin composites. However, the interaction of these factors, should not be overlooked, as materials with a very rough surface will retain plaque and stains more easily, which can certainly contribute to color mismatch<sup>3</sup>. This interaction could be noted in the present study, because in both evaluation periods, 2 and 7 years, all restorations that had Bravo score for surface texture, showed the same score for color mismatch.

Changes in surface texture and color match could be used to indirectly measure the wear using the USPHS criteria<sup>13</sup>. Prodigy<sup>â</sup> condensable resin (Kerr<sup>â</sup>), by the use of rheological control additive (RCA) and a high filler loading (80% by weight), presents "packable" characteristics<sup>14</sup>. This material is characterized by a high filler load and a filler distribution giving them a stiffer consistency than hybrid composites. The preferential wear of the softer matrix over time may cause the protrusion of some high-sized particles. Bayne et al.<sup>15</sup> suggested that the presence of these large particles may theoretically cause greater wear of the restorative material and the antagonist enamel. According to this author, the stress concentration through the filler particle and into the resin matrix when the restoration is under masticatory function will lead to the easy removal of these particles in the surface, exposing the organic matrix and accelerating the wear process even more. The good clinical performance observed after 7 years, where 50% of the restorations were scored Alpha and 37% Bravo for surface texture, could be attributed to the cavity size. The conservative outline form, preserving tooth structure, allows less occlusal contact on the restoration and reduces roughness and wear. Certainly, the more conservative cavity contributed for the maintenance of an adequate surface texture during the evaluated period.

Over the years, composite resins with different formulations such as macrofilled, microfilled, hybrid, and "packable" resins were introduced into the dental market<sup>14</sup>. The average annual wear of several recent-generation posterior resins has been shown in laboratory and clinical studies to be equivalent to that of silver amalgam<sup>14</sup>. According to Lopes et al.<sup>14</sup>, the use of composite resins for the restoration of posterior teeth still presents other problems such as microleakage, postoperative sensitivity, secondary caries, and technical difficulties, although these problems have not been observed in the present study .

It is important to observe that only 8 restorations could be evaluated after 7 years. The recall rate after 2 years was excellent, and all the restorations were re-evaluated. Therefore, after 7 years, some difficulties were found as the recall of patients was done. Firstly, it is important to mention that the Dental School changed its address between the 2- and 7-year evaluation and the new school is located very far from the old one. Consequently, many patients did not update their records and then could not be reached. Secondly, patients' age was a problem. When they were first evaluated they were adolescents, with a more flexible schedule and after 7 years many had jobs and were therefore unable to attend the re-evaluations, since the class time at the university coincided with the working hour of the patients.

The USPHS method has been used for most the clinical studies<sup>1-3,14,16</sup> and this method was selected for this study to facilitate the comparison with other studies. According to this method, after 3 years of use, no more than 10% of the total of restorations can be classified as "Charlie" or unacceptable. Such values must be maintained for 5 years. No stipulation is made for the minimum percentage of restorations classified as "Bravo".

Long term evaluations have demonstrated little variation of criteria USPHS. A 7 year investigation on posterior composite restorations (n=70) using  $Z100^{\text{\tiny (B)}}$  (3M), Clearfil Ray-Later® (Kuraray) or Prism TPH® (Dentsply) showed that 4 restorations failed due to the presence of secondary caries. No statistically significant difference was found between the materials when the color match, anatomic form and secondary caries were compared. Clearfil Ray-Later® (Kuraray) presented a rough surface texture different from the surrounding enamel, and it was statistically significantly different from the other materials evaluated. Z100 (3M) showed more marginal staining compared to other resins after 5 years. All materials had marginal adaptation problems after 7 years, but their clinical performance was acceptable<sup>17</sup>. Yip et al.<sup>18</sup> evaluated 57 Class I and 45 Class II composite resin restorations in permanent teeth, according to the USPHS method. The packable resin used was SureFil<sup>®</sup>, (Dentsply) and the conventional hybrid resin was Spectrum TPH® (Dentsply). Three SureFil® restorations failed before their initial evaluation. For both composite resins, the Alpha score for marginal staining was given in 90% of the restorations. A small percentage of restorations was classified as Alpha for color match, marginal integrity and gingival health. Occasional postoperative sensitivity was verified in 4 SureFil® and Spectrum TPH® restorations Both restorative materials had a satisfactory clinical performance after 1 year and no difference in the evaluated parameters was perceived.

Regarding the evaluation period, few differences were detected and a failure rate of 6% was considered not significant in some studies<sup>19</sup>. These authors<sup>19</sup> evaluated 47 restorations with SureFil<sup>®</sup> (Dentsply) after three years. In 31 restorations, no differences were observed regarding color match. Two restorations of the same patient were lost after 1 month and were rated as Charlie until the end of the study. After 3 years, only 5 restorations were classified as Bravo and 1 as Charlie for marginal staining. The score Bravo was found in 5 restorations for marginal adaptation, and in 3 restorations for anatomic form (p<0.05). According to the authors, the clinical performance of these Class II restorations was considered excellent.

Based on the results obtained in this study, it may be concluded that the evaluated packable resins exhibited satisfactory clinical performance after 7 years with respect to color match, surface texture, marginal staining and secondary caries.

## Acknowledgments

The authors thank to PRPq (Pró-Reitoria de Pesquisa da UFMG), which supported this project, and to Kerr<sup>å</sup> for supplying the material to be tested.

#### References

 Fagundes TC, Barata TJ, Bresciani E, Cefaly DF, Jorge MF, Navarro MF. Clinical evaluation of two packable posterior composites. Clin Oral Invest. 2006; 10: 197-203.

- Lopes LG, Cefaly DF, Franco EB, Mondelli RF, Lauris JR, Navarro MF. Clinical evaluation of two "packable" posterior composite resins: two year results. Clin Oral Invest. 2003; 7: 123-8.
- Loguercio AD, Reis A, Hernandez PA, Macedo RP, Busato AL.
  3-Year clinical evaluation of posterior packable composite resin restorations. J Oral Rehabil. 2006; 33: 144–51.
- Marghalani HY, AL-Jabab AS. Compressive creep and recovery of light-cured packable composite resins. Dent Mater. 2004; 20: 600-10.
- Yap AU, Teoh SH, Chew CL. Effects of cyclic loading on occlusal contact area wear of composite restoratives. Dent Mater. 2002; 18: 149-58.
- 6. Suzuki S. Does the wear resistance of packable composite equal that of dental amalgam? J Esthet Restor Dent. 2004; 16: 355-65.
- Silva AAB, Veeck EB, Oliveira JPP, Souza PHC. Comparison of chemical composition of packable resin composites by scanning electron microscopy. J Appl Oral Sci. 2005; 13: 65-3.
- Cobb DS, MacGregor KM, Vargas MA, Denehy GE.. The physical properties of packable and conventional posterior resinbased composites: a comparison. J Am Dent Assoc. 2000; 131: 1610-5.
- 9. Kelsey WP, Latta MA, Shaddy RS, Stanislav CM. Physical properties of three packable resin-composite restorative materials. Oper Dent. 2004; 25: 331-5.
- Cvar JF, Ryge G. Criteria for the clinical evaluation of dental restorative materials. San Francisco: US Public Health Service publication nº 790-244, Government Office; 1971.
- 11. Hawthorne WS, Smales RJ. Factors influencing long-term restoration survival in three private dental practices in Adelaide. Aust Dent J. 1997; 42: 59-63.
- Collins CJ, Bryant RW, Hodge KL. A clinical evaluation of posterior composite resin restorations: 8-year findings. J Dent. 1998; 26: 311-7.
- Burke FJ, Cheung SW, Mjör IA, Wilson NH. Restoration longevity and analysis of reasons for the placement and replacement of restorations provided by vocational dental practitioners and their trainers in the United Kingdom. Quintessence Int. 1999; 30: 234-42.
- Lopes LG, Cefaly DF, Franco EB, Mondelli RF, Lauris JR, Navarro MF. Clinical evaluation of two "packable" posterior composite resins. Clin Oral Invest. 2002; 6: 79-83.
- Bayne SC, Taylor DF, Heymann HO. Protection hypothesis for composite wear. Dent Mater. 1992; 8: 305-9.
- Oberländer H, Hiller KA, Thonemann B, Schmalz G. Clinical evaluation of packable composite resins in Class-II restorations Clin Oral Invest. 2001; 5: 102-7.
- Turkun LS, Aktener BO, Ates M. Clinical evaluation of different posterior resin composite materials: a 7-year report. Quintessence Int. 2003; 34: 418-26.
- Yip KH, Poon BK, Chu FC, Poon EC, Kong FY, Smales RJ. Clinical evaluation of packable and conventional hybrid resinbased composites for posterior restorations in permanent teeth: results at 12 months. J Am Dent Assoc. 2003; 134: 1581-9.
- 19. Ernst CP, Martin M, Stuff S, Willershausen B. Clinical performance of a packable resin composite for posterior teeth after 3 years. Clin. Oral. Investig. 2001; 5: 148-55.