Gingival peripheral odontoma in a child: case report of an uncommon lesion

Vanessa de Fátima Bernardes¹; Luis Otávio de Miranda Cota¹; Fernando de Oliveira Costa²; Ricardo Alves Mesquita²; Ricardo Santiago Gomez²; Maria Cássia Ferreira Aguiar²

¹DDS, MS, Graduate student, Department of Oral Surgery and Pathology, School of Dentistry, Federal University of Minas Gerais, Brazil ²DDS, MS, PhD, Adjunct Professor, Department of Oral Surgery and Pathology, School of Dentistry, Federal University of Minas Gerais, Brazil

Received for publication: July 30, 2008

Accepted: September 09, 2008

Abstract

Odontoma in an extraosseous location represents a challenge for diagnosis. This article reports a case of peripheral odontoma and its clinical presentation, histological evaluation and treatment. A 12-year-old boy reported a firm asymptomatic gingival mass in the anterior maxilla with two years of evolution. The procedures for diagnosis included intraoral examination, excisional biopsy and histological analysis. The diagnosis was peripheral odontoma. The follow-up revealed no sign of recurrence. Peripheral odontoma is rare and the differential diagnosis with other gingival masses is rather difficult and must include inflammatory and reactive processes. The definitive diagnosis is based on microscopic features.

Key Words:

Extraosseous odontoma, diagnosis, gingival lesion.

Introduction

Odontomas are considered hamartomatous malformations of odontogenic origin in which all dental tissues are represented, occurring in a more or less disorderly pattern¹. These lesions are usually diagnosed in the second decade of life and have no predilection for sex².

The intraosseous (central) odontomas represent the odontogenic tumors of greatest incidence³. Otherwise, odontomas arising in the extraosseous soft tissue, also known as peripheral odontoma (POs), are extremely uncommon⁴. PO shows the histological characteristics of an intraosseous odontoma, but occurs only in the soft tissue covering the tooth-bearing portion of the mandible⁴. To the best of our knowledge only eight cases have been previously reported^{2,5-10}. This article presents a case of PO in a child referred to our Dental Clinic for treatment.

Case Report

A 12-year-old white boy was referred to Dental Clinic of the School of Dentistry, Federal University of Minas Gerais, with a single, asymptomatic nodule on the gingiva in the region of the left lateral incisor. The patient reported that

Correspondence to:

Maria Cássia Ferreira de Aguiar Av. Antônio Carlos, 6627 Faculdade de Odontologia da UFMG CEP: 31270-901 Pampulha, Belo Horizonte, MG, Brazil Phone: +55-31-3409-2476. Fax: +55-31-3409-2472 e-mail: cassiafa@odonto.ufmg.br, cassiafaster@gmail.com the mass had a slow growth and two years of evolution. Physical and intraoral examination showed a healthy boy with a slightly reddish, circumscribed, firm 4-mm-diameter nodule. The overlying gingiva had normal texture (Figure 1A). Neither signs nor history of trauma or infection were detected. Teeth were visually free of caries and adjacent tissues were clinically normal. The hypotheses of diagnosis included pyogenic granuloma, periodontal abscess, and peripheral ossifying fibroma, and an excisional biopsy was performed for confirmation. No bone involvement was observed during the surgery. The specimen was immediately placed in 10% neutral buffered formalin, processed in the usual manner and submitted for histopathological analysis. Histologically, a developing rudimentary tooth was observed in the submucosal tissue. Enamel matrix, dentin, pulp tissue and ameloblasts were present (Figure 1B). Ghost cells were also noted (not shown). The lesion was completely separated from the overlying epithelium by a capsule composed of connective tissue with fibroblasts, blood vessels and islands of odontogenic epithelium. On the basis of the clinical and histopathological findings, the lesion was diagnosed as a developing peripheral compound odontoma. The two-week postoperative follow-up showed that the area had already healed. Two years later, there is still no clinical sign of recurrence.

Discussion

Two types of odontoma are histologically recognized: compound and complex lesions. The compound lesion is

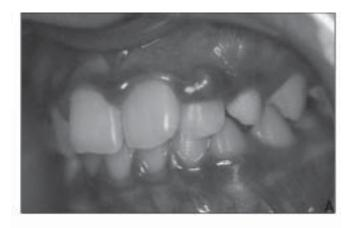

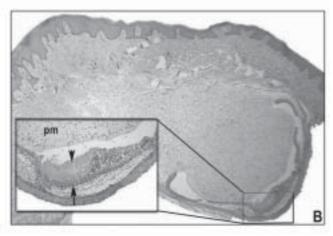

Fig.1. Clinical and histopathological features of the gingival peripheral odontoma. A: Clinical aspect of the lesion. B: Mucosal fragment showing the lesion beneath the surface epithelium. H&E. (original magnification $\times 100$). Rudimentary tooth containing ameloblasts (arrow), enamel matrix (arrowhead) and primitive mesenchymal tissue (pm). H&E. (original magnification $\times 400$)

comprised of tooth-like structures while the complex lesion is comprised of a mixture of odontogenic tissues without dental organization². Clinically, three types of odontoma are described in literature: central (intraosseous), erupted, and peripheral odontoma (extraosseous or soft tissue)⁶. Intraosseous odontomas represent the most common type. These extraosseous lesions are quite rare and the reports in the literature are limited⁷. The lesions are usually diagnosed between the first and the second decade of life but may be found at any age. The most common location for this type of lesion is the maxillary anterior region⁸, and most odontomas are relatively small, rarely exceeding 1 cm in diameter⁹.

Histological examination shows rudimentary denticles or tooth-like structures and epithelial elements may be absent¹⁰. In the present case, the relationship among the structures suggested a compound odontoma. The presence of ghost cells, as noted in this case, is not a pathognomonic sign. It has been described in odontoma as well as in other lesions, such as calcifying odontogenic cyst,

ameloblastoma, ameloblastic fibroma and ameloblastic fibroodontoma¹¹⁻¹³. The radiographic examination may show three different developmental stages based on the amount of calcification present at the time of discovery. Unfortunately, no radiographic exam was performed in this case.

The histogenesis of PO is controversial. POs are speculated to arise from the soft tissue remnants of the dental lamina. Gingival rests of Serres seems to retain the ability to pursue necessary epithelial-mesenchymal interactions, thus leading to an odontoma formation¹⁰. The specific etiological factors responsible for their development have not been determined. Theories have included physical trauma, infection and hereditary influence^{5,9}. PO occurs in gingival tissue, appearing as an exophytic mass that can be mistakenly diagnosed as other more common exophytic gingival lesions. The differential diagnosis includes lesions of inflammatory origin (e.g., periodontal abscess) and reactive proliferations (e.g., pyogenic granuloma, peripheral ossifying fibroma, peripheral giant cell granuloma)^{2,5,8}. Because of their rarity, peripheral odontogenic tumors are usually not included in differential diagnosis. When considered, the first suggestion is the peripheral odontogenic fibroma. Peripheral ameloblastoma, peripheral calcifying odontogenic cyst and peripheral calcifying epithelial odontogenic tumor can also be suspected. However, they are extremely rare and usually occur in the third and sixth decade of life^{5,12}.

Since these lesions are considered hamartomatous with a very limited growth potential, surgical removal should be conservative with no real expectation of recurrence¹⁰. The histological examination is mandatory for an accurate diagnosis⁹. In the present case, two years of follow-up indicate no sign of recurrence.

Acknowledgements

The authors thank the Brazilian National Council for Scientific and Technological Development (CNPq) and the The Minas Gerais State Research Support Foundation (FAPEMIG) for assistance and financial support.

Mesquita RA, Gomez RS, and Aguiar MCF are research fellows of the CNPq.

References

- Praetorius F, Piatelli A, Odontoma, complex type / odontoma, compound type. In: L. Barnes, J.W. Eveson, P. Reichart, D. Sidransky. World Health Organization Classification of Tumours. Pathology and Genetics of Head and Neck Tumours. Lyon: IARC Press; 2005. p. 310-1
- Ledesma-Montes C, Perez-Bache A, Garces-Ortiz M. Gingival compound odontoma, Int J Oral Maxillofac Surg. 1996; 25: 296-7
- Kaugars GE, Miller ME, Abbey LM., Odontomas. Oral Surg Oral Med Oral Pathol. 1989; 67: 172-6.
- Buchner A, Sciubba JJ. Peripheral epithelial odontogenic tumors: a review. Oral Surg Oral Med Oral Pathol. 1987; 63: 688-97.
- Manor Y, Mardinger O, Katz J, Taicher S, Hirshberg A. Peripheral odontogenic tumours—differential diagnosis in gingival lesions. Int J Oral Maxillofac Surg. 2004; 33: 268-73.

- Junquera L, de Vicente JC, Roig P, Olay S, Rodriguez-Recio O. Intraosseous odontoma erupted into the oral cavity: an unusual pathology. Med Oral Patol Oral Cir Bucal. 2005; 10: 248-51.
- Castro GW, Houston G, Weyrauch C. Peripheral odontoma: report of case and review of literature, ASDC J Dent Child. 1994; 61: 209-13.
- Giunta JL, Kaplan MA, Peripheral, soft tissue odontomas. Two case reports. Oral Surg Oral Med Oral Pathol. 1990; 69: 406-11.
- Swan RH. Odontomas. A review, case presentation and periodontal considerations in treatment. J Periodontol. 1987; 58: 856-60.
- 10. Ide F, Shimoyama T, Horie N. Gingival peripheral odontoma in an adult: case report. J Periodontol. 2000; 71: 830-2.
- Vuletin JC, Solomon MP, Pertschuk LP. Peripheral odontogenic tumor with ghost-cell keratinization. A histologic, fluorescent microscopic, and ultrastructural study. Oral Surg Oral Med Oral Pathol. 1978; 45: 406-15.
- 12. Orsini G, Fioroni M, Rubini C, Piattelli A. Peripheral calcifying odontogenic cyst. J Clin Periodontol. 2002; 29: 83-6.
- Tanaka A, Okamoto M, Yoshizawa D, Ito S, Alva PG, Ide F, Kusama K. Presence of ghost cells and the Wnt signaling pathway in odontomas, J Oral Pathol Med. 2007; 36: 400-4.