Hepatoprotective Effect of the Aqueous Extract of *Camellia sinensis* Against Methotrexate-induced Liver Damage in Rats

Ahmed H. Jwied *,1

^{*}Department of Pharmacology and Toxicology, College of Pharmacy, University of Baghdad, Baghdad, Iraq

Abstract

Methotrexate (MTX) is a folate antagonist widely used in the treatment of neoplastic diseases; its biotransformation in the liver produced active metabolites that promote hepatotoxicity. The present study was designed to evaluate the hepatoprotective effect of aqueous extract of Camellia sinensis (Green tea) against MTX-induced liver damage in rats. A model of liver injury in rats was induced by intraperitoneal injection of 20mg/kg MTX as a single dose followed by saline and 1.25% and 2.5% aqueous extract of green tea (GTE) were orally administered 7 days prior and 5 days after MTXintoxication as a sole source of drinking water. After killing the animals, blood samples were obtained for evaluation of serum levels of alanine and aspartate aminotransferases (ALT and AST) and alkaline phosphatase (ALP) activities, while liver tissue homogenate was prepared to evaluate tissue levels of glutathione (GSH) and malondialdehyde (MDA). Additionally, liver tissue sections were prepared and stained with hematoxylin and eiosin for histological evaluation. The results showed that administration of green tea extract (GTE) significantly decreased the elevated levels of ALT, AST and ALP activities in the serum compared to MTX-treated group. Treatment of animals with GTE 7 days before and 5 davs after MTX also elevates GSH levels and decreases MDA levels significantly compared to MTXtreated group, this was associated with improving histological features that already impaired due to exposure to MTX. In conclusion, treatment of rats with GTE protects hepatic tissue against MTXinduced liver damage in dose dependent manner.

Key words: Green tea, Hepatotoxicity

الخلاصة

Introduction

Methotrexate (MTX), a folate antagonist widely used in the treatment of is neoplastic diseases . It has also been used anti-inflammatory successfully as and immunosupressive agent in non - neoplastic diseases such as psoriasis, arthritis biliary Reiter's syndrome ^(1, 2) cirrhosis and Methotrexate is actively accumulated in the liver where it is metabolized and stored in polyglutamated form. The major side-effect of chronic methotrexate administration is

hepatotoxicity, which is characterized by fatty infiltration, inflammation, cellular necrosis and apoptosis, steatosis, fibrosis and cirrhosis ^(3, 4). The mechanisms of methotrexate induced hepatotoxicity are not fully understood. From the results of *in vitro* experiments it has been suggested that increased oxidative stress contributes to methotrexate hepatotoxicity ^(5, 6), both through increased reactive oxygen species activity and impaired anti-oxidative defense via depleted intrahepatic glutathione depots ⁽⁷⁾.

¹Corresponding author E – mail :- ahemd ataimish76@yahoo.co.uk Received : 16 / 6 / 2009 Accepted : 27 / 10 / 2009 Typical histopathological findings in MTX induced liver disease include nuclear atypia, vacuolization, and mild fatty metamorphosis.

Flavonoids have been found to play important roles in the non-enzymatic protection against oxidative stress (8, 9), especially in case of cancer. Flavonoids are group of polyphenolic compounds that occur widely in fruit, vegetables, tea, cocoas and red wine (10, 11, ¹²⁾.Fresh tea leaves are rich in flavanol monomers known as catechins such as epicatechins ⁽¹³⁾, which are 13.6 g/100 g in green tea and 4.2 g/100 gm dry weight in black tea ⁽¹⁴⁾.In animal studies, it has been revealed that green tea may protect liver and brain cells against sequelae of oxidative stress induced by (15, ethanol intoxication Supplementation of green tea extract (GTE) attenuates cyclosporine A-induced oxidative stress in rats ⁽¹⁸⁾. Catechins derived from tea leaves are natural, safe for consumption, and have been proved to be very effective antioxidants. The present study was designed to evaluate the protective effect of GTE against MTX-induced hepatotoxicity in rats.

Material and Methods

Preparation of Aqueous Green Tea Extract

The aqueous extract of green tea was made according to the method of Maity *et al* (1998) ⁽¹⁹⁾ by soaking for 10 minutes 1.25 gm and 2.5 gm of green tea leaves respectively in 100 ml of distilled water at 90°C. Solutions of GTE were freshly prepared on daily bases, and then filtered to obtain final concentrations of 1.25% and 2.5% respectively. These solutions were used as substituent for water as the sole source of drinking fluid.

Experimental protocol

Twenty eight Sprague-Dawley rats (150-250 g) of both sexes were housed in the animal house of the College of Pharmacy, University of Baghdad under controlled conditions of temperature and humidity and fed standard chow died and drinking water *ad libitum*. The animals were allocated into 4 groups and treated as follow:

Group I: seven animals received normal saline by i.p. injection for 12 days, sacrificed by cervical dislocation on day 13 and served as controls.

Group II: Seven animals were injected with single 20 mg/kg i.p. MTX followed by saline for 5 days^(20, 21). The animals were sacrificed by cervical dislocation on day 6 and served as positive controls.

Groups' III and IV: seven rats in each group treated with either 1.25% or 2.5% GTE for 7 days before induction of hepatoxicity and 5 days after, and then the animals were sacrificed by cervical dislocation on day 13.

After sacrification of animals by cervical dislocation, blood samples were obtained by thoracic section and serum was prepared for the evaluation of the activities of alanine aminotransferases (ALT), aspartate aminotransferases (AST) and alkaline phosphatase (ALP). Moreover, liver were quickly excised, placed in chilled phosphate buffer solution (pH 7.4) at 4 ^oC, blotted with filter paper and weighed. One gram of liver was then taken to prepare 10% tissue homogenate using the same buffer solution utilizing tissue homogenizer ⁽²²⁾ for 1 minute at 4 ^oC. All preparations were freshly prepared and kept frozen at -18 °C unless worked immediately. Tissue homogenate levels of GSH and MDA were evaluated using standard procedures ^(23, 24). Liver tissues were prepared for histological examination using paraffin sections technique ⁽²⁵⁾. Blocks were cut by microtome into 5 mm thick sections, stained with hematoxyline and eosin and then examined under light microscope. All data were expressed as mean \pm S.E. Unpaired t-test was carried out to compare populations using Graph Pad Prism software (San Diego, USA). A 0.05 level of probability was used as the criterion for significance.

Results

Significant increase in ALT, AST and ALP was observed in the serum of rats treated with MTX compared to control group. After treatment of rats with green tea extract 7 days prior & 5 days after MTX, a significant improvement in the levels of ALT, AST, and ALP was reported, their levels were significantly decreased (P<0.001) compared to MTX-intoxicated rats (Figures 1, 2 and 3).

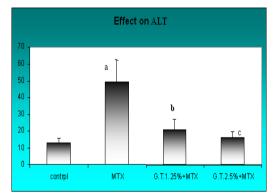

Figure 1: Effect of different treatment approaches on the serum activity of alanine aminotransferase (ALT) in rats.

- Each value represents mean ± S.D.

-*Significantly different with respect to control.

-Values with non-identical superscripts (a,b,c) with each parameter are significantly different (*P*<0.05).

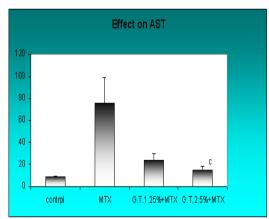

Figure 2. Effect of different treatment approaches on the serum activity of aspartate aminotransferase (AST) in rats. - Each value represents mean \pm S.D.

- * Significantly different with respect to control.

-Values with non-identical superscripts (a,b,c) with each parameter are significantly different (*P*<0.05)

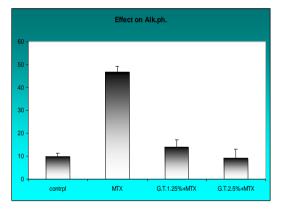

Figure 3: Effect of different treatment approaches on the serum level of alkaline phosphatase in rats.

- Each value represents mean ± S.D.

-* Significantly different with respect to control.

-Values with non-identical superscripts (a,b,c) with each parameter are significantly different (*P*<0.05).

Rats treated with MTX resulted in a significant increase (P<0.05) in hepatic lipid peroxidation measured by the amount of MDA formed, associated with significant decrease (P<0.05) in the liver tissue GSH levels. However, treatment of rats with GTE for 7 days prior & 5 days after MTX, led to a significant decrease in MDA levels (P<0.001) and elevation in GSH level (P<0.001) compared to MTXtreated group (Figures 4 and 5). Concerning the histological finding (figure 6), uses of MTX produces several pathological

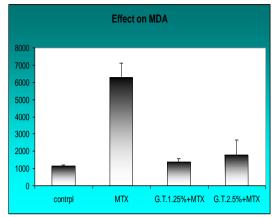

Figure 4. Effect of different treatment approaches on the malondialdehyde (MDA) contents in rats liver homogenate.

- Each value represents mean ± S.D.

-* Significantly different with respect to control.

-Values with non-identical superscripts (a,b,c) with each parameter are significantly different (*P*<0.05).

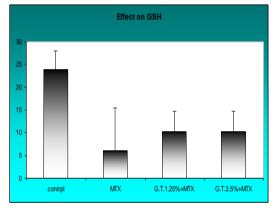

Figure 5. Effect of different treatment approaches on the glutathione (GSH) level in rats liver homogenate.

- Each value represents mean ± S.D.

-* Significantly different with respect to control.

-Values with non-identical superscripts (a,b,c) with each parameter are significantly different (*P*<0.05).

changes in liver tissues, including fatty infiltration, macrovascular degeneration, pleomorphism, ballooning degeneration and hypertrophied hepatocytes (figure 7), while the liver section from rats treated with 1.25% of GTE for 7 days prior & 5 days after MTX showed moderate fatty change, mild apoptosis and moderate collapse of the structure (figure 8) and livers of animals treated with 2.5% GTE for 7 days prior & 5 days after MTX showed mild fatty changes of the mid zone, absence of fatty changes and preserved periventricular structures (figure 9).

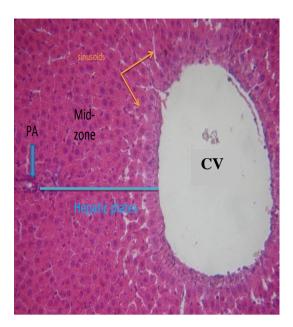

Figure 6. Control Section showed normal rat's hepatic tissue with normal portal (PA); cental vein (CV) and mid zone(X 400).

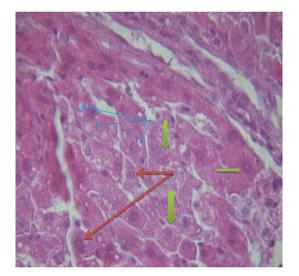

Figure 7. Liver section from rats treated with MTX showed magnification of periportal area, moderate fatty changes, macrovascular degenaration (blue arrows), pleomorphism, different cellular shapes (brown arrows), ballooning degeneration, hypertrophied hepatocytes (large size greenyellow arrows) (X 800).

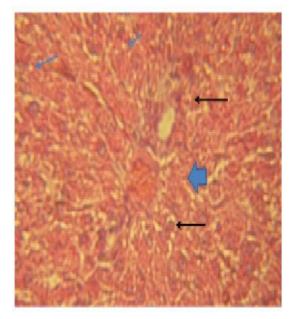

Figure 8. Liver section from rats pretreated with 1.25%GTE and challenged with MTX showed closer view of periportal area, revealing moderate fatty change (blue thin arrows), mild apoptosis (black arrows), moderate collapse of structure (wide blue arrow)(X 400).

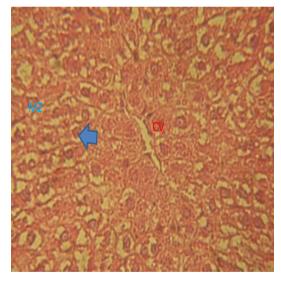

Figure 9. Liver section from rats pretreated with 2.5%GTE and challenged with MTX showed preserved periventricular (cv) structure, absence of fatty changes, while noticing mild fatty changes of the mid zone (MZ) (arrow) (X 400).

Discussion

Epicatechins (antioxidant present in green tea) scavenge a wide range of free radicals including the most active hydroxyl radical, which may initiate lipid peroxidation. It prevents the loss of lipophilic antioxidant α tocopherol by repairing tocopheryl radicals and protection of the hydrophilic antioxidant ascorbate ⁽²⁶⁾. Therefore, it may decrease the concentration of lipid free radicals and terminate initiation and propagation of lipid peroxidation ⁽²⁷⁾. The data presented in this study demonstrated the implication of oxidative stress in hepatic tissue induced by MTX treatment (Fig. 3), manifested by increase in MDA contents in liver tissue. Epicatechins are effective scavengers of physiologically active reactive oxygen and nitrogen species including superoxide ⁽²⁸⁾, peroxyl radical ⁽²⁷⁾, peroxynitrite ⁽²⁹⁾ and hypochlorous acid⁽³⁰⁾. It was reported that, epicatechines can react with superoxide radical via one electron transfer mechanism or by a hydrogen abstraction mechanism to form the corresponding semiquinone ⁽³¹⁾. Epicatechins may chelate metal ions, especially iron and copper, which, in turn inhibit generation of hydroxyl radicals and degradation of lipid hydroperoxides which causes reactive aldehyde formation ⁽³²⁾. The liver damage was determined by measuring serum levels of ALT and AST while level of TBARS in liver was used as an indicator of lipid peroxidation. The levels of the antioxidant thiol in liver homogenates (GSH) was significantly improved upon treatment of MTX-intoxicated rats with 2.5%GTE (Fig. 4) which inhibited MTX-induced hepatic injury and thereby the level of oxidative stress, as it can decrease lipid peroxidation and enhance antioxidant enzyme activities, whereas the level of MDA was significantly decreased comparable to MTX-intoxicated group. In agreement with the results obtained in this study, administration of green tea to ethanol-intoxicated rats resulted in the normalization of lipid peroxidation as well as glutathione concentration and ALT activity in liver ⁽¹⁷⁾. Damaging liver tisse after MTX exposure is a well-known phenomenon, and the obvious sign of hepatic injury is the leakage of hepatic enzymes into plasma. There is no doubt that both the histological appearance and biochemical parameters supported a diagnosis of liver damage. The increased levels of serum enzymes such as ALT, AST and ALP have been observed in MTX-treated animals, which indicate the increased permeability, damage or necrosis of hepatocytes. Green tea extract gave a high hepatoprotective effect by reversing these

changes produced by MTX (Fig.1, 2 and 5). The observed decrease in the serum activities of these enzymes showed that GTE, to some extent, preserved the structural integrity of the liver from the toxic effect. It is well known that GTE is effective scavengers of reactive oxygen species and may also function indirectly as antioxidants through their effects on transcription factors and enzyme activities ^(33, 34). Green tea extract, water-soluble antioxidants, has been demonstrated to inhibit iron-induced oxidation of synaptosomes by scavenging hydroxyl radicals generated in the lecithin/lipoxidase system ⁽³⁵⁾. On the one hand, GTE can penetrate the lipid bilayer, decreasing free radicals concentration or influencing antioxidant capability in biomembranes ^(36, 17). On the other hand, they could reduce the mobility of free radicals into the lipid bilayer as well. Moreover, GTE can interact with phospholipid head groups, particularly with those containing hydroxyl groups, so they could decrease the fluidity in the polar surface of phospholipid bilayer (37). In addition, GTE can prevent the loss of the _-tocopherol, lipophilic antioxidant bv repairing tocopheryl radicals, and protection of the hydrophilic antioxidant ascorbate (38, 39). Liver is the major site for synthesis of GSH and detoxification of different drugs and xenobiotics in the liver may involves use of this tripeptide⁽⁴⁰⁾. Glutathione plays a common role in cellular resistance to oxidative damage as a free radical scavenger and by generation of ascorbate or tocopherol in liver ⁽⁴¹⁾. The decreased hepatic GSH in MTX-intoxicated rats could be as a result of hexose monophosphate (HMP) shunt impairment due to MTX, thereby NADPH availability is reduced and the ability to recycle GSSG to GSH is decreased ⁽⁴²⁾. By blocking oxidative damage through lipid peroxidation and protein oxidation, green tea extract prevent the loss of membrane permeability and dysfunction of cellular proteins and decreases the endogenous level of hydroxyl radical and GSH ⁽⁴⁰⁾. In conclusion, green tea has hepatoprotective activity against methotrexate-induced toxicity in rats.

References

- 1. Weinblatt ME.Toxicity of low dose methotrexate in rheumatoid arthritis. *J Rheumatol* 1985; 12:35-38.
- 2. Cronstein BN, Eberle MA, Gruber HE, Levin RI. Methotrexate inhibits neutrophil function by stimulating adenosine release from connective tissue cells. *Proc Natl Acad Sci USA* 1991; 88:2441-2445.

- **3.** Barak AJ, Tuma DJ, Beckenhauer HC. Methotrexate hepatotoxicity. *J Am Coll Nutr* 1985; 3:93-96.
- **4.** Kobayashi K, Terada C, Tsukamoto I. Methotrexate-induced apoptosis in hepatocytes after partial hepatectomy. *Eur J Pharmacol* 2002; 438:19-24.
- 5. Neuman MG, Cameron RG, Haber JA, Katz GG, *et al.* Inducers of cytochrome P450 2E1 enhance methotrexate-induced hepatocytoxicity. *Clin Biochem* 1999; 32:519-536.
- 6. Jahovic N, Cevik H, Sehirli AO, Yegen BC, Sener G. Melatonin prevents methotrexate-induced hepatorenal oxidative injury in rats. *J Pineal Res* 2003; 34:282-287.
- 7. Cetiner M, Sener G, Sehirli AO, Eksioglu-Demiralp E, *et al.* Taurine protects against methotrexate-induced toxicity and inhibits leukocyte death. *Toxicol Appl Pharmacol* 2005; 209:39-50.
- 8. Okada K, Wangpoengtrakut C, Tanaka T, Tomoyuki T, *et al.* Curcumin and especially tetrahydrocurcumin ameliorate oxidative stressinduced renal injury in mice. *J Nutr* 2001; 131:2090-2095.
- **9.** Babich H, Gold T, Gold R. Mediation of the in vitro cytotoxicity of green tea and black tea polyphenols by cobalt chloride. *Toxicol Lett* 2005; 155:195-205.
- **10.** Arts I, Hollman P, Kromhout D. Chocolate as a source of tea flavonoids. *Lancet* 1999; 61:354-488.
- **11.** Bearden M, Pearson D, Rein D. Potential cardiovascular health benefits of procyanidins present in chocolate and cocoa; In: Caffeinated Beverages: Health Benefits, Parliament T H (ed.), Oxford University Press, Washington DC, USA, 2000.
- **12.** Matito C, Mastoraku F, Centelles J, Torres J, Cascante M. Antiproliferative effect of antioxidant polyphenols from grape in murine Hep1c1c7. *Eur J Nutr* 2003; 42, 43-49.
- **13.** Graham H. Green tea composition, consumption and phenol chemistry. *Prev Med* 1992; 21:334-350.
- 14. Peterson S, Dwyer J, Bahgwat S, Haytowitz D, Holden J, Eldridge A, Beecher G, Aladesanmi J. Major flavonoids in dry tea. *J Food Comp Anal* 2005; 18:487-501.
- **15.** DeFeudis F, Papadopoulos V, Drieu K. *Ginkgo biloba* extracts and cancer: a research area in its infancy. *Fundam Clin Pharmacol* 2003; 17:405-417.
- **16.** Banskota A, Tezuka Y, Adnyana K, Xiong Q, *et al.* Hepatoprotective effect of

Commbretum quadrangulare and its constituents. *Biol Pharm Bull* 2000; 23:456-460.

- Ostrowska J, Luczaj W, Kasacka I, R[´]zanski A, Skrzydlewska E. Green tea protects against ethanol-induced lipid peroxidation in rat organs. *Alcohol* 2004; 32:25-32.
- **18.** Mohamadin A, El-Beshbishy H, El-Mahdy M. Green tea extract attenuates cyclosporine A-induced oxidative stress in rats. *Pharmacol Res* 2005; 51:51-57.
- **19.** Maity S, Vadasiromoni J, Ganguly D. Role of glutathione in the anti-ulcer effect of hot water extract of black tea. *Jpn J Pharmacol* 1988; 78: 285-292.
- **20**. Jahovic N, Cevik H, Sehirli AO, Yegen BC, Sener G. Melatonin prevents methotrexate-induced hepatorenal oxidative injury in rats. *J Pineal Res* 2003; 34: 282-287.
- **21.** Mustafa C, Goksel SA, Ozer S, Eksioglu DE, *et al.* Taurine protects against methotrexate-induced toxicity and inhibits leukocyte death. *Toxicol Appl Pharmacol* 2005; 209: 39-50.
- **22.** Bhattacharyya D, Pandit S, Mukherjee R, Das N, Sur TK. Hepatoprotective effect of Himoliv[®], a poly herbal formation in rats. *Ind J Physiol Pharmaol* 2003; 47:435-440.
- 23. Buege JA, Aust SD. Microsomal lipid peroxidation. *Methods Enzymol* 1978; 52:302-310.
- 24. Ellman GL. Tissue sulfhydryl groups. Arch Biochem Biophys 1959; 82:70-77.
- Junqueira LC, Carneiro J, Kelley R. Basic Histology, 8th Ed, Lange Medical Book, 1995; pp.1-2.
- **26.** Skryzdlewska E, Ostrowska J, Stankiewicz A, Fabisszewski R. Green tea as a potent antioxidant in alcohol intoxication. *Addict Biol* 2002; 7:307-314.
- **27.** Guo Q, Zahao B, Shen S, Hou J, *et al.* ESR study on the structure-antioxidant activity relationship of tea catechins and their epimers. *Biochem Biophys Acta*1999; 1427:13-23.
- Nakagawa T, Yokozawa T. Direct scavenging of nitric oxide and superoxide by green tea. *Food Chem Toxicol* 2002; 40:1745-1750.
- **29.** Paquay J, Haenen G, Stender G, Wiseman S, *et al.* () Protection against nitric oxide toxicity by tea. *J Agri Food Chem* 2000; 48:5768-5772.
- **30.** Scott B, Butler J, Halliwell B, Aruoma OI. Evaluation of the antioxidant actions of ferulic acid and catechins. *Free Radic Res Commun* 1993; 19:241-253.

- **31.** Wang P, Kang R, Yang Z, Lu J, *et al.* Gao, J. Scavenging effects of phenylpropanoid glycosides from pedicularis on superoxide
- **32.** Azram S, Hadi N, Khan N, Hadi S. Prooxidant property of green tea polyphenols, epicatechin and epicatechin-3-gallate: implications of anticancer properties. *Toxicol* 2004; 18:555-561.
- **33.** Miyagawa C, Wu C, Kenedy DO, Nakatani T, Ohtan K, Sakanaka S, Kim M, Matsui-Yuasa I. Protective effect of green tea extract and tea polyphenols against the cytotoxicity of 1, 4-naphtoquinone in isolated rat hepatocytes. *Biosci. Biotechnol. Biochem* 1997; 61 (11): 1901–1905.
- **34.** Lung HL, Ip WK, Wong CK, Mak NK, Chen ZY, Leung KN. Anti-proliferative and differentiation-inducing activities of the green tea catechin epigallocatechin-3gallate (EGCG) on the human eosinophilic leukemia EoL-1 cell line. *Life Sci* 2002; 72 (3): 257–268.
- **35.** Guo Q, Zhao B, Li M, Shen S, XinW, 1996. Studies on protective mechanisms of four components of green tea polyphenols against lipid peroxidation in synaptosomes. *Biochim Biophys Acta* 1996;1304 (3): 210–222.
- **36.** Saija A, Scalese M, Lanza M, Marzullo D, Bonina F, Castelli F. Flavonoids antioxidant agents: importance of their

anion and hydroxyl radical by the spin trapping method. *Biochem Pharmacol* 1996; 51:687-691. interaction with biomembranes. *Free*

Radic Biol Med 1995; 19 (4): 481–486.

- **37.** Chen L, Yang X, Jiao H, Zhao B. Tea catechins protect against lead induced cytotoxicity, lipid peroxidation, and membrane fluidity in HepG2 cells. *Toxicol Sci* 2002; 69 (1): 149–156.
- **38.** Rice-Evans CA, Miller NJ, Paganga G. Structure-antioxidant activity relationships of flavonoids and phenolic acids. *Free Radic Biol Med* 1996; 20 (7): 933–956.
- **39.** Skrzydlewska E, Ostrowska J, Stankiewicz A, Farbiszewski R. Green tea as a potent antioxidant in alcohol intoxication. *Addict Biol* 2002; 7: 307–314.
- **40.** Seven A, Guzel S, Seymen O, Civelek S, *et al.* Effects of vitamin E supplementation on oxidative stress in streptozotocin induced diabetic rats: Investigation of liver and plasma. *Yonsei Med J* 2004; 45:703-710.
- **41.** Mark, D., Ip, S., Li, P., Poon, M. and Ko, K. Alterations in tissue glutathione antioxidant system in streptozotocininduced diabetic rats. *Mol. Biochem* 1996; 20:153-158.
- 42. Lu S. Regulation of hepatic glutathione synthesis: current concepts and controversies. *FASEB J.* 1999; 3:1169-1183