Study the Effects of Anadrol Overdose on Liver Function in Male Rats Zahra Sami^{*,1} and Ahmed Obaid^{*}

* Department of Biotechnology, Faculty of Biotechnology, Al-Qasim Green University, Babylon, Iraq

Abstract

Anadrol (oxymetholone) is an active androgenic anabolic steroid that has been clinically studied in numerous diseases since the 1960s. It is used in the treatment of anemia and the replacement of male sex steroids. Unfortunately, in attempts to improve physical performance, anadrol could be misused by athletes, that can lead to poisoning contributes to hepatotoxicity.

The aim of this study was to investigate the impact of anadrol on the liver function in rat model, via assessment of liver enzymes and histopathological study.

A forty male rats, weights about (200-300 gm), aged 8-12 weeks, after acclimatization, the rats were randomly divided into four groups (10 rats in each group) as follow: control group (in which all rats were administered normal saline (NS) via oral gavage), anadrol 10 mg/kg (Iran-Tehran Company) group (in which all rats were administered anadrol 10mg/kg via oral gavage), andarol 20 mg/kg group (in which all rats were administered anadrol 20mg/kg via oral gavage), and anadrol 30 mg/kg group (in which all rats were administered anadrol 20mg/kg via oral gavage), and anadrol 30 mg/kg group (in which all rats were administered anadrol 20mg/kg via oral gavage), and anadrol 30 mg/kg group (in which all rats were administered anadrol 30 mg/kg via oral gavage), the oral administration had continued for 8 weeks in single daily dose regimen. At the end of study liver function enzymes such as alanine aminotransferase & aspartate aminotransferase were measured via chemical analysis. Then histopathological study was done on the liver tissue in the four experimental groups.

Male rats that treated with anadrol displayed high level of liver enzymes, including as alanine aminotransferase & aspartate aminotransferase, as compared with control group. On the other hand, histopathological study exhibited significant injurious changes in the hepatic tissue in anadrol groups comparing with control.

When anadrol given in high doses results in hepatic injury, that can be cleared via elevated levels of hepatic enzymes and liver histopathological changes.

Keywords: Anadrol, Hepatic injury, ALT, AST, Anabolic Androgenic Steroid

الانادرول, هوالشكل الفعال للستيرويدات الاندروجينية البنائية , قد تمت دراسته سريريًا في العديد من الأمراض منذ الستينيات. يتم استخدامه في علاج فقر الدم تعويض الهرمونات الجنسية الذكرية. لسوء الحظ، في محاولة لتحسين الأداء البدني، يمكن أن يساء استخدام الانادرول من قبل الرياضيين، مما قد يؤدي إلى التسمم المؤدي الى تسمم الكبد.

الهدف من هذه الدراسة هو التحقق من تأثير الانادرول على وظائف الكبد في نموذج الجرذان، من خلال تقييم أنزيمات الكبد والدراسة النسيجية للكبد تم استخدام أربعين جرذ مختبري من الذكور، تتراوح أوزانهم (٢٠٠-٣٠٠ جم) ، و أعمارهم (٨-١٢) أسبوعًا ، بعد التأقلم .

تم تُقسيم الجرذان عشوائياً إلى أربع مجموعات (١٠ قنران في كُل مجموعة) على النحو التالي: مجموعة السيطرة (تم إعطاء جميع الجرذان المحلول الملحي طبيعي (NS) عن طريق الجرعة الفموية و لمدة شهرين) مجموعة الانادرول 10 مجم / كجم (شركة طهران- ايران) (تم إعطاء جميع الجرذان الانادرول بجرعة ١٠ ملغم/ كغم عن طريق الجرعة الفموية و لمدة شهرين) مجموعة الانادرول ٢٠ مجم / كجم (تم إعطاء جميع الجرذان الانادرول بجرعة ٢٠ ملغم/ كغم عن طريق الجرعة الفموية و لمدة شهرين) مجموعة الانادرول 10 مجم / جميع الجرذان الانادرول بحرعة ٢٠ ملغم/ كغم عن طريق الجرعة الفموية و لمدة شهرين) مجموعة الانادرول ٣٠ مجم / كجم (تم جميع الجرذان الانادرول بجرعة ٢٠ ملغم/ كغم عن طريق الجرعة الفموية و لمدة شهرين) مجموعة الانادرول ٣٠ مجم / كجم (تم إعطاء

في نهاية الدراسة تم قياس إنريمات وظائف الكبد بما في ذلك ALT و AST عن طريق التحليل الكيميائي. ثم أجريت الدراسة النسيجية المرضية على أنسجة الكبد في المجموعات التجريبية الأربع أظهرت الفئران التي عولجت بالأنادرول مستوى مرتفعًا من إنزيمات الكبد، بما في ذلك ALT وAST، مقارنة بمجموعة السيطرة. من ناحية أخرى.

أظهرتُ الدراسة النسيجية المرضية تغيرات ضارة كبيرة في الأنسجة الكبدية في مجموعات الانادرول مقارنة مع مجموعة السيطرة عندما تعطى الانادرول بجر عات عالية تؤدي إلى إصابة الكبد، والتي يمكن اثباتها من خلال المستويات المرتفعة للإنزيمات الكبدية والتغيرات النسيجية الكبد.

الكلمات المفتاحية: الالدرول، الإصابة الكبدية، الانزيم ناقل امين الالانين، الانزيم ناقل أمين الأسبارتات ، المُنشِّطات البنائية الآندرُ وجينيَّة

¹Corresponding author E-mail: zahraasami2020@gmail.com Received: 25/5/2021 Accepted:1 /8/2021

Iraqi Journal of Pharmaceutical Science

Introduction

Anadrol is an active androgenic anabolic steroid that has been clinically studied in numerous diseases since the 1960s. It is used in the treatment of anemia and the replacement of male sex steroids as a stimulator of bone marrow cells also it is used in some illnesses to improve general weakness. Unfortunately, in attempts to improve physical performance, anadrol could be misused by athletes and is therefore classified as 'controlled substance schedule III.' Anadrol poisoning contributes to hepatotoxicity, prostatic hypertrophy, azoospermia, and impotency ⁽¹⁾.

As a testosterone $17-\alpha$ derivative, anadrol demonstrate its anabolic effects via one of two mechanisms, either by direct activation of androgen receptors or indirectly by activation of specific estrogen receptors after its conversion to estradiol. The next step is that transportation of free testosterone into the cytosol of target cells and tissues, then either make binding with androgen receptors or undergo reduction, through the activity of 5α -reductase (cytoplasmic enzyme), into 5α dihydrotestosterone (DHT). The latter mediator, 5adihydrotestosterone (DHT), will make stronger binding with androgen receptor (2.5 times) as compared with testosterone. After binding the drugreceptor complex will undergo conformational and structural changes, that result in entry of the drug molecules into the nucleus, followed by direct binding with hormone response elements (HREs), which include specific sequences of DNA nucleotides, then lead to gene expression and finally end with the required androgenic effects (2).

Anadrol, which had been approved as anabolic steroid by Food and Drug Administration (FDA), considered the potent one in body building as comparing to other anabolic steroids, in such condition body builder can get about 14.5 pounds/100 pounds of their weight ⁽³⁾. Furthermore, it is also cheaper, have higher activity, but mandatory monitoring of liver function should be done routinely ^(4, 5). Supraphysiologic-dose anabolic-androgenic steroid (AAS) use is associated with physiologic, cognitive, and brain abnormalities similar to those found in people at risk for developing Alzheimer's disease ⁽⁶⁾.

Androgen's treatment may result in liver dysfunction, adenomas, and adenocarcinomas, and patients should have liver function tests performed every 3 to 6 months and hepatic lesions assessed by ultrasonography every 6 months ⁽⁵⁾. Long-term supraphysiologic-dose AAS exposures are associated with abnormalities in liver and kidney ⁽⁷⁾.

Liver toxicity associated with the use of anabolic steroids can be arranged from mild to lifethreatening condition including liver transaminases level elevation, fatty liver, chronic vascular injury, and lipid profile changes hepatic cell carcinoma. Some of these injuries can be reversed by discontinuation of steroids, but other will be irreversible even drug cessation ⁽⁸⁾. It is well known that the illegal abuse of such anabolic steroids consider a growing factor to result in documented drug induced liver injury (DILI) that consequently result in severe liver dysfunction ⁽⁹⁾. Anadrol can result in significant increase in the level of liver transaminases like AST & ALT (10). When used, in double blind study in the treatment of HIV-wasting syndrome, anadrol result in elevate hepatic enzymes including AST & ALT into five folds ^{(11, 12).}

Materials and Methods

Animal grouping

Forty adult male rats weighted about (200-300 gm), aged 8-12 weeks, and were brought from the College of Science, university of Babylon. Animals were harbored in the animal house with a temperature controlled 20-25°C and 60-65% humidity with a fitted 12 hours light and 12 hours dark cycle for 14 days before the start of the experiment. Also, the rats were free to access food and water. In this study, the rats were divided randomly into 4 equal groups, 10 rats in each group, and as the following:

1. **Control group**: Rats in this group administered equivalent volume of normal saline (NS) via oral gavage route daily for 8 weeks ⁽¹³⁾.

2. **Anadrol 10mg group**: Rats in this group administered anadrol in a dose of 10 mg/kg via oral gavage route daily for 8 weeks ^(14, 15).

3. **Anadrol 20mg group**: Rats in this group administered anadrol in a dose of 20 mg/kg via oral gavage route daily for 8 weeks ⁽¹⁶⁾.

4. **Anadrol 30mg group**: Rats in this group administered anadrol in a dose of 30 mg/kg via oral gavage route daily for 8 weeks ⁽¹⁷⁾.

At the end of study animals were sacrificed via anesthesia, then blood and hepatic tissue samples collection had been done as below.

Preparation of drug

Anadrol 50 mg tablet (Iran-Tehran Company) was obtained and dissolved in normal saline as a vehicle to get anadrol solution, then given via oral gavage according to animal's body weight ⁽¹³⁾.

Sample collection

At the end of study, animals were anesthetized with ketamine (50mg/kg) and xylazine (10 mg/kg) ⁽⁵⁾. Then blood sampling was done via direct cardiac puncture, furthermore, animals were sacrificed and hepatic tissues were obtained.

Blood sampling

Withdrawn blood was let to clot in gel tube then centrifuged at $4000 \times g$ for 10 min to get serum, that directly sent for chemical analysis.

Tissue sampling

After animal scarification with anesthesia hepatic tissues were obtained and preserved in 10% formalin until histopathological study was done.

Liver function analysis

To get liver function parameters that include serum AST and serum ALT, chemical analysis was done measured with a fully automatic biochemical analyser (FUJI DRI-CHEM NX500). Briefly 10 μ L of serum is deposited on a FUJI DRI-CHEM SLIDE TP-PIII. After depositing, the specimen spreads uniformly on the special spreading layer then reacts with reactive reagent that released from reagent layer to form color. The slide is incubated at 37 °C for a fixed time in the FUJI DRI-CHEM ANALYZER and the optical reflection density is measured at 540 nm. The optical reflection density is then converted into the total protein concentration using a calibration curve preinstalled in the analyzer ⁽¹⁸⁾.

Histopathological analysis

Histological specimens from the liver were prepared at the cancer Research Unit, faculty of Medicine, University of Kufa. Liver samples were fixed in 10% buffered formalin for at least 24 h before processing, as described previously (19). Briefly the fixed tissues were embedded into the paraffin wax followed by the dehydration process with a series of increasing concentrations of ethanol to remove the free or bound water. The embedded tissues were sliced using a microtome into the tiny section 5 µm. For histological assessment, the liver sections were mounted on plain glass slides and routinely stained with hematoxylin and eosin (HE) staining. HE-stained sections were observed for any abnormalities of histopathological features under a light microscope at $100\times$, $200\times$, and $400\times$.

Hepatic histopathology scoring

The degree of liver injury was scored based on the grading system done by the previous study ⁽²⁰⁾, in which hepatocyte necrosis determined by the percentage of cell swelling, increase cytoplasmic eosinophilia, and nuclear changes including pyknosis (shrinkage), karyorrhexis (fragmentation), and karyolysis (nuclear loss). In addition to mildmoderate inflammatory changes. as shown via Table 1 below:

Table 1. Induced liver injury scoring system

score	Description
0 (-)	Normal-no hepatocytes necrosis
1 (+)	Minimal-mild
	Focal, limited to centrilobular region
	Less than 25% of affected lobules are
	necrotic
2 (++)	Mild-moderate
	Focal and multifocal
	Central to midzonal lobular region
	50% affected lobules are necrotic
3	Moderate to severe
(+++)	Multifocal (centrilobular-portal region)
	75% > X > 50% affected lobules are
	necrotic
4	Severe
(++++)	Multifocal
	X>75% affected lobules are necrotic

Statistical analysis

Statistical analysis was performed using SPSS 26 (SPSS, Inc., Chicago, IL, USA). Analysis of variance (ANOVA) with LSD post-hoc test was used to investigate differences between groups. While histological differences were confirmed using Kruskal-Wallis with Mann-Whitney U-test. Statistically, the present data significance was defined as $p \le 0.05$ ⁽²¹⁾.

Results

The effect of anadrol on liver function

To investigate the effects of anadrol on liver function, liver function parameters including serum ALT and serum AST were carried out in experimental groups via chemical analysis.

The effect of anadrol on the levels of ALT

Anadrol 10 mg, 20 mg, and 30 mg groups demonstrated a significant (p < 0.05) higher levels of ALT as compared with that of control group. Furthermore, anadrol 20mg, 30mg groups showed a significant (p < 0.05) higher levels of ALT as compared with anadrol 10mg group. On the other hand, the study showed there is no significant elevated in ALT level in anadrol 30mg group when compared with anadrol 20mg. These findings as shown in Figure 1:

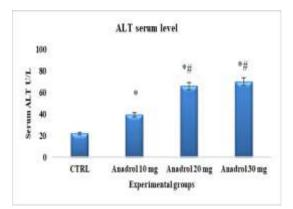

Figure 1. The mean serum ALT level (U/L) in the four experimental groups: Data are expressed as mean \pm SD; *P <0.05 versus corresponding control; # P <0.05 versus Anadrol 10 mg.

The effect of anadrol on the levels of AST

Anadrol 10 mg, 20 mg, and 30 mg groups showed a significant (p < 0.05) higher levels of AST as compared with AST level of control group. Additionally, Anadrol 20 mg, 30 mg groups exhibited a significant (p < 0.05) higher levels of AST when compared with anadrol 10mg group. Also, the current study showed there is no significant elevated in AST level in anadrol 30mg group when compared with anadrol 20 mg group. These results were summarized in figure 2:

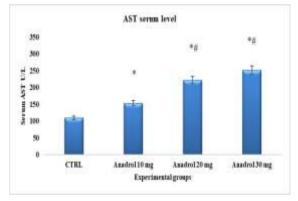

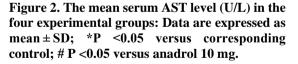

The histopathological effects of anadrol on hepatic tissue

According to used scoring system the histopathological results of hepatic tissue of rats of the four experimental groups are summarized by the following table 2 and figure 3.

Table	2.	Hepa	atic l	nist	opat	holog	gical	dan	iage
percent	tage	and	score	of	the	four	exp	erime	ntal
groups.									

	Groups	Damage	Score
		%	
50 D	~ .		
Histopathological Scoring	Control	0	0
al S	Anadrol	10	1
gic	10mg/kg		
olo			
ath	Anadrol	19	1
top	20mg/kg		
His			
	Anadrol	46	2
	30mg/kg		

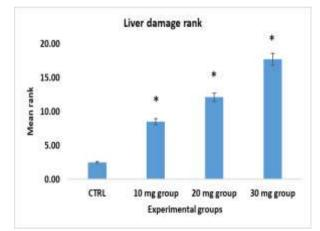

Figure 3.Mean rank of liver damage in the four experimental groups

Control group

Control hepatic tissue had normal architecture without hepatocytes necrosis with clear cell boundaries. According to the used scoring system, the severity of injury showed a zero degree of damaging (score mean = 0 and represent 0% of damage) all rats in this group show normal histopathological findings 100% as shown in figure 4:

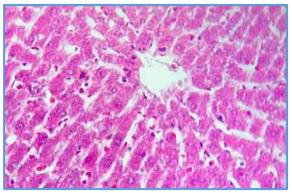

Figure 4.Photomicrograph of rat liver section of control group shows liver normal histology, H&E stain 40 X.

Anadrol 10 mg group

Anadrol 10 mg group hepatic tissue had Focal, limited to centrilobular region necrosis with mild changes in cell boundaries. In the term of histopathological grading from normal hepatic tissue, rats in this group showed up to 25% of affected lobules are necrotic as shown in figure 5.

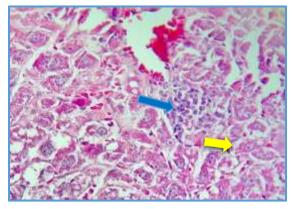

Figure 5. Photomicrograph of rat liver section of anadrol 10mg/kg group shows mild centrilobular inflammation (blue arrow) surrounded by normal hepatocyte (yellow arow), H&E stain 40 X.

Anadrol 20 mg group

Anadrol 20 mg group hepatic tissue Focal and multifocal Central to midzonal lobular region. In the term of histopathological grading from normal hepatic tissue, rats in this group showed up to 50% of affected lobules are necrotic as shown in figure 6.

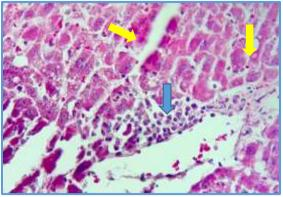

Figure 6. Photomicrograph of rat liver section of anadrol 20mg / kg group shows moderate centrilobular inflammation (blue arrow) with increased cytoplasmic eosinophilia (yellow arrow) of surrounding hepatocyte, H&E stain 40 X.

Anadrol 30 mg group

Anadrol 30 mg group hepatic tissue Moderate to severe multifocal (centrilobularmidzonal-portal region) are necrotic. In the term of histopathological grading from normal hepatic tissue, rats in this group showed up to 75% of affected lobules are necrotic as shown showed in figure 7.

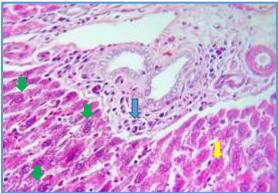

Figure 7. Photomicrograph of rat liver section of anadrol 30mg / kg group shows severe portal inflammation (blue arrow), multifocal hepatocyte damage (green arrow), with increased cytoplasmic eosinophilia (yellow arrow) of surrounding hepatocyte, H&E stain 40 X.

Discussion

The effects of anadrol on liver

Present study showed significant changes in liver function among the four experimental groups, that included its effects on the liver markers such as ALT & AST enzymes, as clarify through the following sections.

The effect of anadrol on the level of ALT

The current study demonstrated a significant elevated ALT level in the three anadrol pretreated groups compared with the control group. These finding are consistent with previous studies (13, 22)

Such pathological changes, that indicated liver injury, can be attributed to major or minor changes in cell membrane integrity lead to significant changes in liver enzyme activities ^(23, 24).

The effect of anadrol on the level of AST

Additionally, present study showed a significant elevated AST level in the three anadrol pretreated groups compared with control group. These finding are similar with other studies (^{11, 12, 25)}, that showed elevated level of AST during androgenic anabolic steroids usage. These findings, that indicated liver injury, can be explained by increased metabolic rate of such xenobiotic by liver, in addition to increasing hepatocyte permeability and change in cellular integrity ^(23, 24, 26).

More interestingly the present study, depending on the microscopic examination of the liver of rats from four experimental groups and revealed variable histopathological findings showed that these anadrol pretreated groups significantly had hepatic tissue injury as compared with control group. The histopathological damage score in ranged from normal in control group, mild, moderate, and severe in anadrol pretreated groups

Histopathological findings in the theses anadrol pretreated groups were associated with cellular swelling, increased cytoplasmic eosinophilia, RBCs extravasation, and nuclear changes (pyknosis, karyorrhexis, and karyolysis). In addition to inflammatory changes. Similar results also experienced by previous study ⁽²⁴⁾, that found such injury occur due to the fact that the biotransformation of xenobiotic compounds is accumulated in the liver.

Conclusion

This work found that high doses of anadrol lead to liver injury. Further, it was found that this organ injury confirmed by the elevated level of hepatic specific injury markers, including ALT and AST, in addition to the histopathological changes that revealed the hepatic tissue injury.

References

- Abdollahi M, Pakzad M. Oxymetholone. In: Wexler P, editor. Encyclopedia of Toxicology (Third Edition). Oxford: Academic Press; 2014. p. 744-6.
- 2. Pavlatos AM, Fultz O, Monberg MJ, Vootkur A, Pharmd. Review of oxymetholone: a 17alpha-alkylated anabolic-androgenic steroid. Clinical therapeutics. 2001;23(6):789-801; discussion 771.

- **3.** Vazquez E. Comparing oxandrin and anadrol-50. Positively aware : the monthly journal of the Test Positive Aware Network. 1998;9(4):49-51.
- **4.** Anadrol side effects [Internet]. Drugs.com. 2020.
- 5. Calado RT, Clé DV. Treatment of inherited bone marrow failure syndromes beyond transplantation. Hematology American Society of Hematology Education Program. 2017;2017(1):96-101.
- 6. Kaufman MJ, Kanayama G, Hudson JI, Pope HG, Jr. Supraphysiologic-dose anabolicandrogenic steroid use: A risk factor for dementia? Neuroscience and biobehavioral reviews. 2019;100:180-207.
- 7. Modlinski R, Fields KB. The effect of anabolic steroids on the gastrointestinal system, kidneys, and adrenal glands. Current sports medicine reports. 2006;5(2):104-9.
- **8.** Niedfeldt MW. Anabolic steroid effect on the liver. 2018;17(3):97-102.
- Robles-Diaz M, Gonzalez-Jimenez A, Medina-Caliz I, Stephens C, García-Cortes M, García-Muñoz B, et al. Distinct phenotype of hepatotoxicity associated with illicit use of anabolic androgenic steroids. 2015;41(1):116-25.
- Aliakbar R, Vahid IJP-S, Sciences B. Effects of oxymetholone on hematological and liver factors in the male bodybuilder's serum. 2009;1(1):2814-6.
- **11.** Hengge UR, Stocks K, Faulkner S, Wiehler H, Lorenz C, Jentzen W, et al. Oxymetholone for the treatment of HIV-wasting: a double-blind, randomized, placebo-controlled phase III trial in eugonadal men and women. HIV clinical trials. 2003;4(3):150-63.
- Karrow NA, McCay JA, Brown R, Musgrove D, Munson AE, White KL, Jr. Oxymetholone modulates cell-mediated immunity in male B6C3F1 mice. Drug Chem Toxicol. 2000;23(4):621-44.
- **13.** Nejati V, Zahmatkesh E, Babaei M. Protective effects of royal jelly on oxymetholone-induced liver injury in mice. Iran Biomed J. 2016;20(4):229-34.
- **14.** Nejati V, Gholamreza N, N H, Shalizar-Jalali A, Nikoo M. Effect of oxymetholone on spermatogenic indices in rats2019.
- **15.** Rahmanian S, Johari H, Jahromi V, Jahromi H. Effect of maternal drug treatment during pregnancy and lactation oxymetholone through the levels of sex hormones in adult female offspring rats. Advances in Environmental Biology. 2012;6:2791-5.
- **16.** National Toxicology Program NTPUSDoH, Human Services : Public Health Service : National Institutes of Health NIH. Toxicology and carcinogenesis studies of oxymetholone (CAS no 434-07-01) in F344-N rats and

toxicology studies of oxymetholone in B6C3F1 mice (gavage studies). Research Triangle Park1999.

- **17.** NTP Toxicology and Carcinogenesis Studies of Oxymetholone (CAS NO. 434-07-1) in F344/N Rats and Toxicology Studies of Oxymetholone in B6C3F1 Mice (Gavage Studies). National Toxicology Program technical report series. 1999;485:1-233.
- **18.** Fujifilm. FUJI DRI-CHEM SLIDE TP-PIII. 2014.
- **19.** Muhammad-Azam F, Nur-Fazila SH, Ain-Fatin R, Mustapha Noordin M, Yimer N. Histopathological changes of acetaminopheninduced liver injury and subsequent liver regeneration in BALB/C and ICR mice. Veterinary world. 2019;12(11):1682-8.
- 20. Antoine DJ, Williams DP, Kipar A, Jenkins RE, Regan SL, Sathish JG, et al. High-mobility group box-1 protein and keratin-18, circulating serum proteins informative of acetaminopheninduced necrosis and apoptosis in vivo. Toxicological sciences : an official journal of the Society of Toxicology. 2009;112(2):521-31.
- **21.** Abbas WJ, Altemimi ML, Al-Mudhafar RH, Zigam QA, Hadi NR. Effects of vinpocetine on renal ischemia reperfusion injury in a male rat model. Systematic Reviews in Pharmacy. 2020;11(12):2380-9.

- **22.** Dickerman RD, Pertusi RM, Zachariah NY, Dufour DR, McConathy WJ. Anabolic steroid-induced hepatotoxicity: is it overstated? Clin J Sport Med. 1999;9(1):34-9.
- **23.** Chatterjea MN SR. Textbook of Medical Biochemistry. New Delhi: Medical Publishers 2002.
- 24. Manal EA El-Halwagy1 SHA-A, 3, Rasha Hamed Mahmoud1, Fares K Khalifa4, Nevine S, Darwish5 AAA, Amany S Mohamed6. Impact of chronic androgenic steroid exposure on liver toxicity. International journal of clinical and experimental pathology. 2016;9(2):2652-9.
- 25. Cardoso CR, Marques MA, Caminha RC, Maioli MC, Aquino Neto FR. Validation of the determination of oxymetholone in human plasma analysis using gas chromatographyspectrometry. Application mass to pharmacokinetic studies. Journal of chromatography B, Analytical technologies in the biomedical and life sciences. 2002;775(1):1-8.
- **26.** Chalasani N, Fontana RJ, Bonkovsky HL, Watkins PB, Davern T, Serrano J, et al. causes, clinical features, and outcomes from a prospective study of drug-induced liver injury in the United States. Gastroenterology. 2008;135(6):1924-34.e4.



This work is licensed under a Creative Commons Attribution 4.0 International License.