

### **ORIGINAL RESEARCH**

# Clinical Predictors of Testicular Torsion in Patients with Acute Scrotum; a Cross-Sectional Study

Mohammad Sazgar<sup>1</sup>, Seyed Hossein Montazer<sup>2</sup>, Seyed Mohammad Hosseininejad<sup>3</sup>, Fatemeh Jahanian<sup>1</sup>, Behkam Rezaimehr<sup>4</sup>, Mohammad Behbohaninia<sup>5</sup>, Hamed Aminiahidashti<sup>1</sup>\*

- 1. Department of Emergency Medicine, Mazandaran University of Medical Sciences, Sari, Iran.
- 2. Orthopedic Research Center, Mazandaran University of Medical Sciences, Sari, Iran.
- 3. Diabetes Research Center, Mazandaran University of Medical Sciences, Sari, Iran.
- 4. Department of Urology, Mazandaran University of Medical Sciences, Sari, Iran.
- 5. Student research Committee, Faculty of Medicine, Mazandaran University of Medical Sciences, Sari, Iran.

Received: December 2021; Accepted: December 2021; Published online: 11 January 2022

Abstract: **Introduction:** Testicular torsion is an important and critical issue in patients with acute scrotum referring to emergency department (ED). Early detection is very important to save the testicles. This study aimed to determine the diagnostic accuracy of clinical variables in predicting the presence of testicular torsion. Methods: This prospective cross-sectional study was done using the information of patients hospitalized from September 2015 to September 2020, with complaint of acute scrotum (ICD 10 code: N50.8), referring to ED for evaluation of the clinical predictors of testicular torsions, which were confirmed by surgery. Results: 81 patients with the mean age of  $20.07 \pm 9.64$  (3- 45) years were studied. After surgical exploration, 70 patients (86.4%) had testicular torsion. Patients with torsion had lower age (p < 0.0001), lower time from symptom to ED visit (p < 0.0001), sudden onset pain (p = 0.003), left side pain (p < 0.0001), and lower white blood cell (WBC) count (p = 0.001). The frequency of dysuria (p = 0.032), diarrhea/vomiting (p = 0.005), and fever (p = 0.002) was significantly lower in patients with torsion. The cremasteric reflex was absent in 57 (81.4%) cases who suffered from testicular torsion (p = 0.001). Based on the results of binary logistic regression analysis, age (B = -0.175, SE = 0.45; p < 0.0001)was the sole independent predictor of testicular torsion. The highest area under the receiver operating characteristics (ROC) curve in predicting the presence of torsion belonged to lower age [91.0 (95%CI: 83.2 - 98.7)], pain in left testis [0.931 (95%CI: 0.828-0.987)], and lower WBC count [0.805 (95%CI: 0.684-0.926)], respectively. Conclusion: It seems that clinical variables are not accurate enough to be considered as the sole predictor of testicular torsion and they should be used with caution and in combination with other available screening tools like Doppler ultrasonography in this regard.

Keywords: Scrotum; Acute Pain; Spermatic Cord Torsion; Early Diagnosis; Emergency Service, Hospital

Cite this article as: Sazgar M, Montazer S H, Hosseininejad S M, Jahanian F, Rezaimehr B, Behbohaninia M, Aminiahidashti H. Clinical Predictors of Testicular Torsion in Patients with Acute Scrotum; a Cross-Sectional Study. Arch Acad Emerg Med. 2022; 10(1): e9. https://doi.org/10.22037/aaem.v10i1.1484.

# 1. Introduction

Acute scrotum or testicular pain is one of the most important problems in the emergency department (ED). Acute scrotum is defined as a sudden onset scrotum pain with or without edema and tenderness, which is a true surgical emergency due to the possibility of testicular torsion (1, 2). There are a wide range of differential diagnoses for acute scrotum, and early detection of testicular torsion is essential (3). Epididymo-orchitis, torsion of the appendix testis, and inguinal herniation are some of the causes of presenting with acute scrotum symptoms (4). In some medical centers, all patients with acute scrotum are surgically explored to rule out testicular torsion (5, 6). There is clinical guidance in this regard, but it is not accepted worldwide (7). Color Doppler ultrasonography of the testis is used as a fast method with



<sup>\*</sup> **Corresponding Author:** Hamed Aminiahidashti; Department of Emergency Medicine, Emam Khomeini Hospital, Amirmazandarani Bolivar, Sari, Mazandaran province, Iran. Tell: +981133361700, ORCID: http://orcid.org/0000-0002-2115-1903.

high sensitivity and specificity in the diagnosis of testicular torsion (8, 9). However, false-negative results are possible in the early stage, incomplete torsion, and intermittent torsion; therefore, clinical signs should be considered (10). Nevertheless, differentiating testicular torsion from other causes of the acute scrotum in the emergency department is crucial (11) and diagnostic exploration should be performed if the diagnosis still remains in doubt (12). Based on the abovementioned points, this study aimed to determine the diagnostic accuracy of clinical variables in predicting the presence of testicular torsion.

#### 2. Methods

#### 2.1. Study design and setting

This prospective cross-sectional study was done using the information of patients hospitalized from September 2015 to September 2020, with complaint of acute scrotum (ICD 10 code: N50.8), referring to the ED of Imam Khomeini Hospital, Sari, Iran, affiliated to Mazandaran University of Medical Sciences. The association between clinical characteristics and presence of testicular torsion (confirmed via surgery by urologist) was studied. This study was approved by the Ethics committee of Mazandaran University of Medical Sciences (IR.MAZUMS.REC.94-1313). The research team adhered to the ethical principles of the Helsinki Convention regarding clinical studies.

#### 2.2. Participants

All patients referring to the ED with the complaint of acute scrotum, which was initially diagnosed as testicular torsion based on International Classification of Disease, version 10 (ICD10) code: N44) and underwent surgical exploration were included. Patients with incomplete information, those diagnosed with conditions other than testicular torsion, and also cases with underlying testicular diseases, such as a testicular tumor, cryptorchidism, and history of surgery were excluded from the study. Informed consent was obtained from all eligible patients or their legal representatives. The executor has adhered to the all the principles of the Helsinki Declaration.

#### 2.3. Data gathering

Data regarding baseline characteristics, clinical examinations, history taking, and operating room reports of all patients was extracted from patients' profiles and collected in a data collection form. Variables such as age, type of pain, time from beginning of pain to ED presentation, dysuria, hematuria, nausea and vomiting, side of pain, fever ( $T \ge 38 \degree$  C), cremasteric reflex, tenderness, erythema, and swelling were recorded for all cases. The data were collected by a trained emergency medicine resident under the direct supervision of an emergency medicine specialist.

#### 2.4. Statistical analysis

Considering sensitivity = 0.95 and specificity = 0.8 of redness and swelling of the scrotum and testicular pain (2, 13), 95% confidence interval, the maximum clinically acceptable width = 0.1, and prevalence = 0.25, the required sample size for this study was calculated to be 81 cases. Data were analyzed using SPSS version 21.0 (SPSS Inc, Chicago, IL, USA). Quantitative variables were expressed using mean ± standard deviation or frequency (%). The association between variables and presence of testicular torsion was studied using Chi-square or student t test. Binary logistic regression analysis was done on variables with significant association to determine the independent predictors of torsion. Area under the receiver operating characteristics (ROC) curve of each variable in predicting the presence of testicular torsion was calculated and reported with 95% confidence interval. P < 0.05 was considered as an acceptable cut-off for statistical significance.

#### 3. Results

#### 3.1. Baseline characteristics of studied patients

Out of the 358 patients referring to the ED with acute scrotum, 81 patients with the mean age of  $20.07 \pm 9.64$  (range: 3-45) years were suspected to have testicular torsion and were eligible for inclusion (Figure 1). The location of pain was the left testis in 67 (82.7%) cases, the right testis in 12 (14.8%), and on both sides in 2 (2.5%) patients. Testicular pain was sudden onset in 64 (79.01%) and gradual in 17 (20.98%) cases. Dysuria, vomiting, and fever was detected in 17 (20.98%), 35 (43.20%), and 21 (25.92%) cases, respectively. The mean time from the onset of symptoms to ED visit was  $6.41 \pm 11.01$  (range: 1-72) hours. In clinical examinations, 20 (24.69%) patients had cremasteric reflex, 62 (76.54%) erythema, 68 (83.95%) testicular swelling, and 73 (90.12%) patients had testicular tenderness. Mean WBC count was 10700 ± 4400 cells/cubic millimeter. 20 (24.69%) patients underwent orchidectomy.

#### 3.2. Screening characteristics of clinical findings

After surgical exploration, 70 patients (86.4%) had testicular torsion. Table 1 compares the baseline characteristics as well as signs and symptoms between cases with and without testicular torsion. Patients with testicular torsion had lower age (p < 0.0001), lower time from symptom to ED visit (p < 0.0001), sudden onset pain (p = 0.003), left side pain (p< 0.0001), and lower WBC count (p = 0.001). The frequency of dysuria (p = 0.032), diarrhea/vomiting (p = 0.005), and fever (p = 0.002) was significantly lower in patients with torsion. The cremasteric reflex was absent in 57 (81.4%) cases who suffered from testicular torsion (p = 0.001). Based on the re-

This open-access article distributed under the terms of the Creative Commons Attribution NonCommercial 3.0 License (CC BY-NC 3.0). Downloaded from: http://journals.sbmu.ac.ir/aaem



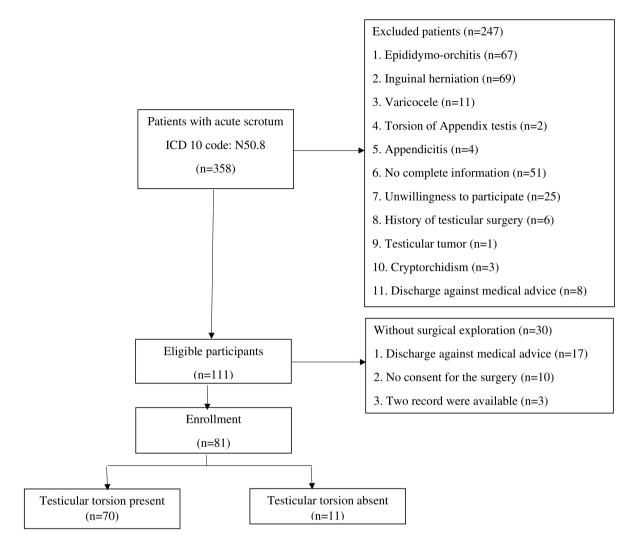

Figure 1: The flow chart of patients' enrollment to the study.

sults of binary logistic regression analysis, age (B = -0.175, SE = 0.45; p < 0.0001) was the sole independent factor in prediction of testicular torsion. Figure 2 and table 2 show the area under the ROC curve of studied variables in predicting testicular torsion. Accordingly, the highest area under the ROC curve value in this regard belonged to lower age [91.0 (95%CI: 83.2 - 98.7)], pain on the left side [0.931 (95%CI: 0.828-0.987)], and lower WBC count [0.805 (95%CI: 0.684-0.926)], respectively.

### 4. Discussion

3

Based on the findings of present study, patients with testicular torsion frequently presented with sudden onset pain in left testicle. The frequency of dysuria, diarrhea/vomiting, and fever, as well as WBC count was significantly lower in these cases. Age was the sole independent predictive factor of testicular torsion in this series. The maximum accuracy of studied variables in predicting torsion belonged to lower age, left side pain, and lower WBC count.

Numerous studies have shown that pain, tenderness, and positive color Doppler ultrasound had the highest sensitivity in diagnosis of testicular torsion. It has been shown that some clinical variables such as testicular swelling and stiffness, the lack of cremasteric reflex, and moving up of the testicle had had a combined negative predictive value of 100% (specificity 81%, sensitivity 76%) in predicting testicular torsion (8). Age and involvement of the left testicle were independent factors in diagnosis of testicular torsion in Fabian et al. study (9), but in this study, age was the sole independent predictor of torsion.

It has been shown that irreversible damage to the testis oc-



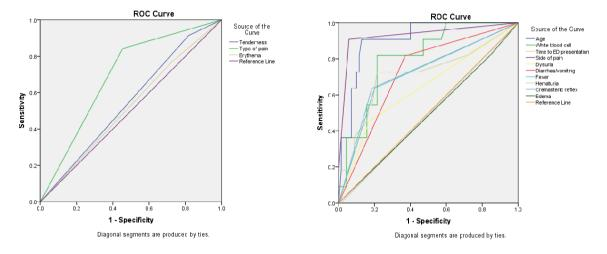

Figure 2: Area under the receiver operating characteristics (ROC) curve of different signs and symptoms in predicting the presence of testicular torsion (the values with 95% confidence interval are presented in table 2).

Variables	Testicula	Р		
	<b>Present</b> (n = 70)	Absent (n = 11)	<0.0001	
Age (year)	17.92 ± 7.85	33.72 ± 8.94		
Time to ED visit (hour)	$4.35 \pm 4.72$	19.45 ± 26.39	< 0.0001	
WBC (cells/mm3)	10039.28 ± 4278.19	14709.09 ± 3439.89	0.001	
Type of pain				
Sudden	59 (84.3)	5 (45.5)	0.003	
Gradual	11 (15.7)	6 (54.5)		
Signs and symptoms				
Dysuria	12 (17.1)	5 (45.5)	0.032	
Diarrhea/vomiting	26 (37.1)	9 (81.8)	0.005	
Fever	14 (20.0)	7 (63.6)	0.002	
Hematuria	1 (1.4)	0 (0.0)	0.690	
Erythema	54 (77.1)	8 (72.7)	0.748	
Tenderness	64 (91.4)	9 (81.8)	0.321	
Edema	54 (84.3)	8 (81.8)	0.748	
Side of pain				
Left	66 (94.3)	1 (9.1)	< 0.0001	
Right	4 (5.7)	8 (72.7)		
Both	0 (0.0)	2 (18.2)		
Cremasteric reflex				
Yes	13 (18.6)	7 (63.6)	0.001	
No	57 (81.4)	4 (36.4)		

ED: emergency department; WBC: white blood cell count.

curs less frequently in patients with torsion referring to the ED within the first 6 hours of symptom onset and complete infarctions would occur in 90% of cases that present to ED after 24 hours (13). In this study, lower time to ED visit was significantly associated with the presence of testicular torsion. Neutrophil to lymphocyte ratio (NLR) was found to have a sensitivity of 84% and specificity of 92% in predicting testic-

ular torsion (10). Although an increase in white blood cell count has been shown to be an inflammatory marker in patients with testicular torsion (5), it cannot be used as a marker for differentiating various causes of acute scrotum syndrome (14). Also, in this study, patients with testicular torsion had a significantly lower WBC count.

It could be concluded that relying on clinical variables as the



4

 Table 2:
 Area under the receiver operating characteristics (ROC) curve of different signs and symptoms in predicting the presence of testicular torsion

Test Result Variable(s)	Area	95% CI		SE	P-value
		Lower	Upper	1	
Age	0.910	0.832	0.987	0.040	< 0.0001
Side of pain	0.931	0.828	1.000	0.053	< 0.0001
White blood cell	0.805	0.684	0.926	0.062	0.001
Cremasteric reflex	0.725	0.549	0.902	0.090	0.017
Diarrhea/vomiting	0.723	0.571	0.875	0.078	0.018
Fever	0.718	0.542	0.895	0.090	0.021
Time to ED presentation	0.715	0.524	0.906	0.098	0.023
Type of pain	0.694	0.508	0.880	0.095	0.039
Dysuria	0.642	0.450	0.833	0.098	0.133
Tenderness	0.548	0.355	0.741	0.098	0.610
Erythema	0.522	0.335	0.709	0.096	0.815
Hematuria	0.493	0.310	0.676	0.093	0.940
Edema	0.488	0.301	0.674	0.095	0.896

CI: Confidence interval; SE: standard error; ED: emergency department.

sole indicator of torsion and need for exploration surgery is not acceptable and decision in this regard should be made with caution and in combination with other findings.

# 5. Limitations

The limitations of the study were the high number of patients who did not consent to surgery after being a candidate for surgical exploration and those who were discharged from the emergency room against medical advice. Also, since the studied center did not have a pediatric ward, most of the patients were adults.

# 6. Conclusion

It seems that, clinical variables are not accurate enough to be considered as the sole predictor of testicular torsion and they should be used with caution and in combination with other available screening tools like Doppler ultrasonography in this regard.

# 7. Declarations

### 7.1. Acknowledgments

The authors' thanks emergency department staff for their assistance in conducting the study.

### 7.2. Authors' contributions

HA, SMM, BR contributed to the project development and study design. MB and HA contributed data collection and interpretation of the data. HA, MS, FJ contributed to data analysis. HA, MS, SMH developed the manuscript. HA, MS, SMH, BR critically edited and revised the manuscript. All authors read and approved the final manuscript.

### 7.3. Funding and supports

This study was extracted from a thesis project, which was financially supported by a grant (No: 1313) from Mazandaran University of Medical Sciences.

## 7.4. Conflict of Interest

There are no conflicts of interest.

# References

- Corbett HJ, Simpson ET. Management of the acute scrotum in children. ANZ journal of surgery. 2002;72(3):226-8.
- 2. Boettcher M, Bergholz R, Krebs TF, Wenke K, Aronson DC. Clinical predictors of testicular torsion in children. Urology. 2012;79(3):670-4.
- Gatti JM, Patrick Murphy J. Current management of the acute scrotum. Seminars in pediatric surgery. 2007;16(1):58-63.
- 4. Burgher SW. Acute scrotal pain. Emergency medicine clinics of North America. 1998;16(4):781-809, vi.
- 5. Yang C, Jr., Song B, Liu X, Wei GH, Lin T, He DW. Acute scrotum in children: an 18-year retrospective study. Pediatric emergency care. 2011;27(4):270-4.
- 6. Murphy FL, Fletcher L, Pease P. Early scrotal exploration in all cases is the investigation and intervention of choice in the acute paediatric scrotum. Pediatric surgery international. 2006;22(5):413-6.
- 7. Tekgül S, Riedmiller H, Gerharz E, Hoebeke P, Kocvara R, Nijman R, et al. Guidelines on paediatric urology. European Society for Pediatric Urology. 2015 Mar: 20-1.



This open-access article distributed under the terms of the Creative Commons Attribution NonCommercial 3.0 License (CC BY-NC 3.0). Downloaded from: http://journals.sbmu.ac.ir/aaem

- Barbosa JA, Tiseo BC, Barayan GA, Rosman BM, Torricelli FC, Passerotti CC, et al. Development and initial validation of a scoring system to diagnose testicular torsion in children. The Journal of urology. 2013;189(5):1859-64.
- 9. Fabiani A, Calabrese M, Filosa A, Fioretti F, Maurelli V, Scandola M, et al. Explorative surgery for acute scrotal pain: The importance of patient age, side affected, time to surgery and surgeon. Archivio italiano di urologia, andrologia. 2016;88(3):189-94.
- 10. Gunes M, Umul M, Altok M, Akyuz M, Isoglu CS, Uruc F, et al. Predictive role of hematologic parameters in testicular torsion. Korean journal of urology. 2015;56(4):324-9.
- 11. Sazgar M, Behbohaninia M, Assadi T, Rezaimehr B, Mousavi J, Aminiahidashti H. Causes and symptoms of acute scrotal pain in patients presenting to emergency departments in Mazandaran, Iran 2011-2016. Journal

of Mazandaran University of Medical Sciences. 2020; 30(188):132-7.

- 12. Sieger N, Di Quilio F, Stolzenburg JU. What is beyond testicular torsion and epididymitis? Rare differential diagnoses of acute scrotal pain in adults: A systematic review. Annals of medicine and surgery. 2020;55:265-74.
- Waldert M, Klatte T, Schmidbauer J, Remzi M, Lackner J, Marberger M. Color Doppler sonography reliably identifies testicular torsion in boys. Urology. 2010;75(5):1170-4.
- Yucel C, Ozlem Ilbey Y. Predictive value of hematological parameters in testicular torsion: retrospective investigation of data from a high-volume tertiary care center. The Journal of international medical research. 2019;47(2):730-7.

